Check for updates

OPEN ACCESS

EDITED BY Fiona May Keir James, University of Guelph, Canada

REVIEWED BY Thomas Parmentier, Montreal University, Canada Jan Rémi, Ludwig Maximilian University of Munich, Germany

*CORRESPONDENCE Marguerite F. Knipe Mrknipe@ucdavis.edu

SPECIALTY SECTION

This article was submitted to Veterinary Neurology and Neurosurgery, a section of the journal Frontiers in Veterinary Science

RECEIVED 05 September 2022 ACCEPTED 03 January 2023 PUBLISHED 26 January 2023

CITATION

Knipe MF, Bush WW, Thomas KE and Williams DC (2023) Periodic discharges in veterinary electroencephalography—A visual review. *Front. Vet. Sci.* 10:1037404. doi: 10.3389/fvets.2023.1037404

COPYRIGHT

© 2023 Knipe, Bush, Thomas and Williams. This is an open-access article distributed under the terms of the Creative Commons Attribution License (CC BY). The use, distribution or reproduction in other forums is permitted, provided the original author(s) and the copyright owner(s) are credited and that the original publication in this journal is cited, in accordance with accepted academic practice. No use, distribution or reproduction is permitted which does not comply with these terms.

Periodic discharges in veterinary electroencephalography—A visual review

Marguerite F. Knipe^{1*}, William W. Bush², Kristen E. Thomas² and D. Colette Williams³

¹Department of Surgical and Radiological Sciences, School of Veterinary Medicine, University of California, Davis, Davis, CA, United States, ²Bush Veterinary Neurology Service, Leesburg, VA, United States, ³School of Veterinary Medicine, William R. Pritchard Veterinary Medical Teaching Hospital, University of California, Davis, Davis, CA, United States

First described in human EEG over 60 years ago, there are very few examples of periodic discharges in the veterinary literature. They are associated with a wide variety of etiologies, both intracranial and systemic, making interpretation challenging. Whether these patterns are indicative of ictal, interictal, or postictal activity is a matter of debate and may vary depending on the clinical features in an individual patient. Periodic discharges have a repeated waveform occurring at nearly regular intervals, with varying morphology of individual discharges from simple sharp waves or slow waves to more complex events. Amplitudes, frequencies, and morphologies of the discharges can fluctuate, occasionally evolving, or resolving over time. This study presents a visual review of several veterinary cases with periodic discharges on EEG similar to those described in human EEG, and discusses the current known pathophysiology of these discharges.

KEYWORDS

EEG, canine, feline, encephalopathy, epilepsy, seizures, status epilepticus

1. Introduction

In human medicine, electroencephalography (EEG), and particularly continuous EEG (cEEG) has become an essential part of monitoring brain function in critically ill patients, both with and without known brain disease (1, 2). First described in human EEG over 60 years ago (3, 4), periodic discharges are noted with varying frequency depending on the patient population, however, they are being documented with increasing frequency in the continuous critical care EEG recordings (2, 5–7).

The first reported periodic pattern was termed PLEDs (periodic lateralized epileptiform discharges), and these discharges were often noted in association with seizures and acute structural brain disease in humans, particularly stroke (3, 8–11). In 2005, the American Clinical Neurophysiology Society (ACNS) recommended removing the word "epileptiform" from the terminology for periodic discharges to be more strictly descriptive of the waveforms, and to avoid clinical connotations or to suggest etiology (12). Subsequent terminology guidelines upheld and elaborated on standardized descriptions for periodic discharges to facilitate consistency (13–15) (Box 1). This alteration in terminology reflects the research over the years supporting that periodic discharges (PDs) are not always related to seizures (i.e. not "epileptiform"), but are sequelae to a focally or globally injured or otherwise dysfunctional cerebrum (10, 11, 16, 17) from a wide variety of causes, including seizures/status epilepticus (6), systemic metabolic

BOX 1 Definitions (14, 15).

Generalized (G): any bilaterally synchronous and symmetric pattern, even if it has a restricted field (e.g., bifrontal).

Lateralized (L): unilateral OR bilateral but clearly and consistently higher amplitude in one hemisphere (bilateral asymmetric); OR bilateral but with a consistent lead-in from the same side (bilateral asynchronous).

Bilateral Independent (BI): two independent (and therefore asynchronous) lateralized patterns with one in each hemisphere, with both patterns occurring simultaneously, i.e., two independent patterns occurring at the same time (overlapping in time) rather than sequentially (one starting after the other stops).

Unilateral Independent (UI): two independent (and therefore asynchronous) periodic or rhythmic patterns in the same hemisphere, with both patterns occurring simultaneously i.e., two independent patterns occurring at the same time (overlapping in time) rather than sequentially (one starting after the other stops).

Multifocal (Mf): at least three independent lateralized patterns, with at least one in each hemisphere, with all three or more patterns occurring simultaneously.

Periodic: Repetition of a waveform with relatively uniform morphology and duration with a clearly discernible interdischarge-interval between consecutive waveforms and recurrence of the waveform at nearly regular intervals.

Discharges: Waveforms lasting <0.5 s, regardless of number of phases, or waveforms \geq 0.5 s with no more than 3 phases. This is as opposed to Bursts, defined as waveforms lasting \geq 0.5 s and having at least 4 phases. Discharges and bursts must clearly stand out from the background activity

"Plus" modifiers: additional features causing the PD pattern to be more ictal-appearing than the same PD pattern would without the modifier

- +F: superimposed <u>Fast</u> activity as part of the PD pattern and not just background activity
- +R: Rhythmic or quasi-rhythmic delta (<4 Hz) activity superimposed over the PD pattern
- +*FR*: both modifiers are present in the PD pattern

Fluctuating: \geq 3 changes in frequency, each <1 min length

 $Evolving: \geq 2$ changes in frequency in the same direction, e.g., $1 \rightarrow -1.5 \rightarrow 2 \; Hz$

disease (1, 18), hypothermia (19), and administration of (20, 21) or withdrawal from (7) anesthetic drugs.

The concept of the "ictal-interictal continuum" (IIC) recognizes that many patients with status epilepticus or acute brain injury from any cause may alternate between ictal and interictal—but encephalopathic—states, and it is within the IIC where many of the rhythmic and periodic patterns lie (2, 10, 22–24).

Veterinary medicine has few reports on EEG beyond describing seizures and ictal patterns (25, 26). In spite of EEG abnormalities determining the highest tier of confidence for diagnosis of idiopathic epilepsy in dogs (27), its use is currently uncommon beyond emergency referral or university practices (28–31). With increased access to digital EEG, its use in monitoring and managing veterinary patients with status epilepticus (SE) or non-convulsive status epilepticus (NCSE) is also increasing (28–30).

This descriptive paper presents visual examples of PDs in veterinary EEG paralleling those described in human EEG, and reviews the human literature on what is known and still unknown about PDs. The goal of this report is to increase recognition and understanding of these periodic patterns on veterinary EEG, especially for monitoring in the critical setting.

2. Case selection

Canine and feline EEG cases from two veterinary facilities (UC Davis, Bush Veterinary Neurology Services—multiple locations) from 2003 to 2021 were retrospectively identified by authors (DCW, WWB, MFK) for presence of periodic discharges on the recording as defined in Box 1. Subdermal needle electrodes were used in all cases, and recording montages and electrode placement for each facility were slightly different (Supplementary Figures 1, 2), with concurrent electrocardiogram (ECG). Recordings were reviewed primarily in each institution's bipolar montage (Supplementary Figures 1, 2) (29, 32); remontaging to view a referential montage was also done to aid localization of events (33). The referential montage utilized 'linked ears' (A1 & A2; Supplementary Figure 1) as the second input.

Cases were chosen exclusively on the visual identification of PDs occurring for 25% or more of the EEG recording. All cases with PDs were clinical patients, for which the EEG was done at the request of the primary clinician for one of three reasons: documenting ictal or interictal abnormalities in a patient with known seizures, evaluating for possible non-convulsive status epilepticus (NCSE), or assessment of cortical function in a patient with stupor or coma. Specific sedation drugs to obtain the EEG were used as clinically needed to assist in electrode placement and dampen muscle artifact. This ranged from no medications (obtunded/stuporous patients), to only whatever antiseizure medications (ASMs) the patient was receiving for management, or specific intravenous (IV) administration of various sedative drugs to obtain a diagnostic EEG recording. Characteristics of the PDs noted were waveform morphology, frequency of the discharges, fluctuation or evolution of either morphology or frequency, and the localization of the discharge, either generalized (GPD) or lateralized (LPD) (Box 1).

3. Results

3.1. Localization/polarity

The prominent feature of visual identification of PDs is the repeated waveform of relatively uniform morphology, prominently standing out from the background, occurring at a regular or nearly regular interval, with a discernible inter-discharge interval present between consecutive waveforms (Box 1). Localization of the PDs was noted as either generalized (GPD) if the discharge was synchronous and symmetric in the hemispheres (Figure 1), or lateralized (LPD) if the discharge localized to one hemisphere or lobe, either exclusively or primarily (Figure 2). GPDs may have a frontal predominance (14), if both right and left sides are similarly affected (Figure 1). LPDs were localized on bipolar montage with instrumental phase reversal, and/or on referential montage by assessing the channels with the highest amplitude (Figure 2). Only GPD or LPD patterns were recognized in our cases: no examples of other described PDs in human medicine were noted [Bilateral Independent (BIPDs), Unilateral Independent (UIPDs), or Multifocal (MfPDs)] (Box 1).

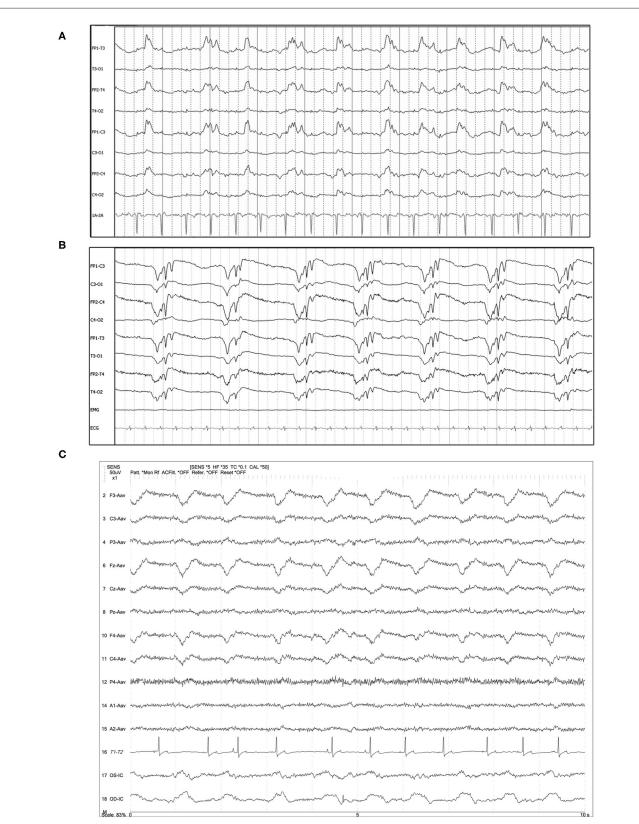

FIGURE 1

Three examples of generalized periodic discharges (GPDs). PDs are noted predominantly frontal and in both hemispheres in each case. (A) Ten year old mixed breed dog with several year history of seizures and recent cluster seizures. Polyphasic GPDs, synchronous and bilateral, with slightly higher amplitude in the left hemisphere (Bipolar montage; HF 70 Hz, sensitivity 5 uV/mm). (B) Four year old domestic longhair cat with otogenic bacterial encephalitis and seizures. Polyphasic GPDs (Bipolar montage; HF 70 Hz, sensitivity 7 uV/mm). (C) Thirteen year old Bichon frise with MUO and recent cluster seizures (Referential montage; HF 35 Hz, sensitivity 5 uV/mm). The amplitude of the discharge is slightly lower in F4 than F3 & Fz, although the timing of the PD is synchronous in the frontal leads. MUO, meningoencephalitis of unknown origin.

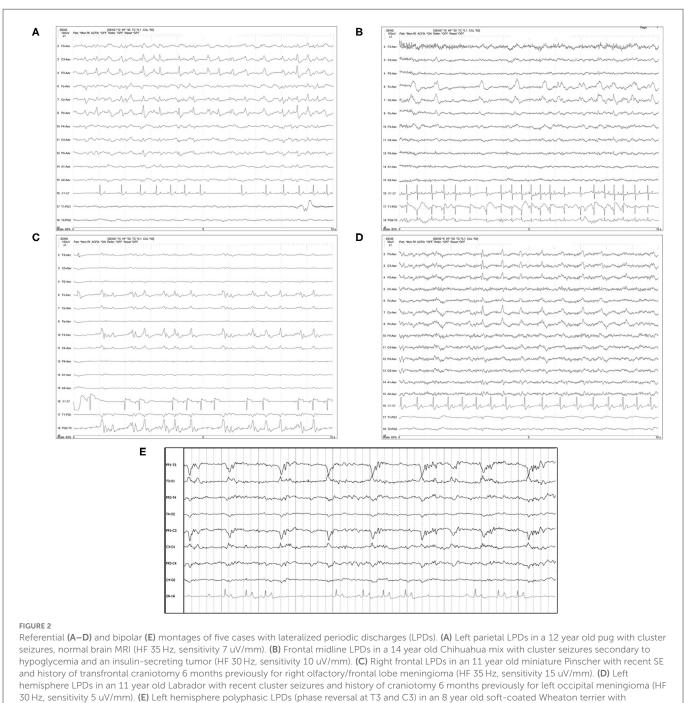

metastatic neoplasia (HF 35 Hz, sensitivity 5 uV/mm).

3.2. Waveform morphology

Periodic discharge morphology was typically a solitary, static waveform by definition (Figures 1, 2), and there were also instances of paired waveforms, like a doublet or triplet, that had consistent temporal associations with each other (Figure 3). In some cases, morphology of the PD changed: either becoming more polyphasic, or less polyphasic or "simpler." Changes in PD morphology might be noted within the same recording (Figure 4), or on subsequent recheck EEGs (Figure 5), and could change spontaneously (Figure 4), or in response to an intervention, like ASM administration (Figure 6).

3.3. Waveform modifiers

Additional characteristics of PD waveforms, when present in humans, increase the suspicion for association with or development of seizures (Box 1). Fast activity or rhythmic activity (designated "+F" and "+R," respectively), superimposed on

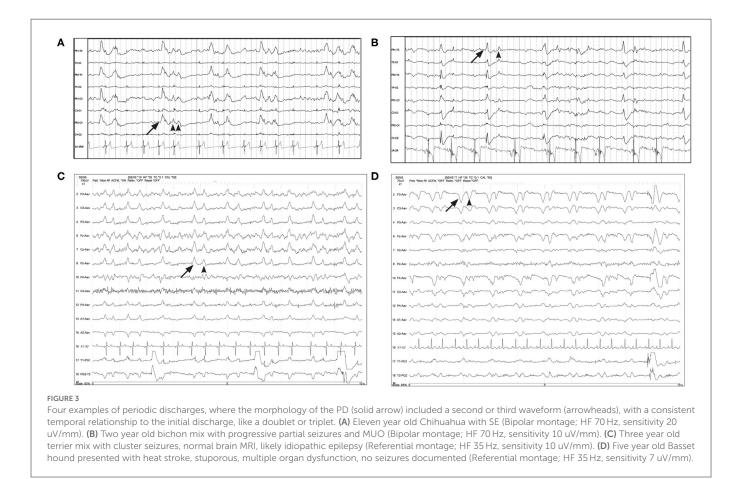

the PDs are correlated with an increased likelihood of seizures in humans (15). In some of our cases, there were PDs with superimposed fast activity that could be considered to have +F features (Figure 7). In the two EEGs depicted in Figure 7, both dogs had recordings done in close temporal proximity to their seizures.

3.4. Waveforms with triphasic morphology

"Triphasic waves" in human EEG are noted as a characteristic GPD with a small upward phase, a large, broad, downward phase, followed by a third larger upward phase (Figure 8 inset), with a relatively low frequency (0.5–2 Hz). Current human nomenclature describes these waveforms as "GPDs with triphasic morphology" (15). Examples of this type of waveform morphology are seen in Figure 8, with underlying etiologies including both metabolic encephalopathy as well as idiopathic epilepsy.

3.5. Frequency

The frequency of the PDs was primarily static for the individual recording (Figures 1–3, 5, 7, 8), and in some instances was fluctuating (Box 1) between higher and lower frequencies (Figure 9), or evolving

(Box 1), and evolving PDs were noted to progress to ES or clinical seizures in some cases (Figures 4, 10).

3.6. Response to intervention

If specific intervention during the EEG recording was done, it was typically an IV bolus of an antiseizure medication (ASM) (various drugs based on clinical decision, most commonly a benzodiazepine, phenobarbital, or levetiracetam). When IV ASMs were administered, many cases exhibited changes in the frequency and morphology of the PDs, but the discharges often persisted after drug administration, and in some cases returned to pre-ASM character with time if the medication had a short half-life (Figure 6).

4. Discussion

Even with hundreds of published cases of periodic discharges on EEG, with corresponding imaging, diagnosis, and outcome, there is still much debate in human medicine about the origin and clinical implications of various PDs, and particularly whether or not treatment with anti-seizure medication is indicated (9-11, 16, 17, 24, 34–36). In human medicine, PD frequency is known to change—either increasing or decreasing (8–11)—sliding

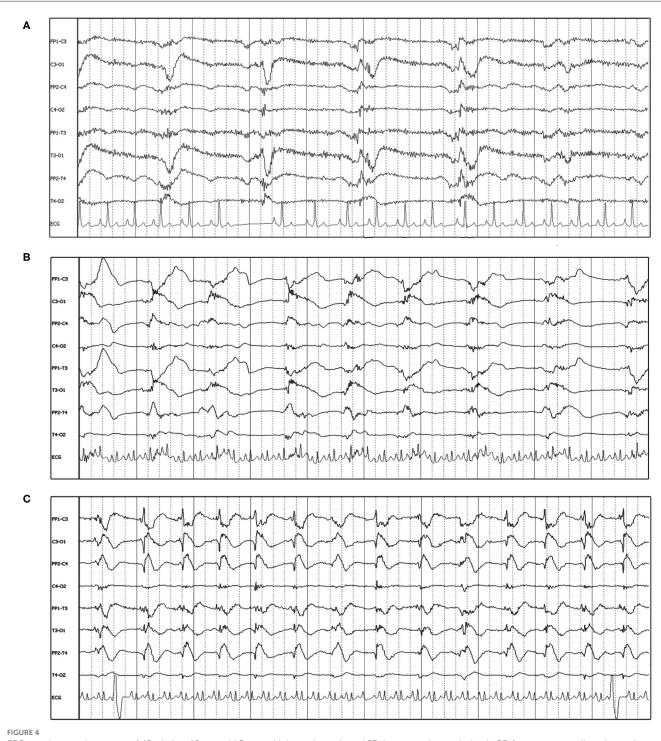

EEG epochs over the course of 45 min in a 10 year old Boxer with hypoglycemia and SE demonstrating evolution in PD frequency as well as change in morphology to a more ictal-appearing pattern. Bipolar montage. (A) PD frequency is about 0.5 Hz, some with a triphasic morphology. There is no apparent phase reversal, but the discharge has the highest amplitude on the left side, and end-of-chain would localize to O1 (HF 35 Hz, sensitivity 7 uV/mm). (B) Frequency increases to almost 1 Hz, along with a change in morphology and increased amplitude—note the change in sensitivity. Discharges are still lateralized (LPDs), with phase reversal noted in the left hemisphere at T3 and C3 (HF 15 Hz, sensitivity 50 uV/mm). (C) Frequency of PDs continues to increase to 1.5 Hz, becoming more generalized and developing a spike-wave morphology, and the clinical diagnosis of electrographic seizure (ES) was made (HF 15 Hz, sensitivity 30 uV/mm).

up or down the IIC; PD waveform morphology can change either spontaneously (11) or in response to intervention like surgery (37) or drugs (20, 21); and PDs are frequently documented to resolve with resolution or improvement of the underlying process (7, 8, 11, 19, 21). The case examples in this report demonstrated all of these characteristics. It is perhaps not surprising that dogs and cats can exhibit pathological periodic patterns comparable to those in people, since these species have been

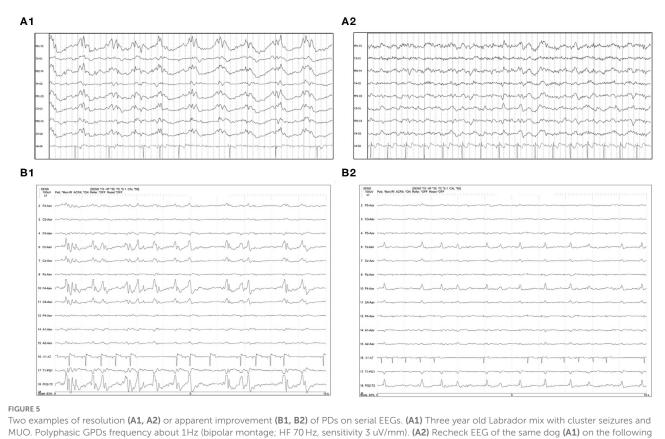

Two examples of resolution (A1, A2) or apparent improvement (B1, B2) of PDs on serial EEGs. (A1) Three year old Labrador mix with cluster seizures and MUO. Polyphasic GPDs frequency about 1Hz (bipolar montage; HF 70 Hz, sensitivity 3 uV/mm). (A2) Recheck EEG of the same dog (A1) on the following day showing resolution of the PDs and apparently normal EEG (bipolar montage; HF 15 Hz, sensitivity 2 uV/mm). (B1) Eleven year old Miniature Pinscher with recent SE (same dog as Figure 2C). Polyphasic right frontal LPDs (referential montage; HF 35 Hz, sensitivity 10 uV/mm). (B2) Recheck EEG of the same dog (B1) on the following day. The right frontal LPDs are still present, but are no longer polyphasic, and have a lower amplitude than noted in (B1) (referential montage; HF 35 Hz, sensitivity 10 uV/mm). MUO, meningoencephalitis of unknown origin.

investigated for decades for similarities to humans in functional neuroanatomy (38-40).

Advances in invasive and non-invasive multimodal monitoring have not only increased detection of PDs in critically ill people, they have provided new information about the generators and pathophysiological processes associated with periodic discharges. Periodic discharges were originally thought to be secondary to white matter disease only, but human necropsy studies of patients with PDs on EEG showed cortical and/or subcortical gray matter lesions almost exclusively (41).

The origin of PDs is currently theorized as subsequent to interneuron exhaustion from repeated depolarization. The prolonged recovery of interneurons secondary to a structural lesion or frequent, intense depolarization (e.g., SE) results in disinhibition of adjacent local field potentials, permitting synchronization and generation of large-scale discharges, likely detected as PDs on scalp EEG (24, 42). Recent neural network modeling with disinhibition of synaptic connections as a parameter, reliably reproduces GPDs (43), and altering the patterns of disinhibition or the time delay in the model simulates GPDs with varying morphology (polyphasic, multiple waves). This is interesting pathophysiology to consider, given the variation in the morphology of the PDs both between different patients (Figures 1–3, 5, 6), and changes in PD morphology within the same patient, either spontaneously (Figures 4, 10) or with time and continued treatment (Figure 5). It is likely that the changes

in PD morphology over time indicate re-establishment of more normal synaptic connections, and that the patient is "moving in the right direction," down the IIC. In human EEG, the "+F" and "+R" superimposed additional rhythms (Figure 7) impart a higher likelihood of seizures, and the PDs with these additional features are more likely to be on the ictal side of the IIC (15). Therefore, simpler PDs likely indicate a more stable or less epileptogenic cortex, and are likely better for the patient. In case series of human patients with acute causes for PDs, over time, PD frequency decreased and the waveform morphology became less complex and longer in duration (wider waveform) before disappearing (8, 11). Similarly, in our cases where repeat EEGs were done, "simplification" or complete resolution of the PDs was noted (two cases illustrated in Figure 5) as the patient gradually improved clinically.

Visual examples of GPDs with triphasic morphology were specifically highlighted (Figure 8), since the origin, pathophysiology, and naming of this waveform morphology is one of the most debated of all the periodic patterns (44, 45). In human EEG, these previously named "triphasic waves" (TWs) were initially considered pathognomonic for hepatic encephalopathy (HE) (46). Over the years, however, many exceptions were noted, where TWs were present and the underlying process was not HE [toxins/medications (7, 20), immune-mediated encephalitis (47), among many others (44)], and there is no longer an assumption of a metabolic encephalopathy when TWs are noted. A human EEG study (48)

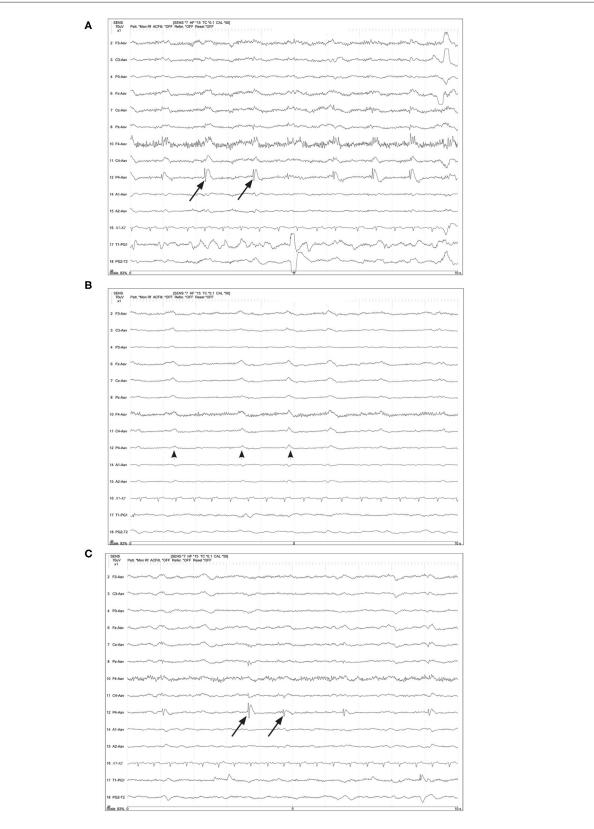

FIGURE 6

Four year old German Shepherd with cluster seizures and HE. Referential montage; HF 15 Hz, sensitivity 5 uV/mm in all panels. (A) Right parietal LPDs (arrows) with spike-wave morphology, immediately prior to IV midazolam (MDZ). (B) Shortly after IV MDZ, the LPD morphology is changed to more blunted and lower amplitude (arrowheads), but still noted on the right hemisphere and midline chain. (C) Ten minutes post-MDZ, the LPDs at P4 (arrows) have returned to the spike-wave morphology.

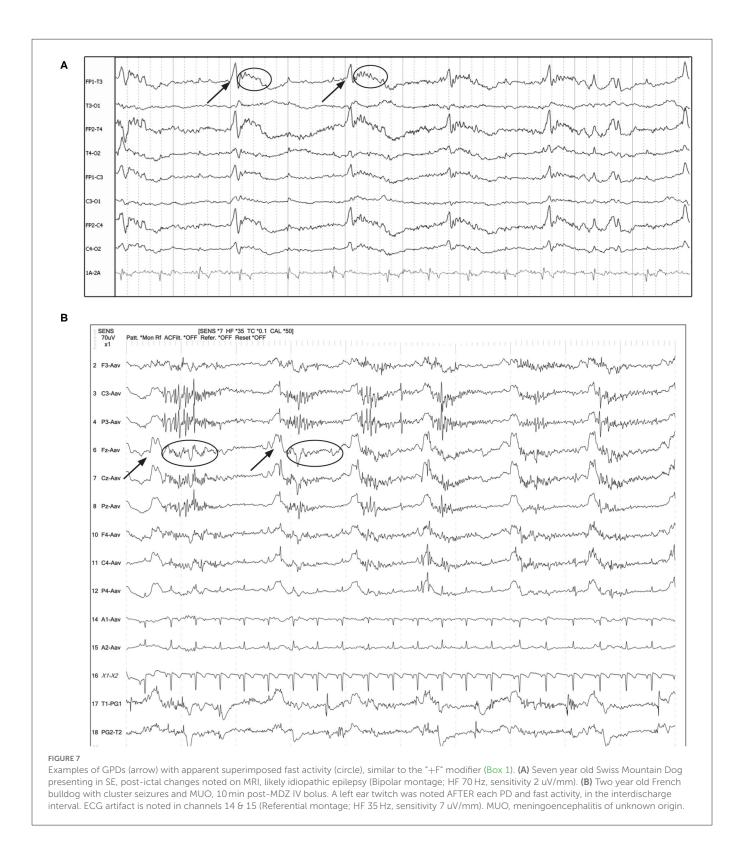

evaluating inter-rater agreement on identification of GPDs and TWs found excellent inter-rater agreement for presence of GPDs, but only fair agreement for triphasic morphology. Interestingly, cases with TWs in this human study were less likely to have toxic/metabolic causes for their encephalopathy than those without TWs (48). Similar to the other adjustments in EEG terminology to avoid implying etiology, the current nomenclature describes these waveforms as "GPDs with triphasic morphology" (15), for which a metabolic encephalopathy would be one potential underlying cause (18, 44, 45). In the four cases of TWs illustrated in Figure 8, only one had HE (Figure 8D); the other cases had no systemic metabolic derangements, and seizures only. Conversely, the absence

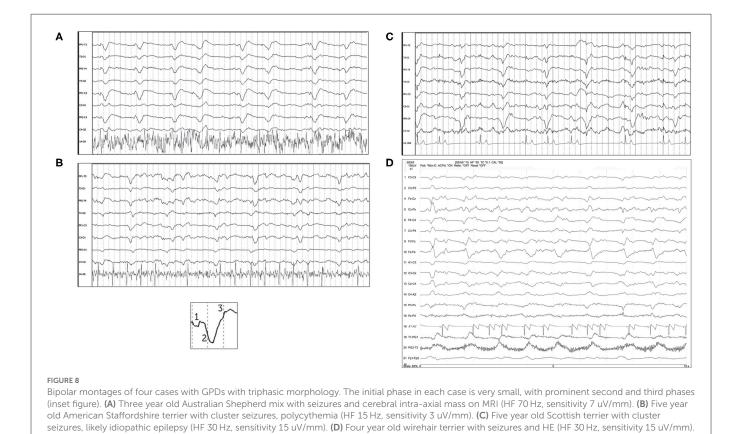

of GPDs with triphasic morphology does not exclude metabolic encephalopathy as an underlying disease: Figure 6 is an example of a dog with HE, seizures, and LPDs with a spike-wave morphology and not the prototypical triphasic morphology.

4.1. Frequency

Where a periodic discharge falls on the IIC strongly depends on its frequency. By the ACNS definition (15), any discharge \geq 2.5 Hz is more likely to be an ictal pattern, whether a clinical seizure (patient has a synchronous physical manifestation) or solely an electrographic seizure (ES). A periodic discharge of \leq 1 Hz is more likely interictal, and PDs with interdischarge intervals between 1 and 2.5 Hz have an increasing predisposition for seizures with the increasing frequency of the discharge (5, 6). In the two figures illustrating evolution of PDs, both the frequency and the complexity of the PDs increased, resulting in ES in one dog (Figure 4) and a clinical seizure in another (Figure 10).

4.2. Indicator or inciter of injury?

While the debate continues about whether PDs should be managed as ictal or interictal, as more is learned about the cellular pathophysiology of brain injury, a new question for consideration is whether PDs are solely sequelae to a cortical/subcortical injury, or are the depolarizations of the large volumes of neurons generating the PDs actually causing additional injury to the brain (5, 24). Some aspects of functional neuroimaging have contributed additional information (49). Magnetoencephalography (MEG) detects magnetic fields associated with current flow in neurons, and can facilitate further understanding of neural networks involved in generating PDs (50). MEG in patients with structural lesions and PDs shows LPDs originating from the interface region between the lesion and the normal brain-the "watershed" zone-not the lesioned brain itself, suggesting reactivity to the insult (50). Focal restricted diffusion on magnetic resonance imaging (rd-MRI) diffusion-weighted imaging (DWI) in patients with seizures results from increased metabolism and cytotoxic edema secondary to the ictal activity (51). A study of DWI and humans with LPDs on EEG with and without seizures, demonstrated rd-MRI only in the patients with seizure patterns and PDs, not in patients with PDs alone, suggesting that PDs alone do not cause restricted diffusion, the ictal activity does (52). Variable DWI changes are described in dogs with known history of clinical seizures (53), but timing of the imaging from the seizures (54) and the necessity of general anesthesia in veterinary patients for MRI likely alter the metabolic changes in the brain and thus the appearance on the imaging.

Witsch et al. (5) utilized invasive multimodal monitoring to show real-time changes in partial pressure of oxygen in interstitial brain tissue (PbtO2) in patients with PDs on EEG. They demonstrated a direct correlation with higher frequency PDs (>2 Hz) and tissue hypoxia, resembling the pathophysiologic changes seen with seizures. Very interestingly, their real-time monitoring of PbtO2 showed a decrease in brain tissue oxygenation that preceded increases in PD frequency, also suggesting that PDs on EEG are reactive to brain injury/hypoxia rather than causal (depending on the frequency).

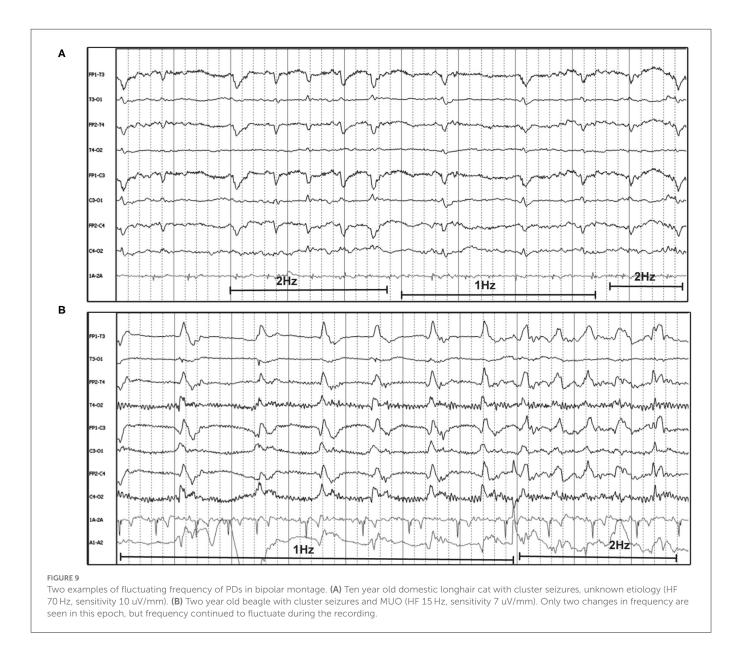

They acknowledge, however, that brain tissue hypoxia and PDs may also perpetuate a vicious cycle, initiated by hypoxia and exacerbated by higher-frequency PDs (5).

4.3. Outcome

Much of the historical literature on PDs in human medicine is in patients with documented seizures, other brain injury, or severe metabolic derangements (9, 18, 35, 38, 55, 56). Only recently have PDs been regularly identified in the critical care setting (1, 2, 6, 7). One case-controlled study (1) compared outcomes in two groups of patients: one with GPDs on EEG, and another group matched to the first set of patients based on disease etiology and level of consciousness, but without GPDs noted on EEG. GPDs were strongly associated with NCSE, and NCSE was associated with a poor outcome, however, the presence of GPDs alone was not specifically associated with a poorer outcome when compared to the case-controlled patients (1). Historically, in human medicine, PDs in patients with underlying pathology (i.e., not secondary to drugs/toxicity) are most commonly associated with a poor functional outcome or death (9, 35, 55–58).

The goal of this descriptive paper is to present several visual examples of periodic discharges in veterinary patients to increase recognition of these patterns for clinicians in neurology and critical care settings, and to encourage development of a common language for these periodic patterns to facilitate collaborative research. These visually distinctive waveforms are still hotly debated in human medicine, and the more that is known, the less black-and-white the understanding becomes: are PDs ictal or interictal? Should PDs be specifically treated? Does the presence of PDs predict a poor outcome? Are PDs a cause or consequence of brain injury? It seems like the answer to each of these questions is: "It depends..." Characteristics like higher frequency (>2 Hz), more complex waveforms (polyphasic, "+" modifiers), evolution of PDs, and presence of electrographic or clinical seizures are more

			- mark				M. A.	~~~~	······	~~~~~~~~~~~~~~~~~~~~~~~~~~~~~~~~~~~~~~		······	2 F3-Aav	Aurente due	1.1.		m	Varian		- w-w	v uning	durante	~vow~	- Andre	
	DLAW		and the second		000 para		and when		(manual la	M. ~~~	M	Manan	4 PLAN	Am	1	- March	an you	And and a second		- AAM	march M	-	~~~~~~~~~~~~~~~~~~~~~~~~~~~~~~~~~~~~~~~	~	M
	5 01-Aav			~~~~	~~~~~~~~~~~~~~~~~~~~~~~~~~~~~~~~~~~~~~		mm		manun	min	mm	~~~~~~~~~~~~~~~~~~~~~~~~~~~~~~~~~~~~~~	5 01-Aav		m	mm	m	him		mm		Vinnen	murm	minim	m
	5 Fz-Aav n	mann	mm			~	m	non		m		him	~ 6 Fz-Aav	mun	~~~~	m	m	1~~~~	·····	imm	mining	h	~~m~	mm	~
	Cz-Aav v	~~~~~~~~~~~~~~~~~~~~~~~~~~~~~~~~~~~~~~	min	m	m	~~~~~~~~~~~~~~~~~~~~~~~~~~~~~~~~~~~~~~	in	mmy	humb	m	h	mm	7 Cz-Aav	Aman	w	mum	with	harr		man	himme	horm	-will	mr-hm	M
	B Pz-Aav v-	www	months.	m	him		m	mmm	mund	mm	manh	Munu	8 Pz-Aav	Amm	Imhour	m	M	him		www	mint	Munu	mym	-low	M
,	0 F4-Aav ~			m	m	~~~~~~~~~~~~~~~~~~~~~~~~~~~~~~~~~~~~~~~	~~~~~	~~~~~~~~~~~~~~~~~~~~~~~~~~~~~~~~~~~~~~	many	~~~~~~~~~~~~~~~~~~~~~~~~~~~~~~~~~~~~~~~		~~~~~~~~~~~~~~~~~~~~~~~~~~~~~~~~~~~~~~	~ 10 F4-Aav	~~~~~~~~~~~~~~~~~~~~~~~~~~~~~~~~~~~~~~~	m		mm	hum	~~~~	m	makan	n man	mm	minn	~
1	1 C4-Aav %	~~~~~~~~~~~~~~~~~~~~~~~~~~~~~~~~~~~~~~	~~~~~~~~~~~~~~~~~~~~~~~~~~~~~~~~~~~~~~	mm	m	~~~~~	-	~~~~~~~~~~~~~~~~~~~~~~~~~~~~~~~~~~~~~~	m	m		human	U 11 C4-Aav	A	when		-w	\	~~~~~~~~~~~~~~~~~~~~~~~~~~~~~~~~~~~~~~	mm	humm	d		my MM	r
3	2 P4-Aav '~		mont	mm	hal mun	~~~~~	-m	~~~~~~~~~~~~~~~~~~~~~~~~~~~~~~~~~~~~~~	n	M		Mr.m.	12 P4-Aav	Vuunna	m	m	M	~~~~~~~~~~~~~~~~~~~~~~~~~~~~~~~~~~~~~~		- www	Marine Marin	Maria	-Mm	-hum	h
3	3 02-Aav 5-	m	m man	mm	Martin	~~~~~~~~~~~~~~~~~~~~~~~~~~~~~~~~~~~~~~	-m	· ····································	mmy	m	munt	M	13 02-Aav	runne	how	nn	man	him	~~~~~~~~~~~~~~~~~~~~~~~~~~~~~~~~~~~~~~	- M.M	human	Name	-www.	-hum	Ar
,	4 A1-Aav			~~~~~	~~~~~		~~~~		~~~~~~~~~~~~~~~~~~~~~~~~~~~~~~~~~~~~~~~	~~~~~		~~~~~~~~~~~~~~~~~~~~~~~~~~~~~~~~~~~~~~~	- 14 A1-Aav		~~~~~		m	~~~~~~~~~~~~~~~~~~~~~~~~~~~~~~~~~~~~~~		~~~~~~~~~~~~~~~~~~~~~~~~~~~~~~~~~~~~~~~	~~~~~~~~~~~~~~~~~~~~~~~~~~~~~~~~~~~~~~	mun		mar	~
3	5 A2-Aav ~~	1.	 .	~~~~~~~~~~~~~~~~~~~~~~~~~~~~~~~~~~~~~~	1.	1.	1.	T. I			1.	~~~~~~~~~~~~~~~~~~~~~~~~~~~~~~~~~~~~~~~	, 15 A2-Aav		T.	1,	In I	1 1		l	mil.	1		li	Ĩ
	6 X1-X2 -	N	- In		-M	-ih	-M	all_al	1	n	- M		(16 x132	1	~n_	all a	M	1				N	- un		
	7 TI-PG1								~~~~~~~~~~~~~~~~~~~~~~~~~~~~~~~~~~~~~~~		m	~~~~~~	17 11-961		~~~~										
- 1	• PG2-12 M			-				~~~					M				-	• ~							
5							5						10 ₅ Scale 83%	5						5					
	SENS SOUV Pa x1	att. "Mon Rf ACFit. "OF	SENS '5 HF '35 Refer. 'OFF Rese	TC *0.1 CAL *50 x *OFF									SENS 50vV x1	Patt. "Mon Rf ACFit.	ISENS *5 OFF Refer. *C	HF "35 TC "0. OFF Reset "OFI	1 CAL *50]					googo	99.00	170107	ų.
	2 F3-Aav p	what when	huunun	www.ww	m	mm	hum		-Mary	mm-mp	warm www	and a hard	2 F3-Aav	My My	nomeh	when			inter the second	14414144144	4444144	Whitemark	Yaylowy	44444444	łł
3	3 C3-Aav 1	manan M	Northan	MMMM M	germand	rwww	hours		malmore	mm-m	Moren	mym	η 3 C3-Aav	pMMM.mml	~~~~~~~~~~~~~~~~~~~~~~~~~~~~~~~~~~~~~~	mmun	unnin	mun	minimum	Actionstations	Wanna	wand and a second	mapping	norman states	PH-
2	P3-Aav V	man Pu	Mmmm	wwww	mm	MMM	www.	~~~~~	-Jump	Mr.M.	www.www	www	√) 4 P3-Aav	mmm	more	~~~~	www	mann	war Work	why Mrs.	namhnan	manih	when	mercially	Ar
	5 01-Aav 14	and the second	www.www	www.w	www	MAMM	mmm	~~~~~~~~~~~~~~~~~~~~~~~~~~~~~~~~~~~~~~	mon	monto	warmsharms	mont	M S O1-Aav	Muman	MANNA	~~~~~~~~~~~~~~~~~~~~~~~~~~~~~~~~~~~~~~~	www.	www.wh	mennem?	www.wahn.	re her way	and an and an	my Munn	www.walan	M.
	S Fz-Aav p	when when	MMMMM	www.yv	mund	Marian	humb	m	mm	mm mp	Manna	wwww	6 Fz-Aav	s-man-1		~~~~~~~~~~~~~~~~~~~~~~~~~~~~~~~~~~~~~~				hut which which	hallenille	MIMM-MI	manin	Y MANY	ïÏĬ
	Cz-Aav 1	www.m.	Manana	MANN	num	a drive	MANAM	m	- Marine	mm Ma	MMMM	man / W							,		Minima		un Manna	watering	n ^m r
	B Pz-Asv V	www.Au	Munavar	www.h	with	Numm	mount	1	al mar	MM-MM	wwwwww	www.	A 8 Pz-Aav	MMM/Mm	MWWW N	www.	www.	Mun	wwwwww	handling	MAMMAN	W Salara Maria Maria	www.	My Markethe	h-ha
1	0 F4-Aav //	Mar No	www.www	~~~~~	- Manual A	- Andrews	Mannan .	~~~~	A ma	~~~~~~~~~~~~~~~~~~~~~~~~~~~~~~~~~~~~~~	يەسىر _م ەرەسىيىسى	······* "	in 10 F4-Aav	man	man	Annes	Sector and of	when y	sander haderly	Angerstand April	An Landala	and the part	In A MANY	*********	111
	1 C4-Aav	alexile a M	Marina Marina	Manakak	now and	Maria	MAJALAM		. A MWW	www.www.	Maral about	Man M	A 12 DE-ANV	Arrenter	Sur James	where where		an an an	Manappa		And what a h	Web-wo M	w. Almanda	an and	erre ante
							A 10 A 14 4 44 0																		
	2 P4-AUV V 3 02-AUV V	www	Mushin	Munan	www	Munu	Mum	~~~~~~~~~~~~~~~~~~~~~~~~~~~~~~~~~~~~~~	mount	Northand and	~~~~~~~~~~~~~~~~~~~~~~~~~~~~~~~~~~~~~~	when we	A 13 02-Aav	Manda	Marry	-mm	mmm	norm	n.mmmm	montana	Man Manana	south the the	ANY MANNA	HALPHARD	Ma
		when when when	valuentes VIIIIvantes	MAMMAN MAMMAN	Mond	MMMM	h h h h h h h h h h h h h h h h h h h			waln wh	ware and a contraction	www.how	∿ 13 O2-Aav √ 14 A1-Aav	Man and and and and and and and and and a	mm		vor Mary	non and	www.www.	mannahar	Muy hard your	north and the	and many	identers and the second	we
		wanneer war wanneer war wanneer war	nannan MMMMMM	MMMMM MMMMMM MMMMMM	month Marine	Mumm mmmmm mmmmm	WWWW WAANN WWWWW	~~~~~~~~~~~~~~~~~~~~~~~~~~~~~~~~~~~~~~	~~~~~~~~~~~~~~~~~~~~~~~~~~~~~~~~~~~~~~	nan ann		an share	√ 13 O2-Aav √ 14 A1-Aav √ 15 A2-Aav	seizur	e Marina	- 		anna anna anna anna anna anna anna ann	n/~~~~~~~~~~~~~~~~~~~~~~~~~~~~~~~~~~~~		an and and and	and a second a second a second a And and a second a s	an ana para	ingelagetegetegetege energiagetegetege essectertegetegetege	nne yeh
		MMM MM	v mer	Mananan waanan maanan Maanan	- In	MMMM 	nanne manne Muune	-Jr	- Vinn	non non	and the second		A 13 02-Aav √ 14 A1-Aav √ 15 A2-Aav ~ 16 ×1-52	seizur	и мали е мали мали мали мали мали мали мали мали	- - - - - - -		nnsonn unaire nunaire M	norman management Mal	month out	and the party and	underson and and material and	merchan Manakan	idadus dinasterio innesis anterio aaadrondussiasi L	w
			American A	1444444 1444444 1444444 144444 144444 144444 144444 144444 144444 144444 144444 144444 144444 144444 144444 144444 144444 144444 144444 144444 144444 144444 144444 144444 144444 144444 144444 144444 144444 144444 144444 144444 1444444	www.	MMMM 	www.			non and and and and and and and and and an	anner anner		A 13 02-Aav 14 A1-Aav 15 A2-Aav 16 X1-32 16 X1-32 17 T1-PG1	seizur	anna e Marian Marian Marian	- - - - - - - - - - - - - -	www.				and the second and a second and a 	10000000000000000000000000000000000000	~~~~~~~~~~~~~~~~~~~~~~~~~~~~~~~~~~~~~~	uning ang ang ang ang ang ang ang ang ang a	~~~~~~~~~~~~~~~~~~~~~~~~~~~~~~~~~~~~~~
			Alle and a second		man and a second and a second and a second a sec	MMMM 	ninne Ninne Ninne Ninne			hallen hallen marine and hallen hallen hallen nammer and hallen nammer and hallen nammer and hallen hallen nammer and hallen namme	and the second		 √13 O2-Aav √14 A1-Aav √15 A2-Aav √15 A2-Aav ~15 A2-Aav ~16 X1-X2 ~16 X1-X2 ~17 T1-PG1 √18 PG2-T2 	seizur	2 2 2 2 2 2 2 2 2 2 2 2 2 2 2 2 2 2 2	- Le	vormina 	~~~~~~~~~~~~~~~~~~~~~~~~~~~~~~~~~~~~~~	~~~~~~~~~~~~~~~~~~~~~~~~~~~~~~~~~~~~~~						
				Mananan Mananan Mananan Mananan Mananan Mananan Mananan	man and a second	Myanya mananana mananana manananana manananan	**************************************				and a second		 Λ, 13 Ο2-λαν Λ, 13 Ο2-λαν Λ, 14 Α1-Λαν Λ, 15 Α2-Λαν Π6 X7-X2 κ 17 Τ1-PG1 κ¹ 18 PG2-T2 M 10 #Scale 83% 	seizur	л Линир С С С С С С С С С С С С С С С С С С С	- Le	www.ww which		*****			444444 444		444,000 (000) (000	~~~~~~~~~~~~~~~~~~~~~~~~~~~~~~~~~~~~~~
	3 02-Aav W 4 A1-Aav m 5 A2-Aav U 6 X1-32 / 7 T1-PG1 W 8 PQ2-T2 m M 1 (cale 83% 0 - CENC					Mywyw monew Mywyw Mywyw Mywyw	WWWW.m www.ww M www.ww www.ww www.ww www.ww www.ww www.ww www.ww www.ww www.ww www.ww www.ww www.ww ww	-h-		how we want	and and a second		 √ 13 02-Aav √ 14 A1-Aav √ 14 A1-Aav √ 15 A2-Aav ~ 16 X7-32 ~ 16 X7-32 ~ 18 p02-72 — M 10 sScale 83% 	seizur			www.ww which w	nnsimm ntellettet	~~~~~~~~~~~~~~~~~~~~~~~~~~~~~~~~~~~~~~	······································		444444444			
	3 02-Aav W 4 A1-Aav m 5 A2-Aav U 6 X1-32 / 7 T1-PG1 W 8 PQ2-T2 m M 1 (cale 83% 0 - CENC		Image: State State Image: State Image: State Image: State Image: State Image: State Image: State Image: State Image: State		and a second	1144414 	**************************************						 √ 13 02-Aev √ 14 A1-Aev √ 14 A1-Aev √ 15 A2-Aev ← 16 X7-X2 ← 17 T1-PG1 √ 18 PG2-72 → M ← 10 sScale 83% SSGW S1 	Manufacture of the second seco	opproved the second sec	HF 75 TC 70.	vormina 	~~~~~~~~~~~~~~~~~~~~~~~~~~~~~~~~~~~~~~	**************************************	1		10000000000000000000000000000000000000			
	3 02-Aav W 4 A1-Aav m 5 A2-Aav U 6 X1-32 / 7 T1-PG1 W 8 PQ2-T2 m M 1 (cale 83% 0 - CENC		(((()				**************************************						 A 13 02-Aev A 14 A1-Aev A 15 A2-Aev A 15 A2-Aev B 71-F B 71-F	Automatical and a second and a	e e corrections	HE -36 TC 10									
	3 02-Aav W 4 A1-Aav m 5 A2-Aav U 6 X1-32 / 7 T1-PG1 W 8 PQ2-T2 m M 1 (cale 83% 0 - CENC					Month and a second	×/////////////////////////////////////						 A 13 02-Aev A 1-Aev A 1-Aev A 1-Aev A 15 A2-Aev A 15 A2-Aev A 15 A2-Aev B P02-72 M 10 eScale 83% Scale 83% Sc	Seizur		HE SS TC TO MARKET	1 CAL -501	~~~~~~~~~~~~~~~~~~~~~~~~~~~~~~~~~~~~~~							
	3 02-Aav W 4 A1-Aav m 5 A2-Aav U 6 X1-32 / 7 T1-PG1 W 8 PQ2-T2 m M 1 (cale 83% 0 - CENC						× × × ×						A 13 02-Aev 14 A1-Aev 15 A2-Aev 15 A2-Aev 15 A2-Aev 16 X7-07 18 P02-72 - M 10 x50ale 83% 5562 x1 - 2 F3-Aev - 4 P3-Aev	Seizur		HF 35 TC 70.	1 CAL - 50]			5					
	3 02-Aav W 4 A1-Aav m 5 A2-Aav U 6 X1-32 / 7 T1-PG1 W 8 PQ2-T2 m M 1 (cale 83% 0 - CENC						× ~ ~ ~ ~ ~ ~ ~ ~ ~ ~ ~ ~ ~ ~ ~ ~ ~ ~ ~						A 13 O2-Aev 14 A1-Aev 15 A2-Aev 16 X1-02 16 X1-02 18 PQ2-12 - M 10 SCole 83% Sour X1 - 2 F3-Aev - 3 C3-Aev - 4 P3-Aev - 5 O1-Aev - 5 C1-Aev												
	3 02-Aav W 4 A1-Aav m 5 A2-Aav U 6 X1-32 / 7 T1-PG1 W 8 PQ2-T2 m M 1 (cale 83% 0 - CENC						**************************************						A 13 O2-Aav 14 A1-Aav 15 A2-Aav 16 X1-X2 - 16 X1-X2 - 17 T1+PG1 18 PG2-72 - M Solvy - 17 T1+PG1 - 18 PG2-72 - M - 18 PG2-72 - 17 T1+PG1 - 18 PG2-72 - 17 T1+PG1 - 18 PG2-72 - 17 T1+PG1 - 18 PG2-72 - 18 PG2-72			HE SE TO SE	······································								
	3 024w // 4 Alder 9 // 4 Alder 9 // 6 // 10 // 1												 A 13 O2-Aav A 13 O2-Aav A A1-Aav A 15 A2-Aav B A2-Aav A 15 A2-Aav A 15 A2-Aav B PO2-12 M M 10 sCose B3% C 2 F3-Aav S O1-Aav S O1-Aav S O1-Aav C 2-Aav C 2-Aav S D2-Aav S D2-Aav S D1-Aav S D2-Aav S D1-Aav S D2-Aav S D2-Aav S D1-Aav S D2-Aav S D2-Aav S D1-Aav S D2-Aav S D2-S D2-S D2-S D2-S D2-S D2-S D2-S D2-	Seizur			. 04.30								
	3 02-Aav W 4 A1-Aav m 5 A2-Aav U 6 X1-32 / 7 T1-PG1 W 8 PQ2-T2 m M 1 (cale 83% 0 - CENC												A 13 Object A 13 Object A 14 Altaber A 15 Abber A 16 Altaber A 17 Table A 18 Abber B Altaber	Seizur			· · · · · · · · · · · · · · · · · · ·								
	3 024w // 4 Alder m 4 4 Alder m 5 5 A24w // 4 6 X327 // 7 TIAOI // 6 6 X327 // 7 TIAOI // 7 7 TIAOI // 7 7 TIAOI // 7 8 POAR // 7 8 POAR // 7 9 Coaw // 7 9 Coaw // 7 9 Poar // 7												A 13 ODAer A 13 ODAer A 14 ODAer A 15 ADAer - 16 ADAer - 17 ADAer - 18 ADAer - 10 ADAer												
	3 024w // 4 Alder m 4 4 Alder m 5 5 A24w // 4 6 X327 // 7 TIAOI // 6 6 X327 // 7 TIAOI // 7 7 TIAOI // 7 7 TIAOI // 7 8 POAR // 7 8 POAR // 7 9 Coaw // 7 9 Coaw // 7 9 Poar // 7												SENS 5007 2 F3-Aav 3 C3-Aav 4 P3-Aav 5 O1-Aav 7 C2-Aav 8 P2-Aav 10 F4-Aav												
	3 024w // 4 Alder m 4 4 Alder m 5 5 A24w // 4 6 X327 // 7 TIAOI // 6 6 X327 // 7 TIAOI // 7 7 TIAOI // 7 7 TIAOI // 7 8 POAR // 7 8 POAR // 7 9 Coaw // 7 9 Coaw // 7 9 Poar // 7												SENS 5007 2 F3-Aav 3 C3-Aav 4 P3-Aav 5 O1-Aav 7 C2-Aav 8 P2-Aav 10 F4-Aav												
	3 024w // 4 Alder m 4 4 Alder m 5 5 A24w // 4 6 X327 // 7 TIAOI // 6 6 X327 // 7 TIAOI // 7 7 TIAOI // 7 7 TIAOI // 7 8 POAR // 7 8 POAR // 7 9 Coaw // 7 9 Coaw // 7 9 Poar // 7												SENS 5007 2 F3-Aav 3 C3-Aav 4 P3-Aav 5 O1-Aav 7 C2-Aav 8 P2-Aav 10 F4-Aav	Seizur											
	3 024w // 4 Alder m 4 4 Alder m 5 5 A24w // 4 6 X327 // 7 TIAOI // 6 6 X327 // 7 TIAOI // 7 7 TIAOI // 7 7 TIAOI // 7 8 POAR // 7 8 POAR // 7 9 Coaw // 7 9 Coaw // 7 9 Poar // 7												SENS 5007 2 F3-Aav 3 C3-Aav 4 P3-Aav 5 O1-Aav 7 C2-Aav 8 P2-Aav 10 F4-Aav	seizur											
	3 024w // 4 Alder m 4 4 Alder m 5 5 A24w // 4 6 X327 // 7 TIAOI // 6 6 X327 // 7 TIAOI // 7 7 TIAOI // 7 7 TIAOI // 7 8 POAR // 7 8 POAR // 7 9 Coaw // 7 9 Coaw // 7 9 Poar // 7												SENS 5007 2 F3-Aav 3 C3-Aav 4 P3-Aav 5 O1-Aav 7 C2-Aav 8 P2-Aav 10 F4-Aav	seizur											
	3 024w // 4 Alder m 4 4 Alder m 5 5 A24w // 4 6 X327 // 7 TIAOI // 6 6 X327 // 7 TIAOI // 7 7 TIAOI // 7 7 TIAOI // 7 8 POAR // 7 8 POAR // 7 9 Coaw // 7 9 Coaw // 7 9 Poar // 7												SENS 5007 2 F3-Aav 3 C3-Aav 4 P3-Aav 5 O1-Aav 7 C2-Aav 8 P2-Aav 10 F4-Aav												
	3 024w // 4 Alder m 4 4 Alder m 5 5 A24w // 4 6 X327 // 7 TIAOI // 6 6 X327 // 7 TIAOI // 7 7 TIAOI // 7 7 TIAOI // 7 8 POAR // 7 8 POAR // 7 9 Coaw // 7 9 Coaw // 7 9 Poar // 7												SENS 5007 2 F3-Aav 3 C3-Aav 4 P3-Aav 5 O1-Aav 7 C2-Aav 8 P2-Aav 10 F4-Aav												
	3 024w // 4 Alder m 4 4 Alder m 5 5 A24w // 4 6 X327 // 7 TIAOI // 6 6 X327 // 7 TIAOI // 7 7 TIAOI // 7 7 TIAOI // 7 8 POAR // 7 8 POAR // 7 9 Coaw // 7 9 Coaw // 7 9 Poar // 7												SENS 5007 2 F3-Aav 3 C3-Aav 4 P3-Aav 5 O1-Aav 7 C2-Aav 8 P2-Aav 10 F4-Aav												
	3 02-447 M 4 4 1 444 7 4 4 4 1 44 4 4 4 4 4 4 4 4												SDNS SDN 2 1 SAA 2 SAAA 2 SAA 2 SAAA 3 SAA 3 SAA 3 SAA 3 SAA 3 SAAA 3 SAA 3 SAA 3 SAA 3 SAA 3 SAA 3 SA												
	3 02-447 M 4 4 3 4 4 4 3 4 4 4 3 4 4 4 3 4 4 4 4					in a		ar old					5000 31 31 32 34 34 34 34 34 34 34 34 34 34 34 34 34												
RE 10 e se has	3 0244 (1) 4 1) 5 5 2) 5 5 2) 5 5 2) 6 7) 7 7) 6 2) 7 7) 6 2) 7 7) 6 2) 7 7) 7 7) 7 7) 8 2) 7 7) 8 2) 7 7) 8 2) 7 7) 8 2) 7 7) 8 2) 7 7) 8 2) 9 2)		nasal a	sperg	illosis	and	12 ye recen	t clus	ster se	izures	. Refere	strating	Element 2 173-44 3 Charty 4 173-44 5 Charty 6 173-44 7 Chart 7 Chart 8 Phate 7 Chart 8 Phate 7 Chart 8 Phate 10 That 10 That 10 Data 10 Data	ution o ge HF	f GPE	Cs to c, sen	a fo	cal se	eizure,	• • • • • • • • • • • • •	pontan,	rrows)	progr	ressive	e

supportive of an ictal pattern, while lower frequency (<1 Hz), simpler PDs might be less likely to be associated with seizures, however, a patient's location on the IIC is not static. The presence of PDs on EEG seems to indicate a brain "on the edge:" whether on the edge of further decline or the edge of recovery is dependent on many factors.

This report illustrates that PDs occur in veterinary medicine and have the same features as those in human medicine. Next steps in veterinary medicine will be evaluating if the presence of PDs on EEG is correlated with clinical or electrographic seizure or status epilepticus, specific diagnoses, signalments, and outcomes. Optimally, we would learn which patterns and trends might benefit from treatment, and if that treatment improves patient outcome.

Author contributions

DW, WB, MK, and KT contributed to the conception of the study. DW, WB, and MK selected EEG cases. KT, MK, and WB organized clinical information. MK wrote the first draft of the manuscript. All authors contributed to manuscript revision, read, and approved the submitted version.

Acknowledgments

The authors are grateful to Mark M. Stecker for his assistance in interpretation of BVNS EEGs.

Conflict of interest

The authors declare that the research was conducted in the absence of any commercial or financial relationships

References

1. Foreman B, Claassen J, Khaled KA, Jirsch J, Alschuler DM, Wittman J, et al. Generalized periodic discharges in the critically ill: a case-control study of 200 patients. *Neurology.* (2012) 79:951–60. doi: 10.1212/WNL.0b013e3182735cd7

2. Zafar SF, Subramaniam T, Osman G, Herlopian A, Struck AF. Electrographic seizures and ictal-interictal continuum (IIC) patterns in critically ill patients. *Epilepsy Behav.* (2020) 106:107037. doi: 10.1016/j.yebeh.2020.107037

3. Chatrian GE, Shaw C-M, Leffman H. The significance of periodic lateralized epileptiform discharges in EEG: an electrographic, clinical and pathological study. *Electroenceph Clin Neurophysiol.* (1964) 17:177–93. doi: 10.1016/0013-4694(64)90149-X

4. Chatrian GE. An EEG pattern: pseudo-rhythmic recurrent sharp waves. Its relationships to local cerebral anoxia and hypoxia. *Electroenceph Clin Neurophysiol.* (1961) 13:144.

5. Witsch J, Frey H-P, Schmidt JM, Velazquez A, Falo CM, Reznik M, et al. Electroencephalographic periodic discharges and frequencydependent brain tissue hypoxia in acute brain injury. *JAMA Neurol.* (2017) 74:301-9. doi: 10.1001/jamaneurol.2016.5325

6. Rodriguez Ruiz A, Vlachy J, Lee JW, Gilmore EJ, Ayer T, Haider HA, et al. Association of periodic and rhythmic electroencephalographic patterns with seizures in critically ill patients. *JAMA Neurol.* (2017) 74:181–8. doi: 10.1001/jamaneurol.2016.4990

7. Husari KS, Ritzl EK. Anesthesia-Associated periodic discharges. J Clin Neurophysiol. (2022) 39:289–94. doi: 10.1097/WNP.00000000000779

8. Schwartz MS, Prior PF, Scott DF. The occurrence and evolution in the EEG of a lateralized periodic phenomenon. *Brain*. (1973) 96:613–22. doi: 10.1093/brain/96.3.613

9. Walsh JM, Brenner RP. Periodic lateralized epileptiform discharges – long-term outcome in adults. *Epilepsia*. (1987) 28:533–6. doi: 10.1111/j.1528-1157.1987.tb03684.x

10. Pohlmann-Eden B, Hoch DB, Cochius JI, Chiappa KH. Periodic lateralized epileptiform discharges – a critical review. J Clin Neurophysiol. (1996) 13:519–30. doi: 10.1097/00004691-199611000-00007

11. García-Morales I, García MT, Galán-Dávila L, Gómez-Escalonilla C, Saiz-Díaz R, Martínez-Salio A, et al. Periodic lateralized epileptiform discharges: etiology, clinical aspects, seizures, and evolution in 130 patients. *J Clin Neurophysiol.* (2002) 19:172–7. doi:10.1097/00004691-200203000-00009

12. Hirsch LJ, Brenner RP, Drislane FW, So E, Kaplan PW, Jordan KG, et al. The ACNS subcommittee on research terminology for continuous EEG monitoring: proposed standardized terminology for rhythmic and periodic EEG patterns encountered in critically ill patients, *J Clin Neurophysiol.* (2005) 22:128–35. doi: 10.1097/01.WNP.0000158701.89576.4C

13. Hirsch LJ, LaRoche SM, Gaspard N, Gerard E, Svoronos A, Herman ST, et al. American clinical neurophysiology society's standardized critical care EEG terminology: 2012 version. *J Clin Neurophysiol.* (2013) 30:1–27. doi: 10.1097/WNP.0b013e3182784729

that could be construed as a potential conflict of interest.

Publisher's note

All claims expressed in this article are solely those of the authors and do not necessarily represent those of their affiliated organizations, or those of the publisher, the editors and the reviewers. Any product that may be evaluated in this article, or claim that may be made by its manufacturer, is not guaranteed or endorsed by the publisher.

Supplementary material

The Supplementary Material for this article can be found online at: https://www.frontiersin.org/articles/10.3389/fvets.2023. 1037404/full#supplementary-material

SUPPLEMENTARY FIGURE 1 UC Davis electrode placement and montage.

SUPPLEMENTARY FIGURE 2

Bush Veterinary Neurology Service electrode placement and montage.

14. Hirsch LJ, Fong MWK, Leitinger M, LaRoche SM, Beniczky S, Abend NS, et al. American clinical neurophysiology society's standardized critical care EEG terminology: 2021 version. *J Clin Neurophysiol.* (2021) 38:1–29. doi: 10.1097/WNP.0000000000000806

15. ACNS. Standardized Critical Care EEG Terminology Training Module--2021 Version (2022). Available online at: https://www.acns.org/research/critical-care-eeg-monitoring-research-consortium-ccemrc/education (accessed July 2022).

16. Lin L, Drislane FW. Lateralized periodic discharges: a literature review. J Clin Neurophysiol. (2018) 35:189–98. doi: 10.1097/WNP.00000000000448

17. Sully KE, Husain AM. Generalized periodic discharges: a topical review. J Clin Neurophysiol. (2018) 35:199–207. doi: 10.1097/WNP.000000000000460

18. Bahamon-Dussan JE, Celesia GG, Grigg-Damberger MM. Prognostic significance of EEG triphasic waves in patients with altered state of consciousness. *J Clin Neurophysiol.* (1989) 6:313–9. doi: 10.1097/00004691-198910000-00002

19. Stecker MM, Cheung AT, Pochettino A, Kent GP, Patterson T, Weiss SJ, et al. Deep hypothermic circulatory arrest: effects of cooling on electroencephalogram and evoked potentials. *Ann Thorac Surg.* (2001) 71:14–21. doi: 10.1016/S0003-4975(00)01592-7

20. Kearse LA Jr, Koski G, Husain MV, Philbin DM, McPeck K. Epileptiform activity during opioid anesthesia. *Electroencephalogr Clin Neurophys.* (1993) 87:374–9. doi: 10.1016/0013-4694(93)90150-T

21. Sonkajärvi E, Rytky S, Alahuhta S, Suominen K, Kumpulainen T, Ohtonen P, et al. Epielptiform and periodic EEG activities induced by rapid sevoflurane anaesthesia induction. *Clin Neurophys.* (2018) 71:638–45. doi: 10.1016/j.clinph.2017.12.037

22. Kalamangalam GR, Pohlmann-Eden B. Ictal-Interictal continuum. J Clin Neurophysiol. (2018) 35:274–8. doi: 10.1097/WNP.00000000000447

23. Koren JP, Herta J, Pirker S, Fürbass F, Hartmann M, Kluge T. Rhythmic and periodic EEG patterns of 'ictal-interictal uncertainty' in critically ill neurological patients. *Clin Neurophys.* (2016) 127:176–181. doi: 10.1016/j.clinph.2015.09.135

24. Rubinos C, Reynolds AS, Claassen J. The ictal-interictal continuum: to treat or not to treat (and how)? *Neurocrit Care.* (2018) 29:3–8. doi: 10.1007/s12028-017-0477-5

25. Wrzosek M, Ives JR, Karczewski M, Dziadkowiak E, Gruszka E. The relationship between epileptiform discharges and background activity in the visual analysis of electroencephalographic examinations in dogs with seizures of different etiologies. *Vet J.* (2017) 222:41–51. doi: 10.1016/j.tvjl.2017.03.003

26. Holliday TA, Williams DC. Interictal paroxysmal discharges in the electroencephalograms of epileptic dogs. *Clin Techniques in Small Animal Pract.* (1998) 13:132–43. doi: 10.1016/S1096-2867(98)80034-0

27. De Risio L, Bhatti S, Munana K, Penderis J, Stein V, Tipold A, et al. International veterinary epilepsy task force consensus proposal: diagnostic approach to epilepsy in dogs. *BMC Vet Res.* (2015) 11:148. doi: 10.1186/s12917-015-0462-1

28. Raith K, Steinberg T, Fischer A. Continuous electroencephalographic monitoring of status epilepticus in dogs and cats: 10 patients (2004-2005). *J Vet Emerg Crit Care.* (2010) 20:446–55. doi: 10.1111/j.1476-4431.2010.00544.x

29. Cuff DE, Bush WW, Stecker MM, Williams DC. Use of continuous electroencephalography for diagnosis and monitoring of treatment of nonconvulsive status epilepticus in a cat. *J Am Vet Med Assoc.* (2014) 244:708–14. doi: 10.2460/javma.244.6.708

30. Granum LK, Bush WW, William DC, Stecker MM, Weaver CE, Werre SR. Prevalence of electrographic seizure in dogs and cats undergoing electroencephalography and clinical characteristics and outcome for dogs and cats with and without electrographic seizure: 104 cases (2009-2015). *J Am Vet Med Assoc.* (2019) 254:967–73. doi: 10.2460/javma.254.8.967

31. James FMK, Cortez MA, Monteith G, Jokinen TS, Sanders S, Wielaender F, et al. Diagnostic utility of wireless video-electroencephalography in unsedated dogs. *J Vet Intern Med.* (2017) 31:1469–76. doi: 10.1111/jvim.14789

32. Holliday TA, Williams DC. Clinical electroencephalography in dogs. *Vet Neurol Neurosurg.* (1999) 1. Available online at: https://www.vin.com/apputil/content/defaultadv1.aspx?id=3857017&pid=11157 (accessed September 2022).

33. Holliday TA, Williams DC. Advantages of digital electroencephalography in veterinary medicine. *Vet Neurol Neurosurg.* (2001) 3. Available online at: https://www.vin.com/apputil/content/defaultadv1.aspx?pId=11157&catId=29694&id=3859460&ind=21&objTypeID=17 (accessed September 2022).

34. Lothman EW, Bertram EH, Bekenstein JW, Perlin JB. Self-sustaining limbic status epilepticus induced by 'continuous' hippocampal stimulation: electrographic and behavioral characteristics. *Epilepsy Res.* (1989) 3:107–19. doi: 10.1016/0920-1211(89)90038-7

35. Sainju RK, Manganas LN, Gilmore EJ, Petroff OA, Rampal N, Hirsch LJ, et al. Clinical correlates and prognostic significant of lateralized periodic discharges in patients without acute or progressive brain injury: a case-control study. *J Clin Neurophys.* (2015) 32:495–500. doi: 10.1097/WNP.000000000000206

36. Brenner RP, Schaul N. Periodic EEG patterns: classification, clinical correlation, and pathophysiology. *J Clin Neurophys.* (1990) 7:249-67. doi: 10.1097/00004691-199004000-00007

37. Mora M, Cagle TT, Peartree N, Ebinger K. Lateralized periodic discharges detected and described via intraoperative neuromonitoring. *The Neurodiagnost J.* (2022) 62:81–6. doi: 10.1080/21646821.2022.2060012

38. Bunford N, Andics A, Kis A, Miklosi A, Gacsi M. *Canis familiaris* as a model for non-invasive comparative neuroscience. *Trends Neurosci.* (2017) 40:438–52. doi: 10.1016/j.tins.2017.05.003

39. Gurvitch AM, Ginsburg DA. Types of hypoxic and posthypoxic delta activity in animals and man. *Electroenceph Clin Neurophys.* (1977) 42:297–308. doi: 10.1016/0013-4694(77)90167-5

40. Schaul N. Pathogenesis and significance of abnormal nonepileptiform rhythms in the EEG. J Clin Neurophys. (1990) 7:229–48. doi: 10.1097/00004691-199004000-00006

41. Orta DSJ, Chiappa KH, Quiroz AZ, Costello DJ, Cole AJ. Prognostic implications of periodic epileptiform discharges. *Arch Neurol.* (2009) 66:985-91. doi: 10.1001/archneurol.2009.137

42. Kalamangalam GP, Slater JD. Periodic lateralized epileptiform discharges and after discharges: common dynamic mechanisms. *J Clin Neurophys.* (2015) 32:331–40. doi: 10.1097/WNP.00000000000173

43. Shen Z, Zhang H, Cao Z, Yan L, Zhao Y, Du L, et al. Transition dynamics and optogenetic controls of generalized periodic epileptiform discharges. *Neural Networks.* (2021) 149:1–17. doi: 10.1016/j.neunet.2022.01.022

44. Fernandez-Torre JL, Kaplan PW. Triphasic waves: historical overview of an unresolved mystery. *J Clin Neurophys.* (2021) 38:399–409. doi: 10.1097/WNP.0000000000000809

45. Foreman B. Can we distinguish triphasic waves from other generalized periodic discharges? Do we need to? *J Clin Neurophys.* (2021) 38:362–5. doi: 10.1097/WNP.000000000000765

46. Bickford RG, Butt RH. Hepatic coma: the electroencephalographic pattern. J Clin Invest. (1955) 34:790–9. doi: 10.1172/JCI103134

47. Zhang K, Xu S, Zhou Y, Su T. Case report: triphasic waves in a 9-year-old girl with anti-NMDAR encephalitis. *Front Neurol.* (2022) 13:819209. doi: 10.3389/fneur.2022.819209

48. Foreman B, Mahulikar A, Tadi P, Claassen J, Szaflarski J, Halford JJ, et al. Generalized periodic discharges and "triphasic waves": A blinded evaluation of inter-rater agreement and clinical significance. *Clinical Neurophys.* (2016) 127:1073–80. doi: 10.1016/j.clinph.2015.07.018

49. Herlopian A, Struck AF, Rosenthal E, Westover BM. Neuroimaging correlates of periodic discharges. *J Clin Neurophys.* (2018) 25:279–94. doi: 10.1097/WNP.00000000000466

50. Shvarts V, Zoltay G, Bowyer SM, Sillgitt A, Moran JE, Mason K, et al. Periodic discharges: insight from magnetoencephalography. *J Clin Neurophys.* (2017) 34:196–207. doi: 10.1097/WNP.00000000000356

51. Heiniger P, El-Koussy M, Schindler K, Lövblad K, Kiefer C, Oswald H, et al. Diffusion and perfusion MRI for the localization of epileptogenic foci in drug resistant epilepsy. *Neuroradiology.* (2000) 44:475–80. doi: 10.1007/s00234-002-0785-z

52. Narayanan J. Can diffusion-weighted imaging be used as a tool to predict seizures in patients with PLEDs? *Epileptic Disord.* (2016) 18:440–6. doi: 10.1684/epd.2016.0868

53. Nagendran A, McConnell JF, De Risio L, Jose-Lopez R, Quintana RG, Robinson K, et al. Peri-ictal magnetic resonance imaging characteristics in dogs with suspected idiopathic epilepsy. *J Vet Intern Med.* (2021) 35:1008–17. doi: 10.1111/jvim.16058

54. Maseo C, Sánchez-Masian D, Ródenas S, Font C, Morales C, Domínguez E, et al. Prevalence, distribution, and clinical associations of suspected postictal changes on brain magnetic resonance imaging in epileptic dogs. *J Am Vet Med Assoc.* (2022) 260:71–81. doi: 10.2460/javma.21.02.0088

55. Osman G, Rahangdale R, Britton JW, Gilmore EJ, Haider HA, Hantus S, et al. Bilateral independent periodic discharges are associated with electrographic seizures and poor outcome: a case-control study. *Clin Neurophysiol.* (2018) 129:2284–9. doi: 10.1016/j.clinph.2018.07.025

56. Lewis DW, Johnson EL. Prognosis of periodic and rhythmic patterns in adult and pediatric populations. *J Clin Neurophys.* (2018) 35:303–9. doi: 10.1097/WNP.00000000000442

57. Pedersen GL, Rasmussen SB, Gyllenborg J, Benedek K, Lauritzen M. Prognostic value of periodic electroencephalographic discharges for neurological patients with profound disturbances of consciousness. *Clin Neurophysiol.* (2012) 124:44–51. doi: 10.1016/j.clinph.2012.06.010

58. Chong DJ, Hirsch LJ. Which EEG patterns warrant treatment in the critically ill? Reviewing the evidence for treatment of periodic epileptiform discharges and related patterns. *J Clin Neurophys.* (2005) 22:79–91. doi: 10.1097/01.WNP.0000158699.78529.AF