Check for updates

OPEN ACCESS

EDITED BY Jaimo Ahn, University of Michigan, United States

REVIEWED BY Ulunay Kanatli, Gazi University, Türkiye Carlo Biz, University of Padua, Italy

*CORRESPONDENCE Hossein Saremi

⊠ Hosseinsaremi.shoulder@gmail.com

SPECIALTY SECTION This article was submitted to Orthopedic Surgery, a section of the journal Frontiers in Surgery

RECEIVED 01 May 2022 ACCEPTED 23 January 2023 PUBLISHED 15 March 2023

CITATION

Saremi H and seifrabiei M (2023) Subscapularis tendon tear classification and diagnosis: A systemic review and meta-analysis. Front. Surg. 10:916694. doi: 10.3389/fsurg.2023.916694

COPYRIGHT

© 2023 Saremi and seifrabiei. This is an openaccess article distributed under the terms of the Creative Commons Attribution License (CC BY). The use, distribution or reproduction in other forums is permitted, provided the original author(s) and the copyright owner(s) are credited and that the original publication in this journal is cited, in accordance with accepted academic practice. No use, distribution or reproduction is permitted which does not comply with these terms.

Subscapularis tendon tear classification and diagnosis: A systemic review and meta-analysis

Hossein Saremi^{1*} ^(D) and Mohamadali seifrabiei²

¹Department of Orthopedics, Faculty of Medicine, Hamadan University of Medical Sciences, Hamadan, Iran, ²Social Medicine Department, Community Medicine Specialist, Faculty of Medicine, Hamadan University of Medical Sciences, Hamadan, Iran

Background: In the current study, we performed a systematic review and metaanalysis regarding the comparison of accuracy, sensitivity, and specificity of the techniques in diagnosing SSC tendon tears. Also, we performed a systematic review of the classification of SSC tendon tears.

Methods: English language, peer-reviewed journal publications from the first date available to March 2022 were extracted by searching PubMed and Web of Science databases. A forest plot was used to graphically show the results of pooled sensitivity, specificity, and accuracy of different diagnostic modalities.

Results: There were six studies on using MRI to diagnose subscapularis tendon tears, five studies on MRI, four studies on clinical examination, one on ultrasonography, and one on CT arthrography. Pooled sensitivity values for MRI, MRA, clinical examination, ultrasonography, and CT arthrography were 0.71 (CI: 0.54; 0.87), 0.83 (0.77; 0.88), 0.49 (0.31; 0.67), 0.39 (0.29; 0.51), and 0.90 (0.72–0.97), respectively. The pooled specificity values for MRI, MRA, clinical examination, ultrasonography, and CT arthrography were 0.93 (CI: 0.89; 0.96), 0.86 (0.75; 0.93), 0.89 (0.73; 0.96), 0.93 (0.88; 0.96), and 0.90 (0.69; 0.98), respectively. The pooled diagnostic accuracy values for MRI, MRA, clinical examination, ultrasonography were 0.84 (CI: 0.80; 0.88), 0.85 (0.77; 0.90), 0.76 (0.66; 0.84), 0.76 (0.70; 0.81), and 0.90 (0.78; 0.96), respectively.

Conclusion: According to our systematic review and meta-analysis, MR arthrography was the most accurate in diagnosing subscapularis tears. MR arthrography was the most sensitive, and MRI and ultrasonography were the most specific in detecting subscapularis tears.

KEYWORDS

subscapularis tendon tear, MRI, MR arthrography, ultrasonography, clinical examination, CT arthrography

Background

The rotator cuff muscle group is formed by the subscapularis (SSC) muscle, supraspinatus muscle, infraspinatus muscle, and teres minor muscle at the posterior scapular region. The SSC muscle originates from the subscapularis fossa of the scapula, inserts into the lesser tubercle of the humerus, and is innervated by the superior and inferior subscapular nerves. The SSC muscle is the largest component of the aforementioned rotator cuff; it is responsible for the elevation and internal rotation of the shoulder and has a crucial role in stabilizing the glenohumeral joint (1). As the subscapularis tendon tear is a prevalent painful condition followed by a significant loss of function, timely diagnosis and management of this condition are of crucial importance (2). Until now, several classifications have been proposed by Fox et al., Lyons, Lafosse et al., and Touissant et al. (3–6). However, there is no consensus regarding the classification of this condition, which may hinder clinical evaluation, diagnosis, and management.

The most sensitive and specific clinical examinations to assess an SCC tendon tear are the lift-off test, the belly-press test, and the bearhug test. Increased external rotation compared to normal shoulder rotation and weakness in internal rotation also help in the diagnosis (7). Although these tests are essential for the diagnosis of SSC tendon tears, various imaging modalities such as magnetic resonance imaging (MRI), computed tomography (CT) scanning, magnetic resonance arthrography (MRA), and ultrasonography (US) may also be indicated (8). Since the SCC plays a crucial role in shoulder function, evaluating diagnostic modalities is of great significance. Misdiagnosed SSC tendon tears may result in unbalanced force, persistent shoulder pain, and weakness even after cuff repair (9). The gold standard diagnostic test for SSC tendon tears is arthroscopy, which helps the physician precisely evaluate the humeral and glenoid aspects of the joint space (10). As arthroscopy is an invasive, technically demanding, and expensive technique, using the aforementioned clinical assessments and imaging modalities can replace the necessity of performing an arthroscopy to diagnose SCC tendon tears. While several studies have provided evidence-based guidelines for the examination, diagnosis, and management of SSC tendon tears, no previous systematic review and meta-analysis studies have evaluated the diagnostic accuracy of MRI, MRA, CT scanning, US, and clinical assessments in the diagnosis of SSC tendon tears. Also, as mentioned earlier in the manuscript, a consensus regarding the classification of SSC tendon tears is still lacking.

In the current study, we performed a systematic review and metaanalysis regarding the comparison of accuracy, sensitivity, and specificity of these techniques in diagnosing SSC tendon tears. Also, we performed a systematic review of the classification of SSC tendon tears.

Methods

We conducted a systematic review of the pieces of evidence for the diagnosis of subscapular tears with different diagnostic tools and studies on classification methods for subscapular tears. English language, peer-reviewed journal publications from the first date available to March 2022 were extracted by searching PubMed and Web of Science databases. The combination of the following search terms was used: subscapularis tear, diagnosis, and classification. After removing duplicate studies, the retrieved records were screened for title and abstract. The full text of eligible studies, selected from the previous step, was screened and reviewed. The data of interest were the sensitivity, specificity, and accuracy of different diagnostic tools in subscapularis tendon tears.

The eligible studies were observational studies (cross-sectional and cohort studies) on the diagnostic accuracy of imaging modalities and clinical assessments in subscapularis tendon tears. We excluded the studies that have one or more of the following criteria: (1) studies that were on rotator cuff tendons other than the subscapularis tendon (e.g., supraspinatus); (2) systematic reviews, meta-analysis studies, reviews, case reports, case series, and gray literature; (3) studies with no control group; (4) studies where the number of patients with subscapularis tendon tears was not specified; and (5) full text in any language other than English. For meta-analysis, we also excluded studies as reference tests other than arthroscopy (e.g., MRI or MR arthrography) because arthroscopy is the gold standard for diagnosing subscapularis tendon tears.

For data analysis, we used a meta package in R statistical software (version 4.1.1). The sensitivity, specificity, and accuracy of different diagnostic tests were calculated with a 95% confidence interval (CI). Sensitivity was considered as true-positive cases divided by total patients with a subscapularis tendon tear; specificity was considered as true-negative cases divided by total cases with an intact subscapularis tendon (confirmed by arthroscopy). Accuracy was considered as true-positive and true-negative cases divided by total subjects in the study. The random-effects model was used for calculating pooled sensitivity, specificity, and accuracy. In this study, subgroup analysis was used to report pooled sensitivity, specificity, and accuracy for different diagnostic tools. The forest plot was used to graphically represent the results of calculated pooled sensitivity, specificity, and accuracy for different subgroups. The I^2 statistic was used to evaluate the heterogeneity in the included studies for each subgroup.

Results

The flow diagram of selected studies is shown in Figure 1. After reming duplicate records, 305 studies retrieved from online databases were screened for title andabstract. Thirty-two studies accomplished the inclusion criteria for full-text review. Six studies were excluded, leading to a final inclusion of 26 studies. The characteristics of the selected studies are presented in Table 1. Among them, seven studies were on the classification of the subscapularis tendon tear and 19 studies were on the diagnosis of subscapularis tendon tear. One study was excluded from meta-analysis because the reference test was MRI and not arthroscopy. Eighteen studies were included in our meta-analysis, and of 2,593 total subjects, 892 had subscapularis tendon tears.

Accuracy of different types of methods in the diagnosis of subscapularis tendon tears

There were six studies on using MRI to diagnose subscapularis tendon tears, five studies on MRI, four studies on clinical examination, one on ultrasonography, and one on CT arthrography. As shown in **Figure 2**, the pooled sensitivity values for MRI, MRA, clinical examination, ultrasonography, and CT arthrography were 0.71 (CI: 0.54; 0.87), 0.83 (0.77; 0.88), 0.49 (0.31; 0.67), 0.39 (0.29; 0.51), and 0.90 (0.72–0.97), respectively. The I^2 statistic for each subgroup is shown in **Figure 2**. The pooled specificity values for MRI, MRA, clinical examination, ultrasonography, and CT arthrography were 0.93 (CI: 0.89; 0.96), 0.86 (0.75; 0.93), 0.89 (0.73; 0.96), 0.93 (0.88; 0.96), and 0.90 (0.69; 0.98), respectively. The I^2 statistic for each subgroup is shown in **Figure 3**. The pooled diagnostic accuracy values for MRI, MRA, clinical examination, and CT arthrography were 0.84 (CI: 0.80; 0.88), 0.85 (0.77; 0.90), 0.76 (0.66; 0.84), 0.76 (0.70; 0.81), and 0.90

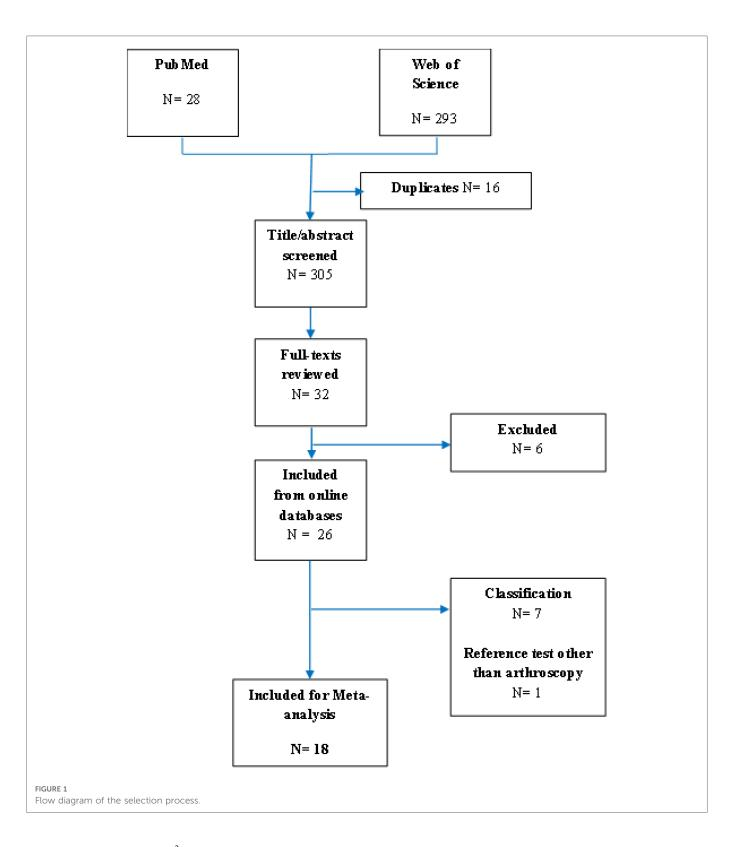

(0.78; 0.96) respectively. The I^2 statistic for each subgroup is shown in Figure 4.

Discussion

Classification of subscapularis tendon tears

Seven studies were found on the classification of subscapularis tendon tears (3-6, 29, 30). The different classification types are listed in Table 2.

To our knowledge, this is the first systematic review and metaanalysis comparing the accuracy of different methods in diagnosing subscapularis tears. Our systematic review and meta-analysis showed that MR arthrography and CT arthrography were the most accuracte in diagnosing subscapularis tears, with accuracy values of 85% and 90%, respectively. However, there was only one study on

TABLE 1 Characteristics of included studies.

Author	Year	Study design	Diagnosis modality	Mean age	Number of patients	STT	TP	TN	FP	FN	Reference test
MR arthrograp	hy										
Khil ^a (11)	2020	Retrospective	MRA	63.1	180	31	27	146	3	4	Arthroscopy
Khil ^b (11)	2020	Retrospective	MRA	62.8	241	92	68	121	28	24	Arthroscopy
Jung ^c (12)	2017	Retrospective	MRA	57	84	30	24	39	15	6	Arthroscopy
Jung ^d (12)	2017	Retrospective	MRA	56	83	40	30	38	5	10	Arthroscopy
Oh (13)	2009	Prospective	MRA	55	36	21	17	12	3	4	Arthroscopy
Choo ^e (14)	2012	Retrospective	MRA	57.9	49	21	19	20	8	2	Arthroscopy
Choo ^f (14)	2012	Retrospective	MRA	57.9	49	21	19	19	9	2	Arthroscopy
Lee (15)	2014	Retrospective	MRA	Median: 54	112	67	60	43	2	7	Arthroscopy
MRI			_								_
Saremi (16)	2019	Retrospective	MRI	57.67	85	41	16	44	0	25	Arthroscopy
Atinga (17)	2021	Retrospective	MRI	56	55	19	12	34	2	7	Arthroscopy
Lee (18)	2019	Retrospective	MRI	Median: 57	112	67	51	43	2	16	Arthroscopy
Gyftopoulos (19)	2013	Retrospective	MRI	48	244	25	20	199	20	5	Arthroscopy
Malavolta (20)	2016	Retrospective	MRI	NA	93	50	39	37	6	11	Arthroscopy
Matsushita ^g (21)	2022	Retrospective	MRI	NA	196	53	24	138	5	28	Arthroscopy
Matsushita ^h (21)	2022	Retrospective	MRI	NA	196	53	49	126	17	4	Arthroscopy
Clinical examir	ation		1	-					1		1
Bartsch (22)	2010	Prospective	Clinical examination	58	50	15	6	23	6	9	Arthroscopy
Somerville (23)	2014	Prospective	Clinical examination	46	139	19	4	105	4	15	Arthroscopy with MRA
Lin (24)	2015	Prospective	Clinical examination	51	235	78	47	85	39	31	Arthroscopy
Takeda (25)	2016	Prospective	Clinical examination	65	130	46	30	69	4	16	Arthroscopy
Yoon (26)	2013	Retrospective	Clinical examination	57	312	133	16	179	0	117	MRI
Ultrasonograpł	ıy										
Narasimhan (27)	2016	Retrospective	Ultrasonography	NA	236	74	29	151	11	45	Arthroscopy
CT arthrograph	ıy	·	·								·
Asmar (28)	2020	Prospective	CT arthrography	54.1	50	29	26	19	2	3	Arthroscopy

MRI, magnetic resonance imaging; MRA, magnetic resonance arthrography; STT, subscapularis tendon tear; TP, true positive; TN, true negative; FP, false positive; FN, false negative.

^aFull-thickness tear. ^bPartial thickness tear.

^cAnterior approach.

^dPosterior approach.

^eTwo dimensional.

^fThree dimensional.

^gcMRI.

^hrMRI.

Study	Events	Total			Proportion	95%-C
Diagnosis modality	r = MRI					
Saremi	16	41		—	0.39	[0.24; 0.55
Atinga	12	19			0.63	[0.38; 0.84
Lee	51	67				[0.64; 0.86
Gyftopoulos	20	25				[0.59, 0.93
Malavolta	39	50		— <u> </u>		0.64; 0.88
Matsushita (e)	24	52				0.32; 0.61
Matsushita (f)	49	53				0.82; 0.98
Random effects mo	del	307				[0.54; 0.83]
Heterogeneity: $I^2 = 86\%$	6, τ ² = 0.7460,	p < 0.01				
Diagnosis modality	r = MRA					
Khil (a)	27	31			- 0.87	[0.70; 0.96
Khil (b)	68	92				[0.64; 0.83
Jung (c)	24	30				[0.61; 0.92
Jung (d)	30	40			0.75	[0.59; 0.87
Lee	60	67			0.90	[0.80; 0.96
Oh	17	21			- 0.81	[0.58; 0.95
Choo (g)	19	21			• 0.90	[0.70; 0.99
Choo (h)	19	21		+		[0.70; 0.99
Random effects mo		323		\diamond	0.83	[0.77; 0.88]
Heterogeneity: $I^2 = 30\%$	6, τ ² = 0.0867,	p = 0.19				
Diagnosis modality	r` = Clinical e	xaminat	ion			
Bartsch	6	15			0.40	[0.16; 0.68
Somerville	4	19 —	•		0.21	[0.06; 0.46
Lin	47	78	-		0.60	[0.49; 0.71
Takeda	30	46		•		[0.50; 0.79
Random effects mo		158			0.49	[0.31; 0.67]
Heterogeneity: $I^2 = 74\%$	6, τ ² = 0.3827,	p < 0.01				
Diagnosis modality						
Narasimhan	29			-		[0.28; 0.51
Random effects mo		74		-	0.39	[0.29; 0.51]
Heterogeneity: not appl	icable					
Diagnosis modality				_		
Asmar	26	29				[0.73; 0.98
Random effects mo		29			0.90	[0.72; 0.97]
Heterogeneity: not appli	icable					
Random effects mo		891			0.73	[0.63; 0.81]
Heterogeneity: I ² = 84% Test for subgroup differ			/በ/ a ~ በ/ ጠ ዛሳ	0.6 0.8		
rescior subgroup diller	Ences. $\chi_4 = 0$	2. 17, ui –	$-0.02 \times 0.09.44$	0.6 0.8		

the diagnostic accuracy of CT arthrography, and one is not enough to conclude. MRA and CT arthrography were the most sensitive, with a sensitivity of 83% for MR arthrography and 90% for CT arthrography. Again, the results could not be reliable due to the low sample size in CT arthrography. MRI and ultrasonography

were the most specific in detecting subscapularis tears, with a specificity of 93% for both of them. However, ultrasonography has much lower sensitivity, resulting in lower accuracy than MRI.

Clinical assessment and imaging studies are the two main methods for diagnosing subscapularis tendon tears (9). Generally,

Study	Events	Total		Proportion	95%-C
`Diagnosis modality` =	MRI				
Saremi	44	44	—	- 1.00	[0.92; 1.00
Atinga	34	36			0.81; 0.99
Lee	43	45			0.85; 0.99
Gyftopoulos	199	219			[0.86; 0.94
Malavolta	37	43			[0.72; 0.95
Matsushita (e)	138	143			[0.92; 0.99
Matsushita (f)	126	143			[0.82; 0.93
Random effects mode		673			[0.89; 0.96]
Heterogeneity: $I^2 = 35\%$, a				0.55	[0.05, 0.50
`Diagnosis modality` =	MRA				
Khil (a)	146	149	-	+ 0.98	[0.94; 1.00
Khil (b)	121	149	— — —		0.74; 0.87
Jung (ć)	39	54			0.58; 0.84
Jung (d)	38	43			0.75; 0.96
Lee	43	45			0.85; 0.99
Oh	12	15 —			[0.52; 0.96
Choo (g)	20	28 -			[0.51; 0.87
Choo (h)	19	28			[0.48; 0.84
Random effects mode		511			[0.75; 0.93]
Heterogeneity: $I^2 = 78\%$, 1				0.00	Lon 0, 0100
Bartsch Somerville Lin Takeda Random effects mode Heterogeneity: I ² = 90%, 1		29 109 124 73 335		+ 0.96 0.69 - 0.95	[0.60; 0.92 [0.91; 0.99 [0.60; 0.77 [0.87; 0.98 [0.73; 0.96]
		-			
`Diagnosis modality` = Narasimhan				- 0.02	IU 00· U U2
Random effects mode		162			[0.88; 0.97 [0.88; 0.96]
Heterogeneity: not applica		102		0.95	[0.66, 0.90]
`Diagnosis modality` =	CT arthro	ography			
Asmar	19	21		- 0.90	[0.70; 0.99
Random effects mode		21		- 0.90	[0.69; 0.98]
Heterogeneity: not applica	ble				
Random effects mode		1702		0.90	[0.86; 0.94
Heterogeneity: / ² = 81%, 1 Test for subgroup differen	t ² = 0.8124, ces: χ ₄ ² = 4	p < 0.01 .34, df€).45(p	0.6.36)0.7 0.8 0.9	1	
			-		

our meta-analysis showed that imaging studies are more accurate, sensitive, and specific than clinical assessment in the diagnosis of subscapularis tendon tears. However, clinical assessments could have high specificity in detecting such disorders. The patients may report weakness in internal rotation but is nonspecific of a subscapularis tendon tear. In our study, the clinical test used for the diagnosis of subscapularis tendon tear was the lift-off test; a previous meta-analysis of the lift-off test by Lädermann et al. showed that it has the highest accuracy among all clinical tests (31). However, clinical tests are subjective. The subscapularis tendon

Study	Events	Total		Proportion	95%-C
`Diagnosis modality`	= MRI				
Saremi	60	85		0.71	[0.60; 0.80
Atinga	46	55			0.71; 0.92
Lee	94	112			[0.76; 0.90
Gyftopoulos	219	244	· · · · ·		[0.85; 0.93
Malavolta	76	93			[0.72; 0.89
Matsushita (e)	162	195			[0.77; 0.88
	175	195			[0.84; 0.93
Matsushita (f) Random effects mode		980			[0.80; 0.88
Heterogeneity: $I^2 = 72\%$,				0.04	[0.60, 0.66
`Diagnosis modality`	= MRA				
Khil (a)	173	180		- 0.96	[0.92; 0.98
Khil (b)	189	241	<u>+</u>		[0.73; 0.83
Jung (c)	63	84			[0.64; 0.84
Jung (d)	68	83			[0.72; 0.90
Lee	103	112	· · · · · ·		[0.85; 0.96
Oh	29	36			[0.64; 0.92
Choo (g)	39	49			[0.66; 0.92
Choo (h)	38	49			[0.63; 0.88
Random effects mode		834			[0.77; 0.90
Heterogeneity: $I^2 = 78\%$,				0.00	[0.77, 0.50
Diagnosis modality			on		
Bartsch	29	44 —			[0.50; 0.80
Somerville	109	128			[0.78; 0.91
Lin	132	202			[0.58; 0.72
Takeda	99	119			[0.75; 0.89
Random effects mode		493		0.76	[0.66; 0.84
Heterogeneity: $I^2 = 87\%$,	τ ² = 0.2173,	p < 0.01			
`Diagnosis modality`				0.70	10 70 0 00
Narasimhan	180				[0.70; 0.82
Random effects mode		236		0.76	[0.70; 0.81
Heterogeneity: not applica	able				
Diagnosis modality`		~	_		10 70 0 0
Asmar	. 45	50			[0.78; 0.97
Random effects mode		50		0.90	[0.78; 0.96
Heterogeneity: not applica	able				
Random effects mode		2593		0.83	[0.79; 0.86
Heterogeneity: $I^2 = 81\%$,	$\tau^{-} = 0.2636$	p < 0.01			
Test for subgroup differen	nces: χ ₄ = 1	0.16, df = 4	(p .6≑0.049)7 0.8 0.9		

strength can be assessed by a dynamometer, which provides force comparison with the contralateral shoulder and objective values (9).

Ultrasonography is among other imaging techniques for the diagnosis of subscapularis tendon disorders . Although there are numerous studies on the accuracy of ultrasonography for

diagnosing rotator cuff tendon tears particularly supraspinatus tendon tears, there are limited studies on the accuracy of ultrasonography in diagnosing subscapularis tendon tears (32). A meta-analysis conducted by Farooqi et al. on the diagnostic accuracy of ultrasonography for rotator cuff tears showed that

TABLE 2 Different classification systems.

Туре	Description							
Lafosse's classif	ication							
I	Partial lesion of superior one-third							
П	Complete lesion of superior one-third							
Ш	Complete lesion of superior two-thirds							
IV	Complete lesion with centered head and fatty degeneration < stage3							
V	Complete lesion with eccentric head and fatty degeneration > stage3							
Yoo and Rhee's	subscapularis tendon tear classification							
I	Fraying or longitudinal split of the subscapularis leading-edge tendon							
IIA	<50% subscapularis tendon detachment in the first facet (concealed lesion included)							
IIB	>50% detachment in the first facet without complete disruption of the lateral band (concealed lesion included)							
III	Entire first facet with complete disruption of the lateral band (full-thickness tear of upper one-third of the subscapularis superior-inferior length)							
IV	Up to the second facet tear: the first and second facets are exposed with much more medial retraction of the tendon, which is approximately a two-thirds tear of the entire subscapularis superior–inferior length (the entire tendinous portion)							
V	Complete subscapularis tendon tear involving the muscular portion							
Fox and Romeo	y's classification							
I	Partial-thickness tear							
Ш	Complete tear of upper 25%							
Ш	Complete tear of upper 50%							
IV	Complete rupture							
Martetschläger'	s classification (for partial tears)							
I	Split lesion							
п	Tear smaller than 10 mm							
Ш	Tear between 10 and 15 mm							
IV	Tear larger than 15 mm							
Lyons's classific	ation							
I	Partial thickness, partial length							
Ш	Full thickness, partial length							
III	Full thickness, full length without retraction							
IV	Full thickness, full length with retraction							
Toussaint's class	sification							
I	Partial tendon tear with intact bicipital sling							
Ш	Partial tendon tear with partial bicipital sling injury with intact SGHL							
III	Complete tendon tear with complete bicipital sling injury, minimal tendon retraction							
IV	Complete tendon tear with complete bicipital sling injury, with retraction							
Dierckman's cla	ssification							
I	Distinct, isolated nodule found on the leading edge of the subscapularis tendon with minimal degeneration							
II	Longitudinal split tear of the upper ½ of the tendon without significant degeneration							
III	Longitudinal tear of the upper ½ of the tendon with significant degeneration and fibrillation							

ultrasonography has a more diagnostic accuracy for bicep tendon tears (93%) and supraspinatus tendon tears (83%) compared to subscapularis tendon tears (76%). However, ultrasonography is

highly specific in detecting subscapularis tendon tears (93%) compared to other imaging modalities. Thus, a positive result could be considered for subsequent definitive diagnosis and management

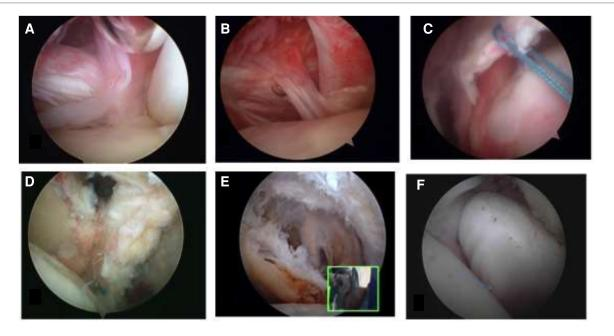

FIGURE 5

Arthroscopic view of the Lafosse classification of subscapularis tendon tears (A-D) (4), airbag sign, an arthroscopic finding of interstitial tears of the subscapularis tendon (35).

procedures such as arthroscopy, but a negative result needs more diagnostic tests to approve. Further studies on assessing the diagnostic accuracy of ultrasonography for subscapularis tendon tears are required to make more definitive conclusions.

MRI and MR arthrography are more reliable compared to ultrasonography or clinical assessment for the diagnosis of subscapularis tendon tears (33). A meta-analysis conducted by Malavolta et al. on the efficacy of MRI and MR arthrography in the diagnosis of subscapularis tendon tears showed that the pooled sensitivity and specificity of MRI and MR arthrography in the diagnosis of the subscapularis tendon tears were 68% and 90%, respectively. However, this study did not conduct a separate meta-analysis for MRI and MR arthrography (33). Our study is in line with this meta-analysis as the sensitivity of MRI and MR arthrography is lower than their specificity, which means that MRI and MR arthrography have lower false-positive cases than false-negative cases. Previous studies show that the diagnostic value of MRI is higher in a complete tear of the subscapularis tendon (Type 4 by the Lafosse classification) (16) and the tear of the other rotator cuff tendons (34). The relatively lower sensitivity of MRI and MR arthrography for subscapularis tendon tears than that for other rotator cuff tendons could be explained by its three-dimensional footprint topography of the humeral head, which is explained by Yoo et al. (30), or by some noninsertional types of subscapularis tears (35). \$\$\$\$The accuracy also increases with the higher expertise of the reviewer (36). On the other hand, the diagnostic accuracy of MRI and MR arthrography is not affected by the time elapsed from injury to perform the imaging study (16).

Considering the accuracy of each diagnostic tool is important to obtain good clinical and functional outcomes in the treatment of subscapularis tendon tears (37, 38), although treatment of elderly patients is often limited surgically due to the bad quality of the tissue. Hence, a shoulder replacement could be indicated (39).

Classifications of Lafosse (Figures 5A-E), Fox, Lyons, Martetschlager, and Toussaint are based on the insertion site lesions and according to anatomic data and arthroscopic lesion-related findings (3–6, 29). Yoo et al. described a classification based on a three-dimensional anatomic footprint (30). Dierckman's classification was based on noninsertional tendinopathy of the subscapularis (40). None of the classifications included interstitial tears of the subscapularis tendon described by Saremi et al. (Figure 5F) (35).

The main strengths of this study are as follows: (1) this is the first systematic review and meta-analysis comparing the accuracy of different methods in diagnosing subscapularis tears; (2) this study compared not only the different imaging modalities but also the accuracy of imaging modalities with clinical examinations; and (3) we conducted a meta-analysis of the sensitivity and specificity in addition to the accuracy of different diagnostic modalities.

The limitation of this study is that we did not compare the specific clinical tests, and we also did not compare complete and partial tears of the subscapularis tendon tear. However, adding another level of subgroups could have affected the possibility of conducting a meta-analysis.

Conclusion

According to our systematic review and meta-analysis, MR arthrography was the most accurate in diagnosing subscapularis tears, MR arthrography was the most sensitive, and MRI and ultrasonography were the most specific in detecting subscapularis tears. Further studies on assessing the diagnostic accuracy of ultrasonography and CT arthrography for subscapularis tendon tears are required to make more definitive conclusions.

Data availability statement

The original contributions presented in the study are included in the article/Supplementary Material, further inquiries can be directed to the corresponding author.

Author contributions

HS: drafted the manuscript, performed the literature search and drafted figures, edited the manuscript and supervised the whole study. MS drafted the manuscript, helped in correct literature search, contributed in data analysis and edited manuscript.

References

1. Aguirre K, Mudreac A, Anatomy KJ. Shoulder and upper limb, subscapularis muscle. [Updated 2021 Aug 7]. In: StatPearls. Treasure Island (FL): StatPearls Publishing; 2022 Jan-. Available at: https://www.ncbi.nlm.nih.gov/books/NBK513344/

2. Arai R, Sugaya H, Mochizuki T, Nimura A, Moriishi J, Akita K. Subscapularis tendon tear: an anatomic and clinical investigation. *Arthroscopy.* (2008) 24 (9):997-1004. doi: 10.1016/j.arthro.2008.04.076

3. Fox JA, Noerdlinger MA, Romeo AA. Arthroscopic subscapularis repair. Tech Shoulder Elbow Surg. (2003) 4(4):154-68. doi: 10.1097/00132589-200312000-00002

4. Lafosse L, Lanz U, Saintmard B, Campens C. Arthroscopic repair of subscapularis tear: surgical technique and results. *Orthop Traumatol Surg Res.* (2010) 96(8): S99–S108. doi: 10.1016/j.otsr.2010.09.009

5. Lyons RP, Green A. Subscapularis tendon tears. J Am Acad Orthop Surg. (2005) 13 (5):353–63. doi: 10.5435/00124635-200509000-00009

6. Toussaint B, Barth J, Charousset C, Godeneche A, Joudet T, Lefebvre Y, et al. New endoscopic classification for subscapularis lesions. *Orthop Traumatol Surg Res.* (2012) 98 (8 Suppl):S186–92. doi: 10.1016/j.otsr.2012.10.003

7. Barth J, Audebert S, Toussaint B, Charousset C, Godeneche A, Graveleau N, et al. Diagnosis of subscapularis tendon tears: are available diagnostic tests pertinent for a positive diagnosis? *Orthop Traumatol Surg Res.* (2012) 98(8 Suppl):S178-85. doi: 10. 1016/j.otsr.2012.09.008

8. Ahmad ZY, Diaz LE, Roemer FW, Goud A, Guermazi A. Imaging review of subscapularis tendon and rotator interval pathology. *Radiol Res Pract.* (2022) 2022:4009829. doi: 10.1155/2022/4009829

9. Baverel L. Subscapularis tendon tears: Classification, diagnosis and repair, in recent advances in arthroscopic surgery. IntechOpen (2018).

10. Ek ET, Perret MC, Borbas P. Arthroscopic knotless repair of complete fullthickness tears of the subscapularis tendon through a single portal. *Arthrosc Tech.* (2020) 9(4):e439-43. doi: 10.1016/j.eats.2019.11.015

11. Khil EK, Choi JA, Lee E, Oh JH. Subscapularis (SSC) tendon tears: diagnostic performance and reliability of magnetic resonance arthrography (MRA) with arthroscopic correlation and comparison with clinical tests. *Skeletal Radiol.* (2021) 50 (8):1647–55. doi: 10.1007/s00256-020-03697-1

12. Jung JY, Jee WH, Chun CW, Kim YS. Diagnostic performance of MR arthrography with anterior trans-subscapularis versus posterior injection approach for subscapularis tendon tears at 3.0 T. *Eur Radiol.* (2017) 27(3):1303–11. doi: 10.1007/s00330-016-4467-3

13. Oh DK, Yoon YC, Kwon JW, Choi SH, Jung JY, Bae S, Yoo J. Comparison of indirect isotropic MR arthrography and conventional MR arthrography of labral lesions and rotator cuff tears: a prospective study. *Am J Roentgenol.* (2009) 192 (2):473–9. doi: 10.2214/AJR.08.1223

14. Choo HJ, Lee SJ, Kim OH, Seo SS, Kim JH. Comparison of three-dimensional isotropic T1-weighted fast spin-echo MR arthrography with two-dimensional MR arthrography of the shoulder. *Radiology.* (2012) 262(3):921–31. doi: 10.1148/radiol. 11111261

15. Lee JH, Yoon YC, Jee S, Kwon JW, Cha JG, Yoo JC. Comparison of threedimensional isotropic and two-dimensional. Conventional indirect MR arthrography for the diagnosis of rotator cuff tears. *Korean J Radiol.* (2014) 15(6):771–80. doi: 10. 3348/kjr.2014.15.6.771. Epub 2014 Nov 7. PMID: 25469089; PMCID: PMC4248633.

16. Saremi H, Yousefi S, Rastgari S, Seif Rabiei M. Accuracy of magnetic resonance imaging for subscapularis tendon tear comparison with arthroscopy. *Adv Hum Biol.* (2019) 9(3):236-40. doi: 10.4103/AIHB.AIHB_16_19

Conflict of interest

The authors declare that the research was conducted in the absence of any commercial or financial relationships that could be construed as a potential conflict of interest.

Publisher's note

All claims expressed in this article are solely those of the authors and do not necessarily represent those of their affiliated organizations, or those of the publisher, the editors and the reviewers. Any product that may be evaluated in this article, or claim that may be made by its manufacturer, is not guaranteed or endorsed by the publisher.

17. Atinga A, Dwyer T, Theodoropoulos JS, Dekirmendjian K, Naraghi AM, White LM. Preoperative magnetic resonance imaging accurately detects the arthroscopic comma sign in subscapularis tears. *Arthrosc J Arthrosc Relat Surg.* (2021) 37 (10):3062–9. doi: 10.1016/j.arthro.2021.04.040

18. Lee JH, Rhyou IH, Ahn KB. Prediction of the anterior shoulder pain source by detecting indirect signs for partial articular subscapularis tendon tears through conventional magnetic resonance imaging. *Knee Surg Sports Traumatol Arthrosc.* (2021) 29(7):2297–304. doi: 10.1007/s00167-020-06259-z

19. Gyftopoulos S, O' Donnell J, Shah NP, Goss J, Babb J, Recht MP. Correlation of MRI with arthroscopy for the evaluation of the subscapularis tendon: a musculoskeletal division's experience. *Skeletal Radiol.* (2013) 42(9):1269–75. doi: 10. 1007/s00256-013-1669-5

20. Malavolta EA, Assunção JH, Guglielmetti CL, de Souza FF, Gracitelli ME, Bordalo-Rodrigues M, et al. Accuracy of preoperative MRI in the diagnosis of subscapularis tears. *Arch Orthop Trauma Surg.* (2016) 136(10):1425–30. doi: 10.1007/s00402-016-2507-8

21. Matsushita R, Yokoya S, Negi H, Matsubara N, Akiyama Y, Adachi N. Evaluation of subscapularis tendon tears of the anterosuperior aspect using radial-sequence magnetic resonance imaging. *JSES Int.* (2022) 6(1):97–103. doi: 10.1016/j.jseint.2021. 08.005. PMID: 35141682; PMCID: PMC8811407

22. Bartsch M, Greiner S, Haas NP, Scheibel M. Diagnostic values of clinical tests for subscapularis lesions. *Knee Surg Sports Traumatol Arthrosc.* (2010) 18(12):1712–7. doi: 10.1007/s00167-010-1109-1

23. Somerville LE, Willits K, Johnson AM, Litchfield R, LeBel ME, Moro J, et al.. Clinical assessment of physical examination maneuvers for rotator cuff lesions. *Am J Sports Med.* (2014) 42(8):1911–9. doi: 10.1177/0363546514538390

24. Lin L, Yan H, Xiao J, He Z, Luo H, Cheng X, et al. The diagnostic value of magnetic resonance imaging for different types of subscapularis lesions. *Knee Surg Sports Traumatol Arthrosc.* (2016) 24(7):2252–8. doi: 10.1007/s00167-014-3335-4

25. Takeda Y, Fujii K, Miyatake K, Kawasaki Y, Nakayama T, Sugiura K. Diagnostic value of the supine napoleon test for subscapularis tendon lesions. *Arthrosc J Arthrosc Relat Surg.* (2016) 32(12):2459–65. doi: 10.1016/j.arthro.2016.04.034

26. Yoon JS, Kim SJ, Choi YR, Lee W, Kim SH, Chun YM. Medial subluxation or dislocation of the biceps on magnetic resonance arthrography is reliably correlated with concurrent subscapularis full-thickness tears confirmed arthroscopically. *BioMed Res Int.* (2018) 2018. doi: 10.1155/2018/2674061

27. Narasimhan R, Shamse K, Nash C, Dhingra D, Kennedy S. Prevalence of subscapularis tears and accuracy of shoulder ultrasound in pre-operative diagnosis. *Int Orthop.* (2016) 40(5):975–9. doi: 10.1007/s00264-015-3043-9

28. Asmar G, Goubier JN, Falcone MO. Improving the detection of subscapularis tears using a specific transverse CT arthrography image. *Orthop Traumatol Surg Res.* (2020) 106(6):1107–11. doi: 10.1016/j.otsr.2020.04.016

29. Martetschlager F, et al. A classification for partial subscapularis tendon tears. *Knee Surg Sports Traumatol Arthrosc.* (2021) 29(1):275–83. doi: 10.1007/s00167-020-05989-4

30. Yoo JC, Rhee YG, Shin SJ, Park YB, McGarry MH, Jun BJ, et al. Subscapularis tendon tear classification based on 3-dimensional anatomic footprint: a cadaveric and prospective clinical observational study. *Arthroscopy.* (2015) 31(1):19–28. doi: 10.1016/j.arthro.2014.08.015

31. Lädermann A, Collin P, Zbinden O, Meynard T, Saffarini M, Chiu JC. Diagnostic accuracy of clinical tests for subscapularis tears: a systematic review and meta-analysis. *Orthop J Sports Med.* (2021) 9(9):23259671211042011. doi: 10.1177/23259671211042011. PMID: 35146034; PMCID: PMC8822023.

32. Farooqi AS, Lee A, Novikov D, Kelly AM, Li X, Kelly JD 4th, et al. Diagnostic accuracy of ultrasonography for rotator cuff tears: a systematic review and meta-analysis. *Orthop J Sports Med.* (2021) 9(10):23259671211035106. doi: 10.1177/23259671211035106

33. Malavolta EA, Assunção JH, Gracitelli MEC, Yen TK, Bordalo-Rodrigues M, Ferreira Neto AA. Accuracy of magnetic resonance imaging (MRI) for subscapularis tear: a systematic review and meta-analysis of diagnostic studies. *Arch Orthop Trauma Surg.* (2019) 139(5):659–67. doi: 10.1007/s00402-018-3095-6

34. Furukawa R, Morihara T, Arai Y, Ito H, Kida Y, Sukenari T, et al. Diagnostic accuracy of magnetic resonance imaging for subscapularis tendon tears using radialslice magnetic resonance images. *J Shoulder Elbow Surg.* (2014) 23(11):e283–90. doi: 10.1016/j.jse.2014.03.011

35. Saremi H. Interstitial tear of the subscapularis tendon, arthroscopic findings and technique of repair. Arch Bone Jt Surg. (2016) 4(2):177–80. PMID: 27200399; PMCID: PMC4852047.

36. Malavolta EA, Assunção JH, Guglielmetti CL, de Souza FF, Gracitelli ME, Ferreira Neto AA. Accuracy of preoperative MRI in the diagnosis of disorders of the

long head of the biceps tendon. Eur J Radiol. (2015) 84(11):2250-4. doi: 10.1016/j. ejrad.2015.07.031

37. Fama G, Tagliapietra J, Belluzzi E, Pozzuoli A, Biz C, Ruggieri P. Mid-term outcomes after arthroscopic "tear completion repair" of partial thickness rotator cuff tears. *Medicina*. (2021) 57(1):74. doi: 10.3390/medicina57010074. PMID: 33477332; PMCID: PMC7829759.

38. Cigolotti A, Biz C, Lerjefors E, de Iudicibus G, Belluzzi E, Ruggieri P. Medium-to long-term clinical and functional outcomes of isolated and combined subscapularis tears repaired arthroscopically. *Arch Med Sci.* (2021) 17(5):1351. doi: 10.5114/aoms.2020. 97714

39. Iacobellis C, Berizzi A, Biz C, Camporese A. Treatment of proximal humeral fractures with reverse shoulder arthroplasty in elderly patients. *Musculoskelet Surg.* (2015) 99(1):39–44. doi: 10.1007/s12306-014-0331-2

40. Dierckman BD, Shah NR, Larose CR, Gerbrandt S, Getelman MH. Non-insertional tendinopathy of the subscapularis. *Int J Shoulder Surg.* (2013) 7(3):83–90. doi: 10.4103/0973-6042.118876. PMID: 24167399; PMCID: PMC3807950.