Check for updates

OPEN ACCESS

EDITED BY Petros Sountoulides, Aristotle University of Thessaloniki, Greece

REVIEWED BY Panagiotis Mourmouris, National and Kapodistrian University of Athens, Greece Panagiotis Kallidonis, University of Patras, Greece

*CORRESPONDENCE Rong-zhen Tao 🛙 18915973028@163.com

[†]These authors have contributed equally to this work

RECEIVED 10 April 2023 ACCEPTED 15 June 2023 PUBLISHED 07 July 2023

CITATION

Tang Q-I, Liang P, Ding Y-f, Zhou X-z and Tao R-z (2023) Comparative efficacy between retrograde intrarenal surgery with vacuumassisted ureteral access sheath and minimally invasive percutaneous nephrolithotomy for 1–2 cm infectious upper ureteral stones: a prospective, randomized controlled study. Front. Surg. 10:1200717.

doi: 10.3389/fsurg.2023.1200717

COPYRIGHT

© 2023 Tang, Liang, Ding, Zhou and Tao. This is an open-access article distributed under the terms of the Creative Commons Attribution License (CC BY). The use, distribution or reproduction in other forums is permitted, provided the original author(s) and the copyright owner(s) are credited and that the original publication in this journal is cited, in accordance with accepted academic practice. No use, distribution or reproduction is permitted which does not comply with these terms. Comparative efficacy between retrograde intrarenal surgery with vacuum-assisted ureteral access sheath and minimally invasive percutaneous nephrolithotomy for 1–2 cm infectious upper ureteral stones: a prospective, randomized controlled study

Qing-lai Tang^{1†}, Ping Liang^{2†}, Ye-fei Ding^{3†}, Xing-zhu Zhou¹ and Rong-zhen Tao^{1*}

¹Department of Urology, The Affiliated Jiangning Hospital with Nanjing Medical University, Nanjing, China, ²Department of Hepatobiliary Surgery, The Second Hospital of Nanjing, Nanjing, China, ³Department of Urology, Liaocheng People's Hospital, Liaocheng, China

Objective: To observe the efficacy and safety of retrograde intrarenal surgery combined with vacuum-assisted ureteral access sheath (V-UAS) and minimally invasive percutaneous nephrolithotomy (MPCNL) in patients with 1–2 cm infectious upper ureteral stone.

Patients and methods: A total of 173 patients with 1–2 cm infectious upper ureteral stone were prospectively randomized into two groups. Eighty-six in the V-UAS group and 87 cases as control in the MPCNL group. The SFRs at different times (Postoperative 1 day, 2nd week and 4th week) was considered as the primary outcome of the study. The secondary end points were operative time, postoperative hospital stay and operative complications.

Results: There was no obvious difference between two groups in patients' demographics and preoperative clinical characteristics (all P > 0.05). Postoperative data showed that the SFR at postoperative 1 day in the V-UAS group was significantly lower than that in the MPCNL group (73.2% vs. 86.2%, P = 0.034). However, there was no statistical significance between two groups in SFRs during postoperative 2 weeks and 4 weeks (All P > 0.05). The levels of WBC, CRP and PCT were all significant lower in the V-UAS group than those in the MPCNL group at the postoperative 24 h and 48 h (all P < 0.05). Postoperative complications included fever (\geq 38.5°C), bleeding, pain and urosepsis. In terms of the rates of fever, pain and urosepsis, MPCNL group were all significantly higher than those in the V-UAS group (10.3 vs. 2.4%, P = 0.031; 14.9 vs. 2.4%, P = 0.003; 4.6 vs. 0.0%, P = 0.044; respectively). No significant difference was found between two groups in bleeding. Meanwhile, postoperative hospital stay in the V-UAS group was more shorten than that in the MPCNL group (3.7 vs. 5.9 days, P < 0.001).

Conclusions: Our study showed that RIRS with V-UAS, a new partnership to treat 1–2 cm infectious upper ureteral stones, was satisfying as it achieved a high SFR rate and a low rate of infectious complications. This method was safe and reproducible in clinical practice.

KEYWORDS

retrograde intrarenal surgery, minimally invasive percutaneous nephrolithotomy, vacuum-assisted ureteral access sheath, upper ureteral stone, infectious

1. Introduction

Upper ureteral stones with urinary tract infection (UTI) are often encountered in urological practice, more commonly in females (10%– 11% vs. 4% in males) and older adult patients (1, 2). Although the incidence has decreased over the last 30 years due to increasingly improving medical care, upper ureteral stones with UTI often lead to episodes of renal colic, renal insufficiency, systemic inflammatory response syndrome (SIRS), or urosepsis if not effectively treated.

Urolithiasis might develop as a result of UTI, whereas noninfectious stones, originating from metabolic disturbances or unknown physiopathologic changes, can cause UTI in reverse (3). Surgery aiming for complete stone removal is the treatment mainstay, and minimally-invasive percutaneous nephrolithotomy (MPCNL) is the treatment of choice for most upper ureteral 1-2 cm stones with UTI according to the American Urological Association guidelines (4). It was reported that the stone-free rate (SFR) could reach 78%-95% after MPCNL (5, 6). However, these patients are always at an elevated risk for potentially serious complications, including fever, bleeding, urosepsis, and even death (7). In the recent decade, retrograde intrarenal surgery (RIRS) was widely utilized to treat upper ureteral or renal stones with the advantages of being less invasive, with less hemorrhage, and a shorter hospital stay. However, intrarenal pressure control and residual fragments remain two major drawbacks of RIRS (8, 9). An intrarenal pressure over 40 mmHg might cause pyelovenous backflow, which is likely to aggravate UTI, especially with infectious upper ureteral stones (10). Conversely, discharge of residual fragments is a self-elimination time-dependent process that might lead to renewed infection or obstruction of the urinary tract (11, 12). In a study of 384 patients undergoing RIRS, abdominal computed tomography performed 3–12 weeks postoperatively detected clinically insignificant residual fragments in 44 patients (11.5%). Among them, 15 showed symptoms resulting from the enlargement or fusion of residual fragments (13). Therefore, it is essential to promote residual fragment discharge from the urinary tract as soon as possible following lithotripsy.

Recently, our urological department started using a novel disposable vacuum-assisted ureteral access sheath (V-UAS, Y-type, Wellead Medical, Guangzhou, China), which differs from previous UASs, and consists of an expansion tube, expansion tube connector, sheath tube, and operating handle (Figure 1). The longitudinal slit on the operating handle is a pressure-regulating vent. A stone collection bottle is connected to the UAS and the central negative pressure suction of the operating room. The main advantages of this V-UAS are its effective reduction of the intrarenal pressure and improved SFR. Flexible ureteroscopy (FURS) combined with V-UAS could become a new therapeutic partner for RIRS. Studies using V-UAS to treat infectious upper ureteral stones are lacking. Therefore, this prospective, randomized trial compared the efficacy and safety of RIRS with V-UAS and MPCNL in treating 1–2 cm infectious upper ureteral stones.

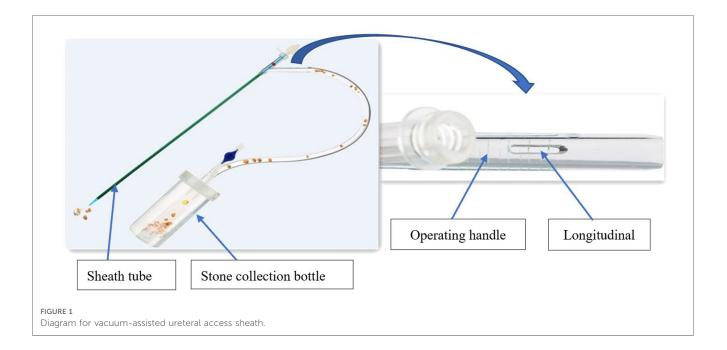

2. Methods

2.1. Patients

Patients with 1–2 cm infectious upper ureteral stones referred to our institute between August 2021 and January 2023 were considered for this study. Applying strict inclusion criteria, the patients were randomly assigned to the treatment groups using the envelope method. The study included 173 patients, 86 in the V-UAS group and 87 in the MPCNL group, based on power analysis performed to estimate the sample size (Figure 2). The participants' pretreatment evaluation included medical history, physical examination, laboratory investigations [urine analysis, urine culture and/or sensitivity, complete blood count, blood urea nitrogen, and serum levels of creatinine, C-reactive protein (CRP), and procalcitonin (PCT)], and radiologic investigations. Patients with a known UTI received antibiotic treatment until infection control was achieved. The study was approved by the

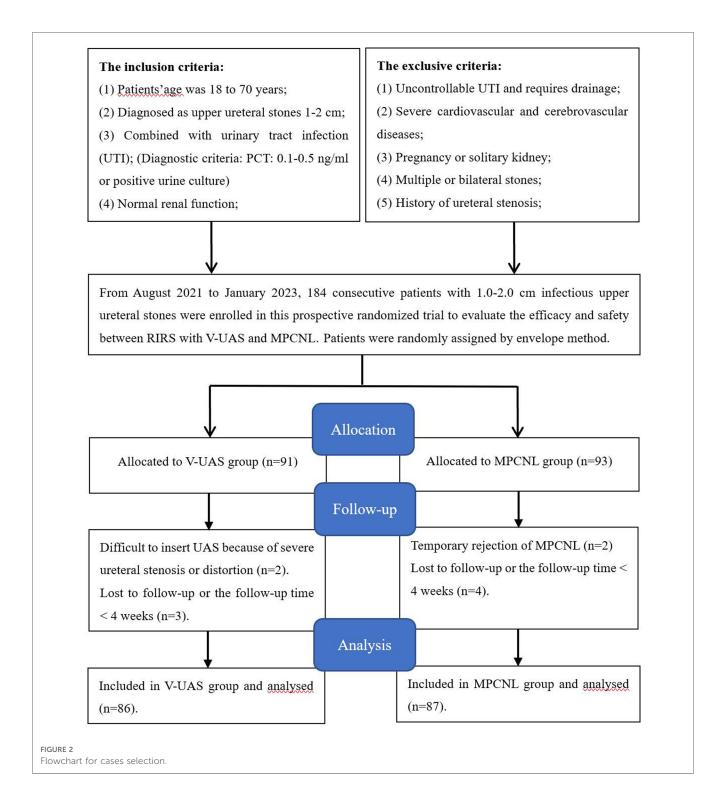

clinical research ethics committee of the Affiliated Jiangning Hospital of Nanjing Medical University (ethics approval number: 202100387). Written informed consent was obtained from all participants.

2.2. Perioperative and surgical procedures

All patients underwent a plain preoperative abdominal radiography of the kidneys, ureters, and bladder and unenhanced computed tomography to assess hydronephrosis and the size, location, and number of the stones. We usually performed preprocedural urine cultures and applied appropriate antibiotic therapy based on the culture-antibiogram test results. Patients with negative urine cultures were treated with broad-spectrum antibiotics before surgery. The opportunity for operation depended on a downward trend in infection indicators and a negative urine culture. Stone size was determined by measuring the longest axis on the preoperative radiographs (14). The study was double-blind, and all procedures were performed by the same urologist. The selection of the surgical method for the enrolled patients was random, excluding any artificial subjective factors.

2.2.1. MPCNL group

The patient was placed in a lithotomy position under general anesthesia. A 6 Fr ureteral catheter (Boston Scientific, USA) was inserted through the target ureter up to the ureteropelvic junction. The patient was then turned to a prone position, and a percutaneous tract was punctured under ultrasonographic guidance with an 18-gauge coaxial needle (Cook Medical, USA) for lithotripsy. A posterior middle calyx puncture was preferred in most cases because this region is considered an avascular area of the kidney. The percutaneous tract was serially dilated using fascial dilators (Cook Medical, USA) up to 18 Fr when fluid efflux was seen. Subsequently, a semirigid ureteroscope (8-9.8 Fr; Richard Wolf GmbH, Knittlingen, Germany) was inserted and connected to the collecting system. The upper ureteral stones were fragmented using a 200 or 365 µm holmium laser fiber, set to 15-20 W based on the stone hardness. Small stone fragments were washed out through the sheath by retrograde irrigation. Fluoroscopic images were taken at the end of the procedure to assess stone clearance. A 6 Fr double-J stent (Bard, USA) was inserted into the ureter using a loach guidewire (Bard), and a 14 Fr nephrostomy tube was placed.

2.2.2. V-UAS group

Under general anesthesia, the patient was placed in a lithotomy position for retrograde endoscopic access. A 0.032-inch loach guidewire was introduced into the upper urinary tract. This was followed by an 11/13 Fr V-UAS inserted into the upper diseased ureter. An 8 Fr electronic FURS (Woek Medical, Nanchang, China) was inserted through the V-UAS. We always pushed the stones into the renal pelvis or the middle or upper calyx after changing the position to head low and feet high to avoid dropped into the lower calyx. A complete inspection of the entire collecting system was performed and connected negative pressure to suck out infectious substances for urine culture if necessary. Then electronic FURS fragmented large stones by a 200 μ m holmium laser fiber with the energy set to 0.8–1.0 J and the rate to 15–20 Hz. When possible, stone fragments were sucked out using the V-UAS (**Figure 3**). At the end of the procedure, the collecting system was visually reinspected for large stone fragments. The V-UAS and FURS were removed while visually assessing and documenting any ureteral injury. A 6 Fr double-J stent was placed in all patients at the end of the procedure. The patients were discharged three days after the operation when their condition was stable. If severe ureteral stenosis or distortion was encountered during the operation and it was difficult to insert the V-UAS, only a double-J stent was placed for dilation.

2.3. Postoperative follow-up

The patients were assessed for white blood cell (WBC) count, CRP and PCT at 6, 24, and 48 h postoperatively. If the stone composition was pure uric acid or cystine, so it could not be visualized in the kidneys, ureters, and bladder radiographs, a computed tomography examination was used to search for the residual stones. A stone-free status was defined as no radiological evidence of stones or the presence of ≤2 mm asymptomatic fragments in the urinary system (15-17). The primary study outcome was the SFR 1 day, two weeks, and four weeks postoperatively. The secondary endpoints were operative time, postoperative hospital stay, and operation-related complications. Patients with residual stones underwent auxiliary procedures four weeks or more after surgery. These included external physical vibration lithecbole (EPVL), extracorporeal shock wave lithotripsy (ESWL), or position therapy. The double-J stent was removed four weeks postoperatively.

2.4. Statistical analysis

IBM SPSS Statistics for Windows, Version 22.0 (IBM Corp., Armonk, NY, USA) was used for statistical analysis. Continuous variables are presented as means \pm standard deviations. The groups were compared for patient demographics, follow-up, and surgical outcomes using independent samples *t*-test; The Shapiro-Wilk test was used to test the normality of the initial data. A chi-squared test compared the groups for other pre- and postoperative clinical characteristics. A *P*-value < 0.05 was considered statistically significant.

3. Results

3.1. Demographics and preoperative clinical characteristics

The 173 patients in this study were randomly assigned to the V-UAS (n = 86) or the MPCNL (n = 87) group. The groups were

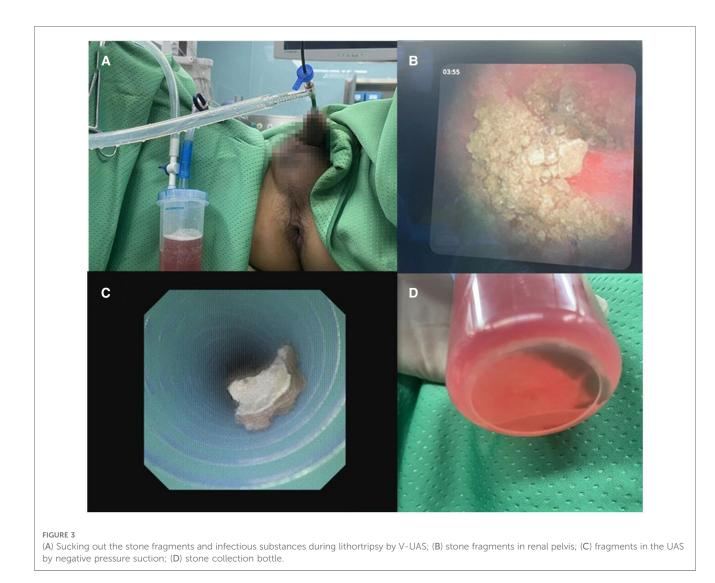

similar in the patients' demographics and preoperative clinical characteristics (Table 1). Similar mean stone size was found in the V-UAS (1.6 ± 0.4 cm) and MPCNL (1.5 ± 0.5 cm) groups (P = 0.148). The groups were also similar for preoperative infection indicators (WBC, CRP and PCT), mean age at diagnosis, body mass index, sex ratio, history of hypertension and diabetes, stone essence, degree of hydronephrosis, urine culture, and history of preoperative ESWL (all P > 0.05).

3.2. Postoperative clinical characteristics

Differences in postoperative clinical outcomes between the groups are shown in Table 2. The mean operative time in the V-UAS group was insignificantly longer than that in the MPCNL group (P > 0.05). The level of WBC, CRP and PCT in the V-UAS group at 24 and 48 h after surgery were significantly lower than in the MPCNL group (all P < 0.05). Moreover, there was no statistical significance between two groups in stone compositions (P > 0.05).

Postoperative 1 day the SFR in the V-UAS group was significantly lower than that in the MPCNL group (73.2% vs.

86.2%, P = 0.034). However, there was no statistical significance between two groups in SFRs during postoperative 2 weeks and 4 weeks (all P > 0.05). Postoperative complications, classified using the modified Clavien system (18, 19), included fever (\geq 38.5°C), bleeding, pain and urosepsis. In terms of the rates of fever, pain and urosepsis, MPCNL group were all significantly higher than those in the V-UAS group (10.3 vs. 2.4%, P = 0.031; 14.9 vs. 2.4%, P = 0.003; 4.6 vs. 0.0%, P = 0.044; respectively). No significant difference was found between two groups in bleeding. Meanwhile, postoperative hospital stay in the V-UAS group was more shorten than that in the MPCNL group (3.7 vs. 5.9 days, P < 0.001).

4. Discussion

Ureteral stones are a common urological disease. As people's living standards improve, the prevalence of ureteral stones in the population is increasing. Surgical treatment for ureteral stones aims to completely remove them, relieve the obstruction, and control infection with as few complications as possible (6).

Variables, mean± SD or <i>n</i> (%)	V-UAS group (<i>n</i> = 86)	MPCNL group (n = 87)	<i>P</i> value		
Age, years	52.7 ± 9.3	51.3 ± 8.2	0.295		
BMI, kg/m ²	23.1 ± 3.9	22.6 ± 3.2	0.358		
Gender					
Male	37 (43.0)	41 (47.1)	-		
Female	49 (57.0)	46 (52.9)	0.588		
Hypertension history					
No	44 (51.2)	39 (44.8)	-		
Yes	42 (48.8)	48 (55.2)	0.404		
Diabetes history					
No	53 (61.6)	58 (66.7)	-		
Yes	33 (38.4)	29 (33.3)	0.489		
Mean stone size, cm	1.6 ± 0.4	1.5 ± 0.5	0.148		
Essence (Hounsfield units)	932.3 ± 107.9	856.4 ± 113.6	0.154		
Hydronephrosis					
Mild	27 (31.4)	30 (34.5)	0.666		
Moderate	36 (41.9)	38 (43.7)	0.809		
Severe	23 (26.7)	19 (21.8)	0.452		
Preoperative WBC, 10 ⁹ /L	9.7 ± 4.1	9.3 ± 3.6	0.496		
Preoperative CRP, mg/L	15.3 ± 5.4	16.1 ± 4.3	0.282		
Preoperative PCT, ng/ml	0.103 ± 0.04	0.107 ± 0.03	0.457		
Urine culture					
Negative	25 (29.1)	30 (34.5)	-		
Positive	61 (70.9)	57 (65.5)	0.445		
ESWL history					
No	29 (33.7)	33 (37.9)	-		
Yes	57 (66.3)	54 (62.1)	0.564		

TABLE 1 Comparisons of patients' demographics and preoperative clinical characteristics between two groups.

BMI, body mass index; SD, standard deviation; WBC, white blood cell; CRP, C reactive protein; PCT, procalcitonin.

*P < 0.05. **P < 0.01

With the recent progress in technology and equipment, the surgical treatment for ureteral stones has developed from single open surgery to multiple minimally-invasive surgical approaches, primarily including ESWL, RIRS, and PCNL (20). The success rate of ESWL for ureteral stones is low due to the anatomical location of the ureter, which affects the localization of ureteral stones and the full utilization of shock wave energy (21). According to the European Association of Urology, RIRS and PCNL are recommended as alternatives to remove 1–2 cm infectious upper ureteral stones (6).

In the past decade, we have used MPCNL with an 18-Fr access tract to decrease the risk of complications encountered with standard PCNL. However, the technique is not faultless. Compared with RIRS, MPCNL has a higher risk of complications. Moreover, the single-tract MPCNL has more blind areas in the renal collecting system than RIRS. Therefore, we developed a new technique that combines RIRS with V-UAS to avoid the shortcomings of MPCNL and improve therapeutic outcomes of 1–2 cm infectious upper ureteral stone removal. This was the first study to compare the clinical outcomes between RIRS with V-UAS and MPCNL.

RIRS with V-UAS can help accelerate stone fragments' extraction. Wu et al. (22) compared in 2022 a novel vacuum

TABLE 2 Comparisons of surgical outcomes	and postoperative clinical
characteristics between two groups.	

	<u> </u>				
Variables, mean± SD or <i>n</i> (%)	V-UAS group (<i>n</i> = 86)	MPCNL group (<i>n</i> = 87)	<i>P</i> value		
Operative time, min	61.4 ± 5.2	60.3 ± 5.6	0.183		
WBC, 10 ⁹ /L					
Postoperative 6 h	14.4 ± 3.1	13.6 ± 3.8	0.131		
Postoperative 24 h	15.5 ± 3.7	16.9 ± 3.0	0.007**		
Postoperative 48 h	9.3 ± 2.2	10.0 ± 1.8	0.02*		
Serum CRP concentration, mg/L					
Postoperative 6 h	62.5 ± 23.4	59.7 ± 12.3	0.325		
Postoperative 24 h	67.6 ± 19.1	74.6 ± 10.2	0.003**		
Postoperative 48 h	23.2 ± 11.6	26.7 ± 8.6	0.025*		
Serum PCT concentration, ng/ml					
Postoperative 6 h	0.179 ± 0.042	0.174 ± 0.033	0.385		
Postoperative 24 h	0.368 ± 0.093	0.421 ± 0.147	0.005**		
Postoperative 48 h	0.095 ± 0.037	0.112 ± 0.058	0.022*		
Initial SFS (postoperative	e 1 day)				
No	23 (26.8)	12 (13.8)	-		
Yes	63 (73.2)	75 (86.2)	0.034*		
SFS at the 2nd week end					
No	15 (17.4)	8 (9.2)	-		
Yes	71 (82.6)	79 (90.8)	0.110		
SFS at the 4nd week end					
No	5 (5.8)	4 (4.6)	-		
Yes	81 (94.2)	83 (95.4)	0.719		
Complications					
Fever	2 (2.4)	9 (10.3)	0.031*		
Bleeding	1 (1.2)	3 (3.4)	0.317		
Pain	2 (2.4)	13 (14.9)	0.003**		
Urosepsis	0 (0.0)	4 (4.6)	0.044*		
Stone compositions					
Calcium oxalate	17 (19.8)	19 (21.8)	0.737		
Calcium phosphate	12 (14.0)	15 (17.3)	0.551		
Struvite or carbonated apatite	53 (61.6)	51 (58.6)	0.686		
Uric acid or cysteine	4 (4.6)	2 (2.3)	0.398		
Postoperative hospital stay, days	3.7 ± 0.8	5.9 ± 0.5	<0.001**		

SD, standard deviation; WBC, white blood cell; CRP, C-reactive protein; PCT, procalcitonin; SFS, stone-free status.

P* < 0.05. *P* < 0.01.

suction ureteroscopic laser lithotripsy (URS) with the traditional URS for managing impacted upper ureteral stones. They concluded that vacuum suction URS was an effective modality for impacted upper ureteral stones, and has a shorter operating time, lower fever rate and a higher primary SFR compared with traditional URS. Our outcomes showed that the SFR in the V-UAS group at postoperative 1 day was significantly lower than that in the MPCNL group. However, there was no statistical significance between two groups in SFRs during postoperative 2 weeks and 4 weeks. Overall SFRs in two groups were similar after the follow-up period.

The complication rate in PCNL increases with the nephrostomy tract size (23, 24). MPCNL with an 18-Fr access tract decreases the percutaneous tract size and minimizes renal injury. Compared with 22–24 Fr access tracts used in standard PCNL, the 18 Fr access

10.3389/fsurg.2023.1200717

tract represents a 55.6% reduction in the nephrostomy tract surface area (25, 26). Therefore, our data showed no difference between the two groups in the bleeding rate. The reported infection complication rates for traditional RIRS and MPCNL range between 1.7 and 32.1% (27, 28). However, the incidence of this complication might be higher for infectious than non-infectious stones. To solve this problem and improve surgical safety, we adopted the novel V-UAS with RIRS. The second advantage of V-UAS was its potential to effectively prevent excessive intrarenal pressure by sucking out infectious substances during lithotripsy. Due to its simultaneous suction and continuous irrigation, it guarantees clear vision. It is worth mentioning that PCT is a highly sensitive and specific infection indicator, recognized as the most sensitive diagnostic indicator for urosepsis (29). Our study found that all infection indicators in the V-UAS group were lower than in the MPCNL group at the postoperative 24 h and 48 h. Therefore, the fever, pain, and urosepsis rates in the MPCNL group were significantly higher than those in the V-UAS group. Furthermore, the postoperative hospital stay in the MPCNL group was longer than that in the V-UAS group.

This study also had some limitations. The follow-up was short and may have affected the outcome. Furthermore, we did not use computed tomography in all patients during follow-up, which might have biased the diagnosis of residual stones. Finally, this was a single-center study with a small sample. There may have been a certain amount of sampling error. Therefore, large-scale multicenter prospective studies are required to prove our conclusions. The ideal procedure will likely be formulated through a long period of clinical applications and observations.

5. Conclusions

Our study showed that RIRS with V-UAS, a new partnership to treat 1–2 cm infectious upper ureteral stones, was satisfying as it achieved a high SFR rate and a low rate of infectious complications. This method was safe and reproducible in clinical practice. However, therapeutic plans need to be individualized and perfected according to other factors such as economic burden, prevailing custom, patient's wishes, and stone essence.

References

1. Knoll T, Schubert AB, Fahlenkamp D, Leusmann DB, Wendt-Nordahl G, Schubert G. Urolithiasis through the ages: data on more than 200,000 urinary stone analyses. *J Urol.* (2011) 185(4):1304–11. doi: 10.1016/j.juro. 2010.11.073

2. Daudon M, Doré JC, Jungers P, Lacour B. Changes in stone composition according to age and gender of patients: a multivariate epidemiological approach. *Urol Res.* (2004) 32(3):241–7. doi: 10.1007/s00240-004-0421-y

3. Bichler KH, Eipper E, Naber K, Braun V, Zimmermann R, Lahme S. Urinary infection stones. Int J Antimicrob Agents. (2002) 19(6):488–98. doi: 10.1016/S0924-8579(02)00088-2

4. Pearle MS, Goldfarb DS, Assimos DG, Curhan G, Denu-Ciocca CJ, Matlaga BR, et al. Medical management of kidney stones: AUA guideline. *J Urol.* (2014) 192 (2):316–24. doi: 10.1016/j.juro.2014.05.006

5. Abdelhafez MF, Bedke J, Amend B, ElGanainy E, Aboulella H, Elakkad M, et al. Minimally invasive percutaneous nephrolitholapaxy (PCNL) as an effective and safe

Data availability statement

The raw data supporting the conclusions of this article will be made available by the authors, without undue reservation.

Ethics statement

The studies involving human participants were reviewed and approved by Ethics Committee of the Affiliated Jiangning Hospital of Nanjing Medical University. Written informed consent to participate in this study was provided by the participants' legal guardian/next of kin. Written informed consent was obtained from the individual(s) for the publication of any potentially identifiable images or data included in this article.

Author contributions

QT: project development. PL and XZ: data collection. RT and YD: data analysis and manuscript writing. All authors contributed to the article and approved the submitted version.

Conflict of interest

The authors declare that the research was conducted in the absence of any commercial or financial relationships that could be construed as a potential conflict of interest.

Publisher's note

All claims expressed in this article are solely those of the authors and do not necessarily represent those of their affiliated organizations, or those of the publisher, the editors and the reviewers. Any product that may be evaluated in this article, or claim that may be made by its manufacturer, is not guaranteed or endorsed by the publisher.

procedure for large renal stones. BJU Int. (2012) 110:E1022–6. doi: 10.1111/j.1464-410X.2012.11191.x

6. Türk C, Petřík A, Sarica K, Seitz C, Skolarikos A, Straub M, et al. EAU Guidelines on interventional treatment for urolithiasis. *Eur Urol.* (2016) 69:475–82. doi: 10.1016/j. eururo.2015.07.041

7. Bag S, Kumar S, Taneja N, Sharma V, Mandal AK, Singh SK. One week of nitrofurantoin before percutaneous nephrolithotomy significantly reduces upper tract infection and urosepsis: a prospective controlled study. *Urology.* (2011) 77 (1):45–9. doi: 10.1016/j.urology.2010.03.025

8. Doizi S. Intrarenal pressure: what is acceptable for flexible ureteroscopy and percutaneous nephrolithotomy? *Eur Urol Focus.* (2021) 7:31-3. doi: 10.1016/j.euf. 2021.01.010

9. Guven S, Yigit P, Tuncel A, Karabulut İ, Sahin S, Kilic O, et al. Retrograde intrarenal surgery of renal stones: a critical multi-aspect evaluation of the outcomes

by the turkish academy of urology prospective study group (ACUP study). World J Urol. (2021) 39:549–54. doi: 10.1007/s00345-020-03210-2

10. Tokas T, Herrmann TRW, Skolarikos A, Nagele U. Pressure matters: intrarenal pressures during normal and pathological conditions, and impact of increased values to renal physiology. *World J Urol.* (2019) 37:125–31. doi: 10.1007/s00345-018-2378-4

11. Yang J, Tao RZ, Lu P, Chen MX, Huang XK, Chen KL, et al. Efficacy analysis of self-help position therapy after holmium laser lithotripsy via flexible ureteroscopy. *BMC Urol.* (2018) 18(1):33. doi: 10.1186/s12894-018-0348-1

12. Brain E, Geraghty R, Lovegrove C, Yang B, Somani B. Natural history of posttreatment kidney stone fragments: a systematic review and meta-analysis. *J Urol.* (2021) 206:526–38. doi: 10.1097/JU.00000000001836

13. Ozgor F, Simsek A, Binbay M, Akman T, Kucuktopcu O, Sarilar O, et al. Clinically insignificant residual fragments after flexible ureterorenoscopy: medium-term follow-up results. *Urolithiasis.* (2014) 42(6):533–8. doi: 10.1007/s00240-014-0691-y

14. Tiselius H-G, Andersson A. Stone burden in an average Swedish population of stone formers requiring active stone removal: how can the stone size be estimated in the clinical routine? *Eur Urol.* (2003) 43:275–81. doi: 10.1016/S0302-2838(03)00006-X

15. Ghani KR, Wolf JS Jr. What is the stone-free rate following flexible ureteroscopy for kidney stones? *Nat Rev Urol.* (2015) 12(7):363. doi: 10.1038/nrurol.2015.133

16. Dauw CA, Simeon L, Alruwaily AF, Sanguedolce F, Hollingsworth JM, Roberts WW, et al. Contemporary practice patterns of flexible ureteroscopy for treating renal stones: results of a worldwide survey. *J Endourol.* (2015) 29(11):1221–30. doi: 10.1089/ end.2015.0260

17. Huang Z, Fu F, Zhong Z, Zhang L, Xu R, Zhao X. Flexible ureteroscopy and laser lithotripsy for bilateral multiple intrarenal stones: is this a valuable choice? *Urology*. (2012) 80:800–4. doi: 10.1016/j.urology.2012.05.013

18. Singh AK, Shukla PK, Khan SW, Rathee VS, Dwivedi US, Trivedi S. Using the modified clavien grading system to classify complications of percutaneous nephrolithotomy. *Curr Urol.* (2018) 11(2):79–84. doi: 10.1159/000447198

19. Labate G, Modi P, Timoney A, Cormio L, Zhang X, Louie M, et al. The percutaneous nephrolithotomy global study: classification of complications. *J Endourol.* (2011) 25:1275–80. doi: 10.1089/end.2011.0067

20. Chung KJ, Kim JH, Min GE, Park HK, Li S, Del Giudice F, et al. Changing trends in the treatment of nephrolithiasis in the real world. *J Endourol.* (2019) 33:248–53. doi: 10.1089/end.2018.0667

21. Schlomer BJ. Urologic treatment of nephrolithiasis. Curr Opin Pediatr. (2020) 32 (2):288-94. doi: 10.1097/MOP.0000000000849

22. Wu ZH, Wang YZ, Liu TZ, Wang XH, Zhang C, Zhang WB, et al. Comparison of vacuum suction ureteroscopic laser lithotripsy and traditional ureteroscopic laser lithotripsy for impacted upper ureteral stones. *World J Urol.* (2022) 40(9):2347–52. doi: 10.1007/s00345-022-04075-3

23. Sabnis RB, Ganesamoni R, Sarpal R. Miniperc: what is its current status? *Curr Opin Urol.* (2012) 22:129–33. doi: 10.1097/MOU.0b013e3283502fb4

24. Yamaguchi A, Skolarikos A, Buchholz NP, Chomón GB, Grasso M, Saba P, et al. Operating times and bleeding complications in percutaneous nephrolithotomy: a comparison of tract dilation methods in 5,537 patients in the clinical research office of the endourological society percutaneous nephrolithotomy global study. *J Endourol.* (2011) 25:933–9. doi: 10.1089/end.2010.0606

25. Cheng F, Yu W, Zhang X, Yang S, Xia Y, Ruan Y. Minimally invasive tract in percutaneous nephrolithotomy for renal stones. *J Endourol.* (2010) 24:1579–82. doi: 10.1089/end.2009.0581

26. Knoll T, Wezel F, Michel MS, Honeck P, Wendt-Nordahl G. Do patients benefit from miniaturized tubeless percutaneous nephrolithotomy? A comparative prospective study. *J Endourol.* (2010) 24:1075–9. doi: 10.1089/end.2010.0111

27. Berardinelli F, De Francesco P, Marchioni M, Cera N, Proietti S, Hennessey D, et al. Infective complications after retrograde intrarenal surgery: a new standardized classification system. *Int Urol Nephrol.* (2016) 48(11):1757–62. doi: 10.1007/s11255-016-1373-1

28. Seitz C, Desai M, Häcker A, Hakenberg OW, Liatsikos E, Nagele U, et al. Incidence, prevention, and management of complications following percutaneous nephrolitholapaxy. *Eur Urol.* (2012) 61(1):146–58. doi: 10.1016/j.eururo.2011.09.016

29. Petrov MS, Shanbhag S, Chakraborty M, Phillips AR, Windsor JA. Organ failure and infection of pancreatic necrosis as determinants of mortality in patients with acute pancreatitis. *Gastroenterology*. (2010) 139(3):813–20. doi: 10. 1053/j.gastro.2010.06.010