

Treatment of Familial Hypercholesterolemia with Intracranial Xanthoma: Case Report

XiaoBo Kou, LunXin Liu and LiangXue Zhou*

Department of Neurosurgery, West China Hospital, Si chuan University Chengdu, China

Intracranial xanthoma is a rare benign intracranial tumor. It often occurs in patients with hyperlipidemia. Intracranial xanthomas grow slowly, and clinical symptoms only appear when the mass compresses the surrounding tissues, so early diagnosis of the disease is difficult.

Keywords: xanthoma, familial hypercholesterolemia, intracranial, ezetimibe, retrosigmoid sinus approach

LEARNING POINT FOR CLINICIANS

OPEN ACCESS

Edited by:

Mario Ganau, Oxford University Hospitals NHS Trust, United Kingdom

Reviewed by:

Ryan Temel, University of Kentucky, United States Jacques Genest, McGill University, Canada Robert Hegele, Western University (Canada), Canada

> *Correspondence: LiangXue Zhou zhlxlll@163.com

Speciality section:

This article was submitted to Neurosurgery, a section of the journal Frontiers in Surgery

> Received: 14 February 2022 Accepted: 14 April 2022 Published: 03 May 2022

Citation:

Kou X, Liu L and Zhou L (2022) Treatment of Familial Hypercholesterolemia with Intracranial Xanthoma: Case Report. Front. Surg. 9:875422. doi: 10.3389/fsurg.2022.875422 Intracranial xanthoma is a rare benign intracranial tumor. It often occurs in patients with hyperlipidemia. Intracranial xanthomas grow slowly, and clinical symptoms only appear when the mass compresses the surrounding tissues, so early diagnosis of the disease is difficult.

CASE REPORT

A 25-year-old female complained of right-sided facial paralysis and hearing loss for 4 years, and an intracranial mass was found for 1 week. The patient had a history of left elbow xanthoma resection (Figure 2D) and familial hypercholesterolemia; the patient's LDL-R genetic test showed a T-G mutation at position 97 in exon 6 (Figure 1C), supporting the diagnosis of homozygous familial hypercholesterolemia (HoFH); her parents had no relevant medical history, and her brother was diagnosed with heterozygous familial hypercholesterolemia (HeFH). Positive sign: the right eye was incompletely closed, the right frontal lines and nasolabial fold became shallow, right ear hearing loss was observed, and multiple masses were seen in the skin of the right popliteal fossa and buttocks (Figure 2C), and excision of a left elbow mass (Figure 2D). MRI showed the following: right middle posterior skull base mixed density mass (size of $4.6 \text{ cm} \times 4.1 \text{ cm} \times 3.7 \text{ cm}$), focal bone destruction (Figure 1A); Coronary CTA showed: Moderate stenosis at the origin of the left common carotid artery(Figure 1B); cholesterol (TC): 14.9 mmol/L, low-density lipoprotein (L-DL): 12.87 mmol/L. After admission, ezetimibe was taken orally to reduce blood lipids. All tumors were removed by a surgray throwed retrosigmoid sinus approach under electrophysiological monitoring. Postoperative pathology showed xanthoma (Figure 2A,B).

DISCUSSION

The formation of xanthoma may be due to vascular adventitial cells ingesting lipoproteins and macrophage aggregates. Following lipoprotein exudation, these cells transform into vacuolized foam cells, within which serum lipoproteins are metabolized. Subsequent aggregation of cholesteryl esters, cholesterol, and phospholipids leads to the formation of xanthomas. According to whether companion

1

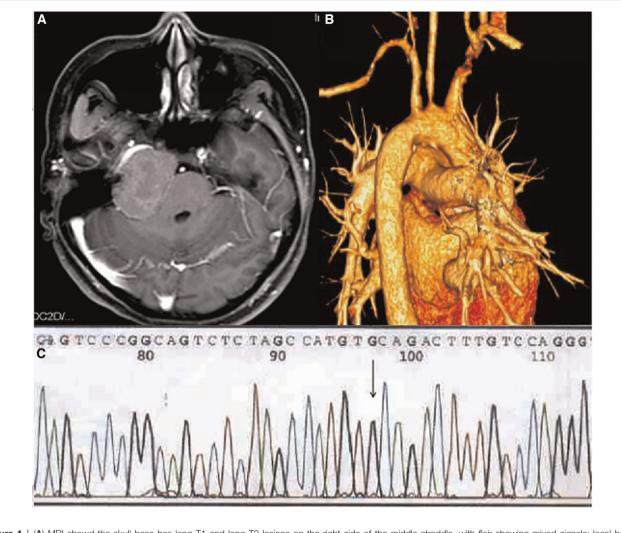

Figure 1 | (A) MRI showd the skull base has long T1 and long T2 lesions on the right side of the middle straddle, with flair showing mixed signals; local bone destruction in the lesion. (B) Coronary CTA showed multiple mural thrombus with calcification in the proximal segment of the aortic arch and the three branches of the superior arch, moderate stenosis at the origin of the left common carotid artery. (C) T-G mutation at position 97 in exon 6 of LDL-R gene (arrow).

has hyperlipoproteinemia, it can be divided into two kinds: hyperlipoproteinemia xanthoma and nonhyperlipoproteinemia xanthoma (1). Here, we present a rare case of HoFH complicated with intracranial xanthoma.

The pathogenesis of xanthoma is still controversial. At present, there are two theories about the formation mechanism of xanthoma. One theory is that local trauma or hemorrhage leakage causes lipids to enter peripheral tissues from blood vessels. The lipids accumulate in the cells and are swallowed by macrophages to form foamy macrophages and extracellular cholesterol. Crystals enter the gap and induce inflammation in macrophages and fibroblasts. The other theory is that abnormal elevation of blood lipids leads to an inflammatory response in undifferentiated mesenchymal cells. After a series of inflammatory reactions, they are phagocytosed by macrophages to form foam cells. This article reports that the formation of intracranial xanthomas may be related to the deposition of cholesterol crystals or the blockage of the adjacent mastoid air cells, leading to local tissue hypoxia and blood cell necrosis (2, 3). It has been reported in the literature that intracranial xanthomas mostly occur in the temporal occipital region (4). The MR manifestations are mixed T1 and T2 signals, with flaky fat signal shadows, which are distinguished from diseases such as lipomas, cholesteatoma, and skull tumors (5). Small xanthomas may have no clinical manifestations when there is no pressure on the surroundings. Imaging examination can help us make an early diagnosis and determine the range of lesions and their adjacent relationships (6).

Xanthoma is a rare benign intracranial tumor that needs to be differentiated from meningioma, cholesteatoma, lipoma, and other intracranial tumors. Early diagnosis of HoFH and effective drug treatment may reduce the incidence of xanthoma. For xanthomas with clinical manifestations, complete or partial resection of the tumor is required to relieve symptoms, and drugs are given for etiological treatment to prevent recurrence after surgery. In the future, gene therapy is worth looking forward to, and it may fundamentally solve this problem.

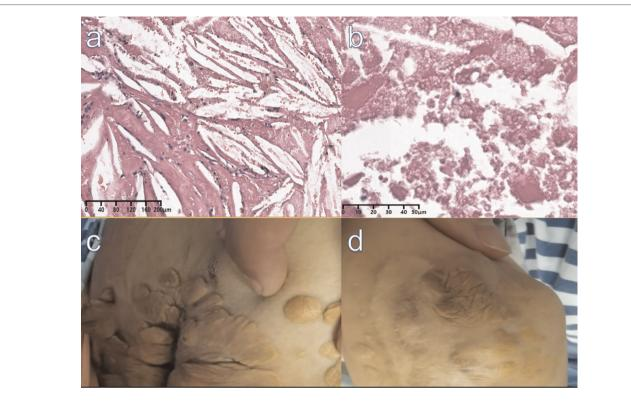

FIGURE 2 | (A) (H&E,X10), (B) (H&E,X40): Pathology showed fibrous tissue hyperplasia with abundant cholesterol fissures, Foam cell aggregation with necrosis and calcification. (C) Xanthomas on the skin of the buttocks. (D) Scar and residual xanthoma after excision of left elbow mass.

DATA AVAILABILITY STATEMENT

The original contributions presented in the study are included in the article/Supplementary Material, further inquiries can be directed to the corresponding author/s.

ETHICS STATEMENT

Ethical approval for this case report by the West China Hospital of Sichuan University is available on request. Written informed

REFERENCES

- Dung PTV, Son TT, Thuy TTH, Chien VH, Duy TT, Huy LV. Surgical treatment of multiple large tuberous xanthomas in familial hypercholesterolemia: A case report. *Int J Surg Case Rep.* (2021) 89:106596. doi: 10.1016/j.ijscr.2021.106596
- Zhao C, Kong M, Cao L, Zhang Q, Fang Y, Ruan W, et al. Multiple large xanthomas: a case report. Oncol Lett. (2016) 12(6):4327–32. doi: 10.3892/ol.2016. 5282
- Aljenedil S, Ruel I, Watters K, Genest J. Severe xanthomatosis in heterozygous familial hypercholesterolemia. *J Clin Lipidol*. (2018) 12(4):872–7. doi: 10.1016/ j.jacl.2018.03.087
- Asano K, Sato J, Matsuda N, Ohkuma H. A rare case of primary bone xanthoma of the clivus. *Brain Tumor Pathol.* (2012) 29(2):123–8. doi: 10. 1007/s10014-011-0073-x
- González-García L, Asenjo-García B, Bautista-Ojeda MD, Domínguez-Páez M, Romero-Moreno L, Martín-Gallego Á, et al. Endoscopic endonasal resection of

consent was obtained from the patient for publication of this Case Report and any accompanying images. A copy of the written consent is available for review by the Editor-in-Chief of this journal.

AUTHOR CONTRIBUTIONS

XBK and LXL are the Co-first author, LXZ is the correspondence author. All authors contributed to the article and approved the submitted version.

clival xanthoma: case report and literature review. *Neurosurg Rev.* (2015) 38 (4):765-9. doi: 10.1007/s10143-015-0630-6

 Meng C, Qiu Q, Su X. A case report of FH combined with bilateral temporal bone xanthomas and literature review. *Chin J Otol.* (2011) 9(4):426–9. doi: 10. 3969/j.issn.1672-2922.2011.04.017

Conflict of Interest: The authors declare that the research was conducted in the absence of any commercial or financial relationships that could be construed as a potential conflict of interest.

Publisher's Note: All claims expressed in this article are solely those of the authors and do not necessarily represent those of their affiliated organizations, or those of the publisher, the editors and the reviewers. Any product that may be evaluated in this article, or claim that may be made by its manufacturer, is not guaranteed or endorsed by the publisher.

Copyright © 2022 Kou, Liu and Zhou. This is an open-access article distributed under the terms of the Creative Commons Attribution License (CC BY). The use, distribution or reproduction in other forums is permitted, provided the original author(s) and the copyright owner(s) are credited and that the original publication in this journal is cited, in accordance with accepted academic practice. No use, distribution or reproduction is permitted which does not comply with these terms.