Check for updates

OPEN ACCESS

EDITED BY Julián Benito León, University Hospital October 12, Spain

REVIEWED BY Prabhat Adhikari, Center for American Medical Specialists, Nepal Marina Eremeeva, Georgia Southern University, United States

*CORRESPONDENCE Fang Liu ⊠ liufang_cd424@126.com Li-li Luo ⊠ lily19820820@163.com

RECEIVED 13 October 2023 ACCEPTED 19 April 2024 PUBLISHED 09 May 2024

CITATION

Jian H, Yang Q-x, Duan J-x, Lai S-y, Che G-l, Teng J, Chang L, Liu X-j, Luo L-l and Liu F (2024) mNGS helped diagnose scrub typhus-associated HLH in children: a report of two cases. *Front. Public Health* 12:1321123. doi: 10.3389/fpubh.2024.1321123

COPYRIGHT

© 2024 Jian, Yang, Duan, Lai, Che, Teng, Chang, Liu, Luo and Liu. This is an openaccess article distributed under the terms of the Creative Commons Attribution License (CC BY). The use, distribution or reproduction in other forums is permitted, provided the original author(s) and the copyright owner(s) are credited and that the original publication in this journal is cited, in accordance with accepted academic practice. No use, distribution or reproduction is permitted which does not comply with these terms.

mNGS helped diagnose scrub typhus-associated HLH in children: a report of two cases

Hui Jian^{1,2}, Qiu-xia Yang^{1,2}, Jia-xin Duan^{1,2}, Shu-yu Lai^{1,2}, Guang-lu Che^{1,2}, Jie Teng^{1,2}, Li Chang^{1,2}, Xiao-juan Liu^{1,2}, Li-li Luo^{2,3}* and Fang Liu^{1,2}*

¹Department of Laboratory Medicine, West China Second University Hospital, Sichuan University, Chengdu, China, ²Key Laboratory of Obstetric and Gynecologic and Pediatric Diseases and Birth Defects of Ministry of Education, Sichuan University, Chengdu, China, ³Department of Pediatric Critical Care Medicine, West China Second University Hospital, Sichuan University, Chengdu, China

Background: Scrub typhus, caused by the *Orientia tsutsugamushi* (*Ot*), is a widespread vector-borne disease transmitted by chigger mites. Hemophagocytic lymphohistiocytosis (HLH) is considered to be one of the potentially severe complications. The diagnosis of scrub typhus-associated HLH may be overlooked due to the non-specific clinical characteristics and the absence of pathognomonic eschar.

Case presentation: We obtained clinical data from two patients in the South of Sichuan, China. The first case involved a 6-year-old girl who exhibited an unexplained fever and was initially diagnosed with sepsis, HLH, and pulmonary infection. The other patient presented a more severe condition characterized by multiple organ dysfunction and was initially diagnosed with septic shock, sepsis, HLH, acute kidney injury (AKI), and pulmonary infection. At first, a specific examination for scrub typhus was not performed due to the absence of a characteristic eschar. Conventional peripheral blood cultures yielded negative results in both patients, and neither of them responded to routine antibiotics. Fortunately, the causative pathogen *Orientia tsutsugamushi (Ot)* was detected in the plasma samples of both patients using metagenomics next-generation sequencing (mNGS) and further confirmed by polymerase chain reaction. Subsequently, they both were treated with doxycycline and recovered quickly.

Conclusion: The unbiased mNGS provided a clinically actionable diagnosis for an uncommon pathogen-associated infectious disease that had previously evaded conventional diagnostic approaches.

KEYWORDS

scrub typhus, hemophagocytic lymphohistiocytosis, metagenomics next-generation sequencing, *Orientia tsutsugamushi*, sepsis

1 Introduction

Scrub typhus caused by *Orientia tsutsugamushi* (Ot) is a widespread vector-borne disease transmitted by the chigger mite (1, 2). It is a significant etiology of sudden onset of high fever in several countries within the Asia Pacific region (3). The reported mortality rate for untreated patients is 6%, whereas it is 1.4% for treated patients. Limited evidence suggests a significantly

higher mortality rate of up to 70% in the absence of appropriate treatment (4, 5). The clinical signs are characterized by non-specific symptoms, including sudden onset of high fever, pneumonia, headache, and fatigue (6). The pathognomonic eschar is characteristic of scrub typhus. A subset of patients may develop serious complications, such as respiratory distress, acute kidney failure, myocarditis, and encephalopathy (7). These events are more likely to occur in cases that have been misdiagnosed due to the oversight or absence of eschars (8).

Hemophagocytic lymphohistiocytosis (HLH), a potentially severe complication of scrub typhus that predominantly affects children, is a life-threatening disorder that can lead to multiorgan failure and mortality (9). Clinical diagnosis can be challenging due to the overlapping symptoms shared with other infections which may also induce HLH (10). Here, we present two cases of scrub typhusassociated HLH in pediatric patients with sudden onset of fever and multi-systemic involvement. Initially, a specific examination for scrub typhus was not performed due to the absence of a characteristic eschar. However, the successful diagnosis was achieved through the utilization of metagenomic next-generation sequencing (mNGS). Appropriate antibiotics were administered and the patients recovered quickly.

2 Case presentation

2.1 Case 1

The first patient was a 6-year-old girl who was not known to have suffered from any prior diseases. She lived in Panzhihua, a city located in southwest China, bordering on Yunnan Province-where the scrub typhus is endemic. She experienced a repeated high fever of 39.6°C for a week. She was initially treated with cephalosporin drugs and Motrin suspension (specific drug name and dose are unknown) for a suspected upper respiratory tract infection at a nearby hospital for two days, but the effect was not ideal. Scrub typhus was not initially considered as eschar had not appeared on her body. Her body temperature had risen to 40.6°C. She was transferred to the West China Second University Hospital for further care on August 18, 2023.

On admission, routine examination revealed abnormal blood values including elevated CRP levels and lowered hemoglobin and platelet count: hemoglobin was 107 g/L (110-146 g/L), her platelet count was 32×109 platelets/L (100-450×109/L), and C-reactive protein level was 52.8 (0-8 mg/L). The fibrinolytic system was significantly abnormal: fibrin degradation products were 34.23 $(0-5.0 \,\mu\text{g/mL})$ and D-dimer was 10.97 $(0-0.5 \,\text{mg/L}, \text{FEU})$. There were also iron metabolism disturbances, including serum iron (SI 1.08) (7.8-32.3 µmol/L) and serum ferritin (SF 2134.6) (10-291 ng/mL). Other detailed laboratory test results are summarized in Supplementary Table S1. The chest computed tomography (CT) revealed scattered and patchy shadows in both lungs. Bone marrow examination disclosed hemophagocytosis. Hepatosplenomegaly and lymph node enlargement were not observed, and there was no significant ulcer or eschar. The serological, cultural, and polymerase chain reaction (PCR) tests yielded no evidence of other common pathogens, including EBV (Epstein-Barr virus) and TORCH (toxoplasmosis, other, rubella, cytomegalovirus, and herpes). The timeline of case 1 is shown in Figure 1A. The laboratory findings of PLT, CRP, and body temperature during her hospitalization are shown in Figure 2A. Other detailed laboratory test results during hospitalization are summarized in Supplementary Table S1.

Taking into account the patient's medical background, along with the findings from laboratory and imaging tests, the following initial diagnoses were established: (1) sepsis, (2) HLH, and (3) pulmonary infection. The medication therapy of intravenous cefoperazone and sulbactam (0.9 g intravenous per day) was initiated on the 1st day of admission. However, due to a lack of response to treatment for two consecutive days (with continuous fever exceeding 37.5°C), the antibiotic was changed to meropenem (0.5 g intravenous per day). However, its efficacy remained unsatisfactory.

In order to make a definitive diagnosis, blood samples were collected on the 4th day of admission (21 August 2023) for mNGS analysis. A detailed protocol is provided in the Supplementary material. Subsequently, on the next day, a total of 318 sequences of Ot were detected in the plasma sample (22 August 2023), with a genome coverage and relative abundance of 1.10% and 64.5%, respectively (Figures 3A,C). Consequently, the patient was diagnosed with scrub typhus-associated HLH, and antibiotic treatment was changed to piperacillin-tazobactam combination and doxycycline (20 mg, orally administered twice daily for 8 days). The patient exhibited a rapid recovery of both body temperature and platelet count on the subsequent day (Figure 2A). Other vital signs and the inflammatory indicators gradually returned to within the normal range (Supplementary Table S1). The symptoms gradually resolved, and the administration of doxycycline was discontinued on 30 August 2023, with the subsequent discharge of the patient on the next day. An additional blood sample was collected on the same day as mNGS and was subjected to qPCR validation, for retrospective validation (11). The qPCR protocol is provided in the Supplementary material. The result confirmed the presence of an Ot infection with a Ct value of 33.62.

2.2 Case 2

A 10-year-old girl was admitted to our hospital with a history of repeated high fever (37.5–39.8°C) and abdominal pain in the right lower quadrant, for one week. This patient lived in Xichang, a city bordering Yunnan Province. Scrub typhus was not initially considered in this case too, as eschar had not appeared on her body. After empirical treatment with cephalosporin drugs and Motrin suspension (specific drug name and dose are unknown), the patient developed dyspnea and multiple organ dysfunction. The patient was then transferred to the intensive care unit (ICU) of our hospital for further treatment.

Physical examination revealed the following vital signs: a temperature of 39.9°C; heart rate of 154/min, respiration rate of 42/ min, and a blood pressure of 79/31 mmHg. A blood routine examination showed a platelet count of 25×10^9 /L ($100-450 \times 10^9$ /L). Her fibrinolytic system was significantly abnormal: fibrin degradation products were 51.79 (0-5.0 µg/mL) and D-dimer was 18.87 (0-0.5 mg/L, FEU). Furthermore, the C-reactive protein level was 61.2 (0-8 mg/L) and the serum ferritin level was SF 3163 (10-291 ng/mL). The serum creatinine (Scr) level was 101.79 (17.3-54.6 µmol/L). Other summarized detailed laboratory test results are in Supplementary Table S2. Abdominal computerized tomography revealed hepatosplenomegaly and an enlarged appendix. The chest computed tomography (CT) revealed bilateral pneumonia. Bone marrow examination revealed hemophagocytosis, but malignancy was

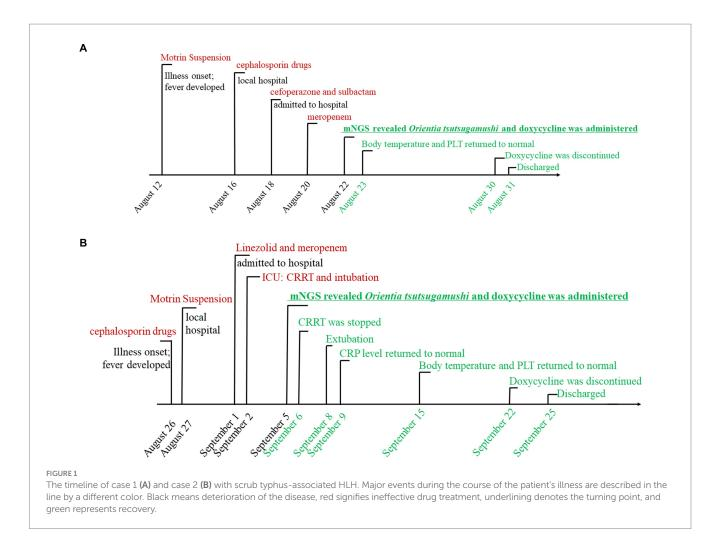

not observed, and there was no significant ulcer or eschar. The serological examinations yielded negative results for common pathogens, including EBV (Epstein–Barr virus) and TORCH (toxoplasmosis, other, rubella, cytomegalovirus, and herpes). Conventional peripheral blood culture also yielded negative results. The timeline of case 2 is shown in Figure 1B. The laboratory findings of PLT, CRP, and body temperature during her hospitalization are shown in Figure 2B. Other detailed laboratory test results from admission to discharge are summarized in Supplementary Table S2.

Taking into account the patient's medical background, along with the findings from laboratory and imaging tests, the following initial diagnoses were established: (1) septic shock, (2) sepsis, (3) HLH, (4) acute kidney injury (AKI), and (5) pulmonary infection. The mechanical ventilation and continuous renal replacement therapy (CRRT) were initiated quickly to address multiorgan failure. Linezolid and meropenem (0.5 g intravenous per day) were started as empirical therapy for 4 consecutive days. However, the patient continued to experience persistent fever exceeding 38.5°C.

On day 4 after admission, blood samples were collected and sent for mNGS analysis (4 September 2023). After 24h, on 5 September 2023, the analysis revealed a total of 11,387 sequences of *Ot*, with a genome coverage and relative abundance of 25.12 and 99.12%, respectively (Figures 3B,D). Consequently, Scrub typhus-associated HLH was diagnosed, and antibiotic treatment was changed to doxycycline (20 mg, orally administered twice daily). The C-reactive protein level exhibited a rapid decline and returned to baseline after 4 days of treatment (9

September 2023). Subsequently, following a 10-day treatment period, the patient's body temperature and platelet count gradually normalized by 15 September 2023 (Figure 2B). The symptoms gradually resolved while other blood and biochemical indicators exhibited a gradual recovery (Supplementary Table S2). The administration of doxycycline was discontinued on 22 September 2023, and the patient was discharged three days later. After 4 days of doxycycline treatment (9th September), an additional blood sample was collected and subjected to qPCR for retrospective validation (11). The qPCR result validated the finding of mNGS analysis with a Ct value of 33.96.

3 Discussion

Diagnosis of scrub typhus may be overlooked unless there is a significant level of suspicion, due to the non-specific clinical features. A typical eschar is a key to diagnosis, however, it was not observed in either of the two cases. The results of culture, serology, and PCR for other epidemic pathogens were all negative. While we had no idea about the causative agent, 318 and 11,387 *Ot* reads were detected, respectively, by mNGS from the plasma samples of both patients. Appropriate antibiotics were administered and the patients recovered quickly.

It has been reported that weather factors are significantly associated with the occurrence and transmission of scrub typhus in China (12). The Southern region of China exhibits a bimodal seasonal pattern, characterized by a large peak in June and a small peak in

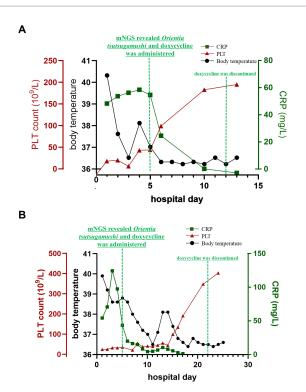

FIGURE 2

Clinical laboratory examination values during both patients' hospitalization. C-reactive protein (CRP, green line) and body temperature (black line) were quickly decreased, as well as the serum ferritin line was excluded in this figure. the blood platelet (PLT, red line) was increased obviously own to the treatment of doxycycline. September (13). Yunnan province stands out as one of the predominant endemic regions in China (14). Both patients in our study came from cities adjacent to Yunnan Province. Clinical presentations included pathognomonic eschar, as well as symptoms such as elevated body temperature, headache, and other general flu-like signs (15). Eschar is a characteristic clinical manifestation and has been reported in varying percentages (ranging from 1 to 97%) of patients depending on geographic regions and studies (16-19). Elevated body temperature is commonly observed in approximately 95-100% of confirmed cases. Neither patient in our study had a specific eschar, and due to the non-specific clinical manifestations during the early stage of the disease prior to admission, the diagnosis was overlooked leading to a rapid progression into sepsis. Relevant knowledge and a comprehensive understanding of the diverse manifestations of this pathogen among clinicians are crucial for reducing morbidity and mortality.

The initial perception of HLH was that it primarily affected infants with mutations in *PRF1*, *UNC13D*, and *STX11* genes (20). However, further research has shown that this syndrome can also be found in adolescents and adults, leading to the introduction of the "secondary HLH (SHLH)" (21, 22). The occurrence of SHLH is linked to a range of stimuli, such as pathogen infections, malignant lymphoma, and collagen diseases. Previous studies have demonstrated that scrub typhus can also induce hemophagocytosis during the early stage of the disease (10). The possibility of scrub typhus-associated HLH should be considered in patients presenting unidentifiable fever, significantly increased levels of CRP, pancytopenia, and especially those with suspected exposure history. In our research, both patients were initially overlooked until the mNGS revealed the true pathogen.

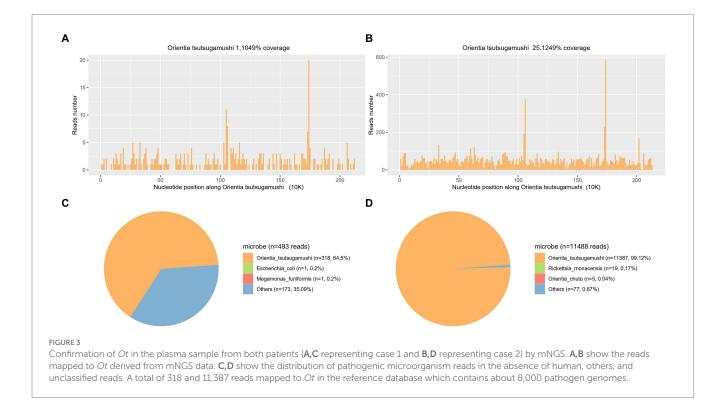

In our study, both patients demonstrated remarkable resolution with the administration of appropriate antibiotic therapy. The clinical outcome in scrub typhus-associated HLH was found to compare relatively well with that in HLH associated with other secondary causes (10). The documented overall mortality rate of scrub typhusassociated HLH was 6.7% (10). In comparison, the mortality rate in HLH cases linked to EBV has been documented at 14.1% (23), and approximately 50% in tuberculosis (24). Although the prognosis of scrub typhus illness is generally favorable, severe or fatal complications may arise in cases where misdiagnosis occurs due to the oversight or absence of eschars (25). Many reports have emphasized the significance of early diagnosis and timely treatment in facilitating rapid recovery and reducing mortality rates.

Scrub typhus results in multisystem involvement, such as pulmonary, central nervous, and renal systems, as well as the hematological system (10). Typically Acute Respiratory Distress Syndrome (ARDS), which is frequently observed in pediatric cases, carries a high mortality rate (10, 26). The second patient in our study received one week of invasive artificial ventilation. Neurological impairment is observed in approximately 20% of individuals with scrub typhus, impacting both the central and peripheral nervous systems, frequently resulting in more severe clinical outcomes (27). AKI in scrub typhus is another potentially life-threatening complication (28, 29). The second patient's renal function was recovered after 5 days of CRRT. Early diagnosis and timely treatment are important for the patient's rapid recovery.

The diagnostic methods of serology, culture, and PCR were commonly employed but exhibited several limitations in their accuracy and reliability (30). The oldest test in current use is the Weil-Felix reaction, which is inexpensive and easy to perform, and results are available overnight; however, it lacks specificity and sensitivity (31). The indirect fluorescent antibody (IFA) test is more sensitive, and results are available in a couple of hours; however, the test is more expensive and requires considerable training (32). The culture of Ot poses significant challenges and risks, necessitating execution at special research institutions (33). PCR is primarily employed as a confirmatory test rather than a screening tool due to the presence of numerous pathogenic bacteria in the clinic (34). The mNGS, a high-throughput, fast, and unbiased DNA/RNA detection method, possesses the potential to comprehensively detect a wide spectrum of pathogens in a single test (35). Notably, mNGS exhibits superior sensitivity compared to conventional culture methods, particularly when dealing with special pathogens and novel organisms (36). In this study, on days 4 and 5 of hospitalization, the causative pathogen was identified as Ot through mNGS. This result directly contributed to the patient's remarkable diagnosis and treatment, leading to a favorable outcome.

In summary, *Orientia tsutsugamushi*, in HLH patients with no typical eschar lesions, was detected using mNGS. This research indicates that mNGS has the potential to serve as a valuable approach for identifying unknown agents, especially when specific clinical symptoms are absent. Early diagnosis and prompt initiation of appropriate therapy are important to avoid further deterioration.

Data availability statement

The datasets presented in this study can be found in online repositories. The names of the repository/repositories and

accession number(s) can be found at: https://ngdc.cncb.ac.cn/gsa/, CRA013188.

Ethics statement

The studies involving humans were approved by Medicine Ethics Committee of West China Second University Hospital, Sichuan University. The studies were conducted in accordance with the local legislation and institutional requirements. Written informed consent for participation was not required from the participants or the participants' legal guardians/next of kin in accordance with the national legislation and institutional requirements. Written informed consent was obtained from the individual(s) for the publication of any potentially identifiable images or data included in this article.

Author contributions

HJ: Writing – original draft. Q-xY: Investigation, Writing – review & editing. J-xD: Data curation, Writing – review & editing. S-yL: Formal analysis, Writing – review & editing. G-lC: Supervision, Writing – review & editing. JT: Methodology, Writing – review & editing. LC: Supervision, Writing – review & editing. X-jL: Funding acquisition, Writing – review & editing. L-lL: Project administration, Writing – review & editing. FL: Supervision, Writing – review & editing.

Funding

The author(s) declare financial support was received for the research, authorship, and/or publication of this article. This study received funding from the Science and Technology Department of Sichuan Province (grant 2020YFS0106 to FL, grant 2022YFS0242 to X-jL).

Conflict of interest

The authors declare that the research was conducted in the absence of any commercial or financial relationships that could be construed as a potential conflict of interest.

Publisher's note

All claims expressed in this article are solely those of the authors and do not necessarily represent those of their affiliated organizations, or those of the publisher, the editors and the reviewers. Any product that may be evaluated in this article, or claim that may be made by its manufacturer, is not guaranteed or endorsed by the publisher.

Supplementary material

The Supplementary material for this article can be found online at: https://www.frontiersin.org/articles/10.3389/fpubh.2024.1321123/ full#supplementary-material

References

1. Atwal S, Wongsantichon J, Giengkam S, Saharat K, Pittayasathornthun YJ, Chuenklin S, et al. The obligate intracellular bacterium *Orientia tsutsugamushi* differentiates into a developmentally distinct extracellular state. *Nat Commun.* (2022) 13:3603. doi: 10.1038/s41467-022-31176-9

2. Salje J. Orientia tsutsugamushi: a neglected but fascinating obligate intracellular bacterial pathogen. PLoS Pathog. (2017) 13:e1006657. doi: 10.1371/journal.ppat.1006657

3. Kelly DJ, Fuerst PA, Ching WM, Richards AL. Scrub typhus: the geographic distribution of phenotypic and genotypic variants of *Orientia tsutsugamushi*. *Clin Infect Dis.* (2009) 48:S203–30. doi: 10.1086/596576

4. Taylor AJ, Paris DH, Newton PN. A systematic review of mortality from untreated scrub typhus (*Orientia tsutsugamushi*). *PLoS Negl Trop Dis.* (2015) 9:e0003971. doi: 10.1371/journal.pntd.0003971

5. Bonell A, Lubell Y, Newton PN, Crump JA, Paris DH. Estimating the burden of scrub typhus: a systematic review. *PLoS Negl Trop Dis.* (2017) 11:e0005838. doi: 10.1371/journal.pntd.0005838

6. Rajapakse S, Weeratunga P, Sivayoganathan S, Fernando SD. Clinical manifestations of scrub typhus. *Trans R Soc Trop Med Hyg.* (2017) 111:43–54. doi: 10.1093/trstmh/trx017

7. Basu A, Chowdhoury SR, Sarkar M, Khemka A, Mondal R, Datta K, et al. Scrub typhus-associated Hemophagocytic Lymphohisticocytosis: not a rare entity in pediatric age group. *J Trop Pediatr.* (2021) 67:fmab001. doi: 10.1093/tropej/fmab001

8. Peter JV, Sudarsan TI, Prakash JA, Varghese GM. Severe scrub typhus infection: clinical features, diagnostic challenges and management. *World J Critic Care Med.* (2015) 4:244–50. doi: 10.5492/wjccm.v4.i3.244

9. Jin YM, Liang DS, Huang AR, Zhou AH. Clinical characteristics and effective treatments of scrub typhus-associated hemophagocytic lymphohistiocytosis in children. *J Adv Res.* (2019) 15:111–6. doi: 10.1016/j.jare.2018.05.007

10. Naoi T, Morita M, Kawakami T, Fujimoto S. Hemophagocytic Lymphohistiocytosis associated with scrub typhus. *Trop Med Infect Dis.* (2018) 3:19. doi: 10.3390/tropicalmed3010019

11. Jiang J, Martínez-Valdebenito C, Weitzel T, Farris CM, Acosta-Jamett G, Abarca K, et al. Development of a new genus-specific quantitative real-time Pcr assay for the diagnosis of scrub typhus in South America. *Front Med.* (2022) 9:831045. doi: 10.3389/fmed.2022.831045

12. Li T, Yang Z, Dong Z, Wang M. Meteorological factors and risk of scrub typhus in Guangzhou, southern China, 2006-2012. *BMC Infect Dis.* (2014) 14:139. doi: 10.1186/1471-2334-14-139

13. Liu J, Chen BH, Wu D, Liu WH, Yao LJ, Mao XT, et al. Epidemiological investigation on a scrub typhus outbreak in a village from Guangdong province, China. *Zhonghua Liu Xing Bing Xue Za Zhi.* (2013) 34:946–7. doi: 10.3760/cma.j.issn.0254-6450.2013.09.022

14. Luo YY, Liu ST, He QN, Hong RD, Zhu JJ, Ai ZQ, et al. Orientia tsutsugamushi infection in wild small mammals in Western Yunnan Province, China. Pathogens (Basel, Switzerland). (2023) 12:128. doi: 10.3390/pathogens12010128

15. Li W, Huang L, Zhang W. Scrub typhus with multi-organ dysfunction syndrome and immune thrombocytopenia: a case report and review of the literature. *J Med Case Rep.* (2019) 13:358. doi: 10.1186/s13256-019-2299-x

16. Weitzel T, Dittrich S, López J, Phuklia W, Martinez-Valdebenito C, Velásquez K, et al. Endemic scrub typhus in South America. *N Engl J Med.* (2016) 375:954–61. doi: 10.1056/NEJMoa1603657

17. Xu G, Walker DH, Jupiter D, Melby PC, Arcari CM. A review of the global epidemiology of scrub typhus. *PLoS Negl Trop Dis.* (2017) 11:e0006062. doi: 10.1371/journal.pntd.0006062

18. Perumalla SK, Paul S, Abhilash KPP, Gunasekaran K, Rose W, Mahasampath G, et al. Eschar and IgM Elisa in the diagnosis of scrub typhus. *Indian J Med Microbiol.* (2019) 37:113–5. doi: 10.4103/0255-0857.264495

19. Jamil M, Bhattacharya P, Mishra J, Akhtar H, Roy A. Eschar in scrub typhus: a study from north East India. J Assoc Physicians India. (2019) 67:38–40.

20. Canna SW, Marsh RA. Pediatric hemophagocytic lymphohistiocytosis. *Blood.* (2020) 135:1332-43. doi: 10.1182/blood.2019000936

21. Jayakrishnan MP, Veny J, Feroze M. Rickettsial infection with hemophagocytosis. *Trop Dr.* (2011) 41:111–2. doi: 10.1258/td.2010.100303

22. Henter JI, Horne A, Aricó M, Egeler RM, Filipovich AH, Imashuku S, et al. Hlh-2004: diagnostic and therapeutic guidelines for hemophagocytic lymphohistiocytosis. *Pediatr Blood Cancer*. (2007) 48:124–31. doi: 10.1002/pbc.21039

23. Imashuku S, Teramura T, Tauchi H, Ishida Y, Otoh Y, Sawada M, et al. Longitudinal follow-up of patients with Epstein-Barr virus-associated hemophagocytic lymphohistiocytosis. *Haematologica*. (2004) 89:183–8.

24. Brastianos PK, Swanson JW, Torbenson M, Sperati J, Karakousis PC. Tuberculosisassociated haemophagocytic syndrome. *Lancet Infect Dis.* (2006) 6:447–54. doi: 10.1016/ S1473-3099(06)70524-2

25. Wu H, Xiong X, Zhu M, Zhuo K, Deng Y, Cheng D. Successful diagnosis and treatment of scrub typhus associated with haemophagocytic lymphohistiocytosis and multiple organ dysfunction syndrome: a case report and literature review. *Heliyon.* (2022) 8:e11356. doi: 10.1016/j.heliyon.2022.e11356

26. Thompson BT, Chambers RC, Liu KD. Acute respiratory distress syndrome. N Engl J Med. (2017) 377:562–72. doi: 10.1056/NEJMra1608077

27. Basu S, Chakravarty A. Neurological manifestations of scrub typhus. *Curr Neurol Neurosci Rep.* (2022) 22:491–8. doi: 10.1007/s11910-022-01215-5

28. Attur RP, Kuppasamy S, Bairy M, Nagaraju SP, Pammidi NR, Kamath V, et al. Acute kidney injury in scrub typhus. *Clin Exp Nephrol.* (2013) 17:725–9. doi: 10.1007/s10157-012-0753-9

29. Young PC, Hae CC, Lee KH, Hoon CJ. Tsutsugamushi infection-associated acute rhabdomyolysis and acute renal failure. *Korean J Intern Med.* (2003) 18:248–50. doi: 10.3904/kjim.2003.18.4.248

30. Abdad MY, Abou Abdallah R, Fournier PE, Stenos J, Vasoo S. A concise review of the epidemiology and diagnostics of rickettsioses: Rickettsia and Orientia spp. *J Clin Microbiol.* (2018) 56:e01728. doi: 10.1128/JCM.01728-17

31. Lim C, Blacksell SD, Laongnualpanich A, Kantipong P, Day NPJ, Paris DH, et al. Optimal cutoff titers for indirect immunofluorescence assay for diagnosis of scrub typhus. *J Clin Microbiol.* (2015) 53:3663–6. doi: 10.1128/JCM.01680-15

32. Paris DH, Blacksell SD, Maude RJ, Newton PN, Koh GCKW. Diagnosis of scrub typhus. Am J Tropic Med Hygiene. (2010) 82:368–70. doi: 10.4269/ajtmh.2010.09-0233

33. Dittrich S, Card E, Phuklia W, Rudgard WE, Silousok J, Phoumin P, et al. Survival and growth of *Orientia tsutsugamushi* in conventional Hemocultures. *Emerg Infect Dis.* (2016) 22:1460–3. doi: 10.3201/eid2208.151259

34. Nhiem LV, Laroche M, Pham HLT, Viet NL, Mediannikov O, Raoult D, et al. Expression of concern: use of eschar swabbing for the molecular diagnosis and genotyping of *Orientia tsutsugamushi* causing scrub typhus in Quang Nam province, Vietnam. *PLoS Negl Trop Dis.* (2022) 16:e0010975. doi: 10.1371/journal.pntd.0010975

35. Chiu CY, Miller SA. Clinical metagenomics. Nat Rev Genet. (2019) 20:341–55. doi: 10.1038/s41576-019-0113-7

36. Liu MF, Liu Y, Xu DR, Wan LG, Zhao R. Mngs helped diagnose scrub typhus presenting as a urinary tract infection with high D-dimer levels: a case report. *BMC Infect Dis.* (2021) 21:1219. doi: 10.1186/s12879-021-06889-9