Check for updates

OPEN ACCESS

EDITED BY Giovanni Filocamo, Fondazione IRCCS Cà Granda Ospedale Maggiore Policlinico, Italy

REVIEWED BY Uddalak Chakraborty, Bangur Institute of Neurosciences, India

*CORRESPONDENCE Chiara Giraudo Schiara.giraudo@unipd.it

RECEIVED 05 April 2023 ACCEPTED 03 May 2023 PUBLISHED 19 May 2023

CITATION

Giraudo C, Fichera G, Pilati L, Cortinovis AL, Cavallin C, Bertin S, Zuliani M and Cecchin D (2023) COVID-19 musculoskeletal involvement in children. Front. Pediatr. 11:1200877.

doi: 10.3389/fped.2023.1200877

COPYRIGHT

© 2023 Giraudo, Fichera, Pilati, Cortinovis, Cavallin, Bertin, Zuliani and Cecchin. This is an open-access article distributed under the terms of the Creative Commons Attribution License (CC BY). The use, distribution or reproduction in other forums is permitted, provided the original author(s) and the copyright owner(s) are credited and that the original publication in this journal is cited, in accordance with accepted academic practice. No use, distribution or reproduction is permitted which does not comply with these terms.

COVID-19 musculoskeletal involvement in children

Chiara Giraudo^{1*}, Giulia Fichera², Lucia Pilati¹, Anna Laura Cortinovis¹, Celeste Cavallin¹, Sofia Bertin¹, Monica Zuliani² and Diego Cecchin¹

¹Department of Medicine—DIMED, University of Padova, Padova, Italy, ²Pediatric Radiology Unit, University Hospital of Padova, Padova, Italy

Since the early phases of the COVID-19 pandemic, it has become clear that children are affected by mild respiratory symptoms rather than the critical pneumonia typical in adults. Nevertheless, it took longer to understand that pediatric patients with SARS-COV2 may develop a severe multisystem inflammatory response (a.k.a. multisystem inflammatory syndrome in children (MIS-C)), which can include musculoskeletal symptoms, and/or arthritis and myositis independently from MIS-C. Diagnostic imaging significantly contributed to the assessment of pulmonary disease due to COVID-19 but it has been rarely applied to evaluate musculoskeletal involvement in children with or without previous rheumatic diseases. Despite the paucity of radiological literature, muscle edema at magnetic resonance and synovitis at ultrasound have been described. Further use of diagnostic imaging for children with articular and muscular symptoms due to COVID-19 is strongly encouraged.

KEYWORDS

COVID-19, children, musculoskeletal system, myositis, arthritis

Introduction

If at the beginning of the SARS-COV2 pandemic all attention was centered on respiratory symptoms, as time passed by, given also the beneficial effects of massive vaccination efforts that led to less severe pneumonia and improved the survival rates, it became clear that although the lungs were the main target organ, the infection acted at a systemic level with direct or indirect multiorgan involvement (1–3). Indeed, the occurrence of neurological, gastrointestinal, vascular, and musculoskeletal symptoms has been widely reported in the acute phase as well as part of the long-COVID syndrome (4–7). Regarding muscles and joints, arthritis and myositis have been referred in both adults and children (8–11). For children, it was clear since the early phases of the COVID-19 spread that they often have mild respiratory symptoms but it took a while longer to discover that, on the other hand, they may undergo a severe multisystem inflammatory response (a.k.a. multisystem inflammatory syndrome in children MIS-C)) (12). This syndrome may include musculoskeletal symptoms although not listed among the main diagnostic criteria (12, 13).

Diagnostic imaging significantly contributed in understanding the chameleonic behavior of COVID-19 not only in terms of pulmonary involvement with the development of dedicated scores and advanced quantitative analyses but also for the extrapulmonary disease (14–22). Several studies focused on the occurrence of arthritis and myositis especially in adults and some reviews already summarized the evidence in this group of patients (8, 23). Nevertheless, to the best of our knowledge, a comprehensive review addressing the musculoskeletal involvement in children and taking into account the role of imaging and patients with known rheumatic diseases has not been performed yet. Thus, our aim is to review the main musculoskeletal symptoms related to COVID-19 infection in children, highlighting the findings at imaging, the risks for children with previous diagnosis of inflammatory disease, and addressing the areas that require further investigation to fully understand the systemic involvement caused by SARS2-COV infections and better target the therapeutic approach.

Myositis

Benign acute myositis in children is a rare, transient inflammatory process usually occurring after a viral infection with a median age of 6–9 years and male predominance (24). Given the self-limiting behavior of this condition, radiological imaging is not part of the usual diagnostic workflow, although, for instance, Kawarai et al. demonstrated by magnetic resonance (MR) muscle edema and the full recovery after 30 days in a 15-year-old girl after influenza A infection (25).

Similarly, myositis, which can be easily detected as muscle edema at MR has been reported in children with COVID-19 (26–28) (Figure 1).

The overall mechanism behind this expression of the disease is still unknown, but it might be related either to a direct effect of the virus or associated with an autoimmune response (28, 29). Movahedi and Ziaee, reporting an increase of juvenile dermatomyositis in their center during the current pandemic, hypothesize three possible mechanisms: (i) a type 1 IFN pathway dysregulation because of the Myxovirus resistance protein A, a type I interferon-inducible protein expressed in response to viral infection including SARS-CoV-2; (ii) post-viral myositis with diffuse or multifocal muscle pain and/or rhabdomyolysis; (iii) dermatomyositis-like syndrome, mimicking a dermatomyositis (30).

Furthermore, Qian and Xu in their review described the common pathogenetic mechanism between COVID-19 and dermatomyositis (31). In fact, COVID-19 and dermatomyositis share three immunogenic linear epitopes with high sequence consistency. The innate and adaptive immune response triggered by the entrance of SARS-COV-2 in human cells via the angiotensin-converting enzyme 2 causes the production of cytokines, which then induce pulmonary and muscle injuries (31).

Independent from the mechanism, although most of the children with myositis referred symptoms of the extremities, such as the case described by Liquidano-Perez et al. with myositis of the thighs and gluteal muscle at MR, a few cases of orbital myositis due to COVID-19 have also been described (20, 26, 28). For example, Miglani et al. reported the occurrence of orbital myositis in a 12-year-old boy with bilateral enlargement of multiple orbital muscles using CT (32). The patient was then successfully treated with steroids (i.e., intravenous methylprednisolone 1 mg/kg followed by oral prednisone 60 mg daily for 1 week then tapered over 6 weeks) and fully recovered in 1 week. Eleiwa et al. described the case of a 10-year-old boy with left-sided proptosis with enlargement of the left lateral rectus muscle at MR (27). Steroid treatment was beneficial also in this patient with complete resolution at the MR of follow-up after 14 days (27).

Overall, it should not be overlooked that fatal cases of rhabdomyolysis have also been reported, such as the one of a 16-year-old boy admitted to the hospital for fever, sore throat, and myalgia who died a few days later (11, 33).

Myositis in MIS-C

Although, as mentioned above, the MIS-C clinical criteria do not include musculoskeletal symptoms, arthralgia, arthritis, myositis, and bone marrow infiltration have been reported in children with this multisystem syndrome (34, 35).

Several cases of myositis in children with MIS-C have been reported in the literature, but diagnostic imaging has been rarely applied (9, 10). For instance, in a 12-year-old African girl, SARS-CoV-2-positive and satisfying the criteria of MIS-C, admitted to the tertiary academic hospital of Johannesburg with severe acute inflammatory myositis complicated by rhabdomyolysis and then successfully treated with immunoglobulin and steroid, no radiological examinations of the muscles have been performed (9).

Similarly, Fabi et al. described severe rhabdomyolysis that affected a 6-year-old African girl suggesting that the muscle injury resembles the one characterizing necrotizing autoimmune myositis, but also in this case, no imaging was reported (10).

While efforts have been devoted in trying to distinguish between Kawasaki disease and MIS-C due to COVID-19, still much has to be understood to fully understand whether muscular symptoms are part of the multisystemic inflammatory syndrome or just a localized expression of the disease (36). Probably, the occurrence of muscular symptoms in children satisfying the MIS-C criteria should be seen as part of the multisystem involvement of this inflammatory entity, and in case the criteria are not fulfilled, myositis should be addressed *per se* although further evidence should be acquired to better address the potential overlap of these disease expressions.

Arthritis and arthralgia

Reactive arthritis usually occurs 4–6 weeks after an infection, and it is well known that in children it may have a viral etiology (e.g., Rubella, Parvovirus B19, and Hepatitis B) in around 1% of the cases (37). Several episodes of reactive arthritis due to COVID-19 have been described in the pediatric population (38– 40). For instance, Sinaei et al. published two cases (8-year-old boy and 6-year-old girl) characterized by involvement of the hip joint, investigated by MRI and US, respectively, both showing joint effusion. These two children had mild or not significant respiratory symptoms and fever and were successfully treated for the arthritis with nonsteroidal anti-inflammatory drugs recovering in a short interval of time without sequelae (39). Postinfectious arthritis is usually acute and responsive to treatment if not associated with MIS-C. Joint effusion and tenosynovitis have mainly been reported at imaging in children

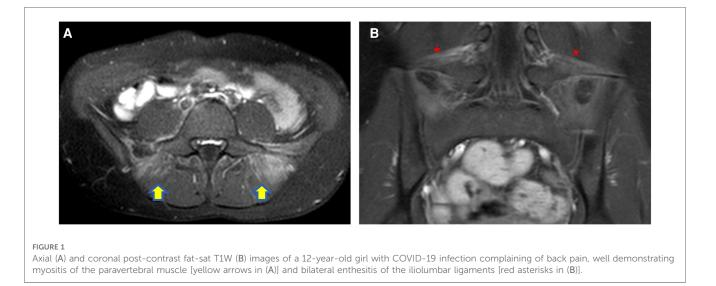

with COVID-19 (40, 41) (Figure 2). Houshmand et al. described the clinical and radiological signs of arthritis in both knees and in the right elbow of a 10-year-old boy with COVID-19 (40). Dutta et al. reported the case of a 14-year-old male with polyarthritis (right elbow, bilateral knees, and ankles) due to a previous COVID-19 infection (i.e., 3 weeks before). In this child, the ultrasound demonstrated knee joint effusion without tenosynovitis, which fully resolved after steroids (41). Finally, a case of dactylitis related to COVID-19 affecting the second, fourth, and fifth metatarsophalangeal joints in a 16-year-old girl has been published (42). The inflammatory process was successfully treated with naproxen for 5 days. It is unfortunate that in this case, diagnostic imaging has not been reported, as it may have contributed to a better understanding of the superficial and deep involvement.

Arthritis and arthralgia in MIS-C

As for myositis, joint involvement, such as arthralgia and/or arthritis, has been frequently described in association with MIS-C. For example, Crivelenti et al. published the case of a 11-year-old girl with MIS-C who developed severe myalgia and arthritis in the ankles, knees, elbows, wrists, and interphalangeal joints 3 days after the onset of fever (43). After hospital discharge, during the follow-up, joint pain persisted with evidence of synovitis at ultrasound. Given the persistence of articular symptoms for 6 weeks, she was treated with steroids with clinical improvement. Five months after the infection, synovial thickening at ultrasound, morning stiffness, and high erythrocyte sedimentation rate levels were still evident suggesting chronic arthritis (43). Moreover, the overlap of MIS-C and systemic-onset juvenile idiopathic arthritis has been described in a 12-month-old child admitted to the emergency room for high fever and multiple joint swelling partially responsive to antipyretics (44).

Osteonecrosis and overall bone marrow involvement

In adults, given also the inclusion of steroids for COVID-19 infection, the occurrence of bone marrow edema and avascular necrosis have been reported, but so far, no pediatric cases have been published (8, 45). In children, a few histological studies on

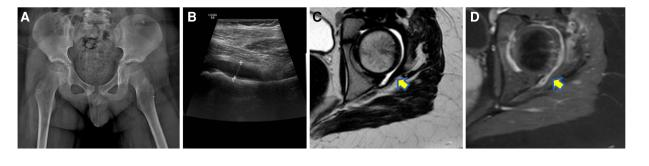

FIGURE 2

A 10-year-old boy with left hip pain 2 weeks after a mild respiratory COVID-19 infection with negative radiographs (A) but joint effusion at ultrasound (B) then confirmed at the MR [yellow arrow on the axial T2W turbo spin echo sequence in (C)] which also demonstrated synovial enhancement after contrast medium injection [yellow arrow in (D)].

children with MIS-C demonstrated that the erythroid and megakaryocytic lineages were affected and there was hemophagocytosis (46, 47). The alteration of the megakaryocytopoiesis seems to be a peculiar feature associated with COVID-19, which also allows the distinction from secondary hemophagocytic lymphohistiocytosis (46). Finally, regarding bone marrow infiltration, there was a fatal case of COVID-19 that induced bone marrow aplasia probably as part of the cytokine cascade in a 6-year-old girl who was otherwise healthy before the infection (48). Unfortunately, to the best of our knowledge, there are no studies that focused on the histopathological-radiological correlation of bone marrow findings in children. Skeletal MR could provide additional insights for this type of infiltration. Nevertheless, we call for studies addressing this topic to better understand the behavior of the disease in this compartment and improve the overall diagnostic and therapeutic management of children with COVID-19 with a systemic approach.

Chondritis

Collins et al. described the case of an immunocompetent 11-yearold boy with a long-lasting, severe costochondritis associated with COVID-19 infection unresponsive to the conventional treatment of non-steroidal anti-inflammatory drugs (NSAIDs) or steroids but then successfully treated with colchicine (49). In adults, Tiez's syndrome in an immunocompetent patient as well as costochondritis with chest wall abscess due to secondary infections in patients with COVID-19 treated with immunotherapy (e.g., tocilizumab) have also been reported and characterized at imaging with evidence at MR of edema of the affected joint in the former and a fluid collection with peripheral enhancement in the latter (50–52).

COVID-19 in children with previously diagnosed rheumatic diseases or preexisting neuromuscular diseases

Two national studies (i.e., in Germany and France, respectively) demonstrated that children and adolescents with rheumatic diseases and COVID-19 have an excellent prognosis (53, 54). Clemente et al. in a multicenter study in Spain concluded that comorbidities (e.g., diabetes) and the use of glucocorticoids were associated with a higher risk of hospitalization in children with rheumatic diseases and COVID-19 (55). Partially in line with this evidence, a study based on the European Alliance of Associations for Rheumatology COVID-19 Registry, the Childhood Arthritis and Rheumatology Research Alliance (CARRA) Registry, and the CARRA-sponsored COVID-19 Global Paediatric Rheumatology Database demonstrated that children and young people with severe systemic rheumatic diseases and obesity were more likely to be hospitalized (56). A recent meta-analysis investigating the risk of COVID-19 infection and the outcome in adults and children with rheumatic diseases demonstrated that patients with rheumatic and musculoskeletal diseases (RMDs) have higher rates of SARS-CoV-2 infection and an increased mortality rate, but it has to be highlighted that only 1% and 14% of the studies focused on children only or included pediatric patients; thus, this evidence may just partially apply to this group of patients (57). Regarding juvenile idiopathic arthritis, Hügle et al. demonstrated in five children in remission or with inactive disease on medication that flares can occur after infection with SARS-CoV-2 (58). Quintana-Ortega et al. reported the fatal case of a 11-year-old girl with anti-melanoma differentiation-associated gene 5 juvenile dermatomyositis (anti-MDA5 JDM) with rapidly progressive interstitial lung disease, further complicated by SARS-CoV-2 infection (59). Unfortunately, the above-mentioned studies did not include any finding at musculoskeletal imaging to evaluate the clinical performance of this group of patients.

A few studies addressed COVID-19 in children with preexisting neuromuscular diseases (60-62). Attention, especially in the early phase of the pandemic, has been mainly devoted to the risk of severe COVID-19 complications in case of cardiorespiratory involvement for instance in patients with myasthenic syndromes (60, 63). Exacerbations of myasthenia gravis have been reported in adults with COVID-19 (60). A study including children with type 1 and 2 spinal muscular atrophy showed that the protective factor related to the young age of this group of patients outbalances the risk factor related to the preexisting neuromuscular disease (62). Regarding muscular dystrophies, it seems that they do predispose to more severe SARS-COV-2 infections, and the main impact of the pandemic on this group of patients seems to be associated with a reduced access to care including, in particular, the limited admission to rehabilitation centers where to perform regular physical exercises (60). Similar evidence emerged for children with peripheral nerve disorders such as Charcot-Marie-Tooth (64).

Further Research

The above-mentioned literature studies show that the musculoskeletal system can be affected by the infection of COVID-19 also in children. Although most of the symptoms are self-limiting or respond to treatment, we call for further application of diagnostic imaging in this group of patients. Indeed, the application of MR or ultrasound, even bedside in case of hospitalized children, may provide a deeper insight into the features of this disease expression characterizing joint and muscle involvement (65). Follow-up after treatment is also recommended to better understand the timing of remission and complete resolution aiming to optimize treatment and potential rehabilitation programs.

Conclusions

In conclusion, in children, COVID-19 infection may induce musculoskeletal symptoms beyond MIS-C, which can be detected at imaging. So far, diagnostic imaging has been rarely applied to investigate these findings, but we strongly encourage its use especially in terms of ultrasound and MR to better understand the extension and behavior of this type of disease expression at diagnosis and during follow-up aiming to improve the overall therapeutic management.

Author contributions

Conceptualization: CG and DC. Resources: GF, LP, ALC, CC, and SB. Writing—original draft preparation: CG. Writing—review and editing: GF, LP, ALC, CC, SB, MZ, and DC. Visualization: GF and LP. Supervision: CG and DC. All authors contributed to the article and approved the submitted version.

References

1. Guan WJ, Ni ZY, Hu Y, Liang WH, Ou CQ, He JX, et al. Clinical characteristics of coronavirus disease 2019 in China. *N Engl J Med.* (2020) 382:1708–20. doi: 10.1056/ NEJMoa2002032

2. Gandhi RT, Lynch JB, Carlos del Rio MPH. Mild or moderate COVID-19. N Engl J Med. (2020) 383:1757-66. doi: 10.1056/NEJMcp2009249

3. Calabrese F, Pezzuto F, Fortarezza F, Boscolo A, Lunardi F, Giraudo C, et al. Machine learning-based analysis of alveolar and vascular injury in SARS-CoV-2 acute respiratory failure. *J Pathol.* (2021) 254:173–84. doi: 10.1002/path.5653

4. Kang D, Park SH, Oh C, Kim YJ, Kim JB, Park SH, et al. Prevalence and prognosis of acute pancreatitis in critically ill patients with COVID-19. *Hepatobiliary Pancreat Dis Int.* (2023). S1499-3872(23)00038-3. doi: 10.1016/j.hbpd.2023.03.004. Online ahead of print

5. Ancona G, Alagna L, Alteri C, Palomba E, Tonizzo A, Pastena A, et al. Gut and airway microbiota dysbiosis and their role in COVID-19 and long-COVID. *Front Immunol.* (2023) 14:1080043. doi: 10.3389/fimmu.2023.1080043

6. Ellul MA, Benjamin L, Singh B, Lant S, Michael BD, Easton A, et al. Neurological associations of COVID-19. *Lancet Neurol.* (2020) 9:767–83. doi: 10.1016/S1474-4422 (20)30221-0

7. Xu E, Xie Y, Al-Aly Z. Long-term neurologic outcomes of COVID-19. *Nat Med.* (2022) 28:2406–15. doi: 10.1038/s41591-022-02001-z

8. Omar IM, Weaver JS, Samet JD, Serhal AM, Mar WA, Taljanovic MS. Musculoskeletal manifestations of COVID-19: currently described clinical symptoms and multimodality imaging findings. *Radiographics*. (2022) 42:1415–32. doi: 10. 1148/rg.220036

9. Cassim F, Soni AJ, Murphy S. Severe acute inflammatory myositis and rhabdomyolysis in paediatric SARS-CoV-2-associated MIS-C (multisystem inflammatory syndrome in children). *BMJ Case Rep.* (2021) 14:e243112. doi: 10. 1136/bcr-2021-243112

10. Fabi M, Guida F, Pierantoni L, Greco L, di Luca D, Lanari M. Severe rhabdomyolysis in a child with multisystem inflammatory syndrome: an autoimmune mechanism? *Pediatr Neurol.* (2021) 124:11–2. doi: 10.1016/j. pediatrneurol.2021.07.015

11. Anwar H, Al Lawati A. Adolescent COVID-19-associated fatal rhabdomyolysis. *J Prim Care Community Health.* (2020) 11:2150132720985641. doi: 10.1177/2150132720985641

12. Feldstein LR, Rose EB, Horwitz SM, Collins JP, Newhams MM, Son MBF, et al. Multisystem inflammatory syndrome in U.S. children and adolescents. *N Engl J Med.* (2020) 383:334–46. doi: 10.1056/NEJMoa2021680

13. Cattalini M, Taddio A, Bracaglia C, Cimaz R, Paolera SD, Filocamo G, et al. Childhood multisystem inflammatory syndrome associated with COVID-19 (MIS-C): a diagnostic and treatment guidance from the rheumatology study group of the Italian society of pediatrics. *Ital J Pediatr.* (2021) 47:24. doi: 10.1186/s13052-021-00980-2

14. Helms J, Kremer S, Merdji H, Clere-Jehl R, Schenck M, Kummerlen C, et al. Neurologic features in severe SARS-CoV-2 infection. N Engl J Med. (2020) 382:2268–70. doi: 10.1056/NEJMc2008597

15. Bhayana R, Som A, Li MD, Carey DE, Anderson MA, Blake MA, et al. Abdominal imaging findings in COVID-19: preliminary observations. *Radiology*. (2020) 297:E207-15. doi: 10.1148/radiol.2020201908

Conflict of interest

The authors declare that the research was conducted in the absence of any commercial or financial relationships that could be construed as a potential conflict of interest.

Publisher's note

All claims expressed in this article are solely those of the authors and do not necessarily represent those of their affiliated organizations, or those of the publisher, the editors and the reviewers. Any product that may be evaluated in this article, or claim that may be made by its manufacturer, is not guaranteed or endorsed by the publisher.

16. Kremer S, Lersy F, de Sèze J, Ferré JC, Maamar A, Carsin-Nicol B, et al. Brain MRI findings in severe COVID-19: a retrospective observational study. *Radiology*. (2020) 297:E242–51. doi: 10.1148/radiol.2020202222

17. Giraudo C, Fichera G, Motta R, Guarnieri G, Plebani M, Pelloso M, et al. It's not just the lungs: COVID-19 and the misty mesentery sign. *Quant Imaging Med Surg.* (2021) 11:2201-3. doi: 10.21037/qims-20-1406

18. Fichera G, Stramare R, De Conti G, Motta R, Giraudo C. It's not over until it's over: the chameleonic behavior of COVID-19 over a six-day period. *Radiol Med.* (2020) 125:514–16. doi: 10.1007/s11547-020-01203-0

19. Cocconcelli E, Castelli G, Onelia F, Lavezzo E, Giraudo C, Bernardinello N, et al. Disease severity and prognosis of SARS-CoV-2 infection in hospitalized patients is not associated with viral load in nasopharyngeal swab. *Front Med.* (2021) 8:714221. doi: 10.3389/fmed.2021.714221

20. Giraudo C, Cavaliere A, Fichera G, Weber M, Motta R, Pelloso M, et al. Validation of a composed COVID-19 chest radiography score: the CARE project. *ERJ Open Res.* (2020) 6:359–2020. doi: 10.1183/23120541.00359-2020

21. Russo E, Tagliafico AS, Derchi L, Bignotti B, Tosto S, Martinoli C, et al. Role of renal parenchyma attenuation and perirenal fat stranding in chest CT of hospitalized patients with COVID-19. *J Clin Med.* (2023) 12:929. doi: 10.3390/jcm12030929

22. Giraudo C, Librizzi G, Fichera G, Motta R, Balestro E, Calabrese F, et al. Reduced muscle mass as predictor of intensive care unit hospitalization in COVID-19 patients. *PLoS One.* (2021) 16:e0253433. doi: 10.1371/journal.pone.0253433

23. Kanmaniraja D, Kurian J, Holder J, Gunther MS, Chernyak V, Hsu K, et al. Review of COVID-19, part 1: abdominal manifestations in adults and multisystem inflammatory syndrome in children. *Clin Imaging.* (2021) 80:88–110. doi: 10.1016/j. clinimag.2021.06.025

24. Costa Azevedo A, E Silva AC, Juliana Silva C, Poço Miranda S, Costa M, Martinho I. Benign acute childhood myositis: a 5-year retrospective study. *Arch Pediatr.* (2022) 29:490–93. doi: 10.1016/j.arcped.2022.08.009

25. Kawarai T, Nishimura H, Taniguchi K, Saji N, Shimizu H, Tadano M, et al. Magnetic resonance imaging of biceps femoris muscles in benign acute childhood myositis. *Arch Neurol.* (2007) 64:1200–01. doi: 10.1001/archneur.64.8. 1200

26. Liquidano-Perez E, García-Romero MT, Yamazaki-Nakashimada M, Maza-Morales M, Rivas-Calderón MK, Bayardo-Gutierrez B, et al. Juvenile dermatomyositis triggered by SARS-CoV-2. *Pediatr Neurol.* (2021) 121:26–7. doi: 10.1016/j.pediatrneurol.2021.05.011

27. Eleiwa T, Abdelrahman SN, ElSheikh RH, Elhusseiny AM. Orbital inflammatory disease associated with COVID-19 infection. *J AAPOS*. (2021) 25:232–4. doi: 10.1016/j.jaapos.2021.04.002

28. Tekin E, Akoğlu HA. From influenza to SARS-CoV-2: etiological evaluation of acute benign childhood myositis. *Acta Neurol Belg.* (2022) 122:1043–47. doi: 10.1007/s13760-021-01785-0

29. Saud A, Naveen R, Aggarwal R, Gupta L. COVID-19 and myositis: what we know so far. Curr Rheumatol Rep. (2021) 23:63. doi: 10.1007/s11926-021-01023-9

30. Movahedi N, Ziaee V. COVID-19 and myositis; true dermatomyositis or prolonged post viral myositis? *Pediatr Rheumatol Online J.* (2021) 19:86. doi: 10. 1186/s12969-021-00570-w

31. Qian J, Xu H. COVID-19 disease and dermatomyositis: a mini-review. Front Immunol. (2022) 12:747116. doi: 10.3389/fimmu.2021.747116

32. Miglani T, Mohammed T, Jensen A, Bregman J. A unique case of orbital inflammatory syndrome following COVID-19 infection. J AAPOS. (2022) 26:326–8. doi: 10.1016/j.jaapos.2022.08.267

33. Gefen AM, Palumbo N, Nathan SK, Singer PS, Castellanos-Reyes LJ, Sethna CB. Pediatric COVID-19-associated rhabdomyolysis: a case report. *Pediatr Nephrol.* (2020) 35:1517–20. doi: 10.1007/s00467-020-04617-0

34. Centers for Disease control and prevention. Information for Healthcare Providers about Multisystem Inflammatory Syndrome in Children (MIS-C). Available at: https://www.cdc.gov/mis/mis-c/hcp_cstecdc/index.html (Accessed March 16, 2023).

35. Abrams JY, Godfred-Cato SE, Oster ME, Chow EJ, Koumans EH, Bryant B, et al. Multisystem inflammatory syndrome in children associated with severe acute respiratory syndrome coronavirus 2: a systematic review. *J Pediatr.* (2020) 226:45–54.e1. doi: 10.1016/j.jpeds.2020.08.003

36. Kostik MM, Bregel LV, Avrusin IS, Dondurei EA, Matyunova AE, Efremova OS, et al. Distinguishing between multisystem inflammatory syndrome, associated with COVID-19 in children and the Kawasaki disease: development of preliminary criteria based on the data of the retrospective multicenter cohort study. *Front Pediatr.* (2021) 9:787353. doi: 10.3389/fped.2021.787353

37. Plesca DA, Luminos M, Spatariu L, Stefanescu M, Cinteza E, Balgradean M. Postinfectious arthritis in pediatric practice. *Maedica*. (2013) 8:164–9.

38. Farisogullari B, Pinto AS, Machado PM. COVID-19-associated arthritis: an emerging new entity? *RMD Open.* (2022) 8:e002026. doi: 10.1136/rmdopen-2021-002026

39. Sinaei R, Pezeshki S, Parvaresh S, Sinaei R, Shiari R, Hassas Yeganeh M, et al. Post SARS-CoV-2 infection reactive arthritis: a brief report of two pediatric cases. *Pediatr Rheumatol Online J.* (2021) 19:89. doi: 10.1186/s12969-021-00555-9

40. Houshmand H, Abounoori M, Ghaemi R, Bayat S, Houshmand G. Ten-year-old boy with atypical COVID-19 symptom presentation: a case report. *Clin Case Rep.* (2020) 9:304–8. doi: 10.1002/ccr3.3521

41. Dutta S, Dey S, Poddar A, Pal P. Post-COVID reactive arthritis. *Indian J Pediatr.* (2022) 89:103. doi: 10.1007/s12098-021-03992-2

42. Salvatierra J, Martínez-Peñalver D, Salvatierra-Velasco L. COVID-19 related dactyitis. *Joint Bone Spine*. (2020) 87:660. doi: 10.1016/j.jbspin.2020.06.009

43. Crivelenti LRMP, Frazão MMN, Maia MPM, Gomes FHR, de Carvalho LM. Chronic arthritis related to SARS-CoV-2 infection in a pediatric patient: a case report. *Braz J Infect Dis.* (2021) 25:101585. doi: 10.1016/j.bjid.2021.101585

44. Waheed N, Haider N, Krishin J. A case of multisystem inflammatory syndrome in children presenting as systemic onset juvenile idiopathic arthritis. *J Pak Med Assoc.* (2022) 72:161–3. doi: 10.47391/JPMA.11-1984

45. Agarwala SR, Vijayvargiya M, Pandey P. Avascular necrosis as a part of "long COVID-19". *BMJ Case Rep.* (2021) 14:e242101. doi: 10.1136/bcr-2021-242101

46. De Ioris MA, Scarselli A, Bracaglia C, Perrotta D, Bernardi S, Santilli V, et al. Common bone marrow signature in COVID-19-associated multisystem inflammatory syndrome in children: a first-wave small case series experience. *Pediatr Blood Cancer*. (2022) 69:e29919. doi: 10.1002/pbc.29919

47. Octavius GS, Wijaya JH, Tan AO, Muljono MP, Chandra S, Juliansen A. Autopsy findings of pediatric COVID-19: a systematic review. *Egypt J Forensic Sci.* (2022) 12:32. doi: 10.1186/s41935-022-00288-0

48. Amanati A, Hedayati SB, Ziyaeyan M, Honar A, Dashtianeh R, Rabiei N, et al. A fatal SARS-coronavirus-2 induced bone marrow aplasia complicated with invasive fungal infection and severe neutropenic enterocolitis. *BMC Infect Dis.* (2022) 22:682. doi: 10.1186/s12879-022-07599-6

49. Collins RA, Ray N, Ratheal K, Colon A. Severe post-COVID-19 costochondritis in children. *Bayl Univ Med Cent Proc.* (2021) 35:56–7.

50. Tan C, Lim R, Yeow M, Balakrishnan T. Tietze's syndrome post-COVID-19 infection in an adult patient. *Cureus*. (2022) 14:e27499. doi: 10.7759/cureus.27499

51. Ergenç İ, Şanal Toprak C, Odabaşı Z. *Staphylococcus aureus costochondritis* and chest wall abscess in a COVID-19 patient treated with tocilizumab. *Turk J Phys Med Rehabil.* (2021) 67:382–5. doi: 10.5606/tftrd.2021.8208

52. Gorospe-Sarasúa L, Gallego-Rivera JI, Muñoz-Molina GM, Mirambeaux-Villalona RM, Ajuria-Illarramendi O, González-García A, et al. Costocondritis y espondilitis diferidas por Candida en paciente post-COVID-19 tratado previamente con corticoides, antibióticos y tocilizumab [Delayed *Candida costochondritis* and spondylitis in a post-COVID-19 patient previously treated with corticosteroids, antibiotics, and tocilizumab]. *Arch Bronconeumol.* (2021) 57:48–50. doi: 10.1016/j. arbres.2020.12.002

53. Bourguiba R, Kyheng M, Koné-Paut I, Rouzaud D, Avouac J, Devaux M, et al. COVID-19 infection among patients with autoinflammatory diseases: a study on 117 French patients compared with 1545 from the French RMD COVID-19 cohort: COVIMAI—the French cohort study of SARS-CoV-2 infection in patient with systemic autoinflammatory diseases. *RMD Open.* (2022) 8:e002063. doi: 10.1136/ rmdopen-2021-002063

54. Sengler C, Eulert S, Minden K, Niewerth M, Horneff G, Kuemmerle-Deschner J, et al. Clinical manifestations and outcome of SARS-CoV-2 infections in children and adolescents with rheumatic musculoskeletal diseases: data from the national paediatric rheumatology database in Germany. *RMD Open.* (2021) 7:e001687. doi: 10.1136/rmdopen-2021-001687

55. Clemente D, Udaondo C, de Inocencio J, Nieto JC, Del Río PG, Fernández AG, et al. Clinical characteristics and COVID-19 outcomes in a regional cohort of pediatric patients with rheumatic diseases. *Pediatr Rheumatol Online J.* (2021) 19:162. doi: 10. 1186/s12969-021-00648-5

56. Kearsley-Fleet L, Chang ML, Lawson-Tovey S, Costello R, Fingerhutová Š, Švestková N, et al. Outcomes of SARS-CoV-2 infection among children and young people with pre-existing rheumatic and musculoskeletal diseases. *Ann Rheum Dis.* (2022) 81:998–1005. doi: 10.1136/annrheumdis-2022-222241

57. Conway R, Grimshaw AA, Konig MF, Putman M, Duarte-García A, Tseng LY, et al. COVID-19 global rheumatology alliance. SARS-CoV-2 infection and COVID-19 outcomes in rheumatic diseases: a systematic literature review and meta-analysis. *Arthritis Rheumatol.* (2022) 74:766–75. doi: 10.1002/art.42030

58. Hügle B, Krumrey-Langkammerer M, Haas JP. Infection with SARS-CoV-2 causes flares in patients with juvenile idiopathic arthritis in remission or inactive disease on medication. *Pediatr Rheumatol Online J.* (2021) 19:163. doi: 10.1186/s12969-021-00653-8

59. Quintana-Ortega C, Remesal A, Ruiz de Valbuena M, de la Serna O, Laplaza-González M, Álvarez-Rojas E, et al. Fatal outcome of anti-MDA5 juvenile dermatomyositis in a paediatric COVID-19 patient: a case report. *Mod Rheumatol Case Rep.* (2021) 5:101–7. doi: 10.1080/24725625.2020.1832755

60. Goetschius DJ, Kim Y, Kumar A, Paul D, Naik S. A comprehensive review of neuromuscular manifestations of COVID-19 and management of pre-existing neuromuscular disorders in children. *J Clin Med.* (2022) 11:934. doi: 10.3390/jcm11040934

61. Levine H, Prais D, Aharoni S, Nevo Y, Katz J, Rahmani E, et al. COVID-19 in advanced Duchenne/Becker muscular dystrophy patients. *Neuromuscul Disord*. (2021) 31:607–11. doi: 10.1016/j.nmd.2021.03.011

62. Natera-de Benito D, Aguilera-Albesa S, Costa-Comellas L, Garcia-Romero M, Miranda-Herrero CC, Olives JR, et al. COVID-19 in children with neuromuscular disorders. *J Neurol.* (2021) 268:3081–85. doi: 10.1007/s00415-020-10339-y

63. Tseng YH, Chen TH. Care for patients with neuromuscular disorders in the COVID-19 pandemic era. *Front Neurol.* (2021) 12:607790. doi: 10.3389/fneur.2021. 607790

64. Prada V, Bellone E, Schenone A, Grandis M. The suspected SARS-CoV-2 infection in a Charcot-Marie-Tooth patient undergoing postsurgical rehabilitation: the value of telerehabilitation for evaluation and continuing treatment. *Int J Rehabil Res.* (2020) 43:285–6. doi: 10.1097/MRR.00000000000418

65. Weber MA. Ultrasound in the inflammatory myopathies. Ann NYAcad Sci. (2009) 1154:159–70. doi: 10.1111/j.1749-6632.2009.04390.x