Check for updates

OPEN ACCESS

EDITED BY Teresa Giani, University of Florence, Italy

REVIEWED BY Sezgin Sahin, Istanbul University-Cerrahpasa, Türkiye Aysenur Pac Kisaarslan, Erciyes University, Türkiye Jordan Abbott, University of Colorado Anschutz Medical Campus, United States

*CORRESPONDENCE Di Wu I med_wudi@sina.com Min Shen I shenmpumch@163.com

RECEIVED 30 October 2022 ACCEPTED 05 July 2023 PUBLISHED 27 July 2023

CITATION

Yao F, Tan B, Wu D and Shen M (2023) Blau syndrome with hypertension and hepatic granulomas: a case report and literature review. Front. Pediatr. 11:1063222. doi: 10.3389/fped.2023.1063222

COPYRIGHT

© 2023 Yao, Tan, Wu and Shen. This is an openaccess article distributed under the terms of the Creative Commons Attribution License (CC BY). The use, distribution or reproduction in other forums is permitted, provided the original author(s) and the copyright owner(s) are credited and that the original publication in this journal is cited, in accordance with accepted academic practice. No use, distribution or reproduction is permitted which does not comply with these terms.

Blau syndrome with hypertension and hepatic granulomas: a case report and literature review

Fangling Yao^{1,2}, Bei Tan³, Di Wu^{1*} and Min Shen^{1*}

¹Department of Rheumatology and Clinical Immunology, Chinese Academy of Medical Sciences & Peking Union Medical College, National Clinical Research Center for Dermatologic and Immunologic Diseases (NCRC-DID), Ministry of Science & Technology, State Key Laboratory of Complex Severe and Rare Diseases, Peking Union Medical College Hospital (PUMCH), Key Laboratory of Rheumatology and Clinical Immunology, Ministry of Education, Beijing, China, ²Department of Rheumatology and Immunology, Zhuzhou Central Hospital, Zhuzhou, China, ³Department of Gastroenterology, Peking Union Medical College Hospital, Chinese Academy of Medical Science & Peking Union Medical College, Beijing, China

Background: Blau syndrome (BS) is a monogenic disorder caused by *NOD2* gene variants characterized by the triad of granulomatous polyarthritis, rash, and uveitis. Atypical symptoms were recognized in one-third to one-half of individuals with BS. This study aims to describe the clinical features of BS patients with hypertension and digestive system involvement.

Methods: The complete clinical data of a BS patient complicated with hypertension and hepatic granulomas were collected and documented. We also performed a literature search to find all reported cases of BS with hypertension and digestive system involvement.

Results: We reported the case of a 19-year-old man who presented with early onset symmetric polyarthritis and hypertension at age 5 and hepatic granulomas and cirrhosis at age 19. He was diagnosed with BS by the finding of a variant of the *NOD2* gene (R334W). Through the literature review, 24 patients with BS were found who were reported to have hypertension, and 38 patients were found who had different digestive system manifestations such as hepatic granulomas, hepatosplenomegaly, diverticulitis, and intestinal granuloma. Among the 38 BS patients with digestive system involvement, 14 had hepatic granulomas proven by liver biopsy.

Conclusions: Hypertension and digestive system involvement are rare manifestations of BS. Clinicians, especially rheumatologists, must be aware of atypical symptoms of BS.

KEYWORDS

Blau syndrome, hypertension, hepatic granuloma, hepatosplenomegaly, digestive system, *NOD2* gene

1. Introduction

Blau syndrome (BS) is a rare autosomal dominant inherited autoinflammatory granulomatous disorder described by Edward Blau in 1985 (1). The *NOD2* (nucleotidebinding oligomerization domain containing 2) gene has been proven to be the diseasecausing gene (2, 3). The typical clinical manifestations of BS consist of granulomatous dermatitis, arthritis/periarthritis, and uveitis. More and more atypical symptoms including visceral and vascular involvements have been observed. Here, we report a rare case of BS complicated with hypertension and hepatic granulomas. We also reviewed the published English-language literature to identify all reported cases of BS with hypertension and all cases with digestive system involvement.

2. Materials and methods

The complete medical records of this patient were collected and documented. This study was approved by the Institutional Review Board of Peking Union Medical College Hospital. Informed consent was obtained from the patient. We performed a systematic literature search in PubMed and EMBASE using the keyword "Blau syndrome" for a time period ranging from September 1991 to June 2022. Patients with BS who were found to have hypertension or digestive system involvement were included in this review. Case reports that were published in languages other than English were excluded. The review process is graphically presented in Figure 1. Finally, 33 articles containing BS cases with hypertension and/or digestive system involvement were reviewed. The vast majority of these were case reports or retrospective studies.

3. Results

3.1. Case description

A 19-year-old Chinese Han man presented with skin rash and joint contracture. Red papules had developed on his back only 1 month after birth. The rash gradually spread to his trunk and upper and lower limbs. He had no familial history of autoinflammatory diseases. At age 3, he had arthritis with

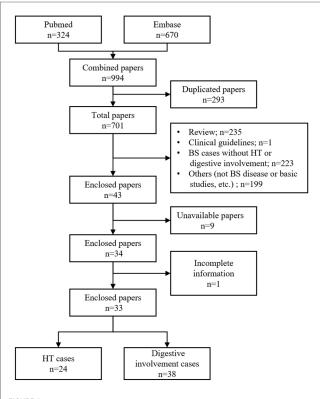

FIGURE 1

Flow chart of the literary review process (BS, Blau syndrome; HT, hypertension).

symmetric periarticular swelling of wrists, knees, and ankles, and developed progressive deformity at proximal interphalangeal joints. At age 5, he was diagnosed with hypertension. In the local hospital, laboratory tests showed an erythrocyte sedimentation rate (ESR) of 27 mm/h (normal range: 0-15 mm/h), C reactive protein (CRP) of 36.5 mg/L (normal range: 0-8 mg/L), serum IgG of 18 g/L (normal range: 5.53-13.07 g/L), and IgA of 5.04 g/L (normal range: 0.33-1.08 g/L). Magnetic resonance (MR) angiography showed stenosis and thickening of the wall of the abdominal aortic at the level of the renal artery (Figure 2A) and mild hepatosplenomegaly. Skin biopsy revealed non-caseating granulomas in the superficial dermis, multinucleated giant cells, scattered lymphocytes, and infiltration of a few eosinophils. Special staining of the skin tissue, including with acid-fast staining, periodic acid-Schiff staining, and hexamine silver staining, was negative. He was still undiagnosed, and his blood pressure was well controlled with amlodipine. He was intermittently treated with diclofenac sodium for arthralgia. Eye redness had often occurred before age 10, but the cause was unknown. At age 18, he suffered from hematemesis and melena. A complete blood count found that hemoglobin (Hb) was 64 g/L (normal range: 130-175 g/L), and the platelet (PLT) count was 96×10^{9} /L (normal range: $125-350 \times 10^{9}$ /L). The liver function test showed that serum albumin (ALB) was 32.7 g/L (normal range: 40-55 g/L), alkaline phosphatase (ALP) was 145 U/L (normal range: 45-125 U/L), γ-glutamine transferase (GGT) was 148 U/L (normal range: 10-60 U/L), total bilirubin (TBIL) was 25.56 µmol/L (normal range: 3-22 µmol/L), and direct bilirubin was 12.39 µmol/L (DBIL) (normal range: 0-8 µmol/L). Hepatitis serologies for hepatitis B and C, ceruloplasmin, and autoimmune liver disease-related autoantibodies were negative. Abdominal computed tomography (CT) showed liver cirrhosis. splenomegaly, portal hypertension, and ascites (Figure 2B). Gastroscopy revealed esophageal and gastric varicose veins (F3 varices, gastroesophageal varices type 1) and portal hypertensive gastropathy. MR imaging showed joint effusion with extensive synovial thickening and bone destruction of the distal femur and proximal tibia in the left knee (Figure 2C). A liver biopsy revealed cirrhosis and hepatic granulomas (Figure 2D). He was given red-blood-cell transfusion and endoscopic injection sclerotherapy for esophageal varices and was transferred to our hospital.

On physical examination, he appeared with camptodactyly (Figures 3A,B) and boggy swelling of both wrists and knees. Ichthyosiform rashes on the whole body (Figures 3C,D) and splenomegaly were noted. Further whole exome sequencing by Next-Generation Sequencing identified a *de novo* pathogenic heterozygous variant of the *NOD2* gene (NM_022162, Exon4), c.1000C>T, p.R334W. He was diagnosed with BS and treated with subcutaneous adalimumab, 40 mg once every 2 weeks. The rash and joint symptoms improved, but he had repeated gastrointestinal bleeding. He received a transjugular intrahepatic portosystemic shunt (TIPS) combined with balloon-occluded retrograde transvenous obliteration thereafter. At 1-year follow-up, the rash and arthritis had relapsed. Adalimumab was discontinued, and canakinumab was given subcutaneously

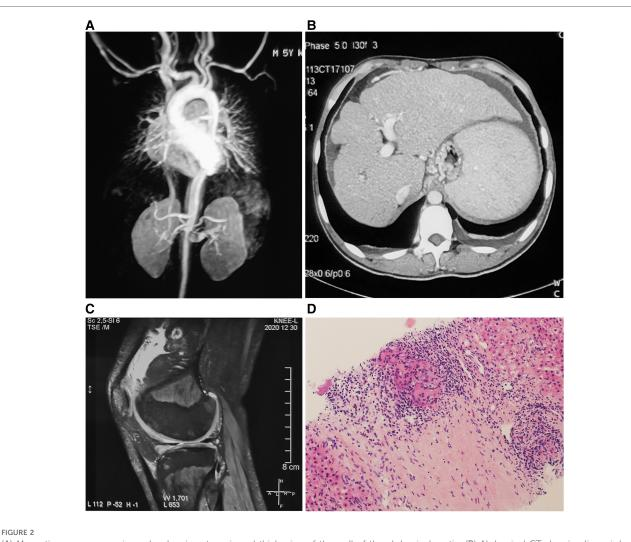

(A) Magnetic resonance angiography showing stenosis and thickening of the wall of the abdominal aortic. (B) Abdominal CT showing liver cirrhosis, splenomegaly, portal hypertension, and ascites. (C) Magnetic resonance imaging showing joint effusion, synovial thickening, and bone destruction of the distal femur and proximal tibia in the left knee. (D) Liver biopsy showing epithelioid granulomas with multinucleated giant cell reaction [hematoxylin and eosin (H&E)-stained section, 150× magnification].

150 mg every 8 weeks. At the last follow-up, his symptoms had become stable. Laboratory tests showed the following results: Hb: 82 g/L, WBC: 2.01×10^{9} /L, PLT: 63×10^{9} /L, ALB: 30.9 g/L, GGT: 75 U/L, ALP: 186 U/L, TBIL: 50.63 µmol/L, DBIL: 30.88 µmol/L, IgG: 21.9 g/L, and PT: 14.1 s. Blood ammonia, CRP, and ESR were all normal.

3.2. Systematic literature review

Among the 33 English language articles we found of patients with BS, there were 24 cases with hypertension (4–19) and 38 cases with digestive system involvement (5–7, 11–13, 18–36) (**Supplementary Tables S1, S2**). The 24 patients with hypertension included 10 men, nine women, and five with unknown gender, with a median age at baseline evaluation of 17.1 years (range: 4–57). The 38 patients with digestive system involvement comprised 15 men, 18 women, and five with unknown gender, with a median age at baseline evaluation of

20.3 years (range: 1.4–57). Of the 38 patients with digestive system involvement, 14 had hepatic granulomas proven by liver biopsy (5, 7, 11, 16, 20–27); five patients with hepatic granulomas had liver cirrhosis (21, 23, 24, 26, 27); 24 had enlarged liver and/or spleen (5, 11, 12, 15, 16, 18, 22, 26, 27, 29–35); six had elevated liver enzymes including transaminase and cholestatic liver enzyme (21–24, 26, 27); five had gastrointestinal diseases including gastric ulcer, diverticulitis, Barrett's esophagus and small and large intestine granulomas (6, 13, 36); one had multiple splenic and hepatic lesions (28); and one had fatty liver (13) (Supplementary Table S2).

4. Discussion

BS is an autosomal dominantly inherited disorder caused by gain-of-function variants in the caspase recruitment domain of *NOD2. NOD2* recognizes MDP. Dysfunctional *NOD2* is

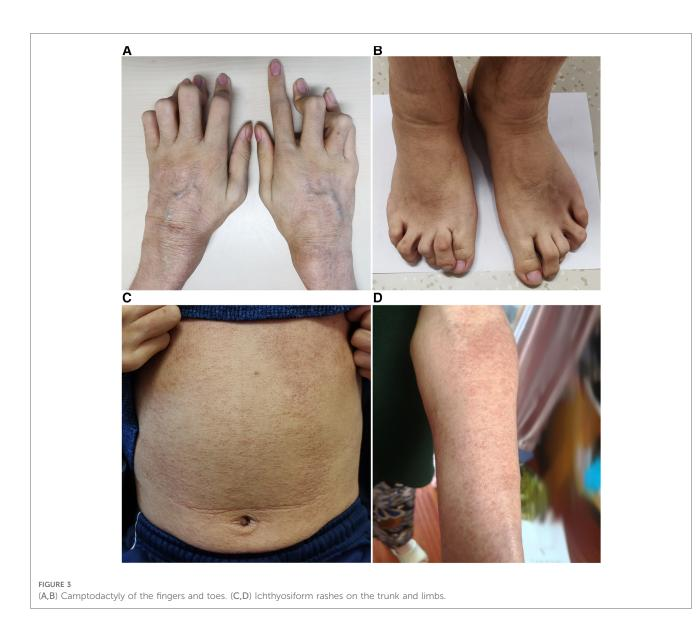

overactive in that context (3, 37, 38). For most patients with BS, the disease is characterized by early onset, typically at ages before 3-4 years (39). Articular and cutaneous symptoms are often the initial manifestations (5, 31, 40), followed by ocular symptoms several years later. Joint manifestations usually appear as symmetric polyarthritis, periarticular swelling, and tenosynovial cysts due to frequent granulomatous inflammation in the periarticular structures (5, 40). Articular deformities with camptodactyly are typical in BS, causing moderate-to-severe joint dysfunction. The rash often presents as erythema with maculopapular configuration located on the trunk and/or limbs (39). Granulomatous uveitis is a typical feature of BS and can lead to blindness. Cataract, chorioretinitis, and glaucoma can also be observed in more than one-third of patients (41, 42). Not all patients have the typical triad (43). Our patient only had articular and cutaneous symptoms without ocular lesions.

One-third to one-half of individuals with BS present atypical symptoms including vascular and visceral involvements (7, 11, 29). Vascular involvement includes hypertension, largevessel vasculitis, ischaemic stroke, leukocytoclastic vasculitis, and pulmonary embolism (6, 7, 9–11, 14, 15, 44–49). Visceral involvement includes interstitial nephritis, hepatic granulomas, renal granulomas, hepatomegaly, splenomegaly, generalized lymphadenopathy, interstitial lung disease, sensorineural hearing loss, pericarditis, and so on (5, 7, 11, 15, 23, 26, 29, 49, 50). Recurrent fever also frequently develops in patients with BS (15).

Systemic hypertension is rare in BS. Patients can develop hypertension during the early phases of the disease. In our literature review, two patients even became hypertensive before age 5 (10, 12). The underlying mechanism is probably multifactorial. In our study, seven patients presented with largevessel vasculitis resembling Takayasu arteritis, just like our patient. Of the seven cases, one had only renal artery stenosis (14), five had aortic stenosis other than renal artery stenosis (9, 10, 15, 17, 18), and in one, other artery involvement was not specified, except renal artery stenosis (11). Ten patients were reported to have other forms of renal diseases, such as chronic renal failure, granulomatous nephritis, tubulointerstitial nephritis,

renal tubular dysfunction, and nephrocalcinosis (4-8, 11, 12, 16, 19). One patient was reported with renal clear cell carcinoma (8). The hypertension of the aforementioned patients may be attributable to renal hypertension secondary to BS. It has also been reported that BS patients developed hypertension secondary to long-term use of corticosteroids (11). Still, some BS patients with hypertension did not have the above reasons. Intriguingly, one patient even developed hypertension 21 years earlier than renal artery stenosis (14). The mechanism of hypertension in BS is unclear, and vasculitis of large arteries is an important cause, as we described above. However, the pathogenesis of large-vessel vasculitis in BS has not been elucidated. Every patient with hypertension should be evaluated for vasculitis, and blood pressure should be monitored closely. With regard to the treatment of hypertension, some patients used angiotensinconverting enzyme inhibitors with dramatically positive responses. So, it is presumed that these patients had renal hypertension. However, some patients needed a combination of multiple antihypertensive drugs to control hypertension. There were no reports that blood pressure could be controlled after immunosuppressive therapy without antihypertensive drugs.

Digestive system involvement is also rare in BS and includes gastrointestinal, liver, and spleen involvements, yet pancreatic or gallbladder involvements have not been described. Digestive system involvement in BS patients commonly manifested as abdominal pain, diarrhea, ascites, jaundice, hematemesis, and melena (27, 31, 35), although many patients were asymptomatic and their gastrointestinal involvement was discovered during the medical evaluations. In our literature review, gastrointestinal involvement confirmed by gastroenteroscopy included gastric ulcer, diverticulitis, and Barrett's esophagus. However, with such a small number of cases, it is difficult to draw firm conclusions regarding a clear relationship between the above nongranulomatous gastrointestinal diseases and BS. Interestingly, small and large intestine granulomas were reported in a single case (6). Spleen involvement mainly manifested as splenomegaly by physical examination or imaging. Liver involvement was the most frequent among digestive system organs involved in BS. Thirty-one patients were reported with liver involvement, which mainly manifested as elevated liver enzymes, hepatomegaly, and hepatic granulomas. One patient had fatty liver, but this might have been a coincidental occurrence since he was already 57 years old (13). There were 14 patients with hepatic granulomas (5, 7, 11, 16, 20-27). It has been reported that patients with BS may develop granulomas at unusual locations, such as the liver, intestines, parotid glands, and kidneys (26). The incidence of liver granuloma is slightly higher than other unusual locations (26). Of the 14 patients we reviewed, it was found that five patients were carrying heterozygous p.R334Q NOD2 mutations, two were carrying heterozygous p.C495Y mutations, two were carrying heterozygous p.E383D mutations, two were carrying heterozygous p.M513T mutations, and the remaining three patients were carrying a variety of different NOD2 mutations (E498G, E268S, and M491l). These 14 patients comprised four men, eight women, and two with unknown gender. Hepatic granuloma was diagnosed in an age range from 17 months to 48 years. In addition to the typical triad, hepatic granuloma in patients may also be complicated by granulomas of other unusual locations and other atypical manifestations such as erythema nodosum. Liver histology mostly showed non-caseating epithelioid granulomas containing lymphocytes, macrophages, epithelioid cells, and multinucleated giant cells, which suggests an abundant inflammatory response. Unfortunately, five patients with hepatic granulomas were diagnosed with liver cirrhosis simultaneously (21, 23, 24, 26, 27), resulting in portal hypertension, esophageal varices, jaundice, and ascites. Patients with cirrhosis (median age 24.7 years old) were generally older than those without cirrhosis (median age 14.8 years old), suggesting that patients with liver granuloma may develop cirrhosis in the future, and it is a potentially serious consequence of the disease.

The specific treatment for BS, especially with atypical symptoms, has not been fully established. Because of the rarity, there is also a lack of research on the treatment effect of large BS cohorts. Glucocorticoids, immunosuppressants (such as methotrexate and azathioprine), and biologics including TNF inhibitors, tocilizumab, tofacitinib, and baricitinib have good therapeutic effects and may improve the prognosis of BS (27, 35, 36, 51). The joint and skin symptoms in our patient improved after adalimumab treatment for about 1 year, but his hepatic disease showed no response to either adalimumab or canakinumab. In our literature review, few follow-up data are available on hepatic disease in BS patients. Some patients developed hepatic granulomas and even liver cirrhosis during the use of glucocorticoids or immunosuppressants, and one patient even developed hepatic granulomas after treatment with etanercept (20). It was reported that liver enzymes in two patients with hepatic granulomas decreased after adalimumab treatment (21, 26), and MR elastography improved liver stiffness in one of them (21). Hepatosplenomegaly in one patient was resolved by infliximab combined with glucocorticoids (11). Hepatomegaly, but not splenomegaly, in one patient was resolved by glucocorticoids (11). In another article, no response to methotrexate and glucocorticoid treatment was observed, with persistence of hepatomegaly. Moreover, there is also a case report of progressive cirrhosis after adalimumab treatment. That patient eventually had two liver transplants, and a biopsy of the first transplanted liver showed disease recurrence (27). Therefore, preventing the progression of liver manifestations in BS patients remains challenging, and large-scale studies and long-term follow-up are needed.

5. Conclusions

BS is a childhood-onset autoinflammatory disease manifesting as a clinical triad of granulomatous dermatitis, arthritis, and recurrent uveitis. Hypertension and digestive system involvement are rare complications of BS. The mechanisms of hypertension and non-granulomas gastrointestinal involvement in BS are still unclear. Clinicians, especially rheumatologists and pediatric rheumatologists, must be aware of its clinical manifestations. Early diagnosis and prompt treatment may contribute to preventing the occurrence of serious complications.

Data availability statement

The original contributions presented in the study are included in the article/**Supplementary Material**; further inquiries can be directed to the corresponding authors.

Ethics statement

Written informed consent was obtained from the individual(s) for the publication of any potentially identifiable images or data included in this article.

Author contributions

Case report design: all authors. Shen and Yao contributed to the content of the article. Shen and Tan made contribution to the data collection and patient follow-up. Yao prepared the drafting of the manuscript. Shen, Wu and Tan reviewed the literature and clinical data. All authors contributed to the article and approved the submitted version.

Funding

This work was supported by the Natural Science Foundation of Beijing (Grant no. 7192170) and the National Key Research and

References

1. Blau EB. Familial granulomatous arthritis, iritis, and rash. J Pediatr. (1985) 107 (5):689–93. doi: 10.1016/s0022-3476(85)80394-2

2. Rosé CD, Doyle TM, McIlvain-Simpson G, Coffman JE, Rosenbaum JT, Davey MP, et al. Blau syndrome mutation of CARD15/NOD2 in sporadic early onset granulomatous arthritis. *J Rheumatol.* (2005) 32(2):373–5.

3. Kanazawa N, Okafuji I, Kambe N, Nishikomori R, Nakata-Hizume M, Nagai S, et al. Early-onset sarcoidosis and CARD15 mutations with constitutive nuclear factor- κ B activation: common genetic etiology with Blau syndrome. *Blood.* (2005) 105(3):1195–7. doi: 10.1182/blood-2004-07-2972

4. Ting SS, Ziegler J, Fischer E. Familial granulomatous arthritis (Blau syndrome) with granulomatous renal lesions. *J Pediatr*. (1998) 133(3):450–2. doi: 10.1016/s0022-3476(98)70286-0

 Arostegui JI, Arnal C, Merino R, Modesto C, Antonia Carballo M, Moreno P, et al. NOD2 gene-associated pediatric granulomatous arthritis: clinical diversity, novel and recurrent mutations, and evidence of clinical improvement with interleukin-1 blockade in a Spanish cohort. Arthritis: Rheum. (2007) 56(11):3805–13. doi: 10.1002/art.22966

6. Milman N, Ursin K, Rodevand E, Nielsen FC, Hansen TV. A novel mutation in the NOD2 gene associated with Blau syndrome: a Norwegian family with four affected members. *Scand J Rheumatol.* (2009) 38(3):190–7. doi: 10.1080/03009740802464194

7. Rosé CD, Arostegui JI, Martin TM, Espada G, Scalzi L, Yague J, et al. NOD2associated pediatric granulomatous arthritis, an expanding phenotype: study of an international registry and a national cohort in Spain. *Arthritis Rheum*. (2009) 60 (6):1797-803. doi: 10.1002/art.24533

 Akil I, Ozguven A, Canda E, Yilmaz O, Nese N, Ozkol M, et al. Co-existence of chronic renal failure, renal clear cell carcinoma, and Blau syndrome. *Pediatr Nephrol.* (2010) 25(5):977–81. doi: 10.1007/s00467-009-1413-5 Development Program of China (Grant nos. 2016YFC0901500 and 2016YFC0901501).

Acknowledgments

The authors acknowledge the patients for their consent to participate in the study.

Conflict of interest

The authors declare that the research was conducted in the absence of any commercial or financial relationships that could be construed as a potential conflict of interest.

Publisher's note

All claims expressed in this article are solely those of the authors and do not necessarily represent those of their affiliated organizations, or those of the publisher, the editors and the reviewers. Any product that may be evaluated in this article, or claim that may be made by its manufacturer, is not guaranteed or endorsed by the publisher.

Supplementary material

The Supplementary Material for this article can be found online at: https://www.frontiersin.org/articles/10.3389/fped.2023. 1063222/full#supplementary-material

9. Khubchandani RP, Hasija R, Touitou I, Khemani C, Wouters CH, Rose CD. Blau arteritis resembling Takayasu disease with a novel NOD2 mutation. *J Rheumatol.* (2012) 39(9):1888–92. doi: 10.3899/jrheum.120156

10. Inoue Y, Kawaguchi Y, Shimojo N, Yamaguchi K, Morita Y, Nakano T, et al. A case of infantile Takayasu arteritis with a p.D382E NOD2 mutation: an unusual phenotype of Blau syndrome/early-onset sarcoidosis? *Mod Rheumatol.* (2013) 23 (4):837–9. doi: 10.1007/s10165-012-0720-z

11. Rosé CD, Pans S, Casteels I, Anton J, Bader-Meunier B, Brissaud P, et al. Blau syndrome: cross-sectional data from a multicentre study of clinical, radiological and functional outcomes. *Rheumatology (Oxford)*. (2015) 54(6):1008–16. doi: 10.1093/rheumatology/keu437

12. Mensa-Vilaro A, Cham WT, Tang SP, Lim SC, Gonzalez-Roca E, Ruiz-Ortiz E, et al. Brief report: first identification of intrafamilial recurrence of Blau syndrome due to gonosomal NOD2 mosaicism. *Arthritis Rheumatol.* (2016) 68(4):1039–44. doi: 10. 1002/art.39519

13. Ebrahimiadib N, Samra KA, Domina AM, Stiles ER, Ewer R, Bocian CP, et al. A novel NOD2-associated mutation and variant Blau syndrome: phenotype and molecular analysis. *Ocul Immunol Inflamm.* (2018) 26(1):57–64. doi: 10.1080/09273948.2016.1185529

14. Velickovic J, Silan F, Bir FD, Silan C, Albuz B, Ozdemir O. Blau syndrome with a rare mutation in exon 9 of NOD2 gene. *Autoimmunity*. (2019) 52(7–8):256–63. doi: 10.1080/08916934.2019.1671375

15. Matsuda T, Kambe N, Ueki Y, Kanazawa N, Izawa K, Honda Y, et al. Clinical characteristics and treatment of 50 cases of Blau syndrome in Japan confirmed by genetic analysis of the NOD2 mutation. *Ann Rheum Dis.* (2020) 79(11):1492–9. doi: 10.1136/annrheumdis-2020-217320

16. Sahin N, Cicek SO, Kisaarslan AP, Gunduz Z, Poyrazoglu MH, Dusunsel R. Unexpected condition in a rare disease: encephalopathy in early-onset sarcoidosis. *Turk J Pediatr.* (2021) 63(2):323–8. doi: 10.24953/turkjped.2021.02.018

17. Khubchandani RP, Hasija RP, Touitou I, Khemani C. Aortoarteritis and cardiomyopathy in a child with Blau syndrome. *Pediatr Rheumatol.* (2011) 9(1):1–2. doi: 10.1186/s12969-021-00557-7

18. Bikouli EDC, Vazeou A, Xatzipsalti M, Servos G, Delis D, Maritsi DN. Blau syndrome complicated by atypical type IIa Takayasu arteritis. *J Child Sci.* (2021) 11 (01):e313–6. doi: 10.1055/s-0041-1740463

19. Wu S, Zhong L, Sun Z, Zhu T, Song H, Sui R. Ocular features in Chinese patients with Blau syndrome. *Ocul Immunol Inflamm.* (2020) 28(1):79–85. doi: 10.1080/09273948.2019.1569239

20. Martin TM, Zhang Z, Kurz P, Rose CD, Chen H, Lu H, et al. The NOD2 defect in Blau syndrome does not result in excess interleukin-1 activity. *Arthritis Rheum*. (2009) 60(2):611–8. doi: 10.1002/art.24222

21. Chauhan K, Michet C. A case of Blau syndrome. Case Rep Rheumatol. (2014) 2014:216056. doi: 10.1155/2014/216056

22. Çakan M, Keskindemirci G, Aydoğmuş Ç, Akı H, Hatipoğlu N, Kıyak A, et al. Coexistence of early onset sarcoidosis and partial interferon- γ receptor 1 deficiency. *Turk J Pediatr.* (2016) 58(5):545. doi: 10.24953/turkjped.2016.05.015

23. Ong LT, Nachbur U, Rowczenio D, Ziegler JB, Fischer E, Lin MW. A novel nucleotide oligomerisation domain 2 mutation in a family with Blau syndrome: phenotype and function. *Innate Immun.* (2017) 23(7):578–83. doi: 10.1177/1753425917727063

24. Cropley A, Ashrafy AH, Weltman M. An original description of granulomatous liver cirrhosis in Blau syndrome. *Dig Dis Sci.* (2019) 64(11):3346–9. doi: 10.1007/s10620-019-05682-8

25. Kisaarslan AP, Sözer[†] B, Şahin N, ÇiÇek SÖ, Gündüz Z, Demirkaya E, et al. Blau syndrome and early-onset sarcoidosis: a six case series and review of the literature. *Arch Rheumatol.* (2020) 35(1):117–27. doi: 10.5606/ArchRheumatol.2020.7060

26. Jindal AK, Pilania RK, Suri D, Gupta A, Gattorno M, Ceccherini I, et al. A young female with early onset arthritis, uveitis, hepatic, and renal granulomas: a clinical tryst with Blau syndrome over 20 years and case-based review. *Rheumatol Int.* (2021) 41 (1):173–81. doi: 10.1007/s00296-019-04316-6

27. Sinharay R, McKeown L, Phillips C, Li A, Duckworth A, Hall F, et al. First report of liver transplantation in Blau syndrome: the challenges faced in this rare granulomatous liver disease. *Transpl Immunol.* (2021) 65:101378. doi: 10.1016/j. trim.2021.101378

28. Parackova Z, Bloomfield M, Vrabcova P, Zentsova I, Klocperk A, Milota T, et al. Mutual alteration of NOD2-associated Blau syndrome and IFNgammaR1 deficiency. *J Clin Immunol.* (2020) 40(1):165–78. doi: 10.1007/s10875-019-00720-6

29. Okafuji I, Nishikomori R, Kanazawa N, Kambe N, Fujisawa A, Yamazaki S, et al. Role of the NOD2 genotype in the clinical phenotype of Blau syndrome and earlyonset sarcoidosis. *Arthritis Rheum*. (2009) 60(1):242–50. doi: 10.1002/art.24134

30. Jimenez-Martinez MC, Cruz F, Groman-Lupa S, Zenteno JC. Immunophenotyping in peripheral blood mononuclear cells, aqueous humour and vitreous in a Blau syndrome patient caused by a novel NOD2 mutation. *Int J Immunogenet*. (2011) 38(3):233–42. doi: 10.1111/j.1744-313X.2011.00998.x

31. Dziedzic M, Marjanska A, Babol-Pokora K, Urbanczyk A, Grzesk E, Mlynarski W, et al. Co-existence of Blau syndrome and NAID? Diagnostic challenges associated with presence of multiple pathogenic variants in NOD2 gene: a case report. *Pediatr Rheumatol.* (2017) 15(1):57. doi: 10.1186/s12969-017-0188-7

32. Cordova-Fletes C, Rangel-Sosa MM, Martinez-Jacobo LA, Becerra-Solano LE, Arellano-Valdes CA, Tlacuilo-Parra JA, et al. Whole-exome sequencing in three children with sporadic Blau syndrome, one of them co-presenting with recurrent polyserositis. *Autoimmunity*. (2020) 53(6):344–52. doi: 10.1080/08916934.2020. 1786068

33. Babu K, Rao AP. Clinical profile in genetically proven Blau syndrome: a case series from south India. *Ocul Immunol Inflamm.* (2021) 29(2):250–6. doi: 10.1080/09273948.2020.1746353

34. Reese T, Villegas L, Wood J, Gotte A. A 21-month-old male with refusal to walk, rash, and weight loss. *Arthritis Care Res (Hoboken)*. (2017) 69(2):286–93. doi: 10.1002/acr.22792

35. Lu L, Shen M, Jiang D, Li Y, Zheng X, Li Y, et al. Blau syndrome with good responses to tocilizumab: a case report and focused literature review. *Semin Arthritis Rheum.* (2018) 47(5):727–31. doi: 10.1016/j.semarthrit.2017.09.010

36. Toral-Lopez J, Gonzalez-Huerta LM, Martin-Del Campo M, Messina-Baas O, Cuevas-Covarrubias SA. Familial Blau syndrome without uveitis caused by a novel mutation in the nucleotide-binding oligomerization domain-containing protein 2 gene with good response to infliximab. *Pediatr Dermatol.* (2018) 35(3):e180–3. doi: 10.1111/pde.13475

37. Caso F, Galozzi P, Costa L, Sfriso P, Cantarini L, Punzi L. Autoinflammatory granulomatous diseases: from Blau syndrome and early-onset sarcoidosis to NOD2-mediated disease and Crohn's disease. *RMD Open.* (2015) 1(1):e000097. doi: 10. 1136/rmdopen-2015-000097

38. Caso F, Costa L, Rigante D, Vitale A, Cimaz R, Lucherini OM, et al. Caveats and truths in genetic, clinical, autoimmune and autoinflammatory issues in Blau syndrome and early onset sarcoidosis. *Autoimmun Rev.* (2014) 13(12):1220–9. doi: 10.1016/j. autrev.2014.08.010

39. Becker ML, Rose CD. Blau syndrome and related genetic disorders causing childhood arthritis. *Curr Rheumatol Rep.* (2005) 7(6):427-33. doi: 10.1007/s11926-005-0046-3

40. Rosé CD, Wouters CH, Meiorin S, Doyle TM, Davey MP, Rosenbaum JT, et al. Pediatric granulomatous arthritis: an international registry. *Arthritis Rheum*. (2006) 54 (10):3337–44. doi: 10.1002/art.22122

41. Sfriso P, Caso F, Tognon S, Galozzi P, Gava A, Punzi L. Blau syndrome, clinical and genetic aspects. *Autoimmun Rev.* (2012) 12(1):44–51. doi: 10.1016/j.autrev.2012. 07.028

42. Sarens IL, Casteels I, Anton J, Bader-Meunier B, Brissaud P, Chedeville G, et al. Blau syndrome-associated uveitis: preliminary results from an international prospective interventional case series. *Am J Ophthalmol.* (2018) 187:158–66. doi: 10. 1016/j.ajo.2017.08.017

43. Wu D, Shen M. Two Chinese pedigrees of Blau syndrome with thirteen affected members. *Clin Rheumatol.* (2018) 37(1):265–70. doi: 10.1007/s10067-017-3758-7

44. Mourad F, Tang A. Sinus of valsalva aneurysm in Blau's syndrome. J Cardiothorac Surg. (2010) 5(1):1-4. doi: 10.1186/1749-8090-5-16

45. Kim W, Park E, Ahn YH, Lee JM, Kang HG, Kim BJ, et al. A familial case of Blau syndrome caused by a novel NOD2 genetic mutation. *Korean J Pediatr.* (2016) 59 (Suppl 1):S5–9. doi: 10.3345/kjp.2016.59.11.S5

46. Scerri L, Cook LJ, Jenkins EA, Thomas AL. Familial juvenile systemic granulomatosis (Blau's syndrome). *Clin Exp Dermatol.* (1996) 21(6):445–8. doi: 10. 1111/j.1365-2230.1996.tb00153.x

47. Wang X, Kuivaniemi H, Bonavita G, Mutkus L, Mau U, Blau E, et al. CARD15 mutations in familial granulomatosis syndromes: a study of the original Blau syndrome kindred and other families with large-vessel arteritis and cranial neuropathy. *Arthritis Rheum.* (2002) 46(11):3041–5. doi: 10.1002/art.10618

48. Rotenstein D, Gibbas DL, Majmudar B, Chastain EA. Familial granulomatous arteritis with polyarthritis of juvenile onset. *N Engl J Med.* (1982) 306(2):86–90. doi: 10.1056/NEJM198201143060208

49. Li C, Zhang J, Li S, Han T, Kuang W, Zhou Y, et al. Gene mutations and clinical phenotypes in Chinese children with Blau syndrome. *Sci China Life Sci.* (2017) 60 (7):758–62. doi: 10.1007/s11427-017-9090-6

50. Becker ML, Martin TM, Doyle TM, Rose CD. Interstitial pneumonitis in Blau syndrome with documented mutation in CARD15. *Arthritis Rheum.* (2007) 56 (4):1292-4. doi: 10.1002/art.22509

51. Álvarez-Reguera C, Prieto-Peña D, Herrero-Morant A, Sánchez-Bilbao L, Martín-Varillas JL, González-López E, et al. Clinical and immunological study of tofacitinib and baricitinib in refractory Blau syndrome: case report and literature review. *Ther Adv Musculoskelet Dis.* (2022) 14:1759720X221093211. doi: 10.1177/1759720X221093211