



OPEN ACCESS

APPROVED BY
Frontiers Editorial Office,
Frontiers Media SA, Switzerland

*CORRESPONDENCE
Jianyang Wang
✉ pkucell@163.com
Nan Bi
✉ binan_email@163.com

†These authors have contributed equally to
this work

RECEIVED 13 August 2023
ACCEPTED 14 August 2023
PUBLISHED 24 August 2023

CITATION

Wan B, Luo S, Feng X, Qin W, Sun H,
Hou L, Zhang K, Zhou SWZ, Xiao Z,
Chen D, Feng Q, Wang X, Huan F, Bi N and
Wang J (2023) Corrigendum: Superiority of
integrated cervicothoracic immobilization
in the setup of lung cancer patients treated
with supraclavicular station irradiation.
Front. Oncol. 13:1276782.
doi: 10.3389/fonc.2023.1276782

COPYRIGHT

© 2023 Wan, Luo, Feng, Qin, Sun, Hou,
Zhang, Zhou, Xiao, Chen, Feng, Wang, Huan,
Bi and Wang. This is an open-access article
distributed under the terms of the [Creative
Commons Attribution License \(CC BY\)](#). The
use, distribution or reproduction in other
forums is permitted, provided the original
author(s) and the copyright owner(s) are
credited and that the original publication in
this journal is cited, in accordance with
accepted academic practice. No use,
distribution or reproduction is permitted
which does not comply with these terms.

Corrigendum: Superiority of integrated cervicothoracic immobilization in the setup of lung cancer patients treated with supraclavicular station irradiation

Bao Wan[†], Shihong Luo[†], Xin Feng, Wenhua Qin, Haifan Sun,
Lu Hou, Kun Zhang, Shiyu Wu Zongmei Zhou, Zefen Xiao,
Dongfu Chen, Qinfu Feng, Xin Wang, Fukui Huan,
Nan Bi* and Jianyang Wang*

Department of Radiation Oncology, National Cancer Center/National Clinical Research Center for
Cancer/Cancer Hospital, Chinese Academy of Medical Sciences and Peking Union Medical College,
Beijing, China

KEYWORDS

lung cancer, radiotherapy, positioning error, thoracoabdominal flat immobilization
device, integrated cervicothoracic immobilization device

A Corrigendum on:

Superiority of integrated cervicothoracic immobilization in the setup of lung cancer patients treated with supraclavicular station irradiation

by Wan B, Luo S, Feng X, Qin W, Sun H, Hou L, Zhang K, Wu S, Zhou Z, Xiao Z, Chen D, Feng Q,
Wang X, Huan F, Bi N and Wang J (2023) *Front. Oncol.* 13:1135879.
doi: 10.3389/fonc.2023.1135879

In the published article, there was an error in [Figure 1](#) as published. The image contains
PRIVATE INFORMATION of the patient. The correct [Figure 1](#) appear below.



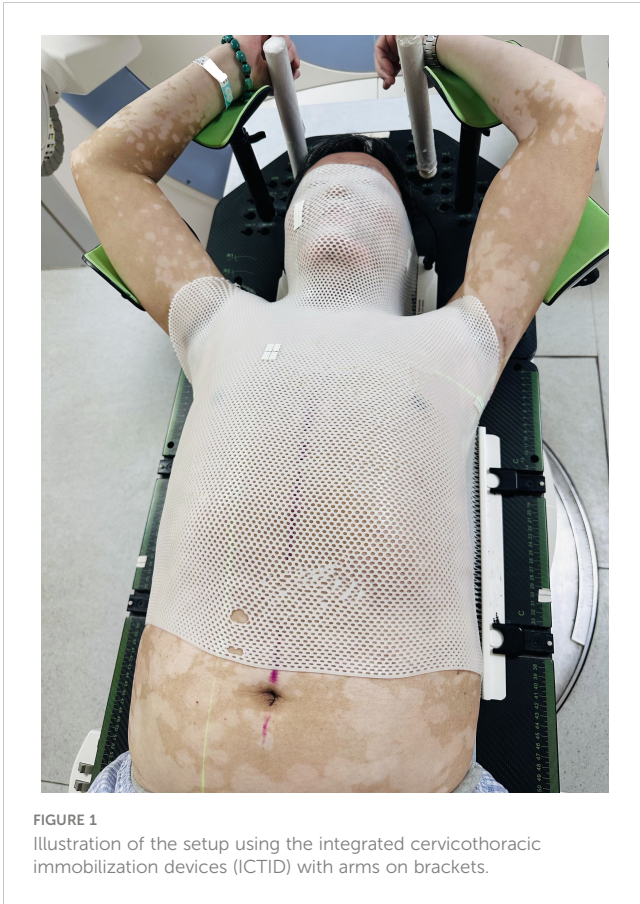

FIGURE 1
Illustration of the setup using the integrated cervicothoracic immobilization devices (ICTID) with arms on brackets.

Publisher's note

All claims expressed in this article are solely those of the authors and do not necessarily represent those of their affiliated organizations, or those of the publisher, the editors and the reviewers. Any product that may be evaluated in this article, or claim that may be made by its manufacturer, is not guaranteed or endorsed by the publisher.

The authors apologize for this error and state that this does not change the scientific conclusions of the article in any way. The original article has been updated.