#### Check for updates

#### OPEN ACCESS

EDITED BY San-Gang Wu, First Affiliated Hospital of Xiamen University, China

REVIEWED BY Jue Wang, Nanjing Medical University, China Qingmo Yang, First Affiliated Hospital of Xiamen University, China

\*CORRESPONDENCE Heran Deng dengheran0930@sina.com Jiannan Wu king8702@163.com

<sup>†</sup>These authors have contributed equally to this work

RECEIVED 09 April 2023 ACCEPTED 09 May 2023 PUBLISHED 19 May 2023

#### CITATION

Su A, Zhang J, Liu J, Yang Y, He Z, Bao H, Deng H and Wu J (2023) Impact of Atypical Hyperplasia at Surgical Margins on breast cancer outcomes in patients treated with neoadjuvant chemotherapy. *Front. Oncol.* 13:1202689. doi: 10.3389/fonc.2023.1202689

#### COPYRIGHT

© 2023 Su, Zhang, Liu, Yang, He, Bao, Deng and Wu. This is an open-access article distributed under the terms of the Creative Commons Attribution License (CC BY). The use, distribution or reproduction in other forums is permitted, provided the original author(s) and the copyright owner(s) are credited and that the original publication in this journal is cited, in accordance with accepted academic practice. No use, distribution or reproduction is permitted which does not comply with these terms.

# Impact of Atypical Hyperplasia at Surgical Margins on breast cancer outcomes in patients treated with neoadjuvant chemotherapy

An Su<sup>1,2†</sup>, Jing Zhang<sup>1,3†</sup>, Jieqiong Liu<sup>1,2†</sup>, Yaping Yang<sup>1,2</sup>, Zhou He<sup>1,2</sup>, Haoshi Bao<sup>1,2</sup>, Heran Deng<sup>1,2\*</sup> and Jiannan Wu<sup>1,2\*</sup>

<sup>1</sup>Guangdong Provincial Key Laboratory of Malignant Tumor Epigenetics and Gene Regulation, Sun Yat-Sen Memorial Hospital, Sun Yat-Sen University, Guangzhou, China, <sup>2</sup>Breast Tumor Center, Sun Yat-Sen Memorial Hospital, Sun Yat-Sen University, Guangzhou, China, <sup>3</sup>Anesthesiology Department, Sun Yat-Sen Memorial Hospital, Sun Yat-Sen University, Guangzhou, China

**Background:** Women with atypical hyperplasia (AH) is associated with a higher risk of future breast cancer. However, whether AH found at margins in patients with breast-conserving surgery (BCS) after neoadjuvant chemotherapy (NAC) needs re-excision is not well-defined. The aim of the present study was to evaluate the impact of AH at the surgical margins on the local recurrence and survival outcomes in breast cancer patients treated with NAC and BCS.

**Methods:** A retrospective analysis comparing patients who treated with NAC and BCS with AH at the margins to those without AH was performed.

**Results:** 598 patients were included in this study. The 5-year rates of ipsilateral breast tumor recurrence (IBTR) were 4.6% and 6.2% in patients with and without AH, respectively. No significant differences were observed among the two groups in terms of IBTR, DMFS, or OS. HER2 overexpressing breast cancer patients with severe AH at margins have a significantly higher risk of IBTR compared to those without severe AH.

**Conclusion:** Our study suggests that the presence of AH at the surgical margins of BCS in patients who received NAC does not appear to increase the risk of ipsilateral breast cancer. Therefore, there is no need for surgeons to routinely perform additional re-excision of AH found at the margins of BCS in these patients. However, selective re-excision should be considered in certain cases, particularly in patients with HER2 overexpression.

#### KEYWORDS

atypical hyperplasia, surgical margins, ipsilateral breast tumor recurrence, neoadjuvant chemotherapy, breast-conserving surgery

#### 10.3389/fonc.2023.1202689

# Introduction

Neoadjuvant chemotherapy (NAC) is frequently used in earlystage breast cancer patients to reduce tumor size and convert them to candidates for breast-conserving surgery (BCS) (1, 2). BCS requires obtaining a negative margin, as positive margins (defined as ink on ductal carcinoma in situ or invasive carcinoma) increase the risk of local recurrence by two-fold (3).. Several factors are associated with an increased risk of local recurrence after BCS, including lymphovascular invasion, large tumor size, positive nodal status, extensive intraductal component, close or involved margin status, and negative hormone receptor status (4). Atypical hyperplasia (AH) of the breast, which includes atypical ductal hyperplasia (ADH) and atypical lobular hyperplasia (ALH), is a premalignant lesion that is not abnormal enough to be classified as carcinoma in situ (5). Patients with AH on breast biopsy of benign lesions have an approximate four-fold increased risk of later breast cancer (6, 7).

It is unclear whether AH at margins can lead to increased local recurrence in patients who underwent BCS, particularly in those who received NAC. Some studies have explored the issue but have produced conflicting results (8-10). Lennington et al. found that ADH is often located at the periphery of ductal carcinoma in situ (DCIS), which means that AH identified at the margin of a BCS specimen may represent a DCIS component already very close to the tumor margin (11). This close margin may be related to higher local recurrence of the breast (4). Therefore, it is necessary to investigate further whether AH at margins is associated with local recurrence of breast cancer. Our previous study reported on 244 breast cancer patients without NAC treated with BCS between 2009 and 2011, and we found that patients with AH at the margins experienced the same local control as those without AH (12). However, patients treated with NAC were excluded from our previous study. To address this gap, we conducted a study to evaluate the impact of AH at the surgical margins on local recurrence and survival outcomes in breast cancer patients treated with NAC and BCS. Therefore, this study aims to investigate the relationship between AH at surgical margins and local recurrence in breast cancer patients who received NAC and underwent BCS, the results will help to inform clinical practice and improve patient outcomes.

### **Methods**

## Patients

Institutional databases were reviewed to identify stage I-III breast cancer patients who underwen NAC and BCS at Sun Yatsen Memorial Hospital, Sun Yat-sen University from 2009 to 2020. The study was approved by the Institutional Review Board (IRB) (SYSECKY-KS-2020-116) at Sun Yat-sen Memorial Hospital. All patients were diagnosed with invasive breast carcinoma through core needle biopsy. Clinicopathologic data including demographics, clinical oncologic features (tumor size, nodal stage) and tumor complete receptor information (ER, PgR, and HER2) was collected. The clinical and pathologic stages were defined according to the 8<sup>th</sup> edition of the American Joint Committee on Cancer guidelines. Clinical stage was determined by ultrasound of the breast and lymph nodes. Lymph nodes with an abnormal appearance on ultrasound were routinely evaluated with a core-needle biopsy. A cutoff of 1% was used to determine the HR status on the core biopsy specimens. Tumors were defined as HER2 positive if they were 3+ by immunohistochemistry or demonstrated gene amplification by fluorescence *in situ* hybridization (13). Overall pathologic complete response (pCR) was defined as no residual invasive cancer in the breast or axillary lymph nodes.

### Treatment and pathologic considerations

All of the patients received a complete course of NAC consisting of taxane, anthracycline, or both, with trastuzumab was given to patients with HER2+ breast cancer. After completing neoadjuvant chemotherapy, patients underwent BCS, axillary staging surgery with sentinel lymph node biopsy (SLNB) and/or axillary lymph node dissection (ALND), and irradiation therapy. During lumpectomy, we removed the tumor with an approximate 1 cm grossly negative margin. To ensure negative margins, the cavity walls were shaved, and an intraoperative frozen section analysis was performed, which was described previously by Chen K et al (14). Any involved margins were excised until free margins were obtained, with the tumor-free margin defined as a negative margin, AH but no tumor at the margin was also defined as a negative margin. Postoperative paraffin-embedded hematoxylin and eosin (H&E) staining confirmed pathology diagnosis of the margin specimens. Two dedicated pathologists reviewed tumor-free margin specimens to verify negative margin diagnosis. Additional adjuvant chemotherapy, targeted therapy (trastuzumab), and endocrine therapy were given when necessary according to the NCCN guidelines. In this study, we analyzed atypical ductal hyperplasia (ADH) and atypical lobular hyperplasia (ALH) together as "atypical hyperplasia" (AH) due to their similar frequency and similar risk of breast cancer (7). Both ADH and ALH were diagnosed based on established criteria by Page et al (15). ADH involves distended ducts filled with monotonous epithelial cells forming complex patterns, while ALH features expanded lobular acini filled with small, round or polygonal cells lacking cohesion and acinar lumens (7).

#### Statistical analysis

The primary end point of the present study was ipsilateral breast tumor recurrence (IBTR), defined as recurrence in the ipsilateral breast. The time to IBTR was calculated from the date of BCS to the occurrence of IBTR, and it was censored at the time of the last follow-up or the time of death among patients who did not suffer IBTR. Patients characteristics of the two groups were compared using the chi-square test and the Kruskal–Wallis test where appropriate. Kaplan–Meier method was used to estimate IBTR-survival, distant-metastasis-free survival (DMFS), and overall survival (OS). The log-rank test was used to assess differences between the groups. Multivariate analyses were performed using the Cox proportional hazards model. All values were two sided, and statistical significance was defined as P<0.05. All calculations were conducted using SPSS 19.0 software (SPSS Inc., IBM, Chicago, USA).

# Results

A total of 598 patients were included in this retrospective study, among whom 301 patients had AH at the margins in BCS, while 297 patients did not have this pathological feature at the margins. The median follow-up was 46 months (range 13-159). Clinicopathological characteristics and neoadjuvant chemotherapy response rate were compared between the two groups, and the results are presented in Table 1. There were no significant differences between the two groups

TABLE 1 Clinicopathlogical characteristics of two groups.

	Atypical hyperplasia	No atypical hyperplasia	<i>p</i> -value
Median age	43 years (rang 24-68) 43 years (rang 19-71 )		
Age (yr)	301	297	0.583
≤40	105 (34.9%)	110(37.0%)	
>40	196 (65.1%)	187 (63.0%)	
Tumor histology			0.770
Invasive ductal carcinoma	281 (93.4%)	.4%) 279 (93.9%)	
Other type of invasive carcinoma	20(6.6%)	18(6.1%)	
Initial clinic T stage			0.554
cT1	24(8.0%)	31 (10.4%)	
cT2	221 (73.4%)	215 (72.4%)	
cT3-4	56 (18.6%)	51 (17.2%)	
Initial nodal stage			0.825
cN0	121 (40.2%)	119 (40.0%)	
cN1	167 (55.5%)	168 (56.6%)	
cN2-3	13 (4.3%)	10 (3.4%)	
Receptor status			0.739
HR+/HER2-	161 (53.4%)	148 (49.8%)	
HR+/HER2+	55(18.2%)	54 (18.1%)	
HR-/HER2+	42 (13.9%)	44(14.8%)	
HR-/HER2-	43 (14.2%)	51 (17.1%)	
ypT stage			0.622
ypT0	64 (21.2%)	73 (24.6%)	
урТ1	169 (56.2%)	161 (54.2%)	
ypT2	68 (22.6%)	63 (21.2%)	
ypNodal status			0.968
ypN0	162 (53.8%)	158(53.2%)	
ypN1	100(33.2%)	95(32.0%)	
ypN2-3	39(13.0%)	44(14.8%)	
Overall pCR			0.938
yes	55(18.2%)	55(18.5%)	
no	246(81.7%)	242(81.4%)	

Bold value is statistically significant when p<0.05.

HR, hormone receptor; HER2, human epidermal growth factor receptor 2; pCR, pathologic complete response; NAC, Neoadjuvant chemotherapy.

in terms of age, tumor histologic type, initial clinic T stage, initial nodal stage, receptor status, post-neoadjuvant chemotherapy (NAC) pathologic T stage, post-NAC pathologic nodal status, or overall pathological complete response rate. For the 503 patients who had residual tumor after neoadjuvant chemotherapy, including invasive and *in situ* cancers, 77 cases required re-resection due to the presence of invasive or *in situ* cancer components in the margin tissue, the re-excision rate was 15.3%.

During the follow-up period, 14 (4.7%) patients in the AH group, and 19 (6.4%) patients in the non-AH group experienced ipsilateral breast tumor recurrence (IBTR). The 5-year rates of IBTR were 4.6% (95% CI, 3.2%~6.0%) and 6.2% (95% CI, 4.6%~7.8%) in patients with and without AH, respectively. The 5-year distant-metastasis-free survival (DMFS) rate was 91.0% (95% CI, 89.1% ~92.9%) in the AH group and 88.0% (95% CI, 85.8%~90.2%) in the non-AH group, respectively. Additionally, the 5-year overall survival (OS) rate for patients with or without AH was 95.9% (95% CI, 94.5%~97.3%) and 95.2% (95% CI, 93.7%~96.7%), respectively. No significant differences were observed between the two groups of patients in terms of IBTR (Figure 1), DMFS (Figure 2A), or OS (Figure 2B) (p = 0.448, 0.506 and 0.432, respectively).

AH can be further classified into mild, moderate, and severe categories which border on ducal carcinoma in situ. Coopey et al. evaluated breast cancer events in a retrospective cohort of 2938 women with ADH, ALH, LCIS, and severe ADH, and estimated a 10-year risk of breast cancer of 17% for women with AH and 26% for women with severe ADH (16). Therefore, severe AH may be regarded as "higher level of risk" lesion. We further analyzed the outcomes between patients with severe AH (n=90) and those without AH (n=508) and found no significant differences in IBTR, DMFS, or OS (p = 0.138, 0.340 and 0.892, respectively). Among the 195 cases of HER2 overexpressing breast cancer, which included both HR+/HER2+ and HR-/HER2+ subtypes, 174 cases did not exhibit severe AH. Of these 174 cases, 11 patients experienced ipsilateral breast tumor recurrence (IBTR). However, in the remaining 21 patients who exhibited severe AH, 4 patients developed IBTR. These findings suggest that the risk of IBTR is significantly higher in patients with HER2 overexpression who exhibit severe AH at the margins compared to those without AH (p=0.039). However, this phenomenon was not observed in HR +/HER2- or triple-negative breast cancer (p=0.660 and 0.434, respectively).

It has been reported previously that some clinical, pathologic, and molecular factors were associated with IBTR after BCS (4). Therefore, we conducted an univariate analysis to identify clinical, pathological, and molecular factors associated with IBTR, DMFS, and OS. There was no significant association between AH status and IBTR in the univariate analysis (Table 2). Similarly, other clinical and pathological features, including age, tumor histologic

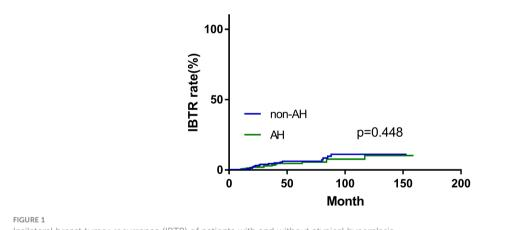

Ipsilateral breast tumor recurrence (IBTR) of patients with and without atypical hyperplasia.

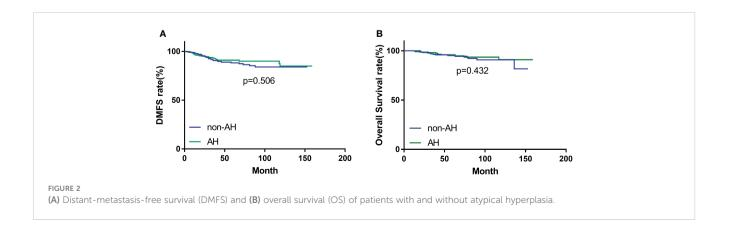

#### TABLE 2 Univariate analysis of factors predicting IBTR/DMFS/OS in patients undergoing BCS.

Characteristics	lpsilateral breast tumor recurrence Univariate		Distant-metastasis-free survival Univariate		Overall survival Univariate	
	Age (yr)		0.18		0.19	
≤40	1		1		1	
>40	0.63(0.32-1.25)		0.70(0.42-1.165)		1.55(0.68-3.53)	
Tumor histology		0.56		0.95		0.99
Invasive ductal carcinoma	1		1		1	
Other type of invasive carcinoma	0.705(0.215-2.31)		0.97(0.35-2.67)		0.99(0.23-4.19)	
Initial clinic T stage		0.68		0.31		0.98
cT1	1		1		1	
cT2	0.82(0.30-2.59)		1.23(0.48-3.14)		0.90(0.15-2.67)	
cT3-4	1.30(0.37-4.54)		1.90(0.68-5.31)		0.88(0.22-3.61)	
Initial nodal stage		0.12		0.178		0.24
cN0	1		1		1	
cN1	2.10(0.94-4.70)		1.29(0.77-2.23)		1.58(0.69-3.64)	
cN2-3	3.68(0.78-17.43)		2.73(0.93-7.80)		3.57(0.75-16.92)	
Receptor status		0.055		0.64		0.347
HR+/HER2-	1		1		1	
HR+/HER2+	1.56(0.59-4.07)		0.70(0.33-1.50)		0.16(0.022-1.22)	
HR-/HER2+	3.05(1.31-7.10)		0.70(0.30-1.67)		0.000(0.000)	
HR-/HER2-	0.92(0.30-2.79)		0.70(0.33-1.52)		0.75(0.28-1.97)	
ypT stage		0.78		0.774		0.44
ypT0	1		1		1	
ypT1	0.75(0.34-1.69)		1.23(0.62-2.42)		1.91(0.65-5.61)	
ypT2	0.79(0.30-1.13)		1.32(0.60-2.92)		1.31(0.35-4.89)	
ypNodal status		0.7		0.029		0.013
ypN0	1		1		1	
ypN1	0.89(0.41-1.94)		1.97(1.11-3.49)		2.86(1.14-7.18)	
ypN2-3	1.37(0.54-3.48)		2.237(1.10-4.55)		4.40(1.60-12.14)	
pCR		0.75		0.27		0.18
no	1		1		1	
yes	0.86(0.33-2.23)		0.64(0.29-1.41)		0.37(0.090-1.58)	
AH status		0.5		0.4		0.51
non-AH	1		1		1	
AH	0.79(0.40-1.58)		0.80(0.48-1.34)		0.78(0.37-1.65)	

OR, odds ratio; CI, confidence interval; pCR, pathologic complete response; AH, atypical hyperplasia; BCS, breast-conserving surgery; IBTR, ipsilateral breast tumor recurrence; DMFS, distantmetastasis-free survival; OS, overall survival. type, initial clinic T stage, initial nodal stage, receptor status, post-NAC pathological T stage, post-NAC pathological nodal status, or overall pCR rate, were not significantly associated with IBTR (Table 2). On univariate analysis, patients with negative lymph nodes had better DMFS, and OS (Table 2).

#### Discussion

In this study, we aimed to expand on our previous conclusions by examining the outcomes of patients who received NAC and BCS. Our findings suggest that AH at the margins does not lead to worse outcomes in terms of local ipsilateral breast recurrence-free survival, disease-free survival (DMFS), or overall survival (OS) in patients who underwent BCS after NAC. The observed rate of ipsilateral breast tumor recurrence (IBTR) was low (33/598, 5.5%).

Previous research from the Netherlands has shown higher rates of tumor-involved margins in patients treated with NAC and BCS compared to those treated with primary BCS (23% vs. 10%) (2). A prospective study led by Elisabeth and colleagues found that removing additional tissue from the cavity shave margins during breast conserving therapy can significantly reduce the rates of positive margins and re-excision in patients (17). Our study identified a lower re-excision rate (15.3%, 77/503) compared to that reported in the Netherlands research, which could potentially be attributed to the utilization of the cavity shave method for margin assessment in our study.

Moreover, previous research by Coopey et al. found that patients with AH and severe AH were equally likely to develop invasive cancer and ductal carcinoma in situ (DCIS) (16). Nizre et al. (18) conducted a significant survey to determine the current management of atypical ductal hyperplasia (ADH) among American Society of Breast Surgeons (ASBrS) members. The researchers revealed that 61% of the surgeons favored no further surgery, while 30% recommended selective re-excision. Interestingly, the level of training had an impact on the response tendencies towards no further surgery. For instance, among cancer center surgeons, 80% would recommend no further surgery, 20% would suggest selective re-excision, and none advocated routine reexcision when ADH involved the margin. However, there are no established criteria for determining which patients would benefit from a re-excision procedure. In our study, we found that HER2 overexpressing breast cancer patients with severe AH at the margins had a higher rate of ipsilateral breast recurrence compared to those without severe AH at the margins. We believe that the following factors may contribute to these results. The use of trastuzumab in HER2-positive breast cancer often results in a significant reduction in tumor size. However, 71% of cases exhibit a scattered pattern of regression (19). Additionally, the presence of severe atypical hyperplasia at the margin of HER2-positive breast cancer in the surrounding tissue may suggest the possible existence of discrete tumor cells located just beyond the edge. Failing to perform a sufficiently wide resection may result in residual tumor. Our findings suggest that HER2 overexpressing breast cancer patients with severe AH at the margins may benefit from re-excision of the affected margins.

While AH is known to contribute to a higher risk of breast cancer, the present study did not find it to confer a higher risk of ipsilateral breast tumor recurrence (IBTR). This could be due to several reasons. First, the conclusion that AH contributes to a higher risk of breast cancer was drawn from people with benign diseases and not from patients who have already suffered from breast cancer. Patients with breast cancer have significantly different tumor burden than those with only benign disease. For example, in a study by Holland et al., of the 282 patients with invasive cancers who underwent lumpectomy and got negative margins, 105 (37%) showed no other tumor foci in the residual breast, but other tumor foci were found in the remaining 177 breasts, of which 20% of tumor foci were present within 2 cm of the reference tumor in the residual breast (20). Therefore, a negative margin does not indicate the absence of residual cancer in the breast, but the residual tumor can be controlled by radiotherapy and adjuvant treatments such as endocrine therapy and targeted therapy. The risk of IBTR after breast-conserving therapy is about 0.5–2% per year (21, 22), with an increased risk during the first few years, and the median time to IBTR is 36 months (23). Additionally, results from NSABP B-18 suggested that patients downstaged after NAC for BCS may have a higher local recurrence rate (24). Recent reports with long-term follow-up have demonstrated that the absolute risk of developing breast cancer is in the range of 1-2% per year (7, 25). More recently, Menes and colleagues' research, which was large and contemporary, found that the 10-year cumulative risk of developing breast cancer in women with atypical ductal hyperplasia (ADH) is only 5.6% (26). Therefore, the risk of breast cancer due to AH is not higher than the risk of local recurrence associated with the possible residual tumor burden after BCS. Thus, it is not surprising that AH involved at the margin does not contribute to a higher risk of IBTR. Second, endocrine therapy can reduce IBTR. Data from the NSABP P-1 trial showed that tamoxifen administered for 5 years decreased the risk of invasive and non-invasive breast cancer by approximately 50% (27). In the present study, over 70% of the patients received endocrine therapy. We postulate that this result is partly attributable to the use of endocrine therapy. Third, the follow-up period of our study may not have been long enough to reveal the effectiveness of the difference between groups. Page et al. reported that the interval between ADH and ALH to breast cancer is 8.2 and 11.9 years (28), respectively, but the median follow-up period of our study was approximately 48 months, although the peak period for local recurrence is within three years (23).

However, our study has some limitations due to its retrospective design. The chemotherapy regimens used in our study varied among different subtypes of breast cancer, which may have influenced the relationship between NAC response and DFS/OS. Additionally, the number of patients enrolled in our study was limited. Future multi-centered studies with larger sample sizes and longer follow-up periods are needed to increase statistical power and provide a more definitive conclusion.

In summary, our study found no evidence of an increased risk of ipsilateral breast tumor recurrence (IBTR), distant metastasis, or mortality in patients with AH involving surgical margins who underwent BCS after NAC. Additionally, univariate analysis did not reveal any association between AH status and IBTR, distant metastasis-free survival (DMFS), or overall survival (OS). While further research is necessary to fully elucidate the relationship between AH status and IBTR in this patient population, our findings suggest that involvement of AH at the margins following NAC may be acceptable for appropriately selected patients with breast cancer. However, patients with HER2 overexpressing breast cancer and severe AH at the margins have a higher risk of ipsilateral breast cancer recurrence. Therefore, these patients may require further re-excision procedures to remove the affected margins and minimize the risk of recurrence.

# Data availability statement

The raw data supporting the conclusions of this article will be made available by the authors, without undue reservation.

## **Ethics statement**

The studies involving human participants were reviewed and approved by the Institutional Review Board (IRB) (SYSECKY-KS-2020-116) at Sun Yat-sen Memorial Hospital. Written informed consent for participation was not required for this study in accordance with the national legislation and the institutional requirements.

## Author contributions

Contributions: (I) Conception and design: JW, HD. (II) Administrative support: JL. (III) Provision of study materials or patients: AS, JZ. (IV) Collection and assembly of data: JZ, ZH, HB.

## References

1. Rastogi P, Anderson SJ, Bear HD, Geyer CE, Kahlenberg MS, Robidoux A, et al. Preoperative chemotherapy: updates of national surgical adjuvant breast and bowel project protocols b-18 and b-27. *J Clin Oncol* (2008) 26(5):778–85. doi: 10.1200/ JCO.2007.15.0235

2. Volders J, Haloua M, Krekel N, Negenborn V, Barbé E, Sietses C, et al. Neoadjuvant chemotherapy in breast-conserving surgery-consequences on margin status and excision volumes: a nationwide pathology study. *Eur J Surg Oncol (EJSO)* (2016) 42(7):986–93. doi: 10.1016/j.ejso.2016.02.252

3. Moran MS, Schnitt SJ, Giuliano AE, Harris JR, Khan SA, Horton J, et al. Society of surgical oncology–American society for radiation oncology consensus guideline on margins for breast-conserving surgery with whole-breast irradiation in stages I and II invasive breast cancer. *Int J Radiat Oncol Biol Phys* (2014) 88(3):553–64. doi: 10.1016/j.ijrobp.2013.11.012

4. Fragomeni SM, Sciallis A, Jeruss JS. Molecular subtypes and local-regional control of breast cancer. Surg Oncol Clin N Am (2018) 27(1):95–120. doi: 10.1016/j.soc.2017.08.005

5. Myers DJ, Walls AL. Atypical breast hyperplasia. In: *StatPearls*. Treasure Island (FL: StatPearls Publishing (2021).

6. Worsham MJ, Abrams J, Raju U, Kapke A, Lu M, Cheng J, et al. Breast cancer incidence in a cohort of women with benign breast disease from a multiethnic, primary health care population. *Breast J* (2007) 13(2):115–21. doi: 10.1111/j.1524-4741.2007.00388.x

7. Hartmann LC, Degnim AC, Santen RJ, Dupont WD, Ghosh K. Atypical hyperplasia of the breast-risk assessment and management options. *New Engl J Med* (2015) 372(1):78–89. doi: 10.1056/NEJMsr1407164

(V) Data analysis and interpretation: YY, JL. (VI) Manuscript writing: JW, HD. (VII) All authors reviewed the manuscript. All authors contributed to the article and approved the submitted version.

# Funding

This work was supported by grants from the Natural Science Foundation of China (Grant 81702615/H1622).

# Acknowledgments

The authors would like to thank Min Peng for her support of this research.

# **Conflict of interest**

The authors declare that the research was conducted in the absence of any commercial or financial relationships that could be construed as a potential conflict of interest.

# Publisher's note

All claims expressed in this article are solely those of the authors and do not necessarily represent those of their affiliated organizations, or those of the publisher, the editors and the reviewers. Any product that may be evaluated in this article, or claim that may be made by its manufacturer, is not guaranteed or endorsed by the publisher.

8. Fowble B, Hanlon A, Patchefsky A, Freedman G, Hoffman J, Sigurdson E, et al. The presence of proliferative breast disease with atypia does not significantly influence outcome in early-stage invasive breast cancer treated with conservative surgery and radiation. *Int J Radiat Oncol Biol Phys* (1998) 42(1):105–15. doi: 10.1016/S0360-3016 (98)00181-3

9. Goldstein NS, Lacerna M, Vicini F. Cancerization of lobules and atypical ductal hyperplasia adjacent to ductal carcinoma *in situ* of the breast: significance for breast-conserving therapy. *Am J Clin Pathol* (1998) 110(3):357–67. doi: 10.1093/ajcp/110.3.357

10. Arora S, Menes TS, Moung C, Nagi C, Bleiweiss I, Jaffer S. Atypical ductal hyperplasia at margin of breast biopsy-is re-excision indicated? *Ann Surg Oncol* (2008) 15(3):843–7. doi: 10.1245/s10434-007-9681-4

11. Lennington WJ, Jensen RA, Dalton LW, Page DL. Ductal carcinoma *in situ* of the breast. heterogeneity of individual lesions. *Cancer* (1994) 73(1):118–24. doi: 10.1002/1097-0142(19940101)73:1

12. Li S, Liu J, Yang Y, Zeng Y, Deng H, Jia H, et al. Impact of atypical hyperplasia at margins of breast-conserving surgery on the recurrence of breast cancer. *J Cancer Res Clin Oncol* (2014) 140(4):599–605. doi: 10.1007/s00432-014-1597-3

13. Hammond MEH, Hayes DF, Dowsett M, Allred DC, Hagerty KL, Badve S, et al. American Society of clinical Oncology/College of American pathologists guideline recommendations for immunohistochemical testing of estrogen and progesterone receptors in breast cancer (unabridged version). Arch Pathol Lab Med (2010) 134(7): e48–72. doi: 10.5858/134.7.e48

14. Chen K, Zeng Y, Jia H, Jia W, Yang H, Rao N, et al. Clinical outcomes of breastconserving surgery in patients using a modified method for cavity margin assessment. *Ann Surg Oncol* (2012) 19(11):3386–94. doi: 10.1245/s10434-012-2331-5 15. Page DL, Rogers LW. Combined histologic and cytologic criteria for the diagnosis of mammary atypical ductal hyperplasia. *Hum Pathol* (1992) 23(10):1095-7. doi: 10.1016/0046-8177(92)90026-Y

16. Coopey SB, Mazzola E, Buckley JM, Sharko J, Belli AK, Kim EM, et al. The role of chemoprevention in modifying the risk of breast cancer in women with atypical breast lesions. *Breast Cancer Res Treat* (2012) 136(3):627–33. doi: 10.1007/s10549-012-2318-8

17. Dupont E, Tsangaris T, Garcia-Cantu C, Howard-McNatt M, Chiba A, Berger AC, et al. Resection of cavity shave margins in stage 0-III breast cancer patients undergoing breast conserving surgery: a prospective multicenter randomized controlled trial. *Ann Surg* (2021) 273(5):876–81. doi: 10.1097/sla.00000000003449

18. Nizri E, Schneebaum S, Klausner JM, Menes TS. Current management practice of breast borderline lesions-need for further research and guidelines. *Am J Surg* (2012) 203(6):721–5. doi: 10.1016/j.amjsurg.2011.06.052

19. Pastorello RG, Laws A, Grossmith S, King C, McGrath M, Mittendorf EA, et al. Clinico-pathologic predictors of patterns of residual disease following neoadjuvant chemotherapy for breast cancer. *Modern Pathol* (2021) 34(5):875–82. doi: 10.1038/ s41379-020-00714-5

20. Holland R, Veling SH, Mravunac M, Hendriks JH. Histologic multifocality of tis, T1–2 breast carcinomas implications for clinical trials of breast-conserving surgery. *Cancer* (1985) 56(5):979–90. doi: 10.1002/1097-0142(19850901)56:5<979::AID-CNCR2820560502>3.0.CO;2-N

21. Recht A, Silen W, Schnitt SJ, Connolly JL, Gelman RS, Rose MA, et al. Timecourse of local recurrence following conservative surgery and radiotherapy for early stage breast cancer. *Int J Radiat Oncol Biol Phys* (1988) 15(2):255–61. doi: 10.1016/ S0360-3016(98)90002-5 22. Kurtz JM, Amalric R, Brandone H, Ayme Y, Jacquemier J, Pietra JC, et al. Local recurrence after breast-conserving surgery and radiotherapy. frequency, time course, and prognosis. *Cancer* (1989) 63(10):1912–7. doi: 10.1002/1097-0142 (19890515)63:10

23. DiPaola RS, Orel SG, Fowble BL. Ipsilateral breast tumor recurrence following conservative surgery and radiation therapy. *Oncol (Williston Park NY)* (1994) 8(12):59–68; discussion 71, 75.

24. Swisher SK, Vila J, Tucker SL, Bedrosian I, Shaitelman SF, Litton JK, et al. Locoregional control according to breast cancer subtype and response to neoadjuvant chemotherapy in breast cancer patients undergoing breast-conserving therapy. *Ann Surg Oncol* (2016) 23(3):749–56. doi: 10.1245/s10434-015-4921-5

25. Hartmann LC, Radisky DC, Frost MH, Santen RJ, Vierkant RA, Benetti LL, et al. Understanding the premalignant potential of atypical hyperplasia through its natural history: a longitudinal cohort study. *Cancer Prev Res* (2014) 7(2):211–7. doi: 10.1158/1940-6207.CAPR-13-0222

26. Menes TS, Kerlikowske K, Lange J, Jaffer S, Rosenberg R, Miglioretti DL. Subsequent breast cancer risk following diagnosis of atypical ductal hyperplasia on needle biopsy. *JAMA Oncol* (2017) 3(1):36–41. doi: 10.1001/jamaoncol.2016.3022

27. Fisher B, Costantino JP, Wickerham DL, Cecchini RS, Cronin WM, Robidoux A, et al. Tamoxifen for the prevention of breast cancer: current status of the national surgical adjuvant breast and bowel project p-1 study. *J Natl Cancer Institute* (2005) 97 (22):1652–62. doi: 10.1093/jnci/dji372

28. Page DL, Dupont WD, Rogers LW, Rados MS. Atypical hyperplastic lesions of the female breast. a long-term follow-up study. *Cancer* (1985) 55(11):2698–708. doi: 10.1002/1097-0142(19850601)55:11