Check for updates

OPEN ACCESS

EDITED BY Brian Van Tine, Washington University in St. Louis, United States

REVIEWED BY Erlinda Gordon, Cancer Center of Southern California, United States Gamal Eldein Fathy Abd-Ellatef Abd-Elrahman, National Research Centre, Egypt

*CORRESPONDENCE Neeta Somaiah Momaiah@mdanderson.org

SPECIALTY SECTION

This article was submitted to Cancer Molecular Targets and Therapeutics, a section of the journal Frontiers in Oncology

RECEIVED 16 September 2022 ACCEPTED 18 January 2023 PUBLISHED 09 February 2023

CITATION

Nassif EF, Joseph CP, Lazcano R, Joseph JT, Thirasastr P, Lazar AJ and Somaiah N (2023) Case report: Responses to the combination of gemcitabine with sirolimus in two patients with *TSC*-mutated sarcomas. *Front. Oncol.* 13:1046442. doi: 10.3389/fonc.2023.1046442

COPYRIGHT

© 2023 Nassif, Joseph, Lazcano, Joseph, Thirasastr, Lazar and Somaiah. This is an open-access article distributed under the terms of the Creative Commons Attribution License (CC BY). The use, distribution or reproduction in other forums is permitted, provided the original author(s) and the copyright owner(s) are credited and that the original publication in this journal is cited, in accordance with accepted academic practice. No use, distribution or reproduction is permitted which does not comply with these terms.

Case report: Responses to the combination of gemcitabine with sirolimus in two patients with *TSC*-mutated sarcomas

Elise F. Nassif¹, Cissimol P. Joseph², Rossana Lazcano³, Jocelyn T. Joseph², Prapassorn Thirasastr², Alexander J. Lazar^{3,4,5} and Neeta Somaiah^{2*}

¹Medical Oncology Department, Centre Léon Bérard, Lyon, France, ²Department of Sarcoma Medical Oncology, The University of Texas MD Anderson Cancer Center, Houston, TX, United States, ³Department of Translational Molecular Pathology, The University of Texas MD Anderson Cancer Center, Houston, TX, United States, ⁴Division of Pathology and Laboratory Medicine, The University of Texas, MD Anderson Cancer Center, Houston, TX, United States, ⁵Genomic Medicine, The University of Texas MD Anderson Cancer Center, Houston, TX, United States

TSC-mutated sarcomas are rare molecular and histologic types of sarcoma. Due to the presence of their specific oncogenic driver mutation, these sarcomas are particularly sensitive to mTOR inhibitors. Recently, *nab*-sirolimus, an albuminbound mTOR inhibitor, was approved by the Food and Drug Administration (FDA) for PEComas, which harbor a TSC mutation, and this drug remains the only FDAapproved systemic treatment for these tumors. We report on two cases of patients with *TSC*-mutated sarcomas who experienced significant responses to the combination of gemcitabine and sirolimus, after progression on prior gemcitabine-based chemotherapy and single agent mTOR inhibition with *nab*sirolimus. Preclinical and clinical data support rationale for a synergistic effect of the combination. This combination may represent a valid therapeutic option after failure of *nab*-sirolimus in these patients, with no standard-of-care treatment options.

KEYWORDS

sarcoma, TSC, mTOR - mammalian target of rapamycin, gemcitabine, PEComa, nab-sirolimus

1 Introduction

Loss-of-function (LOF) mutations and deletions in Tuberous Sclerosis Complex (*TSC*) genes result in high activation of the mammalian target of rapamycin (mTOR) pathway and thus, tumors harboring these genomic alterations are particularly sensitive to mTOR inhibitors (1). In the sarcoma field, TSC alterations are rare but found mostly Perivascular Epithelioid Cell Tumors, known as PEComas (2), with a subgroup of these tumors localized in the uterus (3, 4).

Malignant PEComas are ultra-rare sarcomas (5) with an incidence $\leq 1/1,000,000$ population every year. Due to the rarity of this disease, drug development is particularly challenging and unfortunately, conventional cytotoxic drugs have only modest activity on these tumors (6). Retrospective studies have consistently reported activity of single agent mTOR inhibitors in these sarcomas (7–9). Recently, the first prospective trial in this disease, the AMPECT study (10), demonstrated efficacy of *nab*-sirolimus, a novel and very potent mTOR inhibitor (11), in patients with advanced malignant PEComas, which led to the first Food and Drug Administration (FDA) approval in this disease in November 2021. In this landmark trial, the objective response rate was 39% and the median progression-

Gemcitabine is a commonly prescribed cytotoxic drug in the sarcoma field (12, 13). For malignant PEComas, retrospective data demonstrated that gemcitabine-based chemotherapy regimens have a 20% objective response rate and a median progression-free survival of 3.4 months (6).

free survival was 10.6 months. Although these results are

encouraging, there are currently no other approved systemic drug

for patients after progression on nab-sirolimus.

A phase 1 study across several cancer types demonstrated safety of the combination of sirolimus 5mg daily, an oral mTOR inhibitor, with gemcitabine 800mg/m^2 on days 1 and 8 (14). As part of this phase 1 study, *in vitro* and *in vivo* studies suggested that gemcitabine induces mTOR pathway hyperactivation, which was reversed by sirolimus.

We report on two cases of patients with *TSC*-mutated sarcomas who experienced significant and prolonged responses to the combination treatment of gemcitabine and sirolimus, after progression on gemcitabine-docetaxel and nab-sirolimus treatments.

Both patients provided informed consent for publication of their cases.

2 Case 1

A 52-year-old female with a past medical history of uterine fibroids resected in 2013, hyperglycemia, and hypertension, presented with pelvic pain and menorrhagia in January 2020, at which time a 4.4cm intrauterine mass was found on ultrasound. In February 2020, the patient underwent an exploratory laparotomy with total abdominal hysterectomy, radical pelvic dissection, bilateral salpingo-oophorectomy, and bilateral pelvic and para aortic lymph node dissection. Pathologic evaluation of the uterine mass revealed a large (>15cm) high-grade myxoid pleomorphic spindle and epithelioid sarcoma (Figure 1), positive metastatic lymph nodes, and tumor present at the resection margins. Post-operative computed tomography (CT) revealed bilateral pulmonary and mesenteric nodules, and a residual pelvic mass. She came to see us at this time.

Systemic treatment was initiated on April 1st, 2020 with gemcitabine 900mg/m² (day 1 and day 8) and docetaxel 75mg/m² (day 8) every 21 days, with initial treatment response in thoracic, mesenteric, and pelvic disease. After eleven cycles of this regimen (tolerated well with dose and schedule adjustments), disease progression was noted in December 2020. The systemic treatment was changed to doxorubicin (75mg/m²) and dacarbazine (750mg/m²)

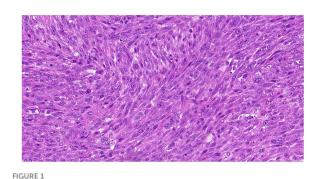

Representative Hematoxylin ϑ Eosin Slide of Outside Referral Biopsy from Patient 1. Sample collected in February 2020, pre-treatment, image is at 10X magnification.

every 21 days. There was a rapid disease progression on CT-imaging after three cycles with this treatment regimen.

At this time the molecular profiling of the tumor by targeted panel (in house next-generation sequencing) was available and revealed LOF mutations in *TSC2*, *TP53*, and *ATRX*, and a copy-number loss of *RB1*. The patient was subsequently offered targeted treatment for the oncogenic *TSC2* LOF mutation and participated in an early phase trial of *nab*-sirolimus 100mg/m² on day 1 and day 8 every 21 days, with initial response to treatment after two cycles, followed by disease progression after six cycles (NCT03817515). The treatment was overall well tolerated, with grade 1 neutropenia, grade 2 hypertriglyceridemia, and grade 1 maculo-papular rash. The patient was subsequently offered and participated in an early phase trial targeting the ATRX LOF mutation, through a combination of a PARP inhibitor and an ATR inhibitor. However, the patient experienced severe abdominal pain with marked abdominal disease progression requiring hospitalization after just one cycle of this therapy and was considering hospice.

Based on the prior disease response to gemcitabine and mTOR inhibition, the patient started a combination regimen of gemcitabine 800mg/m² on day 1 and day 8 with sirolimus 5mg daily every three weeks on September 29th, 2021. The patient experienced rapid symptom improvement and discontinued morphine two weeks after the start of treatment. CT-imaging after two cycles showed marked tumor regression. After eight cycles of treatment, the disease displayed mixed response, whereby some of the responding sites of disease remained stable while others started to display mild increase. The drug doses were increased on March 21st, 2022 to 900m/m² of gemcitabine and 7mg of sirolimus, subsequently dropped back to 5 mg due to toxicity and plasma drug levels. After ten cycles on this therapy, a left paracolic implant eroded into the descending colon, resulting in a fistula, and treatment had to be held since April 4th, 2022. Her performance status remains better than 8 months ago, before starting treatment (Figure 2).

3 Case 2

An 82-year-old female with a past medical history of breast cancer in 1999 and 2002, hypertension, and hypothyroidism presented in October 2020 with a left lower extremity mass following a fall. A

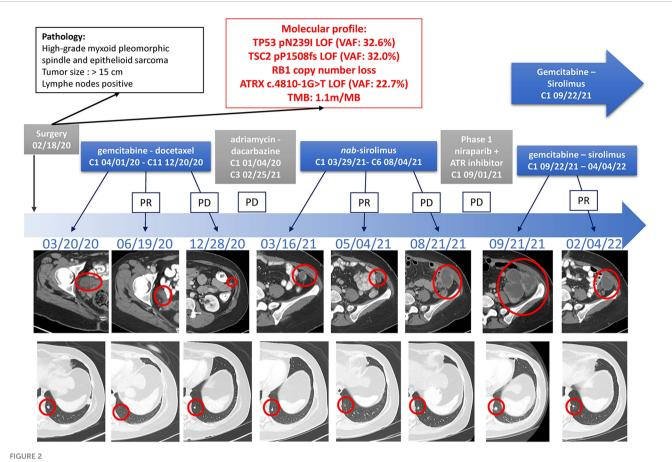

Timeline of Treatments of Patient 1. Treatment lines are displayed chronologically, with imaging assessments at baseline, at time of best response to treatment, and at time of end of treatment for each line of treatment. Initial pathology diagnostic and molecular profiles are displayed. IHC immunohistochemistry; LOF, loss-of-function; MSI, microsatellite instable; PD, Progressive Disease; PR, Partial Response; TMB, tumor mutational burden; VAF, variant allele fraction.

hematoma was suspected and thus, she underwent incomplete resection revealing a 5.5cm high-grade myxofibrosarcoma of the thigh with 23 mitosis in 10 high power field and 20% necrosis on December 4th, 2020 (Figure 3). The patient underwent repeat incomplete resection in January and March 2021 at an outside institution. CT-imaging revealed a pelvic mass, a left posterior thigh residual nodule, and bilateral sub-centimeter lung nodules, and the patient started a combination regimen of gemcitabine 675mg/m^2 (day 1 and day8) and docetaxel 75mg/m² (day 8) every 21 days on May 25th 2021, which was held after first cycle due to increasing rectal discomfort from the enlarging pelvic mass requiring a diverting colostomy. She presented to us after this.

The molecular profile by targeted gene panel (in-house nextgeneration sequencing) revealed LOF mutations in TSC1, TP53, and ATRX, and a copy-number loss of CDKN2A and CDKN2B. The patient was offered participation in the same nab-sirolimus trial as our first reported patient. After two cycles, CT-imaging showed a mild increase of the pelvic mass and residual left posterior thigh nodule (stable by RECIST 1.1), and treatment was continued for two more cycles after discussion with the patient and study coordinator. Unfortunately, CTimaging after these additional two cycles confirmed disease progression (by RECIST 1.1) and the patient discontinued nab-sirolimus. The tolerance of nab-sirolimus was marked by grade 3 neutropenia, grade 2 fatigue and pain, and grade 1 oral mucositis.

From November 11th to December 2nd, 2021, the pelvic mass and left thigh nodule were treated with radiation therapy of 45Gy. The patient subsequently participated in an early phase trial of a doxorubicin prodrug starting on January 6th, 2022. However, after two cycles on trial, there was marked increase in the previously noted sub-centimeter lung nodules with new lung metastases.

Due to the exceptional response of our first reported patient, the patient was offered treatment with a combination of gemcitabine 675mg/m² every 2 weeks with sirolimus 5mg daily. After two cycles of this combination regimen, CT-imaging displayed marked regression of lung nodules and treatment is ongoing. Toxicities noted on-treatment include grade 3 neutropenia and anemia, grade 2 fatigue, and grade 1 pelvic pain residual from radiation treatment (Figure 4).

4 Discussion

In our two similar cases of uterine TSC-mutated metastatic sarcomas, both patients had an exceptional response to the combination of gemcitabine with sirolimus, after failure of gemcitabine-docetaxel and of nab-sirolimus.

Both patients had similar molecular profiles with TSC LOF mutations, TP53 LOF mutations, ATRX LOF mutations, and cell-cycle

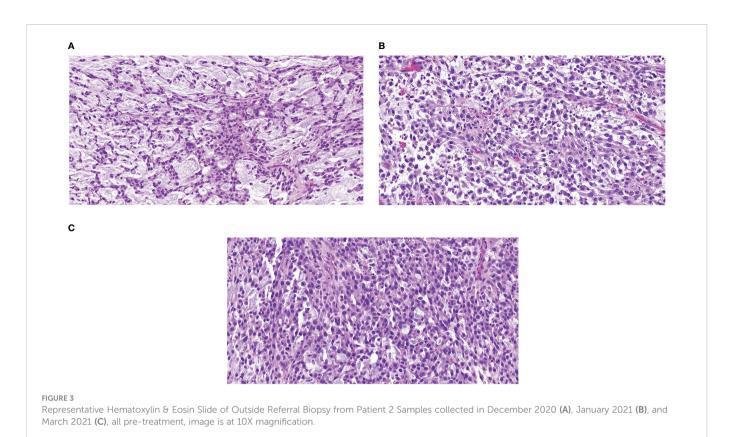

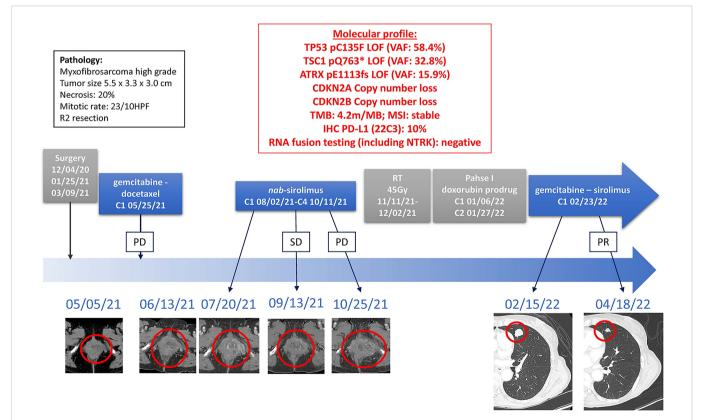

FIGURE 4

Timeline of Treatments of Patient 2. Treatment lines are displayed chronologically, with imaging assessments at baseline, at time of best response to treatment, and at time of end of treatment for each line of treatment. Initial pathology diagnostic and molecular profiles are displayed. *HPF, high power field; IHC, immunohistochemistry; LOF, loss-of-function; MSI, microsatellite instable; PD, Progressive Disease; PR, Partial Response; SD, Stable Disease; TMB, tumor mutational burden; VAF, variant allele fraction.*

pathway copy-number losses, which could be consistent with the diagnosis of uterine PEComas (4), although other sarcoma types have also been reported with these genomic profiles. Clinically, both patients experienced disease progression on gemcitabine-docetaxel combination and on nab-sirolimus, followed by an exceptional response to the combination of gemcitabine and sirolimus. However, our second patient, whose tumor harbored a TSC1 mutation, had no clinical benefit neither from gemcitabine-docetaxel nor from nab-sirolimus, whereas our first patient, whose tumor harbored a TSC2 mutation, had an initial response to both lines of treatment. In the AMPECT trial of nab-sirolimus, TSC2 LOF mutations were significantly associated with improved response to *nab*-sirolimus, but not *TSC1* LOF mutations (10), which may explain this discrepancy between the apparent sensitivity to gemcitabine-docetaxel and nab-sirolimus between our two patients. However, the combination of gemcitabine and sirolimus was effective even in our patient with a TSC1-mutated sarcoma.

Several pre-clinical models have shown a synergistic effect of combining mTOR inhibitors with gemcitabine (15–22). Mechanistically, gemcitabine has shown to induce hyperactivation of the AKT/PI3K/ mTOR pathway which is targeted and reversed by mTOR inhibitors (14, 18, 20). Clinically, the combination of gemcitabine with mTOR inhibitors has shown promising activity in prospective trials in osteosarcoma (23), in advanced soft-tissue sarcomas (24, 25), and other solid tumors (14, 26), without prior molecular screening for *TSC* mutations.

In TSC-mutated sarcomas, with no standard-of-care treatment after failure of *nab*-sirolimus, the combination of gemcitabine with sirolimus may be an effective treatment option, which warrants further investigation.

Data availability statement

The original contributions presented in the study are included in the article/supplementary material. Further inquiries can be directed to the corresponding author.

Ethics statement

Ethical review and approval was not required for the study on human participants in accordance with the local legislation and institutional requirements. The patients/participants provided their written informed consent to participate in this study. Written informed consent was

References

1. Lim SM, Park HS, Kim S, Kim S, Ali SM, Greenbowe JR, et al. Next-generation sequencing reveals somatic mutations that confer exceptional response to everolimus. *Oncotarget* (2016) 7(9):10547-56.

2. Agaram NP, Sung Y-S, Zhang L, Chen C-L, Chen H-W, Singer S, et al. Dichotomy of genetic abnormalities in PEComas with therapeutic implications. *Am J Surg Pathol* (2015) 39(6):813–25.

3. Chiang S, Vasudevaraja V, Serrano J, Stewart CJR, Oliva E, Momeni-Boroujeni A, et al. TSC2-mutant uterine sarcomas with JAZF1-SUZ12 fusions demonstrate hybrid features of endometrial stromal sarcoma and PEComa and are responsive to mTOR inhibition. *Modern Pathology.* (2021) 35(1):117–27.

4. Selenica P, Conlon N, Gonzalez C, Frosina D, Jungbluth AA, Beets-Tan RGH, et al. Genomic profiling aids classification of diagnostically challenging uterine mesenchymal tumors with myomelanocytic differentiation. *Am J Surg Pathol* (2021) 45(1):77–92.

obtained from the individual(s) for the publication of any potentially identifiable images or data included in this article.

Author contributions

EN: data curation, visualization, writing – original draft preparation, writing – review and editing. CJ: investigation, writing – review and editing. RL: visualization. JJ: writing – review and editing. PT: writing – review and editing. AL: visualization. NS: investigation, methodology, supervision, visualization, writing – original draft preparation, writing – review and editing. All authors contributed to the article and approved the submitted version.

Funding

EN declares research support from Fondation pour la Recherche Medicale and Fondation Nuovo-Soldati.

Acknowledgments

The authors wish to thank the patients and their families.

Conflict of interest

The authors declare that the research was conducted in the absence of any commercial or financial relationships that could be construed as a potential conflict of interest.

Publisher's note

All claims expressed in this article are solely those of the authors and do not necessarily represent those of their affiliated organizations, or those of the publisher, the editors and the reviewers. Any product that may be evaluated in this article, or claim that may be made by its manufacturer, is not guaranteed or endorsed by the publisher.

5. Stacchiotti S, Frezza AM, Blay JY, Baldini EH, Bonvalot S, Bovée JVMG, et al. Ultrarare sarcomas: A consensus paper from the connective tissue oncology society community of experts on the incidence threshold and the list of entities. *Cancer.* (2021) 127(16):2934–42.

6. Sanfilippo R, Jones RL, Blay J-Y, Le Cesne A, Provenzano S, Antoniou G, et al. Role of chemotherapy, VEGFR inhibitors, and mTOR inhibitors in advanced perivascular epithelioid cell tumors (PEComas). *Clin Cancer Res* (2019) 25(17):5295–300.

7. Wagner AJ, Malinowska-Kolodziej I, Morgan JA, Qin W, Fletcher CDM, Vena N, et al. Clinical activity of mTOR inhibition with sirolimus in malignant perivascular epithelioid cell tumors: Targeting the pathogenic activation of mTORC1 in tumors. *J Clin Oncol* (2010) 28(5):835–40.

8. Switaj T, Sobiborowicz A, Teterycz P, Klimczak A, Makula D, Wagrodzki M, et al. Efficacy of sirolimus treatment in PEComa-10 years of practice perspective. *J Clin Med* (2021) 10(16):3705.

9. Dickson MA, Schwartz GK, Antonescu CR, Kwiatkowski DJ, Malinowska IA. Extrarenal perivascular epithelioid cell tumors (PEComas) respond to mTOR inhibition: Clinical and molecular correlates. *Int J Cancer* (2013) 132(7):1711–7.

10. Wagner AJ, Ravi V, Riedel RF, Ganjoo K, Van Tine BA, Chugh R, et al. Nabsirolimus for patients with malignant perivascular epithelioid cell tumors. *J Clin Oncol* (2021) 39(33):3660–70.

11. Hou S, Schmid A, Desai N. Abstract 348: ABI-009 (nab-sirolimus) improves tumor accumulation and antitumor activity over oral mTOR inhibitors. *Exp Mol Ther* (2019), 348.

12. Švancárová L, Blay JY, Judson IR, van Hoesel QGCM, van Oosterom AT, le Cesne A, et al. Gemcitabine in advanced adult soft-tissue sarcomas. a phase II study of the EORTC soft tissue and bone sarcoma group. *Eur J Cancer.* (2002) 38(4):556–9.

13. Seddon B, Strauss SJ, Whelan J, Leahy M, Woll PJ, Cowie F, et al. Gemcitabine and docetaxel versus doxorubicin as first-line treatment in previously untreated advanced unresectable or metastatic soft-tissue sarcomas (GeDDiS): A randomised controlled phase 3 trial. *Lancet Oncol* (2017) 18(10):1397–410.

14. Martin-Liberal J, Gil-Martín M, Sáinz-Jaspeado M, Gonzalo N, Rigo R, Colom H, et al. Phase I study and preclinical efficacy evaluation of the mTOR inhibitor sirolimus plus gemcitabine in patients with advanced solid tumours. *Br J Cancer.* (2014) 111 (5):858–65.

15. Pinto-Leite R, Arantes-Rodrigues R, Ferreira R, Palmeira C, Colaço A, Moreira da Silva V, et al. Temsirolimus improves cytotoxic efficacy of cisplatin and gemcitabine against urinary bladder cancer cell lines. *Urologic Oncology: Semin Original Investigations*. (2014) 32(1):41.e11–22.

16. Tuncyurek P, Mayer JM, Klug F, Dillmann S, Henne-Bruns D, Keller F, et al. Everolimus and mycophenolate mofetil sensitize human pancreatic cancer cells to gemcitabine *in vitro*: A novel adjunct to standard chemotherapy? *Eur Surg Res* (2007) 39(6):380–7.

17. Peng T, Dou QP. Everolimus inhibits growth of gemcitabine-resistant pancreatic cancer cells *via* induction of caspase-dependent apoptosis and G2/M arrest. *J Cell Biochem* (2017) 118(9):2722–30.

18. Cui J, Guo Y, Wu H, Xiong J, Peng T. Everolimus regulates the activity of gemcitabine-resistant pancreatic cancer cells by targeting the warburg effect *via* PI3K/ AKT/mTOR signaling. *Mol Med* (2021) 27(1):38.

19. Bruns CJ, Koehl GE, Guba M, Yezhelyev M, Steinbauer M, Seeliger H, et al. Rapamycin-induced endothelial cell death and tumor vessel thrombosis potentiate cytotoxic therapy against pancreatic cancer. *Clin Cancer Res* (2004) 10(6):2109–19.

20. Okada T, Sawada T, Kubota K. Rapamycin enhances the anti-tumor effect of gemcitabine in pancreatic cancer cells. *Hepatogastroenterology* (2007) 54(79):2129-33.

21. Bobiński M, Okła K, Łuszczki J, Bednarek W, Wawruszak A, Moreno-Bueno G, et al. Gemcitabine and selected mTOR inhibitors in uterine sarcomas and carcinosarcoma cells- an isobolographic analysis. *Int J Med Sci* (2020) 17(18):2987–97.

22. Merimsky O, Gorzalczany Y, Sagi-Eisenberg R. Molecular impacts of rapamycin-based drug combinations: Combining rapamycin with gencitabine or imatinib mesylate (Gleevec) in a human leiomyosarcoma model. *Int J Oncol* (2007) 31(1):225–32.

23. Martin-Broto J, Redondo A, Valverde C, Vaz MA, Mora J, Garcia del Muro X, et al. Gemcitabine plus sirolimus for relapsed and progressing osteosarcoma patients after standard chemotherapy: A multicenter, single-arm phase II trial of Spanish group for research on sarcoma (GEIS). *Ann Oncol* (2017) 28(12):2994–9.

24. Martin-Liberal J, López-Pousa A, Martínez-Trufero J, Martín-Broto J, Cubedo R, Lavernia J, et al. Phase II study of gemcitabine plus sirolimus in previously treated patients with advanced soft-tissue sarcoma: A Spanish group for research on sarcomas (GEIS) study. *Targeted Oncol* (2017) 13(1):81–7.

25. Martin-Liberal J, Tirado OM, García del Muro X. Sirolimus plus gemcitabine: A new therapeutic combination for resistant sarcomas? *Expert Rev Anticancer Ther* (2015) 15(3):257–9.

26. Joka M, Boeck S, Zech CJ, Seufferlein T, Wichert Gv, Licht T, et al. Combination of antiangiogenic therapy using the mTOR-inhibitor everolimus and low-dose chemotherapy for locally advanced and/or metastatic pancreatic cancer. *Anti-Cancer Drugs* (2014) 25(9):1095–101.