



OPEN ACCESS

EDITED BY

Domenico Albano,
University of Brescia, Italy

REVIEWED BY

Natale Quartuccio,
ARNAS Ospedali Civico Di Cristina
Benfratelli, Italy
Luca Filippi,
Local Health Department of Latina,
Italy

*CORRESPONDENCE

Julia Sophie Onken
julia.onken@charite.de

[†]These authors share first authorship

SPECIALTY SECTION

This article was submitted to
Neuro-Oncology and
Neurosurgical Oncology,
a section of the journal
Frontiers in Oncology

RECEIVED 28 June 2022

ACCEPTED 25 July 2022

PUBLISHED 02 September 2022

CITATION

Truckenmueller P, Graef J, Scheel M,
Vajkoczy P, Capper D, Kaul D, Furth C,
Amthauer H, Brenner W and Onken JS
(2022) [⁶⁸Ga]Ga-PSMA PET/MRI,
histological PSMA expression and
preliminary experience with [¹⁷⁷Lu]Lu-
PSMA therapy in relapsing
high-grade glioma.
Front. Oncol. 12:980058.
doi: 10.3389/fonc.2022.980058

COPYRIGHT

© 2022 Truckenmueller, Graef, Scheel,
Vajkoczy, Capper, Kaul, Furth, Amthauer,
Brenner and Onken. This is an open-
access article distributed under the
terms of the [Creative Commons
Attribution License \(CC BY\)](https://creativecommons.org/licenses/by/4.0/). The use,
distribution or reproduction in other
forums is permitted, provided the
original author(s) and the copyright
owner(s) are credited and that the
original publication in this journal is
cited, in accordance with accepted
academic practice. No use,
distribution or reproduction is
permitted which does not comply with
these terms.

[⁶⁸Ga]Ga-PSMA PET/MRI, histological PSMA expression and preliminary experience with [¹⁷⁷Lu]Lu-PSMA therapy in relapsing high-grade glioma

Peter Truckenmueller^{1†}, Josefine Graef^{2†}, Michael Scheel³,
Peter Vajkoczy¹, David Capper^{4,5}, David Kaul^{5,6},
Christian Furth², Holger Amthauer², Winfried Brenner²
and Julia Sophie Onken^{1,5,7*}

¹Department of Neurosurgery, Berlin Institute of Health, Charité - Universitätsmedizin Berlin, Corporate Member of Freie Universität Berlin, Humboldt-Universität zu Berlin, Berlin, Germany,

²Department of Nuclear Medicine, Berlin Institute of Health, Charité - Universitätsmedizin Berlin, Corporate Member of Freie Universität Berlin, Humboldt-Universität zu Berlin, Berlin, Germany,

³Department of Neuroradiology, Berlin Institute of Health, Charité - Universitätsmedizin Berlin, Corporate Member of Freie Universität Berlin, Humboldt-Universität zu Berlin, Berlin, Germany,

⁴Department of Neuropathology, Charité - Universitätsmedizin Berlin, Freie Universität Berlin, Humboldt-Universität zu Berlin, Berlin, Germany, ⁵German Cancer Consortium (DKTK), Partner Site Berlin, German Cancer Research Center (DKFZ), Heidelberg, Germany, ⁶Department of Radiation Oncology, Berlin Institute of Health, Charité - Universitätsmedizin Berlin, Freie Universität Berlin, Humboldt-Universität zu Berlin, Berlin, Germany, ⁷Berlin Institute of Health at Charité - Universitätsmedizin Berlin, Berlin, Germany

Purpose: High-grade gliomas (HGG) are still associated with a dismal prognosis. Prostate specific membrane antigen (PSMA) is discussed as a theranostic target for PSMA-directed radioligand therapy ([¹⁷⁷Lu]Lu-PSMA RLT). Here, we report on the correlation of [⁶⁸Ga]Ga-PSMA uptake with histological PSMA expression and on our preliminary experience with [¹⁷⁷Lu]Lu-PSMA RLT in relapsing HGG.

Methods: Patients with relapsing HGG underwent [⁶⁸Ga]Ga-PSMA PET/MRI to evaluate eligibility for an individualized treatment approach with [¹⁷⁷Lu]Lu-PSMA. Standard uptake values (SUV) for tumor and liver and respective tumor-to-background ratios (compared to the liver) (TBR) on [⁶⁸Ga]Ga-PSMA PET/MRI were assessed. Eligibility criteria for [¹⁷⁷Lu]Lu-PSMA therapy were exhaustion of all standard treatment options available and TBR_{max}>1.0. In 11 samples, immunohistochemical PSMA expression was determined, quantified using the H-score and correlated with uptake on [⁶⁸Ga]Ga-PSMA PET/MRI.

Results: We included 20 patients with a median age of 53 years (IQR 42-57). The median SUV on [⁶⁸Ga]Ga-PSMA PET/MRI was 4.5 (3.7-6.2) for SUV_{max} and 1.4 (1.1-1.7) for SUV_{mean}. The respective TBR was maximum 0.6 (0.4-0.8) and mean 0.3 (0.2-0.4). High TBR_{max} correlated with increased endothelial PSMA expression [H-score of 65 (62.5-77.5)]. Three patients (15%) presented a

$TBR_{max} > 1.0$ and qualified for [^{177}Lu]Lu-PSMA RLT. No treatment related toxicity was observed.

Conclusion: Only a minority of patients with relapsing HGG qualified for [^{177}Lu]Lu-PSMA RLT. Our data demonstrates that PSMA expression in the neo-vasculature corresponds to PSMA uptake on [^{68}Ga]Ga-PSMA PET/MRI and might be used as a screening tool for patient selection. Future prospective studies need to focus the debate on TBR_{max} thresholds as inclusion criteria for PSMA RLT.

KEYWORDS

IHC PSMA expression, relapsing malignant glioma, [^{177}Lu]Lu-PSMA therapy, [^{68}Ga]Ga-PSMA PET/MRI, individualized treatment

Introduction

High-grade gliomas (HGG) are highly invasive and rapidly growing primary brain tumors and account for 81% of all malignant CNS tumors (1). Glioblastoma is the most common and aggressive form and still associated with a sustained morbidity and dismal prognosis, with a median survival time of less than two years (2, 3). However, despite tremendous efforts to identify and develop innovative therapeutic approaches, surgery followed by radiotherapy with concomitant and adjuvant *Temozolomide* (TMZ) still remains the standard of care (2–4). In relapsing HGG, no substantial therapeutic advances could be achieved either. Salvage options are limited to further resection, reirradiation and systemic therapies like *Lomustine* that have failed to show durable effects (5). Within recent years, there is an increasing interest in exploring theranostic targets in HGG which may serve not only as diagnostics but also as targets of radioligand therapy (RLT). Multiple studies demonstrated that PSMA is expressed in the tumor-associated neo-vasculature of HGG and might interact with different pathways promoting angiogenesis (6–10). In prostate cancer, there is a strong correlation between PSMA expression and PSMA tracer uptake on PET imaging. For HGG, data from smaller case series (1–30 patients) support the use of [^{68}Ga]Ga-HBED-CC-PSMA or [^{68}Ga]Ga PSMA-11 PET for noninvasive assessment of PSMA expression for diagnosis and disease monitoring (11–16). However, no analysis of the correlation between immunohistological PSMA expression and tracer uptake on PET/CT or PET/MRI has been published yet for HGG.

The role of salvage PSMA RLT has been evaluated in multiple retrospective observational studies in metastatic prostate cancer. Previously published trials on PSMA RLT, including a phase III clinical trial, have confirmed promising response rates and low toxicity in patients with PSMA-positive metastatic castration-resistant prostate cancer, especially when

added to the standard care (17–20). In the context of HGG, only two published case reports exist to date describing the first experience with PSMA RLT in relapsing glioblastoma (21, 22). In the current study, we analyzed [^{68}Ga]Ga-PSMA PET/MRI results of a cohort 20 HGG patients and correlated PET/MRI findings with immunohistochemical PSMA expression. Further, we report our preliminary experience with [^{177}Lu]Lu-PSMA salvage therapy in three cases with relapsing HGG.

Materials and methods

Patient cohort and clinical data assessment

In this mono-institutional, retrospective cohort study, patients with relapsing HGG underwent [^{68}Ga]Ga-PSMA PET/MRI to evaluate eligibility for an individualized treatment approach with [^{177}Lu]Lu-PSMA from 05/2021 to 02/2022. Data on patients' medical history and previous therapies were collected and immunohistological expression of PSMA was assessed in a subset of patients with sufficient tumor tissue available for further analysis. The following clinical and pathological information was collected: WHO diagnosis including isocitrate dehydrogenase (IDH) status and O(6)-methylguanine-DNA methyltransferase (MGMT) promoter status, age at diagnosis, gender, number and kinds of previous therapies and number of recurrences.

[^{68}Ga]Ga-PSMA PET/MRI and [^{177}Lu]Lu-PSMA therapy

[^{68}Ga]Ga-PSMA PET/MRI scans were performed using a Siemens Biograph mMR (VE11P; Siemens Healthcare GmbH,

Erlangen, Germany). PET data were acquired after injection of median 177 (170.5 – 185) Megabecquerel (MBq) [⁶⁸Ga]Ga-PSMA and a tracer uptake time of 68 (60.0 – 87.5) minutes. The PET scan was acquired in each scan with a single bed position covering first the whole skull and afterwards the liver (3D list mode acquisition). The ultrashort echo-time sequence (UTE) was used for attenuation and scatter correction in MRI of the head. For the MRI of the liver, we used MR based attenuation correction (MRAC) including a CAIPIRINHA-accelerated T1-weighted DIXON 3D-VIBE sequence. Both sequences were provided by Siemens Healthcare (Siemens Healthcare GmbH, Erlangen, Germany). We used the ordered-subset expectation maximization (OSEM; 3 iterations, 21 subsets; head: voxel matrix 344 x 344 x 127; voxel spacing 1.0 x 1.0 x 2.0 mm; liver: voxel matrix 172 x 172 x 127; voxel spacing 4.2 x 4.2 x 2.0 mm) for reconstruction of PET raw data. MRI sequences of the head included, among individually adjusted sequences, T2 weighted turbo spin echo (TSE), diffusion weighted imaging (DWI), apparent diffusion coefficient (ADC) sequence and post contrast 3D magnetization prepared for rapid acquisition with gradient echo (MPRAGE). ADC values of the tumors were determined using a region of interest (ROI) of five millimeters. Diffusion restrictions in the DWI within the tumors were analyzed and dichotomized into whether a diffusion restriction was present or not present. Standard uptake value (SUV) was measured in the tumor lesion and the liver. The analysis of maximum and mean SUV (SUV_{max}/SUV_{mean}) was performed with ROVER (v2.1.12, ABX GmbH, Radeberg, Germany) using the attenuation corrected (AC) PET data. Background ROI of the liver were drawn manually. To determine the tumor ROI, we used an automatic threshold-based ROI definition by setting the SUV_{mean} of the superior sagittal sinus as lower cut-off without upper limitation. In case of spatial spread tumor manifestations, multilocal tumor ROIs were defined separately and were combined afterwards. Visual control of physiological tracer uptake within the tumor ROI was performed and incorrect background uptakes were excluded manually when necessary. The maximum and mean tumor-to-background ratios (TBR) compared to the liver were evaluated for all patients as reported by Kunikowska et al. (21).

According to the standard treatment protocol in our clinic for patients with prostate cancer, the median treatment activity in patients who qualified for the [¹⁷⁷Lu]Lu-PSMA therapy was 6.03 (5.74 – 6.10) gigabecquerel (GBq). For each treatment cycle patients received a dosimetry protocol (data not presented) including planar whole-body scintigrams 2 hours (h), 24 h and 48 h post injection (p.i.) and a single photon emission computed tomography/low-dose CT (SPECT/CT) of the head, thorax, abdomen and pelvis was performed 48 h p.i.

Immunohistochemical procedures

Immunohistochemical staining was performed on a Benchmark XT autostainer (Ventana Medical Systems,

Tuscon, AZ, USA) with standard antigen retrieval methods (CC1 buffer, pH8.0, Ventana Medical Systems, Tuscon, AZ, USA) using 4- μ m-thick FFPE tissue sections. The following primary antibody was used: mouse monoclonal anti-PSMA (1:50, NCL-L-PSMA, clone 1D6, Leica Biosystems). The iVIEW DAB Detection Kit (Ventana Medical Systems, Tuscon, AZ, USA) was used according to the manufacturer's instructions. Sections were counterstained with hematoxylin, dehydrated in graded alcohol and xylene, mounted and coverslipped. IHC stained sections were evaluated by an experienced neuropathologist (DC). The extent of PSMA immunoreactivity of cytoplasm was evaluated using the semiquantitative H-score (23). In order to calculate the H-score, both the intensity of the PSMA staining graded as 0, 1, 2 or 3 corresponding to non-, weak, intermediate or strong staining and the percentage of positive cells with the respective staining grade were assessed. Calculation of the H score resulted in scores between 0 and 300, with 300 representing a strong staining grade of 100% of the cells (24, 25). The H-score was evaluated separately for tumor cells, endothelial cells, periendothelial cells (cells belonging to the vascular structures besides endothelial cells) and other cells within the tumor area (mostly inflammatory cells and reactive cells).

Ethical statement

This study was conducted according to the ethical principles of medical research involving human subjects according to the Declaration of Helsinki. The clinical data were assessed and anonymized for patients' confidentiality. Ethical approval (EA4/060/22) was granted by the institutional ethics board of the Charité Ethics Committee.

Statistical analysis

Data were expressed as median and interquartile ranges (IQR). Statistical significance was measured using unpaired, two-tailed Student's *t*-Test, assuming both populations having the same standard deviation. Significance level was set at $\alpha = 0.05$ (95% confidence intervals). A multivariable linear regression model was used to analyze the relationship between the PSMA uptake using the SUV_{max} of the tumor, the immunohistological PSMA expression in the endothelium using the H-score and the ADC value of the [⁶⁸Ga]Ga-PSMA PET/MRI. A multivariable logistic regression analysis was used to predict a potential relationship between the presence of a diffusion restriction in the DWI (dichotomized into diffusion restriction present or not present), the PSMA uptake using the SUV_{max} of the tumor and the immunohistological PSMA expression in the endothelium using the H-score. Quantitative and qualitative statistical analysis was performed using SPSS (Version 25, IBM Corporation, USA)

and GraphPad Prism (Version 9, GraphPad Software Inc, USA). The graphs were created using GraphPad Prism (Version 9, GraphPad Software Inc, USA).

Results

Patient characteristics

We included 20 patients who underwent a [⁶⁸Ga]Ga-PSMA PET/MRI with a median age of 53 (42-57) years and a female to male ratio of 1:3. Seventeen patients (85%) were diagnosed with an IDH wildtype glioblastoma multiforme (GBM), WHO grade 4, one patient showed an IDH mutant Astrocytoma, two patients suffered from a WHO grade 4 and two patients from an IDH mutant Astrocytoma WHO grade 3. Twelve patients (60%) showed hypermethylation of the MGMT promoter (Table 1). Of the 20 patients, two patients (10%) underwent one, seven patients (35%) underwent two, two patients (10%) underwent three, five patients (25%) underwent four and four patients (20%) underwent five previous therapies before the [⁶⁸Ga]Ga-PSMA PET/MRI was conducted. The median number of recurrences prior to the [⁶⁸Ga]Ga-PSMA PET/MRI was 3 (2-3) with 2 (1-2) reoperations (Table 1).

Semiquantitative data from [⁶⁸Ga]Ga-PSMA PET/MRI

The maximum standard uptake value (SUV_{max}) of the tumor was 4.48 (3.73 – 6.20) and the median of SUV_{mean} was

1.43 (1.13 – 1.67). The median uptake values in the background liver were SUV_{max} 8.05 (IQR 6.53 – 10.40) and SUV_{mean} 4.25 (3.53 – 6.50). For the treatment decision the respective ratios of tumor-to-liver were evaluated as follows, TBR_{max} 0.57 (0.36 – 0.80) and median TBR_{mean} 0.32 (0.23 – 0.42). Three patients presented a maximum TBR > 1.00 (1.35; 1.06; 1.03). In those patients, the SUV_{max} was 8.65, 7.97 and 6.39 in the tumor and 6.40, 7.50 and 6.20 in the liver, respectively. The median SUV_{max} was 8.0 (6.4-8.3) in the tumor and 6.4 (6.2-7.0) in the liver (Table 2).

The overall median value of the tumor in the ADC sequence was 1309 (925-1644). The median tumor ADC value of the patients not eligible for the [¹⁷⁷Lu]Lu-PSMA RLT was 1358 (1008-1633) and 922 (856-1433) for the three patients who underwent the [¹⁷⁷Lu]Lu-PSMA RLT (*p* = 0.72). Five of the 17 patients (29.4%) who did not qualify for the [¹⁷⁷Lu]Lu-PSMA RLT and 1/3 patients (33.3%) who qualified for the [¹⁷⁷Lu]Lu-PSMA RLT showed a diffusion restriction of the tumor in the DWI (*p* = 0.89). A multivariable linear regression analysis found no relationship of the ADC value of the [⁶⁸Ga]Ga-PSMA PET/MRI with the SUV_{max} of the tumor (*p* = 0.50; *t* = 0.70; *F* = 0.50) or with the H-score of the immunohistochemical endothelial PSMA expression (*p* = 0.67; *t* = 0.45; *F* = 0.20), with an R² of 0.06. Further, logistic regression did not show a relationship between the presence of a diffusion restriction within the tumor in the DWI (dichotomized into diffusion restriction present or not present) and the PSMA uptake using the SUV_{max} of the tumor (odd's ratio 0.93; 95% CI 0.45-1.84) or the H-score of the immunohistochemical endothelial PSMA expression (odd's ratio 1.01; 95% CI 0.96-1.06).

TABLE 1 Demographics and clinical characteristics.

Patients	Overall	20 (100%)
Age at diagnosis	Median (IQR)	53 (42-57)
Sex	Female	5 (25%)
	Male	15 (75%)
Diagnosis/WHO grade	Glioblastoma, IDH wildtype/4	17 (85%)
	Astrocytoma, IDH mutant/4	1 (5%)
	Astrocytoma, IDH mutant/3	2 (10%)
MGMT	Methylated	2 (10%)
	Unmethylated	12 (60%)
	Not specified	6 (30%)
First Line Surgery	Resection	19 (95%)
	Biopsy only	1 (5%)
Number of reoperations prior to [⁶⁸ Ga]Ga-PSMA PET/MRI	0	1 (5%)
	1	9 (45%)
	2	7 (35%)
	3	3 (15%)
Number of recurrences prior to [⁶⁸ Ga]Ga-PSMA PET/MRI	1	3 (15%)
	2	4 (20%)
	3	8 (40%)
	4	4 (20%)
	> 4	1 (5%)

IDH, Isocitrate dehydrogenase; MGMT, O(6)-methylguanine-DNA methyltransferase.

TABLE 2 SUV and TBR in [⁶⁸Ga]Ga-PSMA PET/MRI.

	Overall	[¹⁷⁷ Lu]Lu-therapy		p-value
		Not eligible	Eligible	
Patients	20 (100%)	17 (85%)	3 (15%)	
Tumor size in cm ³				
Contrast enhancement	20.9 (10.9-44.5)	16.4 (9.5-32.9)	49.1 (30.9-54.6)	0.19
FLAIR	122.4 (69.8-154.5)	120.5 (74.2-150.6)	144.7 (100.6-188.7)	0.62
Tumor SUV _{mean}	1.4 (1.1-1.7)	1.4 (1.1-1.6)	1.7 (1.5-1.9)	0.11
Tumor SUV _{max}	4.5 (3.7-6.2)	4.3 (3.4-4.9)	8.0 (6.4-8.3)	0.00
Liver SUV _{mean}	4.3 (3.5-6.5)	4.5 (3.7-7.0)	3.6 (3.2-3.9)	0.15
Liver SUV _{max}	8.1 (6.5-10.4)	8.5 (7.0-10.8)	6.4 (6.2-7.0)	0.20
Tumor-to-liver ratio				
TBR _{mean}	0.3 (0.2-0.4)	0.3 (0.2-0.7)	0.5 (0.4-0.6)	0.01
TBR _{max}	0.6 (0.4-0.8)	0.5 (0.4-0.7)	1.1 (1.0-1.2)	0.00
Previous therapies	3 (2-4)	3 (2-4)	3 (2.5-3.5)	0.94

FLAIR, Fluid-attenuated inversion recovery; SUV, standard uptake values; TBR, tumor-to-background ratio.

Only a minor proportion of patients diagnosed with HGG qualifies for [¹⁷⁷Lu]Lu-PSMA RLT

A total of three patients with a maximum TBR of 1.35, 1.06 and 1.03 were subjected to [¹⁷⁷Lu]Lu-PSMA RLT. One patient was diagnosed with an IDH wildtype glioblastoma, WHO grade 4, one with an IDH mutant astrocytoma, WHO grade 4 and one IDH mutant astrocytoma, WHO grade 3. The RLT was the third-, fourth- and fifth-line therapy after new recurrence was revealed in the follow-up MRI. Each patient received two treatment cycles with a median activity dose of 6.03 GBq (5.74 – 6.10) according to the standard treatment protocol in our clinic for patients with prostate cancer. The time intervals between the two cycles were 10, 11 and 9 weeks. The follow-up period for the three patients undergoing the RLT were 10, 11 and 15 weeks after the first cycle. All three patients received end-of-life palliative care right after the second cycle of the RLT due to further clinical and neurological deterioration. No treatment related toxicity was noted. One patient presented with chronic thrombocytopenia associated with a pre-existing myelodysplastic syndrome (CTCAE v5.0°II). Due to the short follow up period (maximum 15 weeks), no efficacy data can be provided yet.

IHC PSMA staining and PSMA uptake on [⁶⁸Ga]Ga-PSMA PET/MRI

IHC PSMA expression was assessed in 11 patients (55%) (Table 3). Here, PSMA staining was predominantly found in endothelial cells of the tumor-associated neo-vasculature but not in periendothelial cells and less in tumor and other cells (Figure 1). Accordingly, the overall median PSMA expression in terms of the H-score was highest in endothelial cells with 50 (25-62.5) compared to 10 (5-30) in tumor cells, 10 (10-20) in non-tumor cells and 0 in periendothelial cells. In the three patients eligible for [¹⁷⁷Lu]Lu-PSMA therapy, PSMA staining exhibited a higher H-score of 65 (62.5-77.5) in endothelial cells compared to 30 (17.5-52.5) in the patients who were not eligible for [¹⁷⁷Lu]Lu-PSMA therapy ($p = 0.08$) and a linear regression analysis showed a trend for higher endothelial but not tumor cell PSMA expression in patients with increased [⁶⁸Ga]Ga-PSMA uptake (Figure 2). The higher H-scores seemed to be associated with increased PSMA uptake in the [⁶⁸Ga]Ga-PSMA PET/MRI. However, in patients with available immunohistological PSMA evaluation, the median time from tissue biopsy with PSMA staining to [⁶⁸Ga]Ga-PSMA PET/MRI was 12.6 (9.1-14.4) months. A swimmer plot showing the time interval between

TABLE 3 Immunohistochemical PSMA expression.

	Overall	[¹⁷⁷ Lu]Lu- therapy		p-value
		Not eligible	Eligible	
Patients, n (%)	20 (100%)	17 (85%)	3 (15%)	
PSMA IHC available, n (%)	11 (55%)	8 (47.1%)	3 (100%)	
H-score				
Endothelial cells	50 (25-62.5)	30 (17.5-52.5)	65 (62.5-77.5)	0.08
Periendothelial cells	0	0	0	>0.99
Tumor cells	10 (5-30)	7.5 (5-25)	20 (10-32.5)	0.73
Other non-tumor cells	10 (10-20)	10 (8.8-20)	20 (15-30)	0.35

IHC, immunohistochemistry; PSMA, prostate specific membrane antigen.

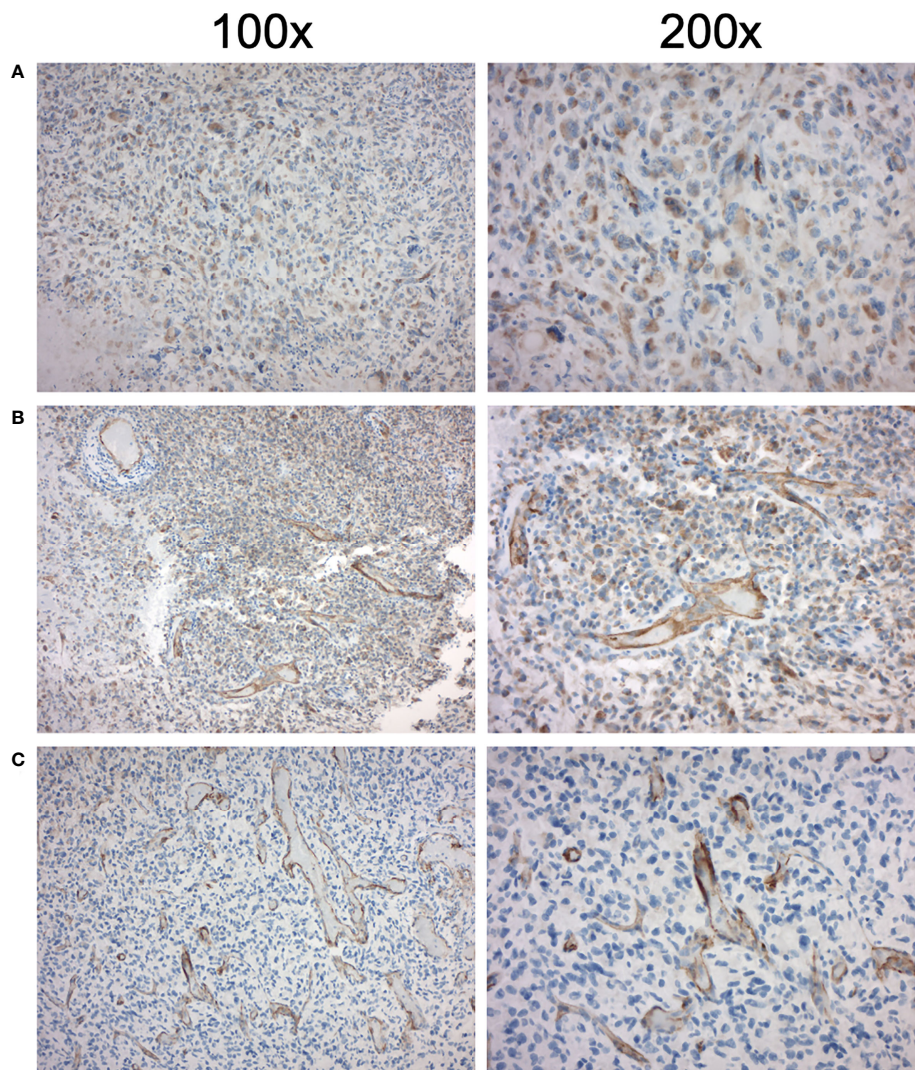

FIGURE 1

Immunohistochemical PSMA expression in high-grade glioma of three patients eligible for [¹⁷⁷Lu]Lu-PSMA therapy. Left column 100x magnification, right column 200x magnification. **(A)** First patient with increased endothelial PSMA expression with H-score 60 and TBR_{max} of 1.03 **(B)** Second patient with increased endothelial PSMA expression with H-score 65 and TBR_{max} of 1.06 **(C)** Third patient with increased endothelial PSMA expression with H-score 90 and TBR_{max} of 1.35.

the biopsy and the [⁶⁸Ga]Ga-PSMA PET/MRI in the context of previous therapies is presented in [Figure 3](#).

Illustrative case

In one case of a 59 year old patient with an IDH mutant and MGMT methylated GBM, tumor biopsy was performed 2 months prior to [⁶⁸Ga]Ga-PSMA PET/MRI. Biopsy trajectory is shown in [Figure 4](#) including the corresponding PSMA staining and [⁶⁸Ga]Ga-PSMA PET/MRI. Immunohistological staining exhibited a strong and primarily endothelial PSMA expression with an H-score of 90. The high IHC PSMA expression

correlated well with the increased PSMA uptake on [⁶⁸Ga]Ga-PSMA PET/MRI, showing a SUV_{max} of 7.6 and a TBR_{max} of 1.4. Due to the increased TBR_{max}, this patient was subjected to [¹⁷⁷Lu]Lu-PSMA RLT as an individual treatment approach and completed two treatment cycles.

Discussion

The three main novel findings of the current study are: i) that only a minor proportion of HGG patients qualifies for [¹⁷⁷Lu]Lu-PSMA RLT based on TBR_{max} of tumor and liver >1. ii) Our histological studies exhibited variable PSMA expression but

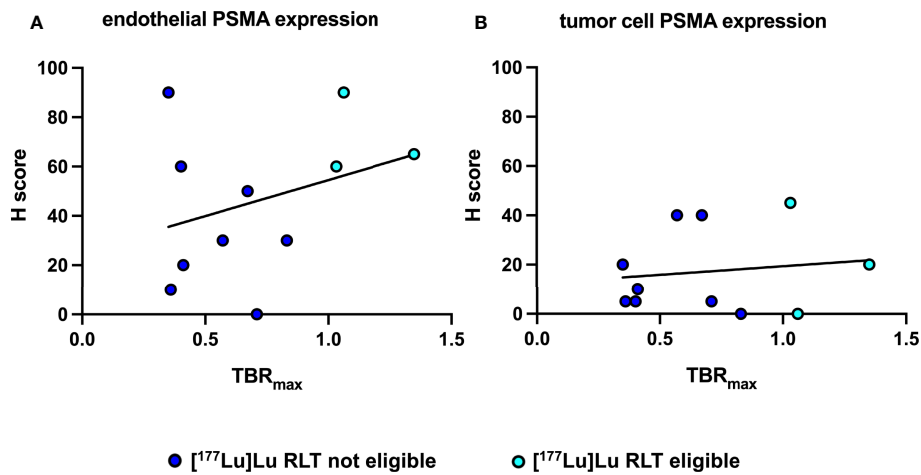

FIGURE 2
 Correlation and simple linear regression analysis of immunohistochemical PSMA expression and $[^{68}\text{Ga}]\text{Ga}$ -PSMA uptake of patients eligible and not eligible for $[^{177}\text{Lu}]\text{Lu}$ RLT. **(A)** Between endothelial PSMA expression and $[^{68}\text{Ga}]\text{Ga}$ -PSMA uptake, $f = 1.03$ and $p = 0.34$ **(B)** Between tumor cell PSMA expression and $[^{68}\text{Ga}]\text{Ga}$ -PSMA uptake, $f = 0.17$ and $p = 0.69$.

suggested a correlation of high PSMA expression in the tumor neovasculature in patients with increased PSMA uptake of the tumor on $[^{68}\text{Ga}]\text{Ga}$ -PSMA PET/MRI. iii) Future studies need to focus the debate on TBR_{max} thresholds as inclusion criteria for PSMA RLT and include patients at an earlier stage of their disease.

HGG are still associated with a dismal prognosis and especially in patients with recurrent gliomas, therapeutic options remain limited (2–4). In the recent years, immunohistological investigations demonstrated an increased histological PSMA expression in gliomas and further studies

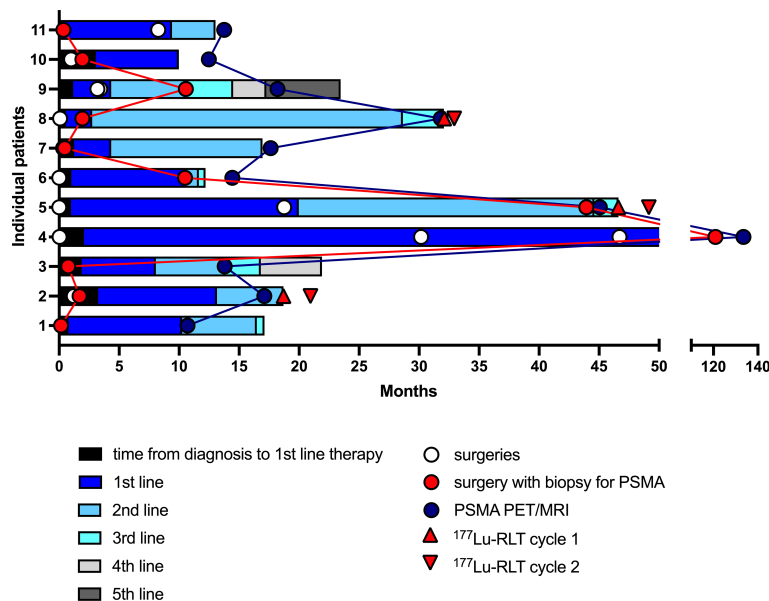

FIGURE 3
 Swimmer plot showing the time interval between the biopsy with immunohistological PSMA staining and the PSMA PET/MRI in the context of previous therapies and surgeries of the eleven patients with available histological PSMA staining. Each section of the stacked columns reflects the period from beginning a therapy until initiation of the next line therapy. PSMA, prostate specific membrane antigen; ^{177}Lu -RLT, $[^{177}\text{Lu}]\text{Lu}$ -PSMA RLT.

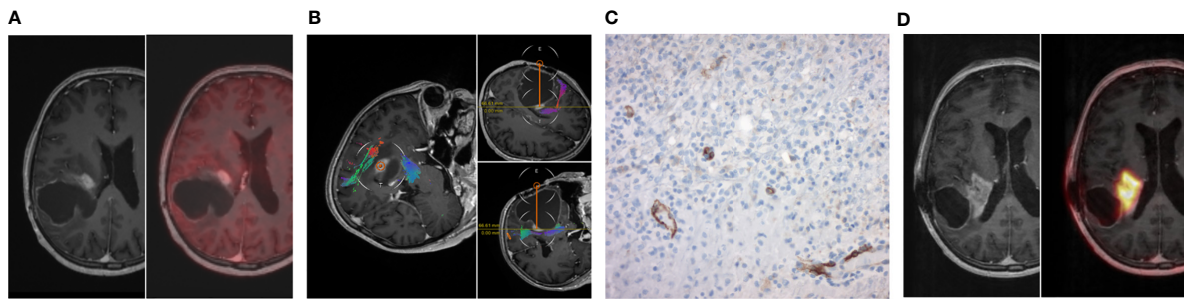

FIGURE 4

Illustrative case. (A) Preoperative MRI post contrast enhancement with standard [^{18}F]Fluoro-ethyl-tyrosine (FET) PET/MRI right before open biopsy. (B) In-line view of the open biopsy trajectory. (C) Corresponding PSMA staining of the open biopsy with predominant endothelial PSMA expression. (D) MRI post contrast enhancement with [^{68}Ga]Ga-PSMA PET/MRI only two months after the biopsy with maximum tumor-to-liver ratio of 1.35.

focused on radiolabeled PSMA ligands in the assessment of HGG (16). These findings do not only demonstrate the diagnostic value of radiolabeled PSMA ligands, but also suggest that radiolabeled PSMA PET/MRI might be used to identify patients with an increased PSMA uptake and who might benefit from a PSMA RLT. In line with the current literature, SUV and TBR in our study are significantly lower in HGG compared to prostate cancer (26). This may be due to the overall low PSMA expression in tumor cells, predominant expression of PSMA in the tumor neo-vasculature and the strong heterogeneity of these tumors. As a result, only a minority of recurrent HGG patients qualifies for [^{177}Lu]Lu-PSMA RLT when the TBR of tumor and liver are used as selection criteria (21, 27). Such high TBRs allow for optimal tumor irradiation without exceeding recommended thresholds for other organs with physiological PSMA expression such as liver, salivary and lacrimal glands, kidneys, spleen, intestines and urinary bladder (28, 29). Previously published trials on PSMA RLT, including a phase III clinical trial, have confirmed promising response rates and low toxicity in patients with PSMA-positive metastatic castration-resistant prostate cancer (17–20). In our study, only three patients qualified for the PSMA RLT and the post-treatment period was too short to reliably assess the incidence of toxic effects. However, the follow-up period after the first treatment cycle was 10–15 weeks and no relevant adverse effects could be noted. Our study demonstrates the feasibility of the [^{177}Lu]Lu-PSMA RLT in HGG patients and prospective studies are warranted to evaluate if [^{177}Lu]Lu-PSMA RLT can be a therapeutic option in HGG. However, these studies need to discuss lower TBR_{max} thresholds as inclusion criteria and should include patients at an earlier stage of their disease, in order to evaluate the treatment response and toxicity.

Regarding the toxicity, evolving technologies like targeted alpha therapy, will be of great interest in the future (30). Due to the preliminary endothelial PSMA expression in the neo-vasculature of the tumor, radiation might affect tumor cells

only in the immediate proximity to the vessels and the beta emitting radionuclide ^{177}Lu with a pathlength of 2 mm might cause relevant irradiation of the peritumoral brain parenchyma. Alpha emitters have a very short pathlength and might deliver systemic radiation selectively to cancer cells while minimizing systemic toxic effects (31).

Multiple studies have proven the predominantly vascular expression of PSMA in HGG (32, 33). With this study, we are the first to correlate PSMA expression patterns in HGG with PSMA uptake on [^{68}Ga]Ga-PSMA PET/MRI. By demonstrating stronger endothelial PSMA expression in patients with higher TBR on [^{68}Ga]Ga-PSMA PET/MRI, immunohistochemical PSMA staining might allow for a targeted selection of patients with a higher likelihood of increased uptake in the PSMA PET/MRI and who might benefit from a [^{177}Lu]Lu-PSMA RLT. However, the results must be interpreted with caution, since the time span between tumor biopsy and PET imaging in our study diverged widely and we report on a small number of patients with a heterogenous disease. Previous studies did not only demonstrate interindividual variability but also temporal changes of PSMA expression between initial diagnosis and recurrence (6, 34). Further, the heterogeneity of the tumor could also be a bias for a false-high or false-low PSMA staining depending on the localization of the biopsy. In order to establish a valid correlation between PSMA expression and PSMA uptake on [^{68}Ga]Ga-PSMA PET/MRI, diagnostics should be obtained in a timely manner before the tumor resection. To correct for sampling bias, biopsy location should be correlated topographically with a potential hot spot in the [^{68}Ga]Ga-PSMA PET/MRI in order to draw reliable conclusions.

Limitations

The retrospective design of our study is subject to several well-known limitations. First of all, we included all subsequent

patients with relapsing or progressive HGG who underwent a radiolabeled [^{68}Ga]Ga-PSMA PET/MRI. Therefore, we have a heterogeneous patient population regarding previous therapies and number of recurrences at the time of [^{68}Ga]Ga-PSMA PET/MRI. Second, the time span between tumor biopsy with immunohistological PSMA staining and the PET/MRI imaging in our study diverged, making it difficult to establish a direct correlation of IHC PSMA positivity and PSMA uptake on [^{68}Ga]Ga-PSMA PET/MRI. Lastly, only patients with very limited life expectancy due to progressive HGG received [^{177}Lu]Lu-PSMA RLT, which did not allow a clinical follow up beyond the 2nd cycle.

Conclusion

[^{177}Lu]Lu-PSMA therapy is a promising theranostic approach in the treatment of HGG, a tumor entity still associated with an unacceptably poor prognosis. The fact that only a minority of patients undergoing [^{68}Ga]Ga-PSMA PET/MRI were eligible for this therapy highlights the importance of reliable screening tools with clear thresholds. Prospective trials are needed to evaluate effectiveness and toxicity.

Data availability statement

The raw data supporting the conclusions of this article will be made available by the authors, without undue reservation.

Ethics statement

The studies involving human participants were reviewed and approved by Charité Ethics Committee. Written informed consent

for participation was not required for this study in accordance with the national legislation and the institutional requirements.

Author contributions

All authors contributed to the study conception and design. Material preparation, data collection and analysis were performed by PT, JSO, JG, MS and DC. The first draft of the manuscript was written by PT, JSO and JG and all authors commented on previous versions of the manuscript. All authors agree to be accountable for the content of the work.

Funding

The authors declare that no funds, grants, or other support were received during the preparation of this manuscript.

Conflict of interest

The authors declare that the research was conducted in the absence of any commercial or financial relationships that could be construed as a potential conflict of interest.

Publisher's note

All claims expressed in this article are solely those of the authors and do not necessarily represent those of their affiliated organizations, or those of the publisher, the editors and the reviewers. Any product that may be evaluated in this article, or claim that may be made by its manufacturer, is not guaranteed or endorsed by the publisher.

References

- Ostrom QT, Cioffi G, Gittleman H, Patil N, Waite K, Kruchko C, et al. CBTRUS statistical report: primary brain and other central nervous system tumors diagnosed in the united states in 2012–2016. *Neuro-Oncology* (2019) 21 (Supplement_5):v1–v100. doi: 10.1093/neuonc/noz150
- Hegi ME, Diserens A-C, Gorlia T, Hamou M-F, De Tribolet N, Weller M, et al. MGMT gene silencing and benefit from temozolomide in glioblastoma. *New Engl J Med* (2005) 352(10):997–1003. doi: 10.1056/NEJMoa043331
- Stupp R, Mason WP, Van Den Bent MJ, Weller M, Fisher B, Taphoorn MJ, et al. Radiotherapy plus concomitant and adjuvant temozolomide for glioblastoma. *New Engl J Med* (2005) 352(10):987–96. doi: 10.1056/NEJMoa043330
- Herrlinger U, Tzaridis T, Mack F, Steinbach JP, Schlegel U, Sabel M, et al. Lomustine-temozolomide combination therapy versus standard temozolomide therapy in patients with newly diagnosed glioblastoma with methylated MGMT promoter (CeTeG/NOA-09): A randomised, open-label, phase 3 trial. *Lancet* (2019) 393(10172):678–88. doi: 10.1016/S0140-6736(18)31791-4
- Wen PY, Weller M, Lee EQ, Alexander BM, Barnholtz-Sloan JS, Barthel FP, et al. Glioblastoma in adults: A society for neuro-oncology (SNO) and European society of neuro-oncology (EANO) consensus review on current management and future directions. *Neuro-oncology* (2020) 22(8):1073–113. doi: 10.1093/neuonc/noaa106
- Holzgreve A, Biczok A, Ruf VC, Liesche-Starnecker F, Steiger K, Kirchner MA, et al. PSMA expression in glioblastoma as a basis for theranostic approaches: a retrospective, correlational panel study including immunohistochemistry, clinical parameters and PET imaging. *Front Oncol* (2021) 11:861. doi: 10.3389/fonc.2021.646387
- Matsuda M, Ishikawa E, Yamamoto T, Hatano K, Joraku A, Iizumi Y, et al. Potential use of prostate specific membrane antigen (PSMA) for detecting the tumor neovasculation of brain tumors by PET imaging with ^{89}Zr -DF-IAB2M anti-PSMA minibody. *J Neuro-Oncol* (2018) 138(3):581–9. doi: 10.1007/s11060-018-2825-5
- Silver DA, Pellicer I, Fair WR, Heston W, Cordon-Cardo C. Prostate-specific membrane antigen expression in normal and malignant human tissues. *Clin Cancer Res* (1997) 3(1):81–5.
- Gao Y, Zheng H, Li L, Feng M, Chen X, Hao B, et al. Prostate-specific membrane antigen (PSMA) promotes angiogenesis of glioblastoma through interacting with ITGB4 and regulating NF- κ B signaling pathway. *Front Cell Dev Biol* (2021) 9:462. doi: 10.3389/fcell.2021.598377

10. Nomura N, Pastorino S, Jiang P, Lambert G, Crawford JR, Gymnopoulos M, et al. Prostate specific membrane antigen (PSMA) expression in primary gliomas and breast cancer brain metastases. *Cancer Cell Int* (2014) 14(1):1–9. doi: 10.1186/1475-2867-14-26
11. Kumar A, ArunRaj ST, Bhullar K, Hareesh K, Gupta S, Ballal S, et al. Ga-68 PSMA PET/CT in recurrent high-grade gliomas: Evaluating PSMA expression *in vivo*. *Neuroradiology* (2022), 64(5):969–979. doi: 10.1007/s00234-021-02828-2
12. Sasikumar A, Joy A, Pillai M, Nanabala R, Jayaprakash P, Madhavan J, et al. Diagnostic value of 68Ga PSMA-11 PET/CT imaging of brain tumors—preliminary analysis. *Clin Nucl Med* (2017) 42(1):e41–e8. doi: 10.1097/RLU.0000000000001451
13. Schwenck J, Tabatabai G, Skardelly M, Reischl G, Beschoner R, Pichler B, et al. *In vivo* visualization of prostate-specific membrane antigen in glioblastoma. *Eur J Nucl Med Mol Imag* (2015) 42(1):170. doi: 10.1007/s00259-014-2921-5
14. Sasikumar A, Kashyap R, Joy A, Patro KC, Bhattacharya P, Pilaka VKR, et al. Utility of 68Ga-PSMA-11 PET/CT in imaging of glioma—a pilot study. *Clin Nucl Med* (2018) 43(9):e304–e9. doi: 10.1097/RLU.0000000000002175
15. Verma P, Malhotra G, Goel A, Rakshit S, Chandak A, Chedda R, et al. Differential uptake of 68Ga-PSMA-HBED-CC (PSMA-11) in low-grade versus high-grade gliomas in treatment-naïve patients. *Clin Nucl Med* (2019) 44(5):e318–e22. doi: 10.1097/RLU.0000000000002520
16. Alongi P, Quartuccio N, Arnone A, Kokomani A, Allocca M, Nappi AG, et al. Brain PET/CT using prostate cancer radiopharmaceutical agents in the evaluation of gliomas. *Clin Trans Imag* (2020) 8(6):433–48. doi: 10.1007/s40336-020-00389-7
17. Kratochwil C, Fendler WP, Eiber M, Baum R, Bozkurt MF, Czernin J, et al. EANM procedure guidelines for radionuclide therapy with 177Lu-labelled PSMA-ligands (177Lu-PSMA-RLT). *Eur J Nucl Med Mol Imag* (2019) 46(12):2536–44. doi: 10.1007/s00259-019-04485-3
18. Hofman MS, Violet J, Hicks RJ, Ferdinandus J, Thang SP, Akhurst T, et al. [177Lu]-PSMA-617 radionuclide treatment in patients with metastatic castration-resistant prostate cancer (LuPSMA trial): A single-centre, single-arm, phase 2 study. *Lancet Oncol* (2018) 19(6):825–33. doi: 10.1016/S1470-2045(18)30198-0
19. Sartor O, De Bono J, Chi KN, Fizazi K, Herrmann K, Rahbar K, et al. Lutetium-177-PSMA-617 for metastatic castration-resistant prostate cancer. *New Engl J Med* (2021) 385(12):1091–103. doi: 10.1056/NEJMoa2107322
20. Hofman MS, Emmett L, Sandhu S, Irvani A, Joshua AM, Goh JC, et al. [177Lu] Lu-PSMA-617 versus cabazitaxel in patients with metastatic castration-resistant prostate cancer (TheraP): A randomised, open-label, phase 2 trial. *Lancet* (2021) 397(10276):797–804. doi: 10.1016/S0140-6736(21)00237-3
21. Kunikowska J, Charzyńska I, Kuliński R, Pawlak D, Maurin M, Królicki L. Tumor uptake in glioblastoma multiforme after IV injection of [177Lu] Lu-PSMA-617. *Eur J Nucl Med Mol Imag* (2020) 47(6):1605–6. doi: 10.1007/s00259-020-04715-z
22. Kumar A, Ballal S, Yadav MP, ArunRaj S, Hareesh K, Gupta S, et al. 177Lu-/68Ga-PSMA theranostics in recurrent glioblastoma multiforme: Proof of concept. *Clin Nucl Med* (2020) 45(12):e512–e3. doi: 10.1097/RLU.0000000000003142
23. Gill S, Peston D, Vonderhaar B, Shousha S. Expression of prolactin receptors in normal, benign, and malignant breast tissue: an immunohistological study. *J Clin Pathol* (2001) 54(12):956–60. doi: 10.1136/jcp.54.12.956
24. Detre S, Jotti GS, Dowsett M. A “quickscore” method for immunohistochemical semiquantitation: Validation for oestrogen receptor in breast carcinomas. *J Clin Pathol* (1995) 48(9):876–8. doi: 10.1136/jcp.48.9.876
25. Mazières J, Brugger W, Cappuzzo F, Middel P, Frosch A, Bara I, et al. Evaluation of EGFR protein expression by immunohistochemistry using h-score and the magnification rule: Re-analysis of the SATURN study. *Lung Cancer* (2013) 82(2):231–7. doi: 10.1016/j.lungcan.2013.07.016
26. Woythal N, Arsenic R, Kempkensteffen C, Miller K, Janssen J-C, Huang K, et al. Immunohistochemical validation of PSMA expression measured by 68Ga-PSMA PET/CT in primary prostate cancer. *J Nucl Med* (2018) 59(2):238–43. doi: 10.2967/jnumed.117.195172
27. Kunikowska J, Kuliński R, Muylle K, Koziara H, Królicki L. 68Ga-Prostate-Specific membrane antigen-11 PET/CT: A new imaging option for recurrent glioblastoma multiforme? *Clin Nucl Med* (2020) 45(1):11–8. doi: 10.1097/RLU.0000000000002806
28. Yadav MP, Ballal S, Tripathi M, Damle NA, Sahoo RK, Seth A, et al. Post-therapeutic dosimetry of 177Lu-DKFZ-PSMA-617 in the treatment of patients with metastatic castration-resistant prostate cancer. *Nucl Med Commun* (2017) 38(1):91–8. doi: 10.1097/MNM.0000000000000606
29. Delker A, Fendler WP, Kratochwil C, Brunegrab A, Gosewisch A, Gildehaus FJ, et al. Dosimetry for 177Lu-DKFZ-PSMA-617: A new radiopharmaceutical for the treatment of metastatic prostate cancer. *Eur J Nucl Med Mol Imag* (2016) 43(1):42–51. doi: 10.1007/s00259-015-3174-7
30. Haberkorn U, Giesel F, Morgenstern A, Kratochwil C. The future of radioligand therapy: α , β , or both? *J Nucl Med* (2017) 58(7):1017–8. doi: 10.2967/jnumed.117.190124
31. Brenner W, Strobel J, Prasad V. PSMA theranostics: Is the time ripe to pave the way to further tumor entities? *J Nucl Med* (2021) 62(9):1242–3. doi: 10.2967/jnumed.121.262737
32. Wernicke AG, Edgar MA, Lavi E, Liu H, Salerno P, Bander NH, et al. Prostate-specific membrane antigen as a potential novel vascular target for treatment of glioblastoma multiforme. *Arch Pathol Lab Med* (2011) 135(11):1486–9. doi: 10.5858/arpa.2010-0740-OA
33. Traub-Weidinger T, Poetsch N, Woehrer A, Klebermass E-M, Bachnik T, Preusser M, et al. PSMA expression in 122 treatment naive glioma patients related to tumor metabolism in 11C-methionine PET and survival. *J Personalized Med* (2021) 11(7):624. doi: 10.3390/jpm11070624
34. Saffar H, Noohi M, Tavangar SM, Saffar H, Azimi S. Expression of prostate-specific membrane antigen (PSMA) in brain glioma and its correlation with tumor grade. *Iranian J Pathol* (2018) 13(1):45. doi: 10.30699/ijp.13.1.45