



## OPEN ACCESS

EDITED AND REVIEWED BY  
Hailiang Tang,  
Fudan University, China

\*CORRESPONDENCE  
Albert H. Kim  
alberthkim@wustl.edu

SPECIALTY SECTION  
This article was submitted to  
Neuro-Oncology and  
Neurosurgical Oncology,  
a section of the journal  
Frontiers in Oncology

RECEIVED 24 November 2022  
ACCEPTED 28 November 2022  
PUBLISHED 13 December 2022

CITATION  
Patel B, Desai R, Pugazenthi S,  
Butt OH, Huang J and  
Kim AH (2022) Corrigendum:  
Identification and management  
of aggressive meningiomas.  
*Front. Oncol.* 12:1107271.  
doi: 10.3389/fonc.2022.1107271

COPYRIGHT  
© 2022 Patel, Desai, Pugazenthi, Butt,  
Huang and Kim. This is an open-access  
article distributed under the terms of  
the [Creative Commons Attribution  
License \(CC BY\)](https://creativecommons.org/licenses/by/4.0/). The use, distribution  
or reproduction in other forums is  
permitted, provided the original  
author(s) and the copyright owner(s)  
are credited and that the original  
publication in this journal is cited, in  
accordance with accepted academic  
practice. No use, distribution or  
reproduction is permitted which does  
not comply with these terms.

# Corrigendum: Identification and management of aggressive meningiomas

Bhuvic Patel<sup>1</sup>, Rupen Desai<sup>1</sup>, Sangami Pugazenthi<sup>1</sup>,  
Omar H. Butt<sup>2,3</sup>, Jiayi Huang<sup>3,4</sup> and Albert H. Kim<sup>1,3\*</sup>

<sup>1</sup>Department of Neurological Surgery, Washington University School of Medicine, St. Louis, MO, United States, <sup>2</sup>Department of Medicine, Division of Medical Oncology, Washington University School of Medicine, St. Louis, MO, United States, <sup>3</sup>The Brain Tumor Center, Siteman Cancer Center, Washington University School of Medicine, St. Louis, MO, United States, <sup>4</sup>Department of Radiation Oncology, Washington University School of Medicine, St. Louis, MO, United States

## KEYWORDS

meningioma, CNS tumors, chemotherapy, radiation therapy, immunotherapy, skull base surgery

## A Corrigendum on Identification and management of aggressive meningiomas

By Patel B, Desai R, Pugazenthi S, Butt OH, Huang J and Kim AH (2022) *Front. Oncol.* 12:851758. doi: 10.3389/fonc.2022.851758

## Error in Figure

In the published article, there was an error in [Figure 1](#). All locations in the figure that mention “TRAF4” are incorrect and should be changed to “TRAF7”. The corrected [Figure 1](#) and its caption (unchanged) appear below.

The authors apologize for this error and state that this does not change the scientific conclusions of the article in any way. The original article has been updated.



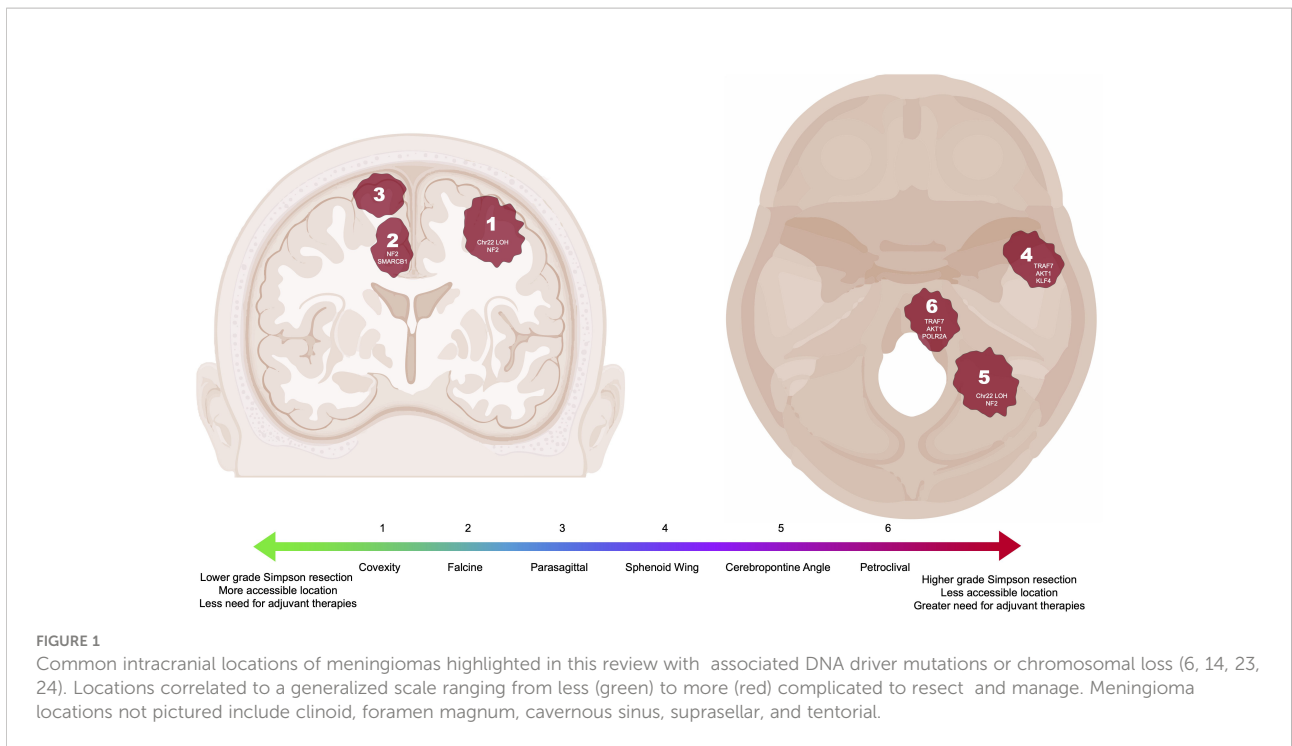

### Publisher’s note

All claims expressed in this article are solely those of the authors and do not necessarily represent those of their affiliated

organizations, or those of the publisher, the editors and the reviewers. Any product that may be evaluated in this article, or claim that may be made by its manufacturer, is not guaranteed or endorsed by the publisher.