

Corrigendum: Injecting Immunosuppressive M2 Macrophages Alleviates the Symptoms of Periodontitis in Mice

Yibin Miao^{1†}, Liuting He^{2†}, Xiaoyu Qi^{3†} and Xiaoping Lin^{1*}

1

OPEN ACCESS

Approved by:

Frontiers Editorial Office, Frontiers Media SA, Switzerland

*Correspondence:

Xiaoping Lin xiaoping_ba@126.com

[†]These authors have contributed equally to this work

Specialty section:

This article was submitted to Nanobiotechnology, a section of the journal Frontiers in Molecular Biosciences

> Received: 05 January 2022 Accepted: 06 January 2022 Published: 25 January 2022

Citation:

Miao Y, He L, Qi X and Lin X (2022)
Corrigendum: Injecting
Immunosuppressive M2 Macrophages
Alleviates the Symptoms of
Periodontitis in Mice.
Front. Mol. Biosci. 9:848875.
doi: 10.3389/fmolb.2022.848875

¹Department of Stomatology, Shengjing Hospital of China Medical University, Liaoning, China, ²Department of Stomatology, The First Affiliated Hospital of Shenzhen University, Shenzhen Second People's Hospital, Shenzhen, China, ³Shenyang Medical College, Shenyang, China

Keywords: M2 macrophages, IL-10, inflammation, periodontitis, regulatory T cells

A Corrigendum on

Injecting Immunosuppressive M2 Macrophages Alleviates the Symptoms of Periodontitis in Mice

by Miao, Y., He, L., Qi, X., and Lin, X. (2020). Front. Mol. Biosci. 7:603817. doi:10.3389/fmolb.2020. 603817.

In the original article, there was a mistake in "**Figure 4**" as published. "The middle picture in the 'cell injection group' is misplaced." The corrected "**Figure 4**" appears below.

The authors apologize for this error and state that this does not change the scientific conclusions of the article in any way. The original article has been updated.

Publisher's Note: All claims expressed in this article are solely those of the authors and do not necessarily represent those of their affiliated organizations, or those of the publisher, the editors and the reviewers. Any product that may be evaluated in this article, or claim that may be made by its manufacturer, is not guaranteed or endorsed by the publisher.

Copyright © 2022 Miao, He, Qi and Lin. This is an open-access article distributed under the terms of the Creative Commons Attribution License (CC BY). The use, distribution or reproduction in other forums is permitted, provided the original author(s) and the copyright owner(s) are credited and that the original publication in this journal is cited, in accordance with accepted academic practice. No use, distribution or reproduction is permitted which does not comply with these terms.

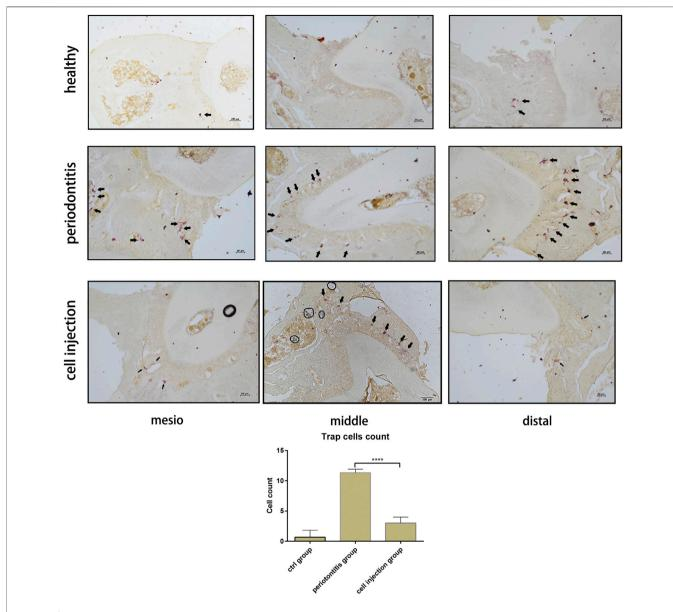

FIGURE 4 | Tartrate-resistant acid phosphatase (TRAP) staining of osteoclast in the periodontal ligament of the distal, middle, and mesial sites of the second molar. The cell counts of TRAP-positive cells are shown as means ± SD; the statistical significance was determined by P-value (***P<0.001).