



Case Report: Prolonged VV-ECMO (111 Days) Support in a Patient With Severe COVID-19

Zhiheng Xu[†], Yonghao Xu[†], Dongdong Liu[†], Xuesong Liu, Liang Zhou, Yongbo Huang, Yimin Li and Xiaoqing Liu^{*}

Department of Critical Care Medicine, State Key Laboratory of Respiratory Diseases, Guangzhou Institute of Respiratory Health, First Affiliated Hospital of Guangzhou Medical University, Guangzhou Medical University, Guangzhou, China

Venovenous extracorporeal membrane oxygenation (VV-ECMO) may be a lifesaving rescue therapy for patients with severe coronavirus disease 2019 (COVID-19). However, little is known regarding the efficacy of prolonged ECMO (duration longer than 14 days) in patients with COVID-19. In this case report, we report the successful use of prolonged W-ECMO (111 days) in a 61-year-old man with severe COVID-19. Given the high mortality rate of severe COVID-19, this case provided evidence for use of prolonged W-ECMO as supportive care in patients with severe COVID-19.

OPEN ACCESS

Edited by:

Xiaotong Hou, Capital Medical University, China

Reviewed by:

Shining Cai, Fudan University, China Jianfeng Xie, Southeast University, China

*Correspondence:

Xiaoqing Liu lxq1118@126.com

[†]These authors have contributed equally to this work

Specialty section:

This article was submitted to Intensive Care Medicine and Anesthesiology, a section of the journal Frontiers in Medicine

Received: 16 March 2021 Accepted: 30 June 2021 Published: 05 August 2021

Citation:

Xu Z, Xu Y, Liu D, Liu X, Zhou L, Huang Y, Li Y and Liu X (2021) Case Report: Prolonged VV-ECMO (111 Days) Support in a Patient With Severe COVID-19. Front. Med. 8:681548. doi: 10.3389/fmed.2021.681548 Keywords: COVID-19, acute respiratory failure, acute respiratory disease syndrome, extracorporeal membrane oxygenation, prolonged maintenance

INTRODUCTION

As of January 3, 2021, 84,793,806 infections by severe acute respiratory syndrome coronavirus-2 (SARS-CoV-2) and 1,838,440 related deaths had occurred worldwide (1). The mortality rates of patients with severe coronavirus disease 2019 (COVID-19) admitted to intensive care units (ICUs) is high (2–4). Venovenous extracorporeal membrane oxygenation (VV-ECMO) may serve as a lifesaving rescue therapy (5, 6). A recent report from 213 hospitals worldwide based on Extracorporeal Life Support Organization (ELSO) registry data provided a generalizable estimate of about 40% ECMO mortality in patients with severe COVID-19 (7). The median duration of ECMO support was 13.9 days (7). The data supported current recommendations that centers experienced in ECMO should consider its use for refractory COVID-19-related respiratory failure (7, 8). However, little is available regarding prolonged VV-ECMO (duration longer than 14 days) in patients with COVID-19. Here, we report the case of a patient with severe COVID-19 who received prolonged VV ECMO and was successfully decannulated after 111 days.

CASE REPORT

A 61-year-old man with a height of 168 cm and a predicted body weight of 64.2 kg had recently returned from Wuhan. He presented with fever (38.5°C), dry cough, and hypodynamia. Nasopharyngeal swabs obtained at the time of presentation were positive by PCR for SARS-CoV-2. A chest computed tomography (CT) scan demonstrated bilateral air-space infiltrates with consolidation and ground glass opacities consistent with a diagnosis of COVID-19. He had a medical history of sleep apnea hypopnea syndrome, hypertension, and chronic hepatitis B.

1

The patient's respiratory status deteriorated on Day 10 posthospitalization, requiring intubation. He was transferred to the ICU of the First Affiliated Hospital of Guangzhou Medical University, the designated center for patients with COVID-19 in Guangdong, China.

INITIATION OF ECMO

On Day 6 post-intubation, the patient's oxygenation level continued to deteriorate despite lung-protective ventilation, high positive end-expiratory pressure (PEEP), deep sedation, and paralysis using neuromuscular blockers. His PaO_2/FiO_2 ratio decreased from 200 to 123 mmHg and his $PaCO_2$ increased from 50 to 64 mmHg. Chest x-ray revealed diffuse opacification in the lung field (**Figures 1A,B**). A decision was made to commence VV-ECMO on Day 6 post-intubation for respiratory failure.

Cannulation was carried out *via* a right femoral–right internal jugular vein approach. Initial ECMO settings were sweep gas flow 1.5 L/min, flow 4.4 L/min, 3,005 RPM, and heparin infusion [with the goal of achieving an activated partial thrombosis time (APTT) of 50–60 s]. Ventilation was set at a tidal volume of 6 ml/kg, PEEP 10 cmH₂O, and a respiratory rate of 20 bpm to keep his plateau pressure <25 cmH₂O.

Chest CT did not show any significant recovery and compliance remained poor over several weeks following initiation of ECMO (**Figure 1C**). Infectious complications included Gram-positive and Gram-negative bacteria and fungi (e.g., *Enterococcus faecium, Escherichia coli*, or *Candida albicans*) based on bronchoscopic alveolar lavage and sputum cultures. Antibiotics were administered as required based on the laboratory data from bacterial cultures.

Anticoagulation and ECMO Circuit Change

Coagulation function was reviewed every 3h after initiation of ECMO and heparin infusion. Heparin (starting at 1 µg/kg/h) was administered and the dose titrated to achieve an APTT ranging from 50 to 60 s. Both bleeding and thrombus formation were monitored to adjust the dosage of heparin. However, active surveillance for hemolysis revealed elevated D-dimer on Day 7 after VV-ECMO initiation. Minimal areas of thrombus formation were observed peripherally on the oxygenator membrane. Meanwhile, the patient was in respiratory distress and laboratory tests showed clear evidence of deterioration of oxygenation. This was resolved following an oxygenator change out and his SpO₂ and PaO₂/FiO₂ ratio improved. However, 4 days after oxygenator change out (ECMO Day 11), his PaCO₂ increased and thrombi appeared on the membrane again, again requiring oxygenator change out. In the following days, the membrane oxygenator was changed out four times because of gas exchange failure, apparent thrombus formation on the membrane, and acute Ddimer increases associated with massive clot formation around the hollow-fiber bundles in the oxygenator (Table 1; Figure 2). The average lifespan of the oxygenators was 11 days.

A tracheostomy was performed on ECMO Day 58. However, bleeding from the tracheal incision and nasal cavity was hard to control under ECMO support with heparin anticoagulation. The dose of heparin had to be decreased, and thrombi again appeared on the membrane. Bleeding of the tracheal incision and nasal cavity was finally controlled using tranexamic acid. Then, the dosage of heparin could be increased, and the infusion of blood products (such as fresh frozen plasma, fibrinogen, and platelets) could be reduced to avoid thrombus formation. We first began trials off ECMO after 66 days of support. The patient again showed a low PaO_2/FiO_2 ratio and a high $PaCO_2$ with decreased ECMO support. A sixth oxygenator exchange had to be performed.

Subsequent Progress

The patient's condition slowly improved when balance was achieved in terms of bleeding, thrombus formation, and fluids. With the appropriate use of antibiotics, analgesia and sedation were gradually reduced. Moreover, there was a major improvement in compliance (Table 2). During this time, the patient was awake, alert, intubated, and on light sedation for comfort. After prolonged VV-ECMO support for 111 days, the patient was successfully decannulated. He underwent daily physical therapy and continued physical therapy with the intubated cannula in place. On July 2, 2020, he was successfully weaned off mechanical ventilation. Significant improvement in his chest CT was observed before discharge (Figure 1D). Finally, on August 27, 2020, he was discharged from hospital and was able to walk slowly by himself after a prolonged hospitalization of 218 days. The patient was followed up every 3 months without readmission. He received home oxygen therapy about 12 h per day. Significant improvement in his chest CT was observed in mid-January 2021 (Figure 1E).

DISCUSSION

The use of ECMO to treat acute respiratory distress syndrome (ARDS) is currently in widespread use (9). As ECMO management is improving, prolonged duration of support is becoming more common. The ELSO registry data showed that 4,361 adult patients who underwent prolonged ECMO for respiratory failure had a mean ECMO duration of 22 days (10). Moreover, previous cases demonstrated that prolonged ECMO support for 265 days without complications was possible; one patient received ECMO for 403 days while waiting for lung transplantation but died soon after decannulation (11, 12). In our case, VV-ECMO was maintained for 111 days and successful weaning and recovery of lung function was achieved in a patient with severe COVID-19.

Several factors may be associated with the successful use of prolonged VV-ECMO in critically ill patients with COVID-19. First, early use of ECMO is recommended in these patients. In the ECMO to Rescue Lung Injury in Severe ARDS (EOLIA) study, patients with severe ARDS received immediate VV-ECMO if indicated by one of three criteria: a PaO₂/FiO₂ ratio < 50 mmHg for more than 3 h; a PaO₂/FiO₂ ratio < 80 mmHg for more than 6 h; or an arterial blood pH < 7.25 with PaCO₂ > 60 mmHg for more than 6 h (13). However, these criteria may be controversial because of several instances of "late" use of ECMO (14). By contrast with the EOLIA criteria, ECMO was administered in this patient at a relatively "early" point when we observed a rapid

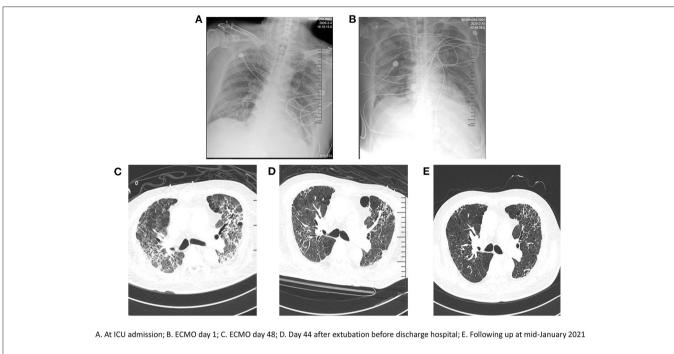

FIGURE 1 | Serial chest radiographs. (A) at ICU admission; (B) ECMO day 1; (C) ECMO day 48; (D) Day 44 after extubation before discharge hospital; (E) Following up at mid-January 2021.

TABLE 1	Timeline of medical and ECMO events in a patient with COVID-19.
---------	---

Event	Date	ECMO Day	Comments			
Symptoms began	Jan. 16, 2020	-	-			
Hospital admission	Jan. 22, 2020	-	PCR (+)			
ICU admission	Jan. 23, 2020	-	Dyspnea			
Intubation	Feb. 3, 2020	-	Respiratory failure			
Transfer to referring hospital Feb. 4, 2020		-	-			
ECMO cannulation	Feb. 9, 2020	1	Oxygenation and hypercapnia continued to deteriorate			
Oxygenator exchange*1 Feb. 15, 2020		7	Oxygenation deteriorate and high D-dimer			
Oxygenator exchange*2 Feb. 19, 2020		11	Thrombus on oxygenator membrane and high PaCO2			
Oxygenator exchange*3	Feb. 28, 2020	20	Low oxygenation, high $PaCO_2$ and increased D-dimer			
Oxygenator exchange*4	Mar. 12, 2020	32	Bleeding, low fibrinogen, and increased D-dimer			
Oxygenator exchange*5	Mar. 24, 2020	44	Oxygenation deteriorate and thrombus on oxygenator membrane			
Tracheostomy	Apr. 7, 2020	58	-			
Orotracheal intubation	Apr. 10, 2020	61	Bleeding of tracheal incision and rhinal nasal cavity			
Begin trials off ECMO*1	Apr. 15, 2020	66	Failure of low oxygenation and high PaCO ₂			
Oxygenator exchange*6 Apr. 16, 2020		67	Bleeding and thrombus on oxygenator membrane			
Begin trials off ECMO*2	Apr. 25, 2020	76	Gradually decreased analgesia and sedation			
Off ECMO support	May. 29, 2020	111	-			
Extubation	Jul. 2, 2020	-	Successful Spontaneous Breathing Test on Jun. 30, 2020			
Discharge hospital	Aug. 27, 2020	_	-			

decline in oxygenation $(PaO_2/FiO_2 \text{ ratio} \text{ decrease from } 200 \text{ to } 123 \text{ mmHg})$ and an increase in hypercapnia $(PaCO_2 \text{ increase from } 50 \text{ to } 64 \text{ mmHg})$.

Second, coagulation function was continuously monitored. Thrombotic complications and coagulopathy frequently occur in patients with COVID-19 (15). In addition, bleeding and thrombosis are serious complications during the use of ECMO (16). Taken together, the data suggest that use of ECMO in patients with COVID-19 may be challenging, particularly if prolonged support is needed. In this case,

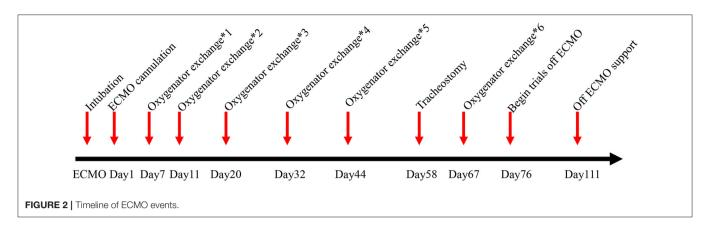

TABLE 2 | Ventilation parameters and respiratory mechanics during ECMO.

Timing	FiO ₂	PaO ₂ (mmHg)	P/F ratio (mmHg)	VT (ml)	RR (per/min)	PEEP (cmH ₂ O)	∆P (cmH₂O)	Compliance (ml/cmH ₂ O)
Before ECMO	0.7	86.6	123	470	21	11	15	25
ECMO day 1	0.5	84.1	168	400	16	11	12	27
Before decannulation	0.6	119	198	530	25	6	16	30
After decannulation	0.6	121	201	530	25	6	16	36

FiO₂, fraction of inspired O₂; PaO₂, partial pressure of oxygen in arterial blood; P/F ratio, PaO₂/FiO₂ ratio; VT, tidal volume; RR, respiratory rate; PEEP, positive end expiratory pressure; ΔP, driving pressure.

we continuously monitored coagulation (APTT, D-dimer, fibrinogen, and fibrinogen degradation products) to detect thrombotic bleeding and hemolytic complications. Coagulation disorders were the main reason why a change of the oxygenator is required in this patient. Balancing bleeding with risk of thrombus formation was of vital importance in the care of this patient who was bleeding from a tracheal incision and nasal cavity. Antiplasmin therapy (tranexamic acid) may have been critical to the care of this patient. When bleeding was controlled by tranexamic acid, we were able to increase the dosage of heparin and reduce the infusion of blood products (fresh frozen plasma, fibrinogen, and platelets). Decreased administration of blood product also meant reduced risks of thrombosis formation on the oxygenator. Meanwhile, aggressive ECMO circuit changes may improve membrane oxygenator-related coagulation disorders.

Third, infection control was performed according to the ELSO's guideline on patients with COVID-19 (17). The patient was managed in a negative pressure isolation room. ECMO team members received adequate training in the use of PPE including N95/FFP2 masks, gowns, cap, and eye protectors. Antibiotics were administered as required based on laboratory data from bacterial cultures. Moreover, ours was the designated center for patients with COVID-19 in Guangdong, China, and thus we implemented additional level of infection prevention and control measures such as use of closed respiratory suction tubes and disposable bronchoscopy tubes.

Fourth, centers experienced in ECMO are recommended to deliver ECMO to patients with refractory respiratory failure because this strategy is associated with low mortality (18). The ICU of the First Affiliated Hospital of Guangzhou Medical University was the designated center for patients with severe COVID-19 and experienced with ECMO because of the high volume of cases every year (19). Finally, the relatively small number of patients with COVID-19 in Guangdong Province prompted intensive care interventions, and availability of ICU beds may have contributed to enhanced levels of care for patients like the one described here (20, 21).

CONCLUSION

Our patient was aggressively treated by early use of ECMO, and coagulation was continuously monitored to inform the need for circuit change. The patient was ambulatory at the time of discharge despite a prolonged VV-ECMO support of 111 days. Future studies are warranted to determine reversibility of lung injury following use of ECMO in patients with COVID-19.

DATA AVAILABILITY STATEMENT

The original contributions presented in the study are included in the article/supplementary material, further inquiries can be directed to the corresponding author/s.

ETHICS STATEMENT

The studies involving human participants were reviewed and approved by the Ethics Commission

of the First Affiliated Hospital of Guangzhou Medical University. The patients/participants provided informed their written participate consent to in this study.

AUTHOR CONTRIBUTIONS

XiL, ZX, YX, and YL: conception and design. YL and XiL: administrative support. YH, DL, and LZ: provision of study materials or patients. ZX, DL, XuL, and YH: collection and assembly of data. ZX, YX, and XuL: manuscript writing. All authors contributed to the article and approved the submitted version.

REFERENCES

- COVID-19 Dashboard by the Center for Systems Science and Engineering (CSSE) at Johns Hopkins University (JHU). Available online at: https:// coronavirus.jhu.edu/map.html (accessed January 3, 2021).
- Yang X, Yu Y, Xu J, Shu H, Xia J, Liu H, et al. Clinical course and outcomes of critically ill patients with SARS-CoV-2 pneumonia in Wuhan, China: a single-centered, retrospective, observational study. *Lancet Respir Med.* (2020) 8:475–81. doi: 10.1016/S2213-2600(20)30079-5
- Grasselli G, Zangrillo A, Zanella A, Antonelli M, Cabrini L, Castelli A, et al. Baseline characteristics and outcomes of 1591 patients infected with SARS-CoV-2 admitted to ICUs of the Lombardy Region, Italy. *JAMA*. (2020) 323:1574–81. doi: 10.1001/jama.2020.5394
- Richardson S, Hirsch JS, Narasimhan M, Crawford JM, McGinn T, Davidson KW, et al. Presenting characteristics, comorbidities, and outcomes among 5700 patients hospitalized with COVID-19 in the New York City Area. *JAMA*. (2020) 323:2052–9. doi: 10.1001/jama.2020.6775
- Ramanathan K, Antognini D, Combes A, Paden M, Zakhary B, Ogino M, et al. Planning and provision of ECMO services for severe ARDS during the COVID-19 pandemic and other outbreaks of emerging infectious diseases. *Lancet Respir Med.* (2020) 8:518–26. doi: 10.1016/S2213-2600(20)30121-1
- Cho HJ, Heinsar S, Jeong IS, Shekar K, Li Bassi G, Jung JS, et al. ECMO use in COVID-19: lessons from past respiratory virus outbreaks-a narrative review. *Crit Care.* (2020) 24:301. doi: 10.1186/s13054-020-02979-3
- Barbaro RP, MacLaren G, Boonstra PS, Iwashyna TJ, Slutsky AS, Fan E, et al. Extracorporeal membrane oxygenation support in COVID-19: an international cohort study of the extracorporeal life support organization registry. *Lancet.* (2020) 396:1071–8. doi: 10.1016/S0140-6736(20)32008-0
- Schmidt M, Hajage D, Lebreton G, Monsel A, Voiriot G, Levy D, et al. Extracorporeal membrane oxygenation for severe acute respiratory distress syndrome associated with COVID-19: a retrospective cohort study. *Lancet Respir Med.* (2020) 8:1121–31. doi: 10.1016/S2213-2600(20)30328-3
- Agerstrand CL, Bacchetta MD, Brodie D. ECMO for adult respiratory failure: current use and evolving applications. ASAIO J. (2014) 60:255–62. doi: 10.1097/MAT.0000000000062
- Posluszny J, Engoren M, Napolitano LM, Rycus PT, Bartlett RH. Predicting survival of adult respiratory failure patients receiving prolonged (≥14 days) extracorporeal membrane oxygenation. ASAIO J. (2020) 66:825–33. doi: 10.1097/MAT.00000000001067
- Wiktor AJ, Haft JW, Bartlett RH, Park PK, Raghavendran K, Napolitano LM. Prolonged VV ECMO (265 Days) for ARDS without technical complications. *ASAIO J.* (2015) 61:205–6. doi: 10.1097/MAT.00000000000181
- Umei N, Ichiba S, Sakamoto A. Idiopathic pulmonary fibrosis patient supported with extracorporeal membrane oxygenation for 403 days while waiting for a lung transplant: a case report. *Respir Med Case Rep.* (2018) 24:86–8. doi: 10.1016/j.rmcr.2018.04.015
- 13. Combes A, Hajage D, Capellier G, Demoule A, Lavoué S, Guervilly C, et al. Extracorporeal membrane oxygenation for severe acute

FUNDING

The study was funded by the National Natural Science Foundation of China (81870069, 81970071, and 82070084), the National Science and Technology Major Project (2017ZX10204401), and the Major Special Projects of the Ministry of Science and Technology (2020YFC0841300), the Program of Department of Science and Technology of Guangdong Province, China (2020B1111340013, 2020B111105001 and 2020B111122001), the Science and Technology Program of Guangzhou (202102010157), the National Natural Science Foundation of Guangdong (2021A1515012565), and the State Key Laboratory of Respiratory Disease Independent Program (SKLRD-Z-202108).

respiratory distress syndrome. New Engl J Med. (2018) 378:1965–75. doi: 10.1056/NEJMoa1800385

- Hardin CC, Hibbert K. ECMO for severe acute respiratory distress syndrome. New Engl J Med. (2018) 379:1092–3. doi: 10.1056/NEJMc1808731
- Iba T, Levy JH, Connors JM, Warkentin TE, Thachil J, Levi M. The unique characteristics of COVID-19 coagulopathy. *Crit Care.* (2020) 24:360. doi: 10.1186/s13054-020-03077-0
- Thomas J, Kostousov V, Teruya J. Bleeding and thrombotic complications in the use of extracorporeal membrane oxygenation. *Semin Thromb Hemostasis*. (2018) 44:20–9. doi: 10.1055/s-0037-1606179
- Shekar K, Badulak J, Peek G. Extracorporeal life support organization coronavirus disease 2019 interim guidelines: a consensus document from an International Group of Interdisciplinary Extracorporeal Membrane Oxygenation Providers. ASAIO J. (2020) 66:707–21. doi: 10.1097/MAT.00000000001193
- Freeman CL, Bennett TD, Casper TC, Larsen GY, Hubbard A, Wilkes J, et al. Pediatric and neonatal extracorporeal membrane oxygenation: does center volume impact mortality?* *Crit Care Med.* (2014) 42:512–9. doi: 10.1097/01.ccm.0000435674.83682.96
- Zhang R, Xu Y, Sang L, Chen S, Huang Y, Nong L, et al. Factors associated with intraoperative extracorporeal membrane oxygenation support during lung transplantation. *Respir Res.* (2020) 21:85. doi: 10.1186/s12931-020-01355-7
- Xu Y, Xu Z, Liu X, Cai L, Zheng H, Huang Y, et al. Clinical findings of COVID-19 patients admitted to intensive care units in Guangdong Province, China: a multicenter, retrospective, observational study. *Front Med.* (2020) 7:633. doi: 10.3389/fmed.2020.576457
- Liu X, Xu Y, Xu Z, Xu Y, He W, Huang Y, et al. Critical care response to the outbreak of COVID-19: the experience from Guangdong Province, China. *Front Public Health.* (2020) 8:576528. doi: 10.3389/fpubh.2020.576528

Conflict of Interest: The authors declare that the research was conducted in the absence of any commercial or financial relationships that could be construed as a potential conflict of interest.

Publisher's Note: All claims expressed in this article are solely those of the authors and do not necessarily represent those of their affiliated organizations, or those of the publisher, the editors and the reviewers. Any product that may be evaluated in this article, or claim that may be made by its manufacturer, is not guaranteed or endorsed by the publisher.

Copyright © 2021 Xu, Xu, Liu, Liu, Zhou, Huang, Li and Liu. This is an open-access article distributed under the terms of the Creative Commons Attribution License (CC BY). The use, distribution or reproduction in other forums is permitted, provided the original author(s) and the copyright owner(s) are credited and that the original publication in this journal is cited, in accordance with accepted academic practice. No use, distribution or reproduction is permitted which does not comply with these terms.

5