

OPEN ACCESS

EDITED AND REVIEWED BY
Betty Diamond,
Feinstein Institute for Medical Research,
United States

*CORRESPONDENCE
Bruno Fattizzo

bruno.fattizzo@unimi.it

RECEIVED 01 January 2024 ACCEPTED 17 January 2024 PUBLISHED 29 January 2024

CITATION

Fattizzo B, Berentsen S and Barcellini W (2024) Editorial: Practical recommendations and consensus for the management of immune mediated hematologic diseases. *Front. Immunol.* 15:1364227. doi: 10.3389/fimmu.2024.1364227

COPYRIGHT

© 2024 Fattizzo, Berentsen and Barcellini. This is an open-access article distributed under the terms of the Creative Commons Attribution License (CC BY). The use, distribution or reproduction in other forums is permitted, provided the original author(s) and the copyright owner(s) are credited and that the original publication in this journal is cited, in accordance with accepted academic practice. No use, distribution or reproduction is permitted which does not comply with these terms.

Editorial: Practical recommendations and consensus for the management of immune mediated hematologic diseases

Bruno Fattizzo^{1,2*}, Sigbjorn Berentsen³ and Wilma Barcellini¹

¹Fondazione Istituto di Ricovero e Cura a Carattere Scientifico (IRCCS) Ca' Granda Ospedale Maggiore Policlinico, Milan, Italy, ²Department of Oncology and Hemato-Oncology, University of Milan, Milan, Italy, ³Department of Research and Innovation, Haugesund Hospital, Haugesund, Norway

KEYWORDS

paroxysmal nocturnal hemoglobinuria, warm autoimmune hemolytic anemia, cold agglutinin disease, immune thrombocytopenia, target therapy

Editorial on the Research Topic

Practical recommendations and consensus for the management of immune mediated hematologic diseases

In the last decade, growing attention has been paid to the so-called "classic" hematologic conditions, including immune mediated diseases. The latter encompass autoimmune cytopenias, namely autoimmune hemolytic anemia (AIHA) and immune thrombocytopenia (ITP), autoimmune neutropenia as well as bone marrow failures including paroxysmal nocturnal hemoglobinuria (PNH). A deeper understanding of the pathogenic mechanisms led to the development of several novel target therapies (1–3). The latter represent an opportunity but also a challenge for the treating physician, given the scarcity of practical recommendations and guidelines.

In this Research Topic we collected five articles spanning in the field of classic hematology: from a "difficult" PNH case successfully treated with a second-generation proximal complement inhibitor (Fattizzo et al.), to broader reviews scanning the horizon of new treatments for AIHA (Berentsen et al.) and ITP (Xiao and Murakhovskaya). Main pathogenic targets and novel treatments are summarized in Figure 1. Additionally, Mulder et al. focused on the huge unmet need of managing AIHA in the very acute setting, and Baldari et al. reported on thrombotic complications following splenectomy in autoimmune cytopenias.

PNH is characterized by the acquisition of a PIG-A gene mutation at the stem cell level, leading to loss of glycosyl- phosphatidyl- inositol anchored complement regulators and cell vulnerability to complement mediated damage with intravascular hemolytic anemia (IVH) (1). For ages, PNH has been treated with transfusions for severe hemolysis and anticoagulants to counteract thrombotic risk, the major cause of mortality. Since late 2000s, the implementation of C5 inhibitor eculizumab revolutionized treatment by efficiently treating anemia, abating thrombotic risk and improving survival. The acknowledgement that more than 2/3 of patients remain anemic despite eculizumab, and

Fattizzo et al. 10.3389/fimmu.2024.1364227

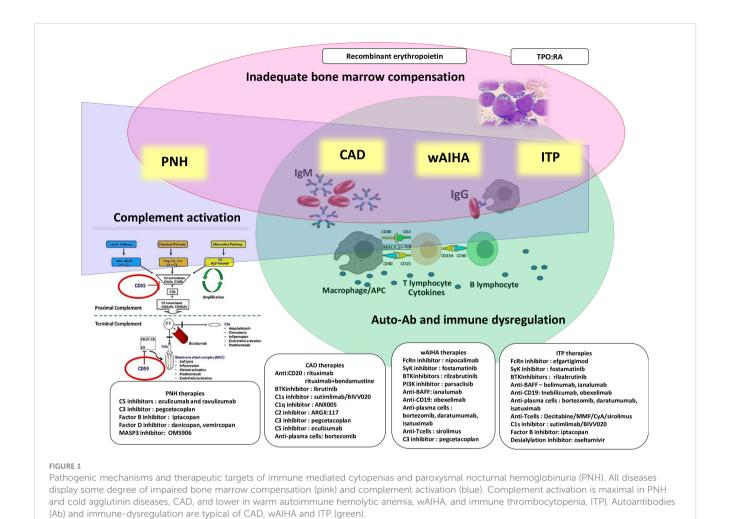

that some of them require transfusions and experience breakthrough hemolytic events (BTH) upon complement amplifying conditions boosted the investigation of novel mechanisms of disease. Risitano et al., highlighted that C5 inhibition led to iatrogenic accumulation of C3 fractions on erythrocyte surface thus leading to C3 mediated extravascular hemolysis in the liver (EVH). Proximal complement inhibitors, recently reviewed elsewhere (1), targeting C3 or the alternative pathway upstream, were developed showing impressive control on EVH in PNH suboptimal responders to C5 inhibitors, as well as of IVH in naïve subjects. The case report included in this Research Topic (Fattizzo et al.) describes the successful use of the C3 inhibitor pegcetacoplan in a PNH patient suffering transfusion dependent anemia despite eculizumab. This drug, FDA and EMA approved, does not however solve the issue of BTH which may be catastrophic due to the sparing of a larger PNH clone (4) and its management is still an unmet need. In fact, the increased use of proximal inhibitors is highlighting a novel category of "suboptimal responders" that we will have to recognize and manage in the next future.

In AIHA, the increased erythrocyte turnover is mediated by autoimmune mechanisms including IgG mediated and complement driven EVH in "warm" forms (wAIHA) and cold agglutinin disease (CAD), respectively. As reviewed in this Research Topic (Berentsen et al.), corticosteroids are the first-line therapy in wAIHA, whilst

CAD requires treatments targeting the B-cell underlying lymphoproliferation or the classical complement pathway. The C1s inhibitor sutimlimab represents the first FDA/EMA approved drug for CAD improving hemolysis and anemia in >80% of patients, but not abolishing cold agglutinin production and coldinduced peripheral symptoms, and requiring long-term administration (5). These caveats will require further investigation to determine the possible combination of sutimlimab with B-cell targeting agents and the use "on demand" during disease exacerbations (i.e. colder seasons, complement amplifying conditions, etc.). Furthermore, novel investigational approaches to severe wAIHA are discussed, including the upfront addition of rituximab to prednisolone, and newer agents modulating B-cells (small molecules inhibiting BTK and PI3K, anti-BAFF and bispecific monoclonal antibodies), EVH (the SYK inhibitor fostamatinib), or removing IgG from the circulation (i.e. the neonatal Fc receptor inhibitor nipocalimab). Some of these agents, particularly complement inhibitors and neonatal Fc receptor inhibitors, act very quickly and may be particularly useful during acute AIHA exacerbations. This topic is further expanded by (Mulder et al.) Recent series of AIHA patients such acute and severe as to require admission to the intensive care unit, may exhibit a mortality of around 13% in a couple of days due to extreme anemia with end stage organ failure despite transfusions,

Fattizzo et al. 10.3389/fimmu.2024.1364227

steroids, rituximab, plasma exchange and immunosuppressors (6). Hyperhemolysis is often accompanied by IVH and complement consumption, both in wAIHA and CAD, thus hinting a possible utility of complement inhibitors. Additionally, more than 90% of these acute patients had an insufficient bone marrow compensation in a recent study (6) which may be effectively counteracted with the use of recombinant erythropoietin (7). A relatively old drug used in anemia of myelodysplastic syndromes, able to improve anemia in >70% of cases as soon as at 15 days from first dosing and without further immunosuppression.

Similarly to wAIHA, ITP pathophysiology encompasses IgG driven platelet destruction with un underlying broader innate and adaptive immune dysregulation, as well as megakaryocyte dysfunction. Steroids are the front-line treatment and thrombopoietin receptor agonists (TPO-RA), rituximab, fostamatinib, and splenectomy are second/further options (3). Such drugs report similar but heterogeneous efficacy across different settings (i.e. young versus old patient, primary versus secondary ITP, newly diagnosed/persistent versus chronic etc.) and risk of complications, particularly thrombosis for TPO-RA and splenectomy. Although we are definitely in the TPO-RA era (efficacy >70% and sustained remission of therapy in about 1/3 of cases), rituximab has the added benefit of inducing treatment-free remission in over 50% of patients after a defined short-term course. However, Xiao and Murakhovskaya discussed that responses are not long-lasting, and resistance is frequent. Novel inhibitors of FcγR pathway (fostamatinib), FcRn (efgartigimod), complement (sutimlimab), B cells (BTKi and anti-BAFF), and plasma cells (i.e. anti-CD38 monoclonal antibodies) might be useful to overcome such resistance. The risk of thrombosis following splenectomy was further addressed by Baldari et al. who reported 22 patients splenectomised from 2017 to 2023, including 6 ITP. Six patients (27%) developed peri-surgical porto-spleno-mesenteric venous thrombosis, all completely resolving with anticoagulation.

Overall, this plethora of targeting agents will likely make it possible to individualize therapy, based on the disease profile and patient characteristics, maximizing efficacy and avoiding toxicity. In-between forms, such as mixed and Coombs negative AIHA, and rarer associations, as Evans syndrome and autoimmune cytopenias

secondary to inborn errors of immunity and hematologic neoplasms, represent a further unmet need for diagnosis and management well outside current recommendations and generally excluded from clinical trials.

Author contributions

BF: Conceptualization, Data curation, Investigation, Methodology, Supervision, Writing – original draft, Writing – review & editing. SB: Conceptualization, Investigation, Writing – original draft, Writing – review & editing. WB: Conceptualization, Investigation, Writing – original draft, Writing – review & editing.

Conflict of interest

BF has received consultancy and speaker's honoraria from Alexion, Novartis, Roche, Sanofi, and Sobi. WB has received consultancy and speaker's honoraria from Agios, Alexion, Novartis, and Sanofi. SB has received consultancy and speaker's honoraria from BeiGene, Hillstar Bio, Janssen-Cilag, Sanofi, and Sobi.

The authors declare that the research was conducted in the absence of any commercial or financial relationships that could be construed as a potential conflict of interest.

The author(s) declared that they were an editorial board member of Frontiers, at the time of submission. This had no impact on the peer review process and the final decision.

Publisher's note

All claims expressed in this article are solely those of the authors and do not necessarily represent those of their affiliated organizations, or those of the publisher, the editors and the reviewers. Any product that may be evaluated in this article, or claim that may be made by its manufacturer, is not guaranteed or endorsed by the publisher.

References

- 1. Bortolotti M, Barcellini W, Fattizzo B. Molecular pharmacology in complement-mediated hemolytic disorders. Eur J Haematol (2023) 111(3):326–36. doi: 10.1111/ejh.14026
- 2. Barcellini W, Fattizzo B. The changing landscape of autoimmune hemolytic anemia. Front Immunol (2020) 11:946. doi: 10.3389/fimmu.2020.00946
- Provan D, Arnold DM, Bussel JB, Chong BH, Cooper N, Gernsheimer T, et al. Updated international consensus report on the investigation and management of primary immune thrombocytopenia. *Blood Adv* (2019) 3(22):3780–817. doi: 10.1182/ bloodadvances.2019000812
- 4. Notaro R, Luzzatto L. Breakthrough hemolysis in PNH with proximal or terminal complement inhibition. $N\ Engl\ J\ Med\ (2022)\ 387(2):160-6.$ doi: 10.1056/NEJMra2201664
- 5. Berentsen S, Barcellini W, D'Sa S, Jilma B. Sutimlimab for treatment of cold agglutinin disease: why, how and for whom? *Immunotherapy* (2022) 14(15):1191–204. doi: 10.2217/imt-2022-0085
- 6. Pouchelon C, Lafont C, Lafarge A, Comont T, Riviere E, Boutboul D, et al. Characteristics and outcome of adults with severe autoimmune hemolytic anemia admitted to the intensive care unit: Results from a large French observational study. *Am J Hematol* (2022) 97(10):E371–3. doi: 10.1002/ajh.26665
- 7. Fattizzo B, Pedone GL, Brambilla C, Pettine L, Zaninoni A, Passamonti F, et al. Recombinant erythropoietin in autoimmune hemolytic anemia with inadequate bone marrow response: a prospective analysis. *Blood Adv* (2023). doi: 10.1182/bloodadvances.2023011798. bloodadvances.2023011798.