



OPEN ACCESS

EDITED BY

Görsev Yener,
Izmir University of Economics, Türkiye

REVIEWED BY

Nagendra Kumar Rai,
Cleveland Clinic, United States
Daniele Corbo,
University of Brescia, Italy

*CORRESPONDENCE

Lilian Calderón-Garcidueñas
✉ lilian.calderon-garcidueñas@umontana.edu

RECEIVED 20 September 2023

ACCEPTED 08 December 2023

PUBLISHED 12 January 2024

CITATION

Calderón-Garcidueñas L, Stommel EW, Torres-Jardón R, Hernández-Luna J, Aiello-Mora M, González-Maciel A, Reynoso-Robles R, Pérez-Guillé B, Silva-Pereyra HG, Tehuacanero-Cuapa S, Rodríguez-Gómez A, Lachmann I, Galaz-Montoya C, Doty RL, Roy A and Mukherjee PS (2024) Alzheimer and Parkinson diseases, frontotemporal lobar degeneration and amyotrophic lateral sclerosis overlapping neuropathology start in the first two decades of life in pollution exposed urbanites and brain ultrafine particulate matter and industrial nanoparticles, including Fe, Ti, Al, V, Ni, Hg, Co, Cu, Zn, Ag, Pt, Ce, La, Pr and W are key players. Metropolitan Mexico City health crisis is in progress.
Front. Hum. Neurosci. 17:1297467.
doi: 10.3389/fnhum.2023.1297467

COPYRIGHT

© 2024 Calderón-Garcidueñas, Stommel, Torres-Jardón, Hernández-Luna, Aiello-Mora, González-Maciel, Reynoso-Robles, Pérez-Guillé, Silva-Pereyra, Tehuacanero-Cuapa, Rodríguez-Gómez, Lachmann, Galaz-Montoya, Doty, Roy and Mukherjee. This is an open-access article distributed under the terms of the [Creative Commons Attribution License \(CC BY\)](https://creativecommons.org/licenses/by/4.0/). The use, distribution or reproduction in other forums is permitted, provided the original author(s) and the copyright owner(s) are credited and that the original publication in this journal is cited, in accordance with accepted academic practice. No use, distribution or reproduction is permitted which does not comply with these terms.

Alzheimer and Parkinson diseases, frontotemporal lobar degeneration and amyotrophic lateral sclerosis overlapping neuropathology start in the first two decades of life in pollution exposed urbanites and brain ultrafine particulate matter and industrial nanoparticles, including Fe, Ti, Al, V, Ni, Hg, Co, Cu, Zn, Ag, Pt, Ce, La, Pr and W are key players. Metropolitan Mexico City health crisis is in progress

Lilian Calderón-Garcidueñas^{1*}, Elijah W. Stommel², Ricardo Torres-Jardón³, Jacqueline Hernández-Luna⁴, Mario Aiello-Mora⁵, Angélica González-Maciel⁶, Rafael Reynoso-Robles⁶, Beatriz Pérez-Guillé⁶, Héctor G. Silva-Pereyra⁷, Samuel Tehuacanero-Cuapa⁸, Arturo Rodríguez-Gómez⁸, Ingolf Lachmann⁹, Carolina Galaz-Montoya¹⁰, Richard L. Doty¹¹, Anik Roy¹² and Partha S. Mukherjee¹²

¹Biomedical Sciences, College of Health, University of Montana, Missoula, MT, United States,

²Department of Neurology, Geisel School of Medicine at Dartmouth, Hanover, NH, United States,

³Instituto de Ciencias de la Atmósfera y Cambio Climático, Universidad Nacional Autónoma de México, Mexico City, Mexico, ⁴Radiology Department, HMG, Mexico City, Mexico, ⁵Otorrinolaryngology

Department, Instituto Nacional de Cardiología, Mexico City, Mexico, ⁶Instituto Nacional de Pediatría,

Mexico City, Mexico, ⁷Instituto Potosino de Investigación Científica y Tecnológica AC, San Luis Potosí,

Mexico, ⁸Instituto de Física, Universidad Nacional Autónoma de México, Mexico City, Mexico,

⁹Roboscreen GmbH, Leipzig, Germany, ¹⁰Genetics, GIDP PhD Program, University of Arizona, Phoenix,

AZ, United States, ¹¹Perelman School of Medicine, Smell and Taste Center, University of Pennsylvania,

Philadelphia, PA, United States, ¹²Interdisciplinary Statistical Research Unit, Indian Statistical Institute,

Kolkata, India

The neuropathological hallmarks of Alzheimer's disease (AD), Parkinson's disease (PD), frontotemporal lobar degeneration (FTLD), and amyotrophic lateral sclerosis (ALS) are present in urban children exposed to fine particulate matter (PM_{2.5}), combustion and friction ultrafine PM (UFPM), and industrial nanoparticles (NPs). Metropolitan Mexico City (MMC) forensic autopsies strongly suggest that anthropogenic UFPM and industrial NPs reach the brain through the nasal/olfactory,

lung, gastrointestinal tract, skin, and placental barriers. Diesel-heavy unregulated vehicles are a key UFPM source for 21.8 million MMC residents. We found that hyperphosphorylated tau, beta amyloid₁₋₄₂, α -synuclein, and TAR DNA-binding protein-43 were associated with NPs in 186 forensic autopsies (mean age 27.45 ± 11.89 years). The neurovascular unit is an early NPs anatomical target, and the first two decades of life are critical: 100% of 57 children aged 14.8 ± 5.2 years had AD pathology; 25 (43.9%) AD+TDP-43; 11 (19.3%) AD + PD + TDP-43; and 2 (3.56%) AD +PD. Fe, Ti, Hg, Ni, Co, Cu, Zn, Cd, Al, Mg, Ag, Ce, La, Pr, W, Ca, Cl, K, Si, S, Na, and C NPs are seen in frontal and temporal lobes, olfactory bulb, caudate, substantia nigra, locus coeruleus, medulla, cerebellum, and/or motor cortical and spinal regions. Endothelial, neuronal, and glial damages are extensive, with NPs in mitochondria, rough endoplasmic reticulum, the Golgi apparatus, and lysosomes. Autophagy, cell and nuclear membrane damage, disruption of nuclear pores and heterochromatin, and cell death are present. Metals associated with abrasion and deterioration of automobile catalysts and electronic waste and rare earth elements, i.e., lanthanum, cerium, and praseodymium, are entering young brains. Exposure to environmental UFPM and industrial NPs in the first two decades of life are prime candidates for initiating the early stages of fatal neurodegenerative diseases. MMC children and young adults—surrogates for children in polluted areas around the world—exhibit early AD, PD, FTLD, and ALS neuropathological hallmarks forecasting serious health, social, economic, academic, and judicial societal detrimental impact. Neurodegeneration prevention should be a public health priority as the problem of human exposure to particle pollution is solvable. We are knowledgeable of the main emission sources and the technological options to control them. What are we waiting for?

KEYWORDS

air PM_{2.5} pollution, Alzheimer, Metropolitan Mexico City children, quadruple neural proteinopathies, nanoparticles, olfactory bulb, Parkinson, TDP-43

1 Introduction

Neurodegenerative diseases are usually associated with older people; children are excluded from discussions about Alzheimer's and Parkinson's diseases, frontotemporal lobar degeneration (FTLD), or amyotrophic lateral sclerosis (ALS). It is our thesis that this exclusion is seriously flawed.

In 2002, we reported an association of air pollution with the neuropathological hallmarks of Alzheimer's disease (AD) in dogs living in highly polluted Metropolitan Mexico City (MMC) (Calderón-Garcidueñas et al., 2002). Expression of nuclear neuronal NF-kappa B and iNOS was evident in cortical endothelial cells (ECs) as early as 2 to 4 weeks of age, with subsequent damage to the blood–brain barrier (BBB) and cortical neurons, reflecting diffuse amyloid beta ($A\beta_{42}$) and neurofibrillary tangles (NFT) pathology (Calderón-Garcidueñas et al., 2002). Our statement regarding air pollution and neurodegeneration in 2002 read: *Neurodegenerative disorders such as Alzheimer's may begin early in life, with air pollutants playing a crucial role* (Calderón-Garcidueñas et al., 2002). A year later (Calderón-Garcidueñas et al., 2003), we documented, in dogs, increased apurinic/aprimidinic (AP) sites in the olfactory bulb and hippocampus. Nickel (Ni) and vanadium (V) were measured in the olfactory mucosa, olfactory bulb, and frontal cortex using inductively coupled plasma mass spectrometry (ICP-MS). Our results showed that Ni and V were present in a gradient from high concentrations in olfactory mucosa >

olfactory bulb > frontal cortex, *de facto* showing the presence of neurotoxic metals in olfactory tissues and their transfer to the frontal lobe.

Documentation of neuroinflammation, i.e., increased expression of cyclooxygenase-2 (COX2) in the olfactory bulb, frontal cortex, and hippocampus and accumulation of $A\beta_{42}$ and alpha-synuclein followed in MMC young adults and children (Calderón-Garcidueñas et al., 2004). We also reported a significant COX2, interleukin-1 beta (IL1 β), and CD14—a pattern recognition receptor specific for ligands such as lipopolysaccharide (LPS)—upregulation in the olfactory bulb, frontal cortex, substantia nigra, and vagus nerve, along $A\beta_{42}$ and α synuclein immunoreactivity in young MMC subjects (Calderón-Garcidueñas et al., 2008b). The presence of nanoparticles (NPs) in olfactory bulb neurons and intraluminal erythrocytes from lungs, frontal lobe, and trigeminal ganglia capillaries, plus the presence of $A\beta_{42}$ plaques in 100% of the apolipoprotein E allele 4, aged MMC 25.1 \pm 1.5y carriers, supported the key role of NPs and APOE4 in the development of Alzheimer's disease. We noted that “*carriers of the APOE 4 allele could have a higher risk of developing Alzheimer's disease if they reside in a polluted environment*” (Calderón-Garcidueñas et al., 2008b).

The description of AD pathology in young individuals has also been documented by Braak and collaborators (Braak et al., 2011; Braak and Del Tredici, 2011). Interestingly, in a German cohort of 2,332 brains of ages 1–100 years, including 32 subjects between ages 1–20 years, the pre-tangle stage a, started in the first decade (Braak

et al., 2011), increased progressively with age to stages 1a and 1b and stages I–IV, in a pattern very similar to what we described for MMC subjects (Calderón-Garcidueñas et al., 2018), except for the significantly rapid progression in our highly polluted exposed urbanites.

This study expands the MMC young residents' development and progression of aberrant protein pathology, including Alzheimer's disease, Parkinson's disease, and the spectrum of dysregulation of the 43kD transactive response DNA/RNA-binding protein (TDP-43), the unifying hallmark of frontotemporal lobar degeneration (FTLD) and amyotrophic lateral sclerosis (ALS).

A key focus of the discussion will be to bring to the fore the weakness of the long-maintained dogma of “the human brain vulnerability to aging” (Ferrer, 2023), given the documented development of AD, PD, and TDP-43 pathology found in urban children residing in highly polluted environments (Calderón-Garcidueñas et al., 2018). Hence, the detailed documentation of aberrant protein pathology in forensic young people autopsies is critical in light of Del Tredecì and Braak (2022) comment that “a drawback of postmortem studies generally, namely, a lack of prodromal or very early stage cases.” We fully endorse this issue. In general, patients with neurodegenerative disease arrive at clinical or pathological examination in late stages, precluding the opportunity to see early neuropathology (Calderón-Garcidueñas et al., 2018).

A larger issue is that multiple neurodegenerative pathologies overlap in elderly people, and they are usually conceptualized as age-related or comorbid neuropathologies (Wakisaka et al., 2003; Braak et al., 2011; Kovacs et al., 2013; Boyle et al., 2018; Nag et al., 2018; Wennberg et al., 2019; Karanth et al., 2020; Robinson et al., 2023). However, we see the same overlap in the first two decades of life in young subjects with no extraneural pathologies, thus implying a common denominator independent of age and comorbidities is at play (Calderón-Garcidueñas et al., 2016, 2017, 2019c, 2022a; Jellinger, 2022).

In this study, we reanalyzed our 186 Metropolitan Mexico City (MMC) forensic cases, with a mean age of 25.7 ± 9.4 years. New antibodies were employed. We provide an updated summary of the light and electron microscopic evaluations of AD, PD, and TDP-43 pathologies. We have expanded our Transmission Electron Microscopy (TEM) analysis and have documented nanoparticles (NPs) through energy-dispersive X-ray spectrometry (EDX).

The overlap of neurodegenerative hallmarks and the significant damage to the neurovascular unit (NVU) starting in childhood has let us to consider the role of nanoparticles in the setting of pollution exposures starting *in utero* (Calderón-Garcidueñas et al., 2022c). The brain electron microscopic features of children and teens are also remarkable, i.e., the breakdown of the NVU being a very early finding that worsens as the infants grow-up in MMC and the presence of NPs damaging endothelial tight-junctions, endothelial and pericytes organelles, and basement membranes. The striking finding of the transfer of NPs from red blood cells (RBCs) to brain endothelium and endothelial RBCs phagocytosis is an important and common observation in MMC residents.

The reader should be aware that the hallmarks of AD, PD, FTLD, and ALS are all present in the first two decades of life in exposed children and teens; these subjects had no extra neural light microscopy pathology and most likely exhibited already cognitive and/or neurological findings at the time of their sudden, unexpected death

(Calderón-Garcidueñas et al., 2016, 2017, 2018, 2019c, 2022a,c). The finding of common combustion and friction anthropogenic metals, along with seemingly harmless natural elements and rare industrial metals, makes the issue of NPs of deep interest in neurotoxicology and nano neuropathology and supports a compelling argument to study the emission sources and the related early vulnerability of specific neural cells in common fatal neurodegenerative diseases.

Exposure to polluted environments is associated with the risk of AD, PD, FTLD, and ALS, and as physicians and scientists, we cannot dismiss the lifelong history of intrauterine, indoor and outdoor environmental, occupational, natural disasters, and terrorist act exposures (Jung et al., 2015; Lee et al., 2016; Chen et al., 2017; Alemany et al., 2021; Mortamais et al., 2021; Rhew et al., 2021; Russ et al., 2021; Shi et al., 2021; Zeng et al., 2021; Baranyi et al., 2022; Kritikos et al., 2022; Parra et al., 2022; Rajendran et al., 2022; Shi et al., 2023; Urbano et al., 2023).

2 Materials and methods

2.1 Study cities and air quality

MMC has 22 million residents who have been chronically exposed to high concentrations of fine particulate matter ($PM_{2.5}$) and ozone O_3 for the last 3 decades (Dunn et al., 2004; Kleinman et al., 2009; Múgica et al., 2010; Múgica-Alvarez et al., 2012; Kumar et al., 2014; Velasco and Retama, 2017; Molina et al., 2019; Velasco et al., 2019; Caudillo et al., 2020; Zavala et al., 2020; Gustin et al., 2023; USEPA, 2023). In Figure 1, the time series of the annual trend of 24-h $PM_{2.5}$ mean concentrations is shown with data from five representative MMC monitoring stations between 1989 and April 2022 and their comparison with the respective annual and 24-h US EPA NAAQS.

UFPM is defined as particles smaller than $0.1 \mu m$ (100 nm) in diameter, commonly referred to as $PM_{0.1}$ a fraction that is not measured in MMC. This PM fraction is measured mostly with specialty instruments by research groups and evaluated as particle number concentration (PNC). To obtain an estimate of the expected

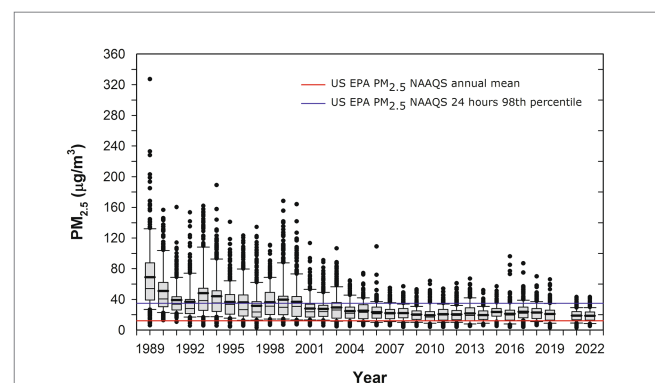

FIGURE 1

Trend of annual box plots of mean 24-h $PM_{2.5}$ concentrations for five representative MMC monitoring stations from 1989 to 2022 and their comparison with the respective annual and 24-h averages US EPA NAAQS. Box plots from the years before 2004 were estimated from available information on PM_{10} 24-h averages since 1989 and the mean slope of the correlation PM_{10} vs. $PM_{2.5}$ between 2004 and 2007. Data from: <http://www.aire.cdmx.gob.mx/aire/default.php>.

PNC historical trend in MMC, we derived an empirical multiple non-linear correlation between available data of simultaneous measurements of NPs, CO, and PM_{2.5} carried out by several research groups in representative places in MMC (Calderón-Garcidueñas et al., 2022a). Figure 2 shows the results.

PNCs were in the range of 300,000 cm⁻³ in the 1990s since CO and PM_{2.5} levels in MMC before 2000 had some of the highest levels of criteria pollutants registered in North America (Molina et al., 2019). It is important to emphasize that MMC residents born before 2002 were exposed to PNCs in the range of 300,000 cm⁻³ from intrauterine life. The PNC trend decreased to the overall average of 44,000 cm⁻³ after 2003, and exposures for MMC residents reached the average PNC for 40 urban areas across Asia, North America, Europe, and Australia after 2003 (Kumar et al., 2014). For this study, we will use UFPM and NPs interchangeably, based on the particle size ≤100 nm.

2.2 Study design and samples

The studies involving human participants were reviewed and approved by The University of Montana, Missoula, IRB# 206R-09 and IRB#185-20 for the Protection of Human Subjects in Research. Written informed consent to participate in the clinical study was

provided by the participants/participants' legal guardians. One hundred and eighty-six consecutive autopsies with sudden causes of death not involving the brain were selected for this study. The examination of autopsy materials was approved by the Forensic Institute (20-64/2003) in Mexico City. Subjects aged 27.45 ± 11.89 years were seemingly healthy before their sudden death associated with accidents, homicides, and suicides. Specifically, we ruled out cases with cranial lesions, vascular pathology (including the circle of Willis), evidence of recent or old brain infarcts or head trauma, brainstem abnormalities, and neoplastic pathology. All subjects had unremarkable macro and microscopic examinations of extra-neural key organs. Autopsies were performed 4.1 ± 1.7 h after death between 2004 and 2008, and samples were collected by five trained researchers on weekdays, weekends, and holidays during the 5-year study period. Brains were examined macroscopically, brain sections were selected for light and electron microscopy, and frozen tissues were collected for apolipoprotein E genotyping.

The general characteristics of the study population are seen in Supplementary Table S1. The selected brain sections included a minimum of 12 blocks from the superior and middle frontal cortices (Brodmann Areas 9/46), motor cortex (Brodmann Area 4), miduncal level through medial temporal lobe including hippocampal formation, parahippocampal gyrus, and transentorhinal region, inferior parietal

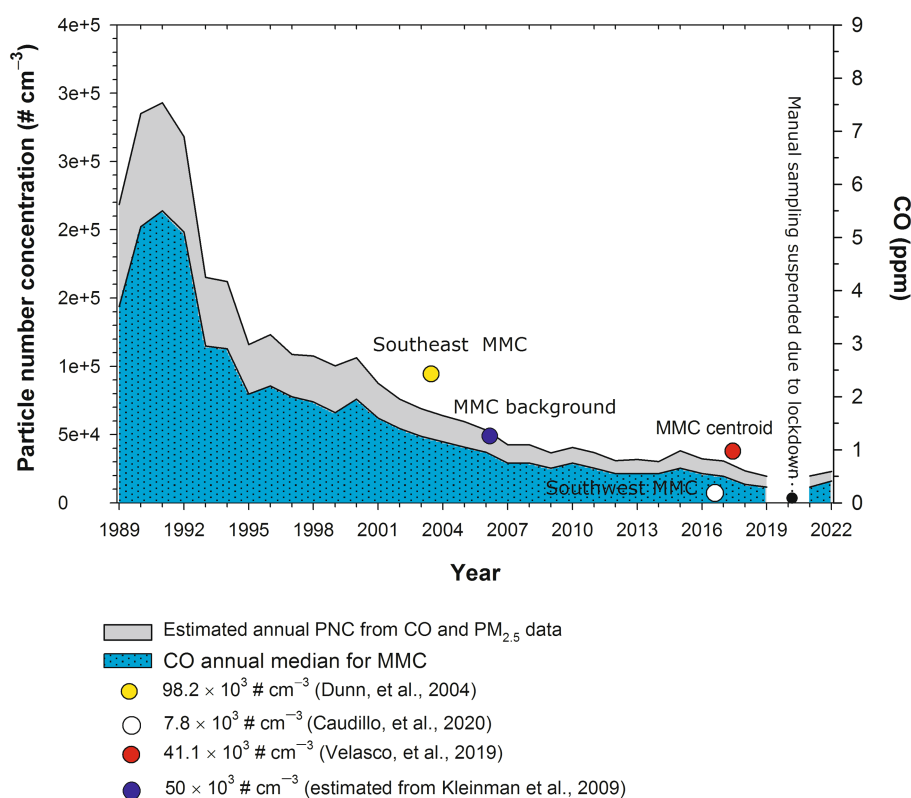

FIGURE 2

Estimated annual trends of PNC in MMC from 1989 to 2022. PNC values were estimated from the medians of annual measurements of CO and calculated (before 2004) and measured PM_{2.5} (after 2004) in the MMC from 1989 to 2019. The symbols in the figure correspond to the median PNC and the date of measurement reported by Dunn et al. (2004), commercial with median industry and heavy traffic site; the size of measured UFPs between 3 and 15 nm; Caudillo et al. (2020) residential with low traffic site; size of measured UFPs between 20 and 100 nm; Velasco et al. (2019), commercial with moderate to heavy traffic; size of measured UFPs <50 nm; Kleinman et al. (2009), PNC urban background estimated from the extrapolation down to surface of the average UFPs with sizes <100 nm measured by aircraft across the MMC at an altitude average level of 350 m above surface. PM_{2.5} data were obtained at: <http://www.aire.cdmx.gob.mx/aire/default.php>.

lobule, olfactory bulb, caudate and putamen, thalamus at the level of the lateral hypothalamus, cerebellum, and upper cervical cord. Brainstems were sectioned from the midbrain at the level of the superior colliculi to the lower medulla. Cervical sections C1 and C2 were included in 102 subjects. An average of 10.7 ± 4.18 blocks was obtained from each brainstem and 96 ± 9 slides were examined per block. Paraffin-embedded tissue was sectioned at a thickness of $7 \mu\text{m}$ and stained with hematoxylin and eosin (HE). Immunohistochemistry (IHC) was performed on serial sections as previously described (Calderón-Garcidueñas et al., 2008b). Antibodies included: β amyloid 17–24, 4G8 (Covance, Emeryville, CA 1: 1500); PHF-tau8 (Innogenetics, Belgium, AT-8 1:1000); Phospho-Alpha-synuclein (Ser129) antibody (PA5-104885) (ThermoFisher); Anti-human α -Synuclein mab 5G4, amino acid sequence 44–57 TKEGVVHG VATVAE, Roboscreen GmbH, Leipzig, Germany, 1:1000; TDP-43 Polyclonal antibody 10782-2-AP, Protein Tech and TDP43 mab2G10, Roboscreen GmbH, Leipzig, Germany both at 1:1000.

Brain tissues were blindly investigated for AD, PD, and TDP-43 pathologies by board-certified neuropathologists and anatomical pathologists. Early subcortical and cortical lesions, the amyloid- β protein phases, brainstem tau pathology, alpha-synuclein, and TDP-43 pathology were the focus of this study (Ward and Gibb, 1990; Jellinger, 1991; Jellinger et al., 2002; Thal et al., 2002; Braak et al., 2003, 2006, 2011, 2017; Alafuzoff et al., 2008; Irwin et al., 2012; Rahimi and Kovacs, 2014; Braak and Del Tredici, 2015, 2018; Rüb et al., 2016; Del Tredici and Braak, 2020, 2022). One hundred and twenty-three prefrontal, temporal, and entorhinal cortices, as well as the cerebellum, caudate, frontal Brodmann 4, substantia nigra, locus coeruleus, and/or olfactory bulb blocks, were processed for electron microscopy (EM) (González-Maciel et al., 2017) with a focus on the neurovascular unit and the presence of NPs. Genotyping for APOE allele polymorphisms was done in all cases as previously described (González-Maciel et al., 2017).

The TEM Z-Contrast technique was used to identify NPs in 118 brain samples. The presence of metal, metalloid, and other element NPs was verified through the EDX. Samples were analyzed by scanning electron microscopy with the high-resolution electron microscope SEM7800F, JEOL. The backscattered electron detector was used to observe the metal NPs with a voltage of 15 kV. Chemical analysis measurements were performed with the X-Maxⁿ energy-EDX detector from Oxford Instruments. Samples were prepared with an ultra-microtome and placed on gold TEM grids.

2.3 Statistical analysis

Our sample size of 186 MMC subjects was defined *a priori* by sampling logistics in the 5-year study period and focused on subjects mostly in the first four decades of life. We concentrated on summary statistics and graphical summary of the targeted staging variables in the first two decades versus the third and fourth and described the two major markers of AD P-tau and amyloid- β_{1-42} , α -synuclein as a PD marker and abnormal TDP-43 as a marker for FTLD and ALS. We counted the number of subjects with AD, PD, and TDP-43 pathology within the two cohorts: less than or equal to 20 and equal or more than 21 years. We also calculated the summary statistics of age, gender, and APOE status in each cohort. We constructed Venn diagrams with various intersections of AD, PD, and TDP-43

pathologies in each cohort. We performed the statistical analyses using Excel and the statistical software “R”¹

3 Results

3.1 Air pollution

Metropolitan Mexico City (MMC) is one prime example of uncontrolled urban growth and unsuccessfully controlled environmental pollution (Dunn et al., 2004; Kleinman et al., 2009; Múgica et al., 2010; Múgica-Alvarez et al., 2012; Kumar et al., 2014; Velasco and Retama, 2017; Molina et al., 2019; Velasco et al., 2019; Caudillo et al., 2020; Zavala et al., 2020; USEPA, 2023). Our study included only children and adult residents in MMC. The MMC area is over 2,000 km² and lies at an elevated basin of 2,200 m above sea level. MMC has nearly 22 million inhabitants, over 50,000 industries, and > 5 million vehicles, consuming more than 50 million liters of petroleum fuels per day. In this megacity, MMC motor vehicles release abundant amounts of primary PM_{2.5}, elemental carbon, particle-bound polycyclic aromatic hydrocarbons, carbon monoxide, nitrogen oxides, and a wide range of toxins, including lipopolysaccharides, formaldehyde, acetaldehyde, benzene, toluene, and xylenes (Dunn et al., 2004; Kleinman et al., 2009; Múgica et al., 2010; Múgica-Alvarez et al., 2012; Kumar et al., 2014; Velasco and Retama, 2017; Molina et al., 2019; Velasco et al., 2019; Caudillo et al., 2020; Zavala et al., 2020; USEPA, 2023). The high altitude and tropical climate facilitate the reception of strong solar radiation, which enhances ozone production all year (Velasco and Retama, 2017; Zavala et al., 2020) and the formation of secondary particulate matter.

The MMC children of this study were residents in the northern-industrialized and southern-residential zones. Southern Mexico City children have been exposed to significant concentrations of ozone, secondary tracers (NO₃⁻), and particles with lipopolysaccharides (PM-LPS), while northern children have been exposed to higher concentrations of volatile organic compounds (VOCs), PM_{2.5}, and its constituents: organic and elemental carbon including polycyclic aromatic hydrocarbons, secondary inorganic aerosols (SO₄²⁻, NO₃⁻, and NH₄⁺), and metals (zinc, copper, lead, titanium, manganese, nickel, chromium, and vanadium) (Dunn et al., 2004; Kleinman et al., 2009; Múgica et al., 2010; Múgica-Alvarez et al., 2012; Kumar et al., 2014; Velasco and Retama, 2017; Molina et al., 2019; Velasco et al., 2019; Caudillo et al., 2020; Zavala et al., 2020; USEPA, 2023). Across MMC, residents are exposed to toxic VOCs and polycyclic aromatic hydrocarbons (PAHs), which are complex mixtures containing over 100 compounds associated with fine particles (Múgica et al., 2010; Zavala et al., 2020). These PAHs are abundant in indoor and outdoor air, busy roadways, associated with frying oils and snacks, and a wide range of occupational exposures (Múgica et al., 2010). Historically, MMC subjects in this study have been exposed to significant concentrations of PM_{2.5} above the US EPA standards and ultrafine PM and nanoparticles (NPs) (Dunn et al., 2004; Kleinman et al., 2009; Múgica et al., 2010; Múgica-Alvarez et al., 2012; Kumar et al., 2014; Velasco et al., 2019; Caudillo et al., 2020).

¹ <http://www.r-project.org/>

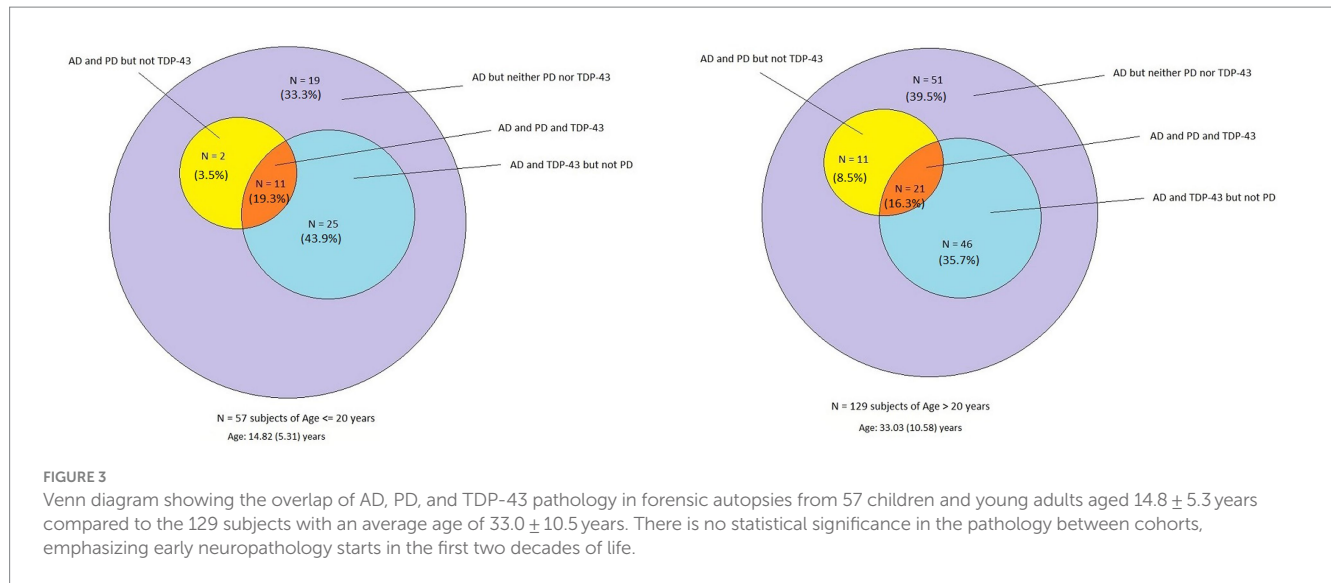

TABLE 1 The age (mean \pm SD) of MMC subjects in each diagnosis category, sex, and APOE4 status.

	#	%	Age	Sex	APOE 4#
Subjects ≤ 20 y, n:57					
AD (≤ 20)	57	100	14.82 (5.31)	48M, 9F	7
TDP (≤ 20)	36	63.15	15.21 (5.10)	30M, 6F	5
Non-TDP (≤ 20)	21	36.8	14.16 (5.73)	18M, 3F	2
PD (Age ≤ 20)	13	22.8	15.81 (5.45)	9M, 4F	2
Non-PD (Age ≤ 20)	44	77.1	14.53 (5.29)	39M, 5F	5
Subjects ≥ 21 y, n:129					
AD (≥ 21 y)	129	100	33.03 (10.58)	114M, 15F	17
TDP (≥ 21 y)	67	51.9	34.26 (11.84)	52M, 15F	9
Non-TDP (≥ 21 y)	62	48.0	32.02 (9.40)	62M, 0F	8
PD (≥ 21 y)	32	24.8	35.31 (14.40)	26M, 6F	5
Non-PD (≥ 21 y)	97	75.1	32.28 (8.95)	88M, 9F	12

3.2 Neuropathology

Supplementary Table S1 shows the cases with immunoreactivity (IR) to P-tau, amyloid- β , α -Syn, and TDP43, and in Figure 3, the distribution of P-tau and A β_{42} (AD), α -Syn (PD) and TDP43 IR for decades 1 and 2 versus 3 and 4 and their average age is shown.

Remarkably, all 186 cases exhibited AD hallmarks, and the percentage of APOE4 carriers was not statistically different, 12.2 and 13.1% for ≤ 20 -year-old subjects versus ≥ 21 -year-old subjects, respectively (Table 1). There was no statistical significance in the pathology between cohorts, emphasizing their early start in the first two decades of life. Overall, in the 186 cases, the average age of neuropathological AD was 27.4 years, TDP-43 pathology 27.6 years, and PD 29.6 years.

All 186 subjects showed P-tau in the brainstem, while diffuse amyloid cortical plaques and abnormal neurovascular units characterized young children (Figure 4). Children and young adults ≤ 20 years of age (n: 57) showed progressively more P-tau brainstem involvement, along with cortical tangles and amyloid plaques. Nuclear

P-tau was identified in neurons, glia, and endothelium throughout the brain in the first two decades of life.

3.2.1 Substantia nigra, locus coeruleus, olfactory bulb, and cerebellar neuropathology

The substantia nigra showed significant pathology at all ages, including positive P-tau neurites, numerous macrophages with neuromelanin, positive alpha-synuclein, and TDP-43 pathology (Figure 5). The neurovascular unit was damaged from infancy.

Younger than 10-year-old children exhibited pre-tangle stages a-c, 1a, and 1b, while those older than 11 years showed neurofibrillary NFTs stages I–V. P-tau location in the lower medulla sections included the reticular formation (lateral, medial, and raphe nucleus), dorsal motor neuron of the vagus (X), and spinal trigeminal nerve (V). The location of P-tau neurites, cytoplasmic P-tau, and tangles in children and teens between 11 and 20 years of age included the following: the central and periaqueductal gray, medial longitudinal fasciculus, gigantocellular reticular nucleus, dorsal motor vagal and solitary nuclei, intermediate reticular zone, reticulotegmental nucleus of the

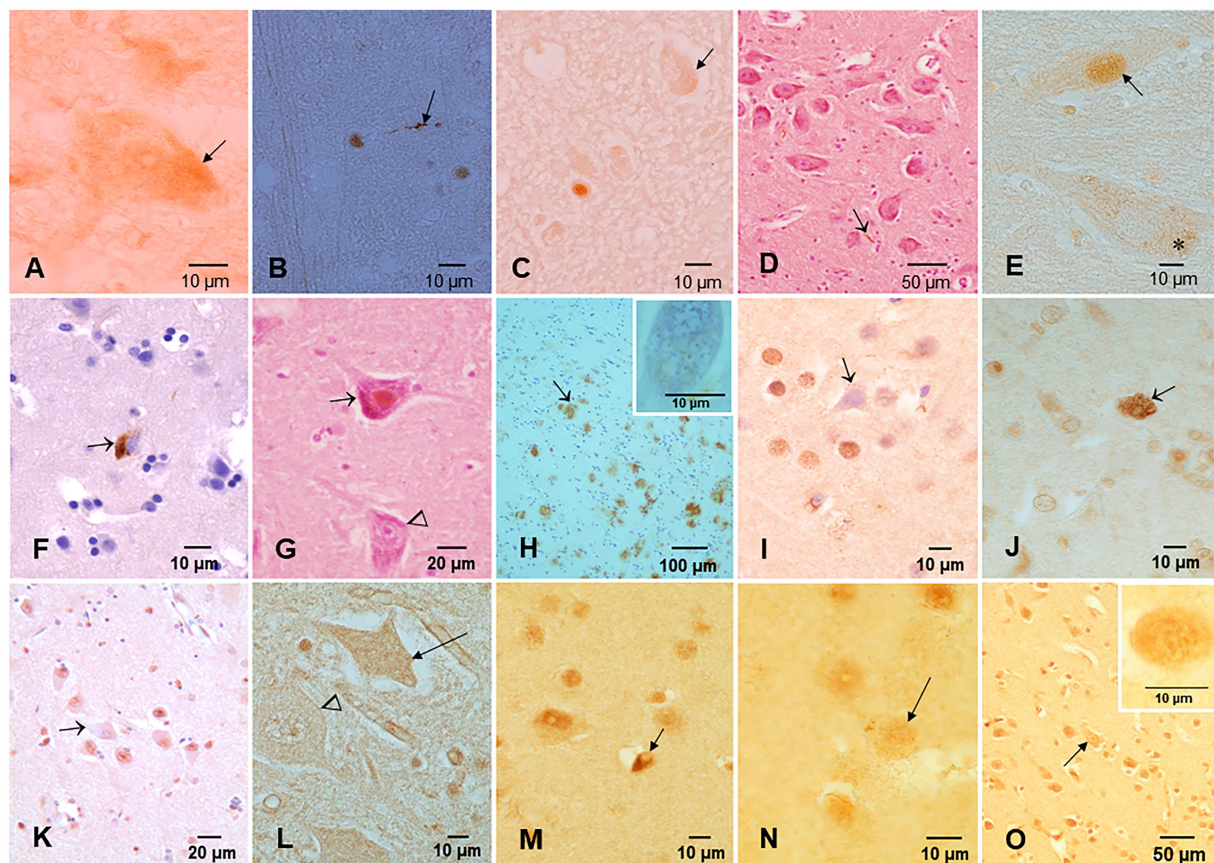

FIGURE 4

Protein aberrant pathology in MMC children and teens immunohistochemistry IHC. (A) Neuronal cytoplasmic tau (arrow) in substantia nigra of a 2-year-old boy. (B) Tau positive neurite (arrow) in an 11-month-old baby brainstem. (C) Three-year-old boy with intracytoplasmic tau (arrow) and one positive tau nucleus, indicative of DNA damage. (D) Seventeen-year-old boy with positive P-tau neurites (arrow) in substantia nigra. (E) Same child as D with P-tau in both cytoplasm (*) and nuclear (arrow) locations. (F) Twenty-year-old male with frontal P-tau neuron (arrow). (G) Thirteen-year-old female with nuclear P-tau (arrow) in contrast with a negative neuron (arrow head). (H) Eleven-year-old boy temporal cortex with numerous AB42 plaques (arrow). The insert is a neuron with Hirano bodies in the same child. (I) TDP-43 IHC in the temporal cortex of a 20-year-old with a negative nucleus (arrow), in contrast with normal positive nuclei around the pyramidal neuron. (J) Six-month-old baby TDP-43 caudate showing a neuron with strong cytoplasmic positivity (arrow), surrounded by negative nuclei in neurons. (K) TDP-43 negative IR nucleus in hippocampal neuron (arrow) surrounded by positive neurons. (L) Six-month-old baby cervical motor neurons, TDP-43, show intracytoplasmic positivity (arrow), and the adjacent motor neuron shows negative nuclei (arrow head). (M) Fourteen-year-old female, temporal cortex IHC for TDP-43, an oligodendroglia shows a coiled positive tangle (arrow) with a negative nucleus. (N) Thirteen-year-old female temporal cortex TDP-43 IHC neuron (arrow) with positive granular staining. (O) Three-year-old boy temporal cortex TDP-43 IHC nucleus negative neuron (arrow). Insert shows a convoluted temporal neuronal nucleus with faint positive staining.

pons, medial lemniscus, trigeminal-thalamic ventral tract, nucleus ambiguus, pars compacta of the substantia nigra, pedunculo-pontine nucleus, spinal trigeminal nucleus, locus coeruleus, inferior colliculus, dorsal cochlear, and vestibular nuclei (see Figures 5, 6).

3.3 Electron microscopy

Electron microscopy changes were documented in every subject in the first and second decades, and strikingly, the olfactory bulb (OB) exhibited major neurovascular unit pathology with thickening and deposition of abnormal basement membrane (BM) layers (Figure 7). Vascular and neuropil beta pleated sheet helicoidal conformation fibers were common OB findings, lipofuscin was abundant, and NPs across endothelial BMs were common. NPs with a range size of 8–66 nm in diameter were present in mitochondria (Figures 7G–I).

The cerebellum (Figures 8A–M) was particularly involved by NVU pathology and strikingly by ECs erythrophagocytosis (Figure 8F), similar to the one described for the OB. The presence of NPs was significant in mitochondria, in relation to heterochromatin and in cytoplasmic lysosomal bodies (Figures 8I–M).

Fetal brains postnatal weeks 12–15 and their placentas (Figure 9) exhibited NPs in nuclei and cytoplasm from ECs, glial, and neuronal precursors (Figures 9F–I). The transfer of NPs from fetal erythroblasts was documented to fetal brain ECs (Figures 9C–E), while the maternal RBC transferred NPs to the fetal placental side (Figure 9J) and fetal Hofbauer cells were loaded with NPs (Figure 9K).

3.4 EDX findings

EDX in individuals ≤ 20 years exhibited a wide spectrum of metals, metalloids, and non-metal elements, including Cesium (Ce),

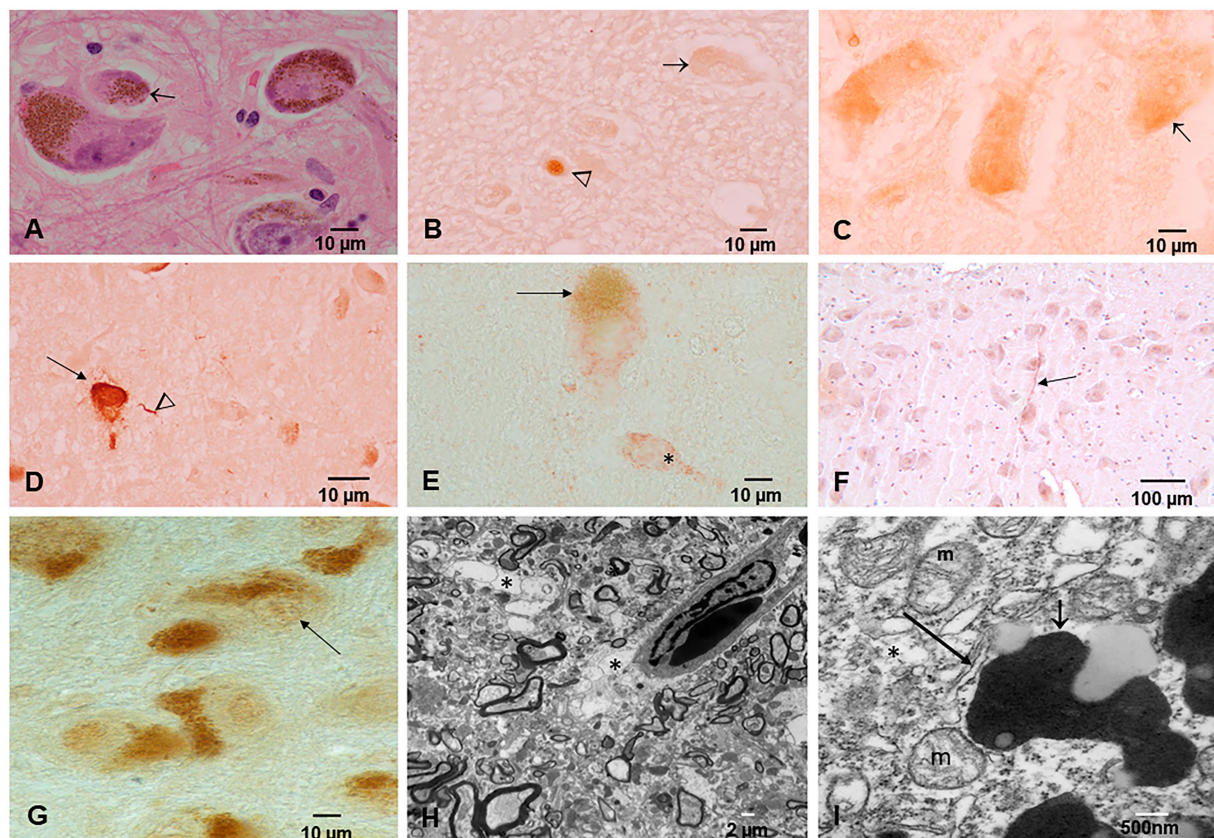

FIGURE 5

Substantia nigra (SN) neuropathology. (A) Macrophages packed with neuromelanin (arrow). HE staining. (B) P-tau nuclear (arrowhead) and cytoplasmic (arrow) in a 3-year-old. (C) Two-year-old neurons with abundant P-tau intracytoplasmic (arrow). (D) Forty-year-old male with neuronal P-tau tangles (arrow) and numerous P-tau positive neurites (arrowhead). (E) Thirty-two-year-old female neurons IHC for alpha-synuclein (red product). The * neuron exhibits red cytoplasmic α -Syn but very little neuromelanin pigment. (F) Thirteen-year-old female IHC for TDP-43 with a positive neurite (arrow). (G) Forty-four-year-old male TDP-43 IHC negative nuclear staining. (H) SN electron microscopy $\times 5,000$; the perivascular neuropil is fragmented and vacuolated (*) with damage to the neurovascular unit. (I) SN EM $\times 50,000$; neuromelanin (short arrow) with abundant NPs is seen surrounded by dilated endoplasmic reticulum (long arrow) and abnormal mitochondria (m).

W (tin), Ti, Ni, Hg, Fe, Cu, Zn, Si, Na, P, and C. Figure 10 show the metal and metalloid profiles in individual UFPM/NPs in caudate neural and vascular cells analyzed by EDX.

The spectrum of metal, metalloid, and natural NPs elements is illustrated in the OB and frontal cortex of MMC teens in Figures 11–13.

We are currently working on brain MRI volumetric studies in NE MMC children and young adults. We are documenting frontoparietal and cerebellar atrophy in teens residing less than 100 m from high-traffic heavy diesel vehicles (Figure 14).

4 Discussion

The key novel element of our research is the identification of the overlapping neuropathological hallmarks of fatal diseases, including AD, PD, FTLD, and ALS, in the first two decades of life in MMC residents. Twenty-two million people are being involuntarily exposed to high concentrations of $PM_{2.5}$, including UFPM and NPs, throughout their lives, starting *in utero*. The complex atmospheric, occupational, and indoor lifelong exposures to highly neurotoxic pollutants complicate the neuropathological, nanotoxicological, cognitive, and neuropsychiatric clinical spectrum. Our findings are not isolated and

ought to be examined in relationship with clinical, cognitive, brain volumetric MRIs and spectroscopies, sleep disturbances, brainstem auditory evoked potentials, olfactory alterations, and systemic and neural inflammation in MMC children and young adults (Calderón-Garcidueñas et al., 1995, 1996, 1997, 2008a,c, 2010, 2011, 2015a,b, 2019a,b, 2020b, 2022b).

All MMC children and young adults ≤ 20 years exhibited neuropathological hallmarks of fatal neurodegenerative diseases. The combination of AD + PD+/or TDP43 pathology is present in 14.8 ± 5.3 years children, which certainly obligates us to check carefully what type of emissions these young people were exposed to.

The complexity of the MMC atmosphere has been studied in the last three decades (Dunn et al., 2004; Kleinman et al., 2009; Múgica et al., 2010; Múgica-Alvarez et al., 2012; Kumar et al., 2014; Velasco and Retama, 2017; Molina et al., 2019; Velasco et al., 2019; Caudillo et al., 2020; Zavala et al., 2020; Gustin et al., 2023), and pollutants have changed during this period (Dunn et al., 2004; Múgica et al., 2010; Múgica-Alvarez et al., 2012; Morton-Bermea et al., 2014; Velasco et al., 2019). Platinum (Pt) has been increasing in MMC $PM_{2.5}$ (Morton-Bermea et al., 2014), and the increment is associated with the abrasion and deterioration of automobile catalysts; about five million vehicles in MMC use catalytic converters.

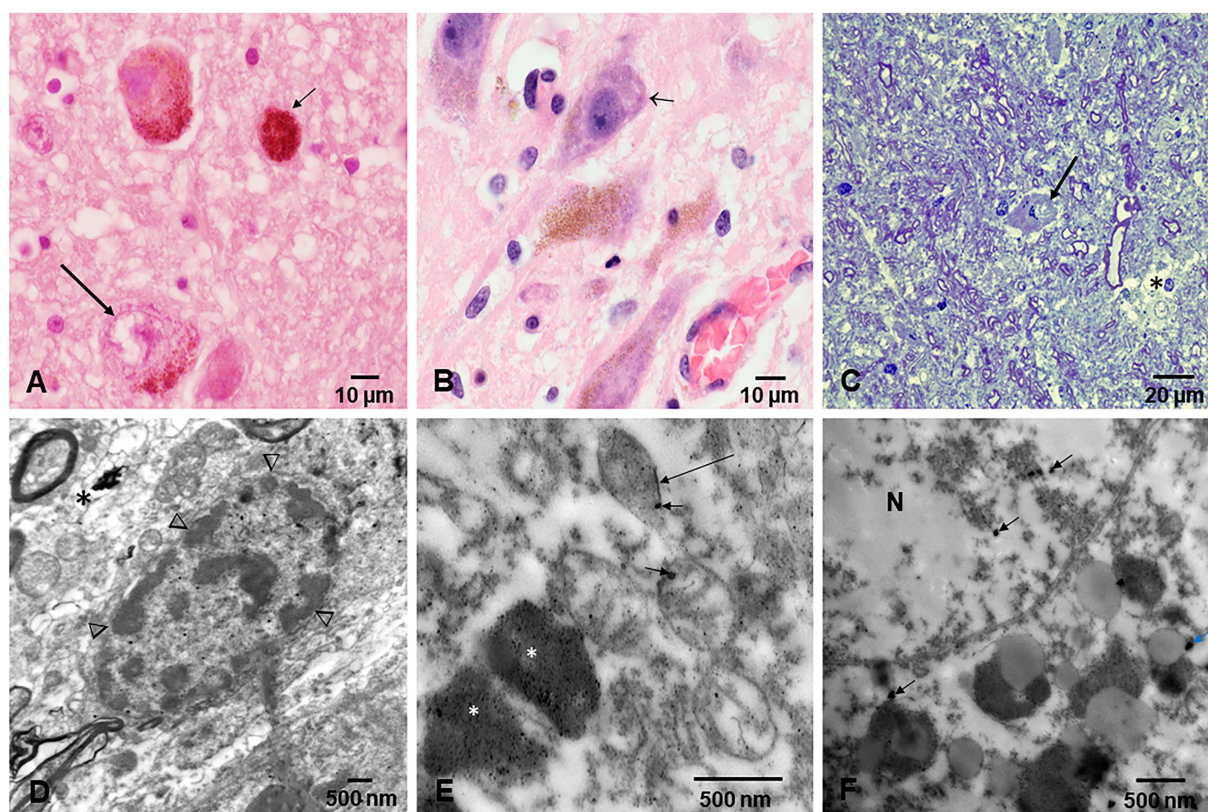

FIGURE 6

Locus coeruleus. (A) Thirteen-year-old female, the long arrow points to a partially degranulated neuron, while the small arrow shows a macrophage packed with neuromelanin close to a neuron. (B) Forty-year-old male with partially degranulated neurons (arrow) and surrounding macrophages. (C) Electron micrograph, Toluidine blue staining showing a neuron (arrow), and vacuolated, fragmented neuropil (*). (D) EM of a neuron with clumps of heterochromatin across the nuclear membrane (arrowheads) and surrounded by loose neuropil (*). (E) EM $\times 25,000$ showing neuromelanin (*) containing numerous NPs, while mitochondria are abnormal and exhibit spherical NPs (short arrow) or nanorods (long arrow). Some of these nanorods contain titanium. (F) EM $\times 83,300$ an abnormal nuclear matrix (N) containing NPs (short arrows) and numerous lysosomal bodies with NPs.

The finding of lanthanum (La), cerium (Ce), and praseodymium (Pr) NPs is very interesting (Xu and Qu, 2014; Sadhu et al., 2016; Danmaliki and Saleh, 2017; Chen et al., 2019, 2023; He et al., 2019; Kumar et al., 2020; Morel et al., 2020; Guzman et al., 2022; Jubeer et al., 2023) given that these combinations of rare earth elements (REEs) are widely used in industry and are present in sunscreens, cosmetics, fiber optic cables, chemical and mechanical polishing, aircraft engines, welder's and glass blower's goggles, flints for lighters, and wood coating industry, and penetrate all biological barriers (Xu and Qu, 2014; Sadhu et al., 2016; Danmaliki and Saleh, 2017; Chen et al., 2019, 2023; He et al., 2019; Kumar et al., 2020; Morel et al., 2020; Guzman et al., 2022; Jubeer et al., 2023). Potentially very relevant to our findings of a combination of lanthanides and magnetic NPs is the fact that ZnFe_2O_4 nanotubes are a viable sorbent for dispersive micro-solid phase extraction of the trivalent ions of rare earth elements (Chen et al., 2019) and the combination of Pr with common Mn NPs gives rise to an incoherent spin reversal due to competition between the neighboring spins undergoing antiparallel to parallel spin rotations (Sadhu et al., 2016). The structure–property parallelism was cross-checked with the A-site vacant $\text{Pr}_{0.9}\text{Mn}_{0.3}\text{O}_{3.2}$ NPs in the study by Sadhu et al. (2016) reflecting the crystal structure as a function of temperature. Lanthanides Ln^{3+} ions possess common and stable oxidation states except Ce^{4+} , for which the f orbital is empty: 4f

electron configurations determining magnetic moments, magnetic susceptibilities, and electronic relaxation time of Ln^{3+} ions (Kumar et al., 2020) of great importance for magnetic NPs occupying key neural organelle, such as mitochondria.

The presence of lanthanides and heavy metal NPs, including Pt, Ti, Ag, Hg, Cd, Cr, Ni, and V, with a great variety of applications in material sciences, chemical industry, agriculture, biomedicine, coatings, phosphors, nanophosphors, and doped phosphorous NPs, plastics, nanofibers, nanowires, catalysts for automobile exhaust-gas treatments, oxidative coupling of methane and water-gas shift reaction and textiles, and as ignition elements in lighters and torches makes them a hazardous public health issue (Xu and Qu, 2014; Sadhu et al., 2016; Danmaliki and Saleh, 2017; Chen et al., 2019, 2023; He et al., 2019; Kumar et al., 2020; Morel et al., 2020; Guzman et al., 2022; Jubeer et al., 2023). The study by Morel et al. (2020) regarding CeNPs at the transcriptomic level, specifically affecting algal motility, is very concerning for humans. Morel and collaborators emphasized the Ce NPs cell motility and organization impact in algae, supporting that bioavailability was different for ionic and particulate forms of Ce, and thus, extensive characterization is necessary to interpret complex exposures examining the biological effects of engineered nanomaterials. Transcriptomic studies are certainly needed to study neural cells exposed to NPs.

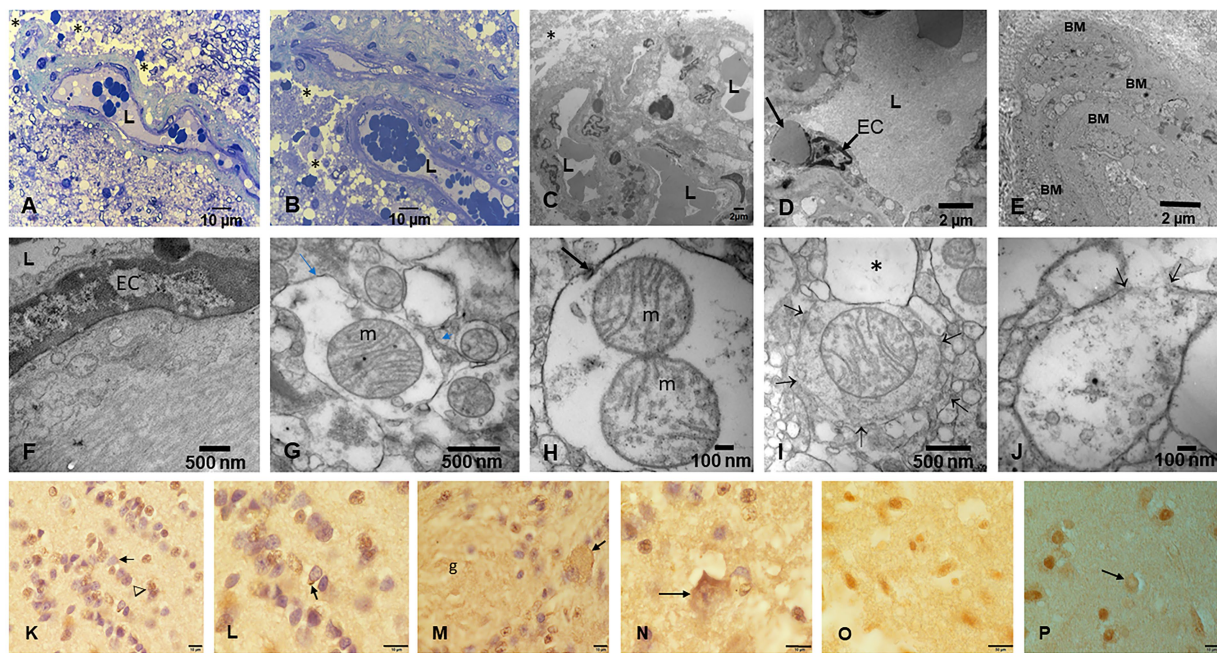

FIGURE 7

Olfactory bulb (OB) and entorhinal cortex. (A) Fourteen-year-old female, toluidine blue 1 μm showing an arteriolar vessel with thickening of the basement membranes. L is the vessels' lumen and * shows the perivascular vacuolization and fragmentation of the neuropil. (B) Same child as A, the neurovascular unit damage (*) is extensive throughout the OB. (C) Electron micrograph $\times 3,000$ OB in a 17-year-old male resident in a NE very polluted MMC area shows the abnormal basement membranes in this cluster of vessels. (D) Same child as in C, OB vessel showing a typical finding of both OB and cerebellum, the erythrophagocytosis of NPs loaded red blood cells (arrow) by ECs. (E) The onion bulb arrangement of OB vessel basement membranes is a very common finding in children and young adults. This is a 14-year-old girl resident in a polluted industrial MMC area. (F) Same 14-year-old with beta-amyloid sheets in OB, EM $\times 42,500$. This child had extensive A β 42 IHC positivity in the OB, frontal, and temporal cortex. (G) Twenty-four-year-old male OB, EM $\times 83,300$, showing mitochondria with abnormal cristae and NPs surrounded by a double membrane lysosome-autophagy structure. (H) Same subject EM $\times 133,000$ with two abnormal mitochondria (m) in a lysosome autophagic structure (arrow). Please notice the cellular debris inside the lysosome. (I) Fifteen-year-old-male OB, EM $\times 83,300$, a lysosomal autophagic structure, note the adjacent empty double membrane structures (*). (J) Same 15-year-old as in I, OB, EM $\times 167,000$, a large autophagic lysosome with debris and one combustion NP. The arrows show a breakdown of the double membrane. (K) Twenty-year-old male IHC OB, TDP-43 granule neurons—the most abundant inhibitory neurons—with negative nuclear staining (arrow), contrasting with positive ones (arrowhead). (L) OB Granule cells with positive TDP-43 tangles (arrow). (M) Glomerular OB region, TDP-43 IHC, same 20-year-old as K and L. GABAergic periglomerular interneurons with negative nuclei and positive staining against the plasma membrane (arrow). (N) TDP-43 positive cytoplasmic staining in a periglomerular neuron (arrow). (O) Thirty-nine-year-old male, anterior olfactory nucleus in the transition zone of the OB to the olfactory peduncle, IHC TDP-43, showing negative and positive neuronal nuclear staining. (P) Twenty-one-year-old male, TDP-43 IHC entorhinal cortex with one neuron showing cytoplasmic positive TDP-43 and a negative nucleus (arrow).

The presence of specific combustion, friction, and rare metals across the MMC and their seasonal variations are very relevant to the complex MMC quadruple aberrant pathology, and defining the brain NPs profiles according to residency within the 3,037 sq. mi will support the impact of industrial pollution, open-air trash, electronic waste, diesel NPs sources, as well as volcanic/agricultural and wildfire emissions from adjacent states and implement protective measures for highly exposed, marginalized MMC residents (McGuinn et al., 2020; Hurtado-Diaz et al., 2021; Servan-Mori et al., 2022; Wildfire Smoke Shrouds Mexico City, n.d.).

Given that the overlap of the neurodegenerative pathologies we see in MMC children are reported both in unimpaired and cognitively impaired older populations (Wakisaka et al., 2003; Kovacs et al., 2013; Boyle et al., 2018; Nag et al., 2018; Wennberg et al., 2019; Karanth et al., 2020; Robinson et al., 2023), early neurotoxic environmental factors must be identified, and preventive interventions executed in highly exposed populations. Moreover, early identification of pre-symptomatic stages, the definition of early progression and heterogeneity of the quadruple neurodegenerative hallmarks, and the contribution of brain structural changes to early neuropsychiatric

symptoms need to be described (Benatar et al., 2023; Busy et al., 2023; Butler Pagnotti et al., 2023; Kapustin et al., 2023; Manca et al., 2023; Montero-Calle et al., 2023; Russell and Rohrer, 2023; Ulugut et al., 2023; Young et al., 2023).

The presence of NPs composed of metal, metalloid, and natural elements, associated with structural alterations of key organelles, is a major finding in brain and vascular cells in highly exposed MMC children (Calderón-Garcidueñas et al., 2008b, 2016, 2017, 2018, 2019c, 2022a,c). NPs are ubiquitous in the MMC atmosphere, omnipresent in public transport, and their composition coincides with key emission sources within the city (Dunn et al., 2004; Múgica et al., 2010; Múgica-Alvarez et al., 2012; Kumar et al., 2014; Calderón-Garcidueñas et al., 2019c; Velasco et al., 2019; Caudillo et al., 2020; Gustin et al., 2023). Moreover, NPs identified in the MMC atmosphere are also identified in brain tissues from 12- to 15-week-old fetuses and infants, teens, and young adults (Calderón-Garcidueñas et al., 2017, 2019c, 2022a) raising the question of their role in a number of pathological processes. These include the formation of aberrant overlapping proteins, the extensive structural subcellular nano neuropathology, CSF abnormalities, significant MRI-verified brain

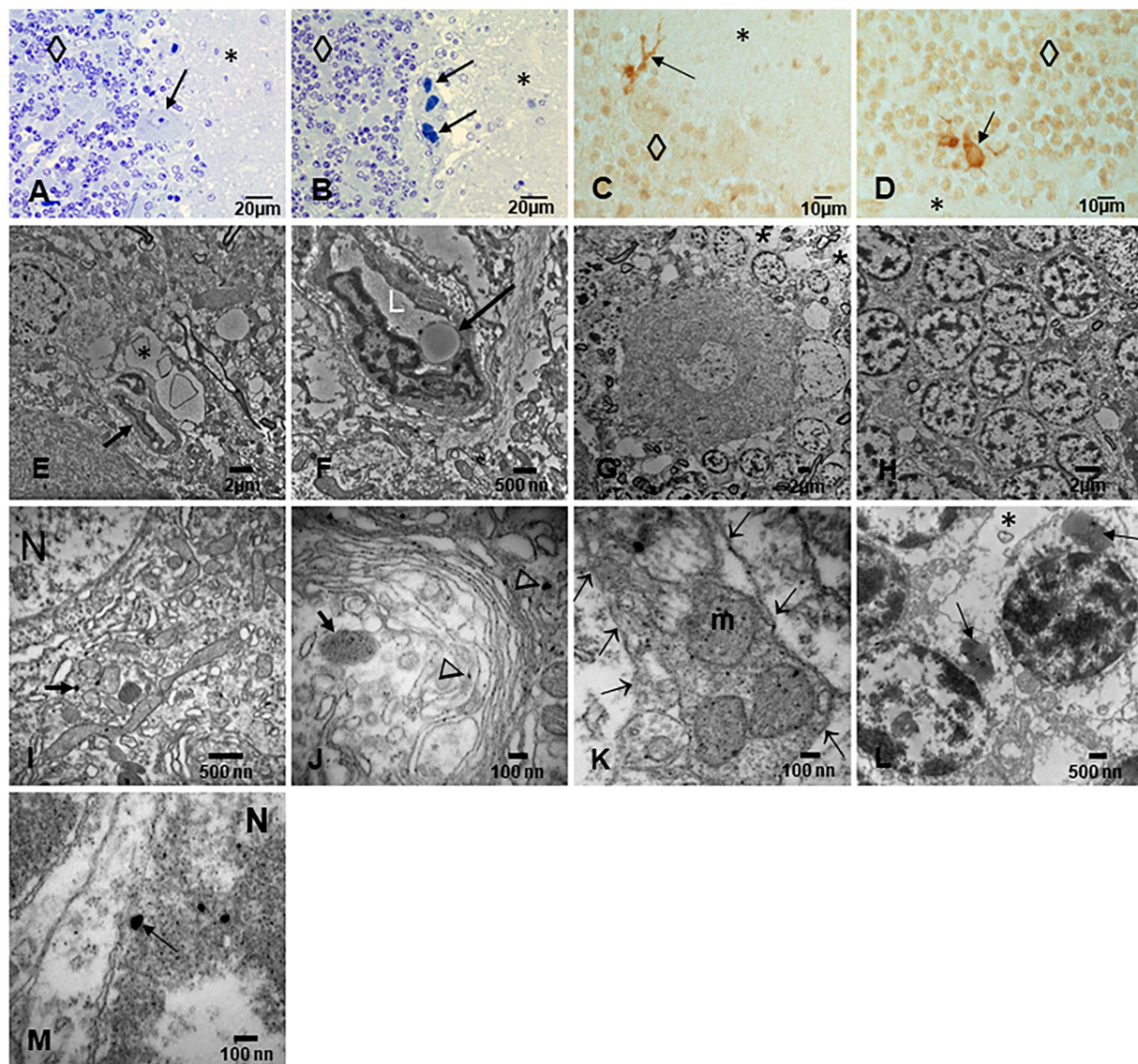

FIGURE 8

Cerebellum. (A) Toluidine blue 1 μm slide sections showing neocerebellum, left flocculonodular lobe, Purkinje cell (arrow), molecular layer (*), and granular layer (\diamond). (B) Six-month-old resident in MMC with a clustering of arteriolar blood vessels at the Purkinje cell layer (arrows), note the vacuolization of the perivascular spaces in the molecular layer (*). (C) Six-month-old baby, TDP-43 IHC lateral hemisphere, note the positive TDP-43 dendrite swellings (arrow) at the Purkinje cell layer. (D) In the same child, a TDP-43 positive tangle in a Golgi inhibitory interneuron (arrow), the nucleus is negative. (E) EM $\times 5,000$ neo cerebellar cortex with a blood vessel surrounded by a vacuolated perivascular space (arrow) and multiple vesicular spaces in the neuropil (*). (F) EM $\times 15,000$. RBC Erythrophagocytosis is shown in this EC (arrow). Note the extensive damage to the neurovascular unit. (G) EM $\times 3,000$. Purkinje cell surrounded by granular cells and focal areas (*) of vacuolated neuropil. (H) EM $\times 5,000$, granular cells with slight variation in the nuclear distribution of heterochromatin. (I) EM $\times 30,000$. Purkinje cell nucleus at the upper left showing intranuclear NPs, also seen in mitochondria (arrow). (J) EM $\times 80,000$. Purkinje cell cytoplasm with NPs in dilated endoplasmic reticulum (arrowheads), Golgi and in isolated lysosomes (arrow). (K) EM $\times 80,000$ Cluster of abnormal mitochondria (m) with NPs surrounded by a double membrane fragmented (arrows) structure. (L) EM $\times 15,000$ granular neurons containing lysosomes with numerous NPs (arrows). Note the * neuropil vacuolization around them. (M) EM $\times 50,000$ the granular neuron nucleus with round NPs (arrow) in association with heterochromatin and a breakdown of the nuclear membrane.

volumetric changes, systemic inflammation, and the multiple cognitive, auditory, olfactory, gait, and equilibrium disturbances documented in MMC young residents (Calderón-Garcidueñas et al., 2008c, 2015a, 2019a,b,c, 2020b, 2022a,b,c; González-Maciel et al., 2017).

The study by Hurtle et al. (2023) demonstrated that magnetic, metal, and metalloid NPs have the capacity to disrupt the highly coordinated process of liquid–liquid phase protein separation, thereby giving rise to unique and disease-specific biochemical protein

signatures and abnormal protein depositions starting in childhood. As pointed out by Hurtle et al. (2023) examining biomolecular phase transitions will help our understanding of the molecular mechanisms mediating toxicity across diverse neurodegenerative diseases with NPs as a common denominator (Kovacs et al., 2013; González-Maciel et al., 2017; Calderón-Garcidueñas et al., 2018, 2019c; Wennberg et al., 2019; Karanth et al., 2020).

Redox-active, strongly magnetic, combustion, and friction-derived NPs are abundant in MMC air pollution, and AD continuum

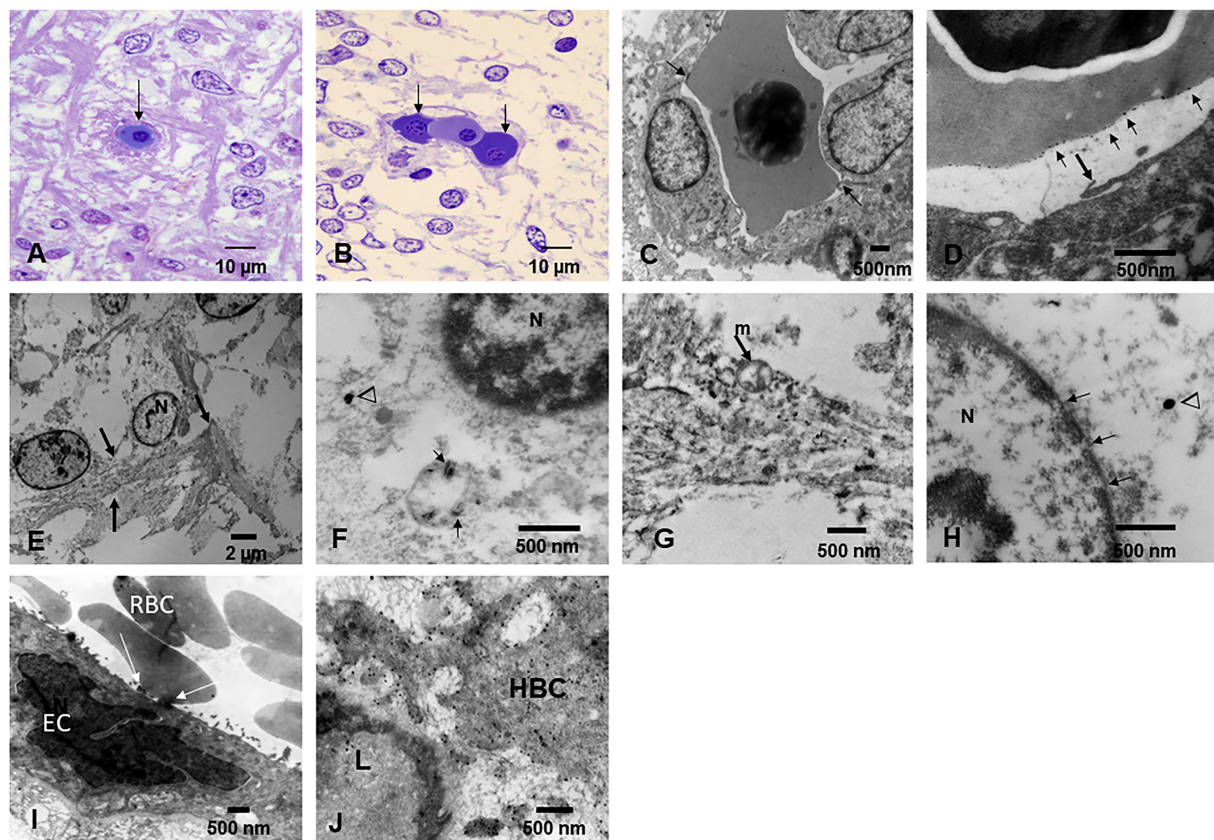

FIGURE 9

Fetal brain and placentas. (A) Fetal brain 12 weeks, Toluidine blue $1\mu\text{m}$ sections. The central capillary contains an erythroblast—the ones that transport NPs. Note the fibers crossing in several directions in the primitive neuropil. (B) Fetal brain cortex with a capillary containing three erythroblasts in different stages of maturity. (C) EM $\times 25,000$. A fetal brain capillary is occupied by an erythroblast. The arrows point to the contact surface between the erythroblast and the ECs, the place where the transfer of NPs takes place. (D) The fetal brain-activated ECs send filopodia (arrow) toward the erythroblast surface. (E) EM $\times 83,300$ likely primitive glial fibers (arrows) crossing the loose neuropil. (F) EM $\times 50,000$. A likely primitive neuron showing a small mitochondrion containing nanorod structures (arrows) and free in the cytoplasm spherical NPs (arrowheads) are identified. The nucleus is labeled N. (G) EM $\times 58,000$. Cell processes of a likely radial glial cell containing numerous NPs inside mitochondria and intermingled with radial glial filaments. (H) EM $\times 83,300$. Neuronal primitive cell with spherical NPs (arrowhead) and a nucleus (N) with fragmented nuclear membrane (arrows). (I) EM $\times 25,000$. Fetal placenta with maternal RBC, transferring NPs at the point of contact (white arrows). Note the podocytes' luminal ECs activity. (J) EM $\times 58,000$ Hofbauer cell (HBC) cytoplasmic processes loaded with NPs are seen adjacent to a fetal placenta blood vessel (L lumen).

children and young MMC adults have higher numbers of brain NPs versus clean air controls (Calderón-Garcidueñas et al., 2019c). NPs surface charge, dynamic magnetic susceptibility, iron content, and redox activity contribute to ROS generation, NVU, mitochondria, and endoplasmic reticulum (ER) damage and are catalysts for protein misfolding, aggregation, and fibrillation (Calderón-Garcidueñas et al., 2019c). Although superparamagnetic iron oxide NPs (SPIONs) (Wolf et al., 2023) respond to external magnetic fields and are involved in cell damage by agglomeration/clustering, magnetic rotation and/or hyperthermia have been central to our cell damage knowledge in magnetic NPs, and the path mechanisms involving neural NPs damage are extensive (Hu et al., 2011; Mohammadipour et al., 2014; Jung et al., 2019; Li and Tang, 2023; Liu et al., 2023; Srikanth Vallabani et al., 2023; Tang et al., 2023; Wang et al., 2023). To compound the problem, since we are all continuously exposed to polymeric materials, nanoplastics capable of crossing the BBB and the GI barriers have to be included in the brain toxicity list (Kopatz et al., 2023; Zhao et al., 2023; Ziani et al., 2023). In addition, of deep interest for highly exposed subjects with

damaged neurovascular units—in a similar fashion to metal NPs—the composition of the biomolecular corona surrounding the plastic nanoparticles is key for BBB passage, and cholesterol molecules enhanced their uptake (Kopatz et al., 2023; Zhao et al., 2023; Ziani et al., 2023).

It is becoming clear that MMC residents have targeted brain areas, as described in our brain MRI's young adult results showing significant caudate and cerebellar atrophy (Calderón-Garcidueñas et al., 2022b) in keeping with their extensive electron microscopy pathology and the accumulation of magnetic NPs in these locations (Calderón-Garcidueñas et al., 2022a). Moreover, for MMC residents, we could link their residency with specific EDX profiles applicable to the highly industrialized and polluted NW and NE areas.

Given our brain MRI and clinical, cognitive, and forensic pathology results in MMC, it is urgent to have non-invasive biomarkers to identify children and young adults with AD/PD/TDP-43 early markers. Importantly, we should include clean air controls in our research studies. Such controls are missed in

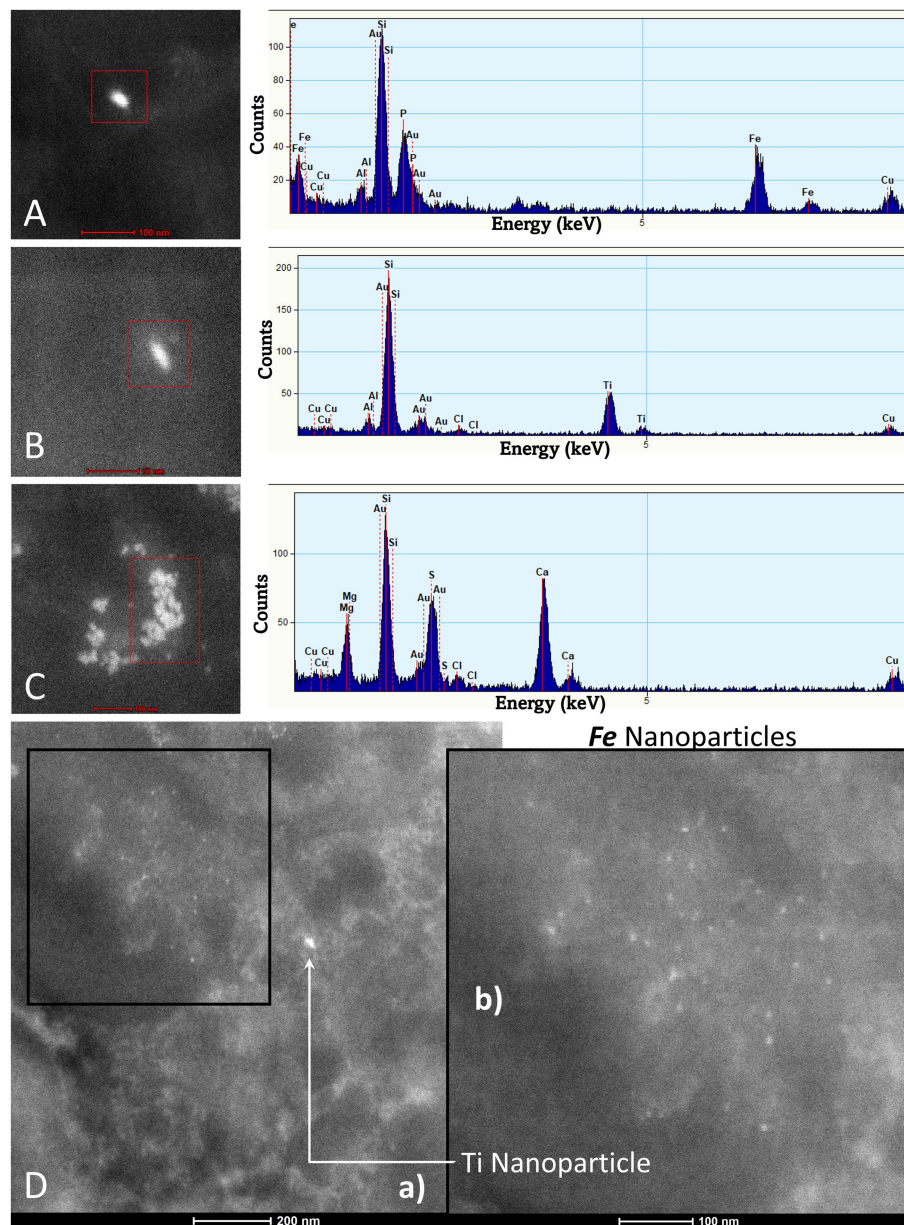

FIGURE 10

TEM Z-Contrast technique, NPs are documented in the caudate head from a 21-year-old male through EDX that shows the element's peak. In (A–C), it is confirmed that the presence of NPs composed of Fe, Ti, and Ca is common, while the other elements appearing in the spectra are part of the matrix embedding the tissue. Fe (10 nm) and Ti (25 nm) NPs are shown in (D). The presence of Au and Cu is due to the materials from the Au grids.

United States epidemiological brain MRI studies, mostly done in large cities with historically significant air pollution. Thus, current longitudinal brain volumetric studies in the USA and across the globe do not provide data that compare brain structures between residents in relatively non-polluted and significantly polluted environments (Frangou et al., 2022). Moreover, as toxicologists, we have a serious problem, given that the atmosphere varies from city to city (and many times within the same city), and a proxy such as $PM_{2.5}$ is not telling us about the chemical gestalt to which we are exposed—including nanosized pollutants—thus, comparisons between cohorts from different cities, in different countries, are meaningless.

4.1 Summary

1. We need unbiased, well-trained, multidisciplinary groups, with access to state-of-the-art tools, instruments, and hospitals to do the needed research. Research in Mexico is constrained to an agenda that is not preventive, is not motivated to regulate heavy diesel vehicles, and has no viable health-accessible infrastructure.
2. Exposures to high concentrations of $PM_{2.5}$ and UFPM/NPs likely play a significant role from intrauterine life onwards in the development of neurodegenerative processes. Early identification of pre-symptomatic stages, the definition of early

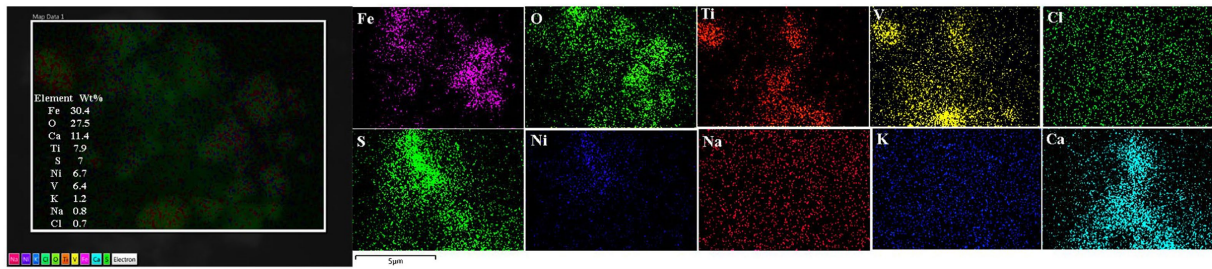

FIGURE 11
Olfactory bulb in a thirteen-year-old female resident in Northeast MMC, showing the common EDX spectrum of Fe, V, Ni, and S characteristic of industrial areas. Iron, oxygen, calcium, and titanium predominated in this sample. Chemical mapping showed the regions of Fe, O, Ti, V, and Ca are observed in the analyzed particle.

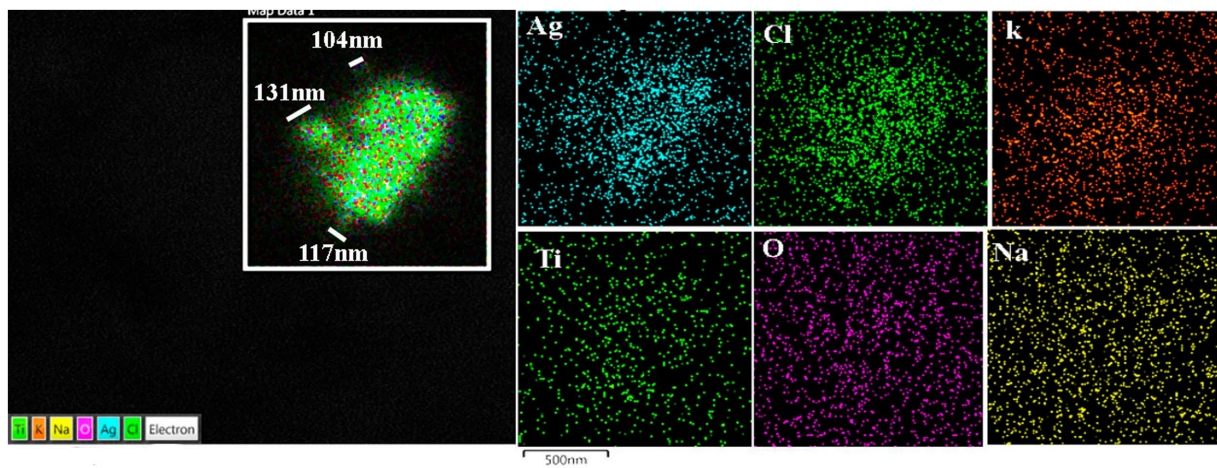

FIGURE 12
Prefrontal cortex in the same 13-year-old child as in Figure 11. Please notice the association of Ti with Ag in highly exposed NE children. MMC NE children have extensive brain frontal–parietal atrophy in MRI (please see Figure 14).

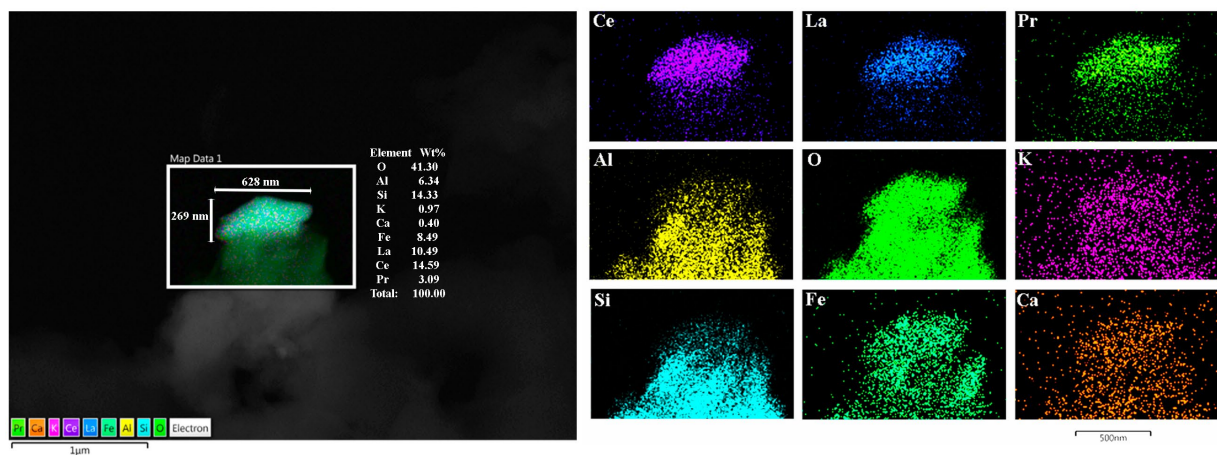

FIGURE 13
Frontal motor cortex Brodmann 4 in a 13-year boy, the presence of Lanthanum (La), Cerium (Ce), and Praseodymium (Pr) is associated with Fe, Al, and Si is striking. Ferrocerium is an alloy primarily composed of Fe, Ce, La, Nd, Pr, and Mg and is used widely in industry because of its pyrophoricity properties.

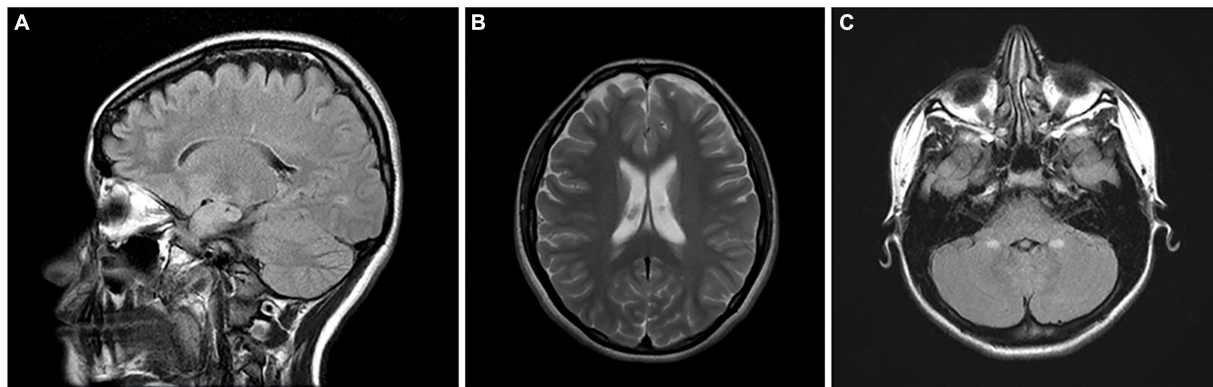

FIGURE 14

Brain MRIs in NE Mexico City children. (A) FLAIR sagittal brain image in a 14-year old shows the frontoparietal atrophy and white matter hyperintense lesions. (B) FLAIR coronal image in same child as (A) shows the ventricular enlargement and the bilateral frontoparietal atrophy. The child on (C) showed symmetrical cerebellar gliotic lesions associated with mild frontal parietal atrophy (not shown). Neurological findings included cerebellar gait and equilibrium alterations and cognitive impairment.

progression and heterogeneity of the quadruple neurodegenerative hallmarks, and the contribution of brain structural changes to early neuropsychiatric symptoms must be made in MMC residents. The need for non-invasive biomarkers to identify children and young adults with AD/PD/TDP-43 early markers is urgent.

3. There is an overlap of AD, PD, and TDP-43 pathology in highly exposed MMC children and young adults, and the overlap is similar to the one shown in USA elderly subjects five to seven decades later (Kovacs et al., 2013; Wennberg et al., 2019; Karanth et al., 2020; Robinson et al., 2023). Moreover, AD hallmarks are present in 100% of the MMC forensic autopsy population starting at age 6 months to 40 years, which brings two critical issues to the discussion: 1. What is the pollutant exposure threshold for neurodegeneration? and 2. Since these young people did not have extra-neural gross and light microscopy pathology, comorbidities are unlikely to play a role in their brain pathology.

Equally critical is the fact that TDP-43 pathology was the second most frequent finding in young MMC residents. Thus, we should think of FTLN in the setting of cognitive impairment in MMC subjects, along with AD. It is remarkable that ALS is a rare disease in Mexico (Olivares et al., 1972; Martínez et al., 2011, 2020; Brown et al., 2021; López-Hernández et al., 2021) with a small series (Martínez et al., 2011) of Mexican patients (n:61), mostly male (1.8: 1M:F), with a young mean age at the onset of 47.5 ± 10.5 years and a median interval from onset to diagnosis of 12 months. Spinal onset occurred in 66% of patients and an overall mean survival from onset of 68.6 months. Brown et al. (2021) estimated ALS prevalence and incidence in 22 countries across Europe, North America (United States and Canada), Latin America (Argentina, Brazil, Colombia, Mexico, and Uruguay), and Asia. The pooled prevalence rates and incidence rates were 6.22 and 2.31 for Europe, 5.20 and 2.35 for North America, and 3.41 and 1.25 for Latin America, respectively. In Mexico, ALS molecular genetics studies are scarce (Cervantes-Aragón et al., 2019), and there is also a failure to diagnose FTLN, so efforts are on the way to do proper diagnosis (Ibanez et al., 2021).

4. The relationship between air pollution, academic achievement, sleep disorders, neurodegeneration, depression, and suicide (ENLACE, 2013; Calderón-Garcidueñas et al., 2018, 2019b, 2020a, 2022a,b,c, 2023a,b; Gutiérrez-Pulido et al., 2020; Casas-Muñoz et al., 2023; García-Dolores et al., 2023; OECD, 2023a,b,c) ought to be a study focused on highly polluted urban centers. It is clear that academic achievement is low for Mexican children. For example, in 2006, 78.7% of elementary school children performed poorly in reading and 82.4% in mathematics (ENLACE, 2013).

In 2023, the Organization for Economic Cooperation and Development (OECD)—a forum of 41 democracies with market-based economies collaborating to develop policy standards to promote sustainable economic growth (OECD, 2023a,b,c) reported Mexican students' mathematical performance for Program for International Student Assessment (PISA) (mathematical literacy of a 15-year-old to formulate, employ, and interpret mathematics in a variety of contexts to describe, predict, and explain phenomena), and reading performance (the capacity to understand, use, and reflect on written texts to achieve goals, develop knowledge and potential, and participate in society) ranked 37 out of 41 countries (OECD, 2023a,b).

Mexico underperforms the average in income, jobs, education, health, environmental quality, social connections, safety, and life satisfaction (OECD, 2023c). Adolescents in MMC have a high prevalence of conduct problems, depression, obsessive-compulsive disorder, live sexual violence, physical violence, negligence, bullying, and a mental health diagnosis in a family member as predictors of mental health problems and suicidal behavior (Calderón-Garcidueñas et al., 2020a; Casas-Muñoz et al., 2023; García-Dolores et al., 2023). For children and teens residing in MMC, there is an ongoing compromised, long-term educational and employment outcome into adulthood. As we put forward in our 2020 publication (Calderón-Garcidueñas et al., 2020a), the in-progress neurodegeneration in young MMC urbanites associated with suicide before COVID (Calderón-Garcidueñas et al., 2018) likely is playing a role in the increased suicide rates during COVID.

5. Quadruple abnormal neural proteins starting in infants and progressing as the subjects remain in the polluted environment should be concerning for health authorities as it has economic,

academic, judicial, and social impacts for millions of people residing in such places. The health crisis in MMC is serious, and the cost–benefit ratio is in favor of acting. We need to protect public health from deadly UFPM and industrial NPs. We need accurate UFPM and NPs measurements, precise instruments, trained researchers, and guidelines to select the pollutants that we ought to be measuring. The problem of human exposure to particle pollution is solvable. We are knowledgeable about the main emission sources and the technological options to control them.

What are we waiting for?

Data availability statement

The datasets for this study can be found in [Supplemental Table 1](#). Further enquiries can be directed to the Corresponding Author.

Ethics statement

The studies involving human participants were reviewed and approved by the University of Montana, Missoula, IRB# 206R-09 and IRB#185-20 for the Protection of Human Subjects in Research. Written informed consent to participate in the clinical study was provided by the participants/participants legal guardians.

Author contributions

LC-G: Conceptualization, Data curation, Formal analysis, Funding acquisition, Investigation, Methodology, Project administration, Resources, Supervision, Validation, Visualization, Writing – original draft, Writing – review & editing. ES: Visualization, Writing – review & editing. RT-J: Air pollutant analysis, Investigation, Formal analysis, Writing – review & editing. JH-L: Conceptualization, Formal analysis, Investigation, Resources, Writing – review & editing. MA-M: Formal analysis, Investigation, Methodology, Resources, Writing – review & editing. AG-M: Data curation, Formal analysis, Resources, Supervision, Validation, Writing – review & editing. RR-R: Data curation, Formal analysis, Investigation, Resources, Writing – review & editing. BP-G: Conceptualization, Formal analysis, Resources, Supervision, Writing – review & editing. HS-P: Data curation, Formal analysis, Investigation, Methodology, Resources, Writing – review & editing. ST-C: Data curation, Formal analysis, Investigation, Methodology, Resources, Writing – review & editing. AR-G: Conceptualization, Investigation,

Methodology, Resources, Writing – review & editing. IL: Conceptualization, Investigation, Resources, Writing – review & editing. CG-M: Formal analysis, Investigation, Resources, Writing – review & editing. RD: Conceptualization, Formal analysis, Investigation, Methodology, Resources, Writing – review & editing. AR: Statistical analysis. PM: Statistical analysis, Formal analysis, Supervision, Writing – review & editing.

Funding

The author(s) declare financial support was received for the research, authorship, and/or publication of this article. Electron microscopy work is partially supported by local Program E022 at the Instituto Nacional de Pediatría in Mexico City. The brain MRI work was supported by SEP-CONACYT 255956 G7 CB-2015-01.

Conflict of interest

IL was employed by Roboscreen GmbH. RD is president and major shareholder of Sen[1]sonics International, a manufacturer and distributor of smell and taste tests.

The remaining authors declare that the research was conducted in the absence of any commercial or financial relationships that could be construed as a potential conflict of interest.

The author(s) declared that they were an editorial board member of *Frontiers*, at the time of submission. This had no impact on the peer review process and the final decision.

Publisher's note

All claims expressed in this article are solely those of the authors and do not necessarily represent those of their affiliated organizations, or those of the publisher, the editors and the reviewers. Any product that may be evaluated in this article, or claim that may be made by its manufacturer, is not guaranteed or endorsed by the publisher.

Supplementary material

The Supplementary material for this article can be found online at: <https://www.frontiersin.org/articles/10.3389/fnhum.2023.1297467/full#supplementary-material>

References

- Alafuzoff, I., Arzberger, T., Al-Sarraj, S., Bodi, I., Bogdanovic, N., Braak, H., et al. (2008). Staging of neurofibrillary pathology in Alzheimer's disease: a study of the brain net Europe consortium. *Brain Pathol.* 18, 484–496. doi: 10.1111/j.1750-3639.2008.00147.x
- Alemany, S., Crous-Bou, M., Vilor-Tejedor, N., Milà-Alomà, M., Suárez-Calvet, M., Salvadó, G., et al. (2021). Associations between air pollution and biomarkers of Alzheimer's disease in cognitively unimpaired individuals. *Environ. Int.* 157:106864. doi: 10.1016/j.envint.2021.106864
- Baranyi, G., Deary, I. J., McCartney, D. L., Harris, S. E., Shortt, N., Reis, S., et al. (2022). Life-course exposure to air pollution and biological ageing in the Lothian birth cohort 1936. *Environ. Int.* 169:107501. doi: 10.1016/j.envint.2022.107501
- Benatar, M., Turner, M. R., and Wu, J. (2023). Presymptomatic amyotrophic lateral sclerosis: from characterization to prevention. *Curr. Opin. Neurol.* 36, 360–364. doi: 10.1097/WCO.0000000000001168
- Boyle, P. A., Yu, L., Wilson, R. S., Leurgans, S. E., Schneider, J. A., and Bennett, D. A. (2018). Person-specific contribution of neuropathologies to cognitive loss in old age. *Ann. Neurol.* 83, 74–83. doi: 10.1002/ana.25123
- Braak, H., Alafuzoff, I., Arzberger, T., Kretschmar, H., and Del Tredici, K. (2006). Staging of Alzheimer disease-associated neuropathology using paraffin sections and immunocytochemistry. *Acta Neuropathol.* 112, 389–404. doi: 10.1007/s00401-006-0127-z

- Braak, H., and Del Tredici, K. (2011). The pathological process underlying Alzheimer's disease in individuals under thirty. *Acta Neuropathol.* 121, 171–181. doi: 10.1007/s00401-010-0789-4
- Braak, H., and Del Tredici, K. (2015). The preclinical phase of the pathological process underlying sporadic Alzheimer's disease. *Brain* 138, 2814–2833. doi: 10.1093/brain/awv236
- Braak, H., and Del Tredici, K. (2018). Anterior cingulate cortex TDP-43 pathology in sporadic amyotrophic lateral sclerosis. *J. Neuropathol. Exp. Neurol.* 77, 74–83. doi: 10.1093/jnen/nlx104
- Braak, H., Del Tredici, K., Rüb, U., de Vos, R. A. I., Jansen Steur, E. N. H., and Braak, E. (2003). Staging of brain pathology related to sporadic Parkinson's disease. *Neurobiol. Aging* 24, 197–211. doi: 10.1016/S0197-4580(02)00065-9
- Braak, H., Ludolph, A. C., Neumann, M., Ravits, J., and Del Tredici, K. (2017). Pathological TDP-43 changes in Betz cells differ from those in bulbar and spinal α -motoneurons in sporadic amyotrophic lateral sclerosis. *Acta Neuropathol.* 133, 79–90. doi: 10.1007/s00401-016-1633-2
- Braak, H., Thal, D. R., Ghebremedhin, E., and Del Tredici, K. (2011). Stages of the pathologic process in Alzheimer disease: age categories from 1 to 100 years. *J. Neuropathol. Exp. Neurol.* 70, 960–969. doi: 10.1097/NEN.0b013e318232a379
- Brown, C. A., Lally, C., Kupelian, V., and Flanders, W. D. (2021). Estimated prevalence and incidence of amyotrophic lateral sclerosis and SOD1 and C9orf72 genetic variants. *Neuroepidemiology* 55, 342–353. doi: 10.1159/000516752
- Busy, A., Levy, J. P., Best, T., Patel, R., Cupo, L., Van Langenhove, T., et al. (2023). Cerebellar and subcortical atrophy contribute to psychiatric symptoms in frontotemporal dementia. *Hum. Brain Mapp.* 44, 2684–2700. doi: 10.1002/hbm.26220
- Butler Pagnotti, R. M., Pudumjee, S. B., Cross, C. L., and Miller, J. B. (2023). Cognitive and clinical characteristics of patients with limbic-predominant age-related TDP-43 encephalopathy. *Neurology* 100, e2027–e 2035. doi: 10.1212/WNL.0000000000207159
- Calderón-Garcidueñas, L., Azzarelli, B., Acuna, H., Garcia, R., Gambling, T. M., Del Tizapantzi, M. R., et al. (2002). Air pollution and brain damage. *Toxicol. Pathol.* 30, 373–389. doi: 10.1080/01926230252929954
- Calderón-Garcidueñas, L., Chao, C. K., Thompson, C., Rodriguez-Diaz, J., Franco-Lira, M., Mukherjee, P. S., et al. (2015a). CSF biomarkers: low amyloid β 1-42 and BDNF and high IFN γ differentiate children exposed to Mexico City high air pollution v controls. Alzheimer's disease uncertainties. *J. Alzheimers Dis Parkinsonism* 5:2161. doi: 10.4172/2161-0460.1000189
- Calderón-Garcidueñas, L., D'Angiulli, A., Kulesza, R. J., Torres-Jardón, R., Osnaya, N., Romero, L., et al. (2011). Air pollution is associated with brainstem auditory nuclei pathology and delayed brainstem auditory evoked potentials. *Int. J. Dev. Neurosci.* 29, 365–375. doi: 10.1016/j.ijdevneu.2011.03.007
- Calderón-Garcidueñas, L., Franco-Lira, M., Henríquez-Roldán, C., González-Maciél, A., Reynoso-Robles, R., Villarreal-Calderon, R., et al. (2010). Urban air pollution: influences on olfactory function and pathology in exposed children and young adults. *Exp. Toxicol. Pathol.* 62, 91–102. doi: 10.1016/j.etp.2009.02.117
- Calderón-Garcidueñas, L., González-Maciél, A., Reynoso-Robles, R., Delgado-Chávez, R., Mukherjee, P. S., Kulesza, R. J., et al. (2018). Hallmarks of Alzheimer disease are evolving relentlessly in metropolitan Mexico City infants, children and young adults. APOE4 carriers have higher suicide risk and higher odds of reaching NFT stage V at \leq 40 years of age. *Environ. Res.* 164, 475–487. doi: 10.1016/j.envres.2018.03.023
- Calderón-Garcidueñas, L., González-Maciél, A., Reynoso-Robles, R., Silva-Pereyra, H. G., Torres-Jardón, R., Brito-Aguilar, R., et al. (2022a). Environmentally toxic solid nanoparticles in noradrenergic and dopaminergic nuclei and cerebellum of metropolitan Mexico City children and Young adults with neural quadruple misfolded protein pathologies and high exposures to Nano particulate matter. *Toxics* 10:164. doi: 10.3390/toxics10040164
- Calderón-Garcidueñas, L., Hernández-Luna, J., Mukherjee, P. S., Styer, M., Chávez-Franco, D. A., Luévano-Castro, S. C., et al. (2022b). Hemispheric cortical, cerebellar and caudate atrophy associated to cognitive impairment in metropolitan Mexico City Young adults exposed to fine particulate matter air pollution. *Toxics* 10:156. doi: 10.3390/toxics10040156
- Calderón-Garcidueñas, L., Kulesza, R., Greenough, G. P., García-Rojas, E., Revueltas-Ficachi, P., Rico-Villanueva, A., et al. (2023a). Fall risk, sleep behavior, and sleep-related movement disorders in Young urbanites exposed to air pollution. *J. Alzheimers Dis.* 91, 847–862. doi: 10.3233/JAD-220850
- Calderón-Garcidueñas, L., Kulesza, R. J., Mansour, Y., Aiello-Mora, M., Mukherjee, P. S., and González-González, L. O. (2019a). Increased gain in the auditory pathway, Alzheimer's disease continuum, and air pollution: peripheral and central auditory system dysfunction evolves across pediatric and adult urbanites. *J. Alzheimers Dis.* 70, 1275–1286. doi: 10.3233/JAD-190405
- Calderón-Garcidueñas, L., Maronpot, R. R., Torres-Jardón, R., Henríquez-Roldán, C., Schoonhoven, R., Acuña-Ayala, H., et al. (2003). DNA damage in nasal and brain tissues of canines exposed to air pollutants is associated with evidence of chronic brain inflammation and neurodegeneration. *Toxicol. Pathol.* 31, 524–538. doi: 10.1080/01926230390226645
- Calderón-Garcidueñas, L., Mora-Tiscareño, A., Ontiveros, E., Gómez-Garza, G., Barragan-Mejía, G., Broadway, J., et al. (2008a). Air pollution, cognitive deficits and brain abnormalities: a pilot study with children and dogs. *Brain Cogn.* 68, 117–127. doi: 10.1016/j.bandc.2008.04.008
- Calderón-Garcidueñas, L., Mukherjee, P. S., Kulesza, R. J., Torres-Jardón, R., Hernández-Luna, J., Avila-Cervantes, R., et al. (2019b). Mild cognitive impairment and dementia involving multiple cognitive domains in Mexican urbanites. *J. Alzheimers Dis.* 68, 1113–1123. doi: 10.3233/JAD-181208
- Calderón-Garcidueñas, L., Osnaya, N., Rodríguez-Alcaraz, A., and Villarreal-Calderón, A. (1997). DNA damage in nasal respiratory epithelium from children exposed to urban pollution. *Environ. Mol. Mutagen.* 30, 11–20. doi: 10.1002/(SICI)1098-2280(1997)30:1<11::AID-EM3>3.0.CO;2-F
- Calderón-Garcidueñas, L., Osnaya-Brizuela, N., Ramirez-Martinez, L., and Villarreal-Calderon, A. (1996). DNA strand breaks in human nasal respiratory epithelium are induced upon exposure to urban pollution. *Environ. Health Perspect.* 104, 160–168.
- Calderón-Garcidueñas, L., Pérez-Calatayud, Á. A., González-Maciél, A., Reynoso-Robles, R., Silva-Pereyra, H. G., Ramos-Morales, A., et al. (2022c). Environmental nanoparticles reach human fetal brains. *Biomedicine* 10:410. doi: 10.3390/biomedicines10020410
- Calderón-Garcidueñas, L., Reed, W., Maronpot, R. R., Henríquez-Roldán, C., Delgado-Chavez, R., Calderón-Garcidueñas, A., et al. (2004). Brain inflammation and Alzheimer's-like pathology in individuals exposed to severe air pollution. *Toxicol. Pathol.* 32, 650–658. doi: 10.1080/01926230490520232
- Calderón-Garcidueñas, L., Reynoso-Robles, R., and González-Maciél, A. (2019c). Combustion and friction-derived nanoparticles and industrial-sourced nanoparticles: the culprit of Alzheimer and Parkinson's diseases. *Environ. Res.* 176:108574. doi: 10.1016/j.envres.2019.108574
- Calderón-Garcidueñas, L., Reynoso-Robles, R., Pérez-Guillé, B., Mukherjee, P. S., and González-Maciél, A. (2017). Combustion-derived nanoparticles, the neuroenteric system, cervical vagus, hyperphosphorylated alpha synuclein and tau in young Mexico City residents. *Environ. Res.* 159, 186–201. doi: 10.1016/j.envres.2017.08.008
- Calderón-Garcidueñas, L., Reynoso-Robles, R., Vargas-Martinez, J., Pérez-Guillé, B., Mukherjee, P. S., Torres-Jardón, E., et al. (2016). Prefrontal white matter pathology in air pollution exposed Mexico City young urbanites and their potential impact on neurovascular unit dysfunction and the development of Alzheimer's disease. *Environ. Res.* 146, 404–417. doi: 10.1016/j.envres.2015.12.031
- Calderón-Garcidueñas, L., Rodríguez-Alcaraz, A., García, R., Ramirez, L., and Barragan, G. (1995). Nasal inflammatory responses in children exposed to a polluted urban atmosphere. *J. Toxicol. Environ. Health* 45, 427–437. doi: 10.1080/15287399509532006
- Calderón-Garcidueñas, L., Solt, A. C., Henríquez-Roldán, C., Torres-Jardón, R., Nuse, B., Herritt, L., et al. (2008b). Long-term air pollution exposure is associated with neuroinflammation, an altered innate immune response, disruption of the blood-brain barrier, ultrafine particulate deposition, and accumulation of amyloid beta-42 and alpha-synuclein in children and young adults. *Toxicol. Pathol.* 36, 289–310. doi: 10.1177/0192623307313011
- Calderón-Garcidueñas, L., Torres-Jardón, R., Franco-Lira, M., Kulesza, R., González-Maciél, A., Reynoso-Robles, R., et al. (2020a). Environmental nanoparticles, SARS-CoV-2 brain involvement, and potential acceleration of Alzheimer's and Parkinson's diseases in Young urbanites exposed to air pollution. *J. Alzheimers Dis.* 78, 479–503. doi: 10.3233/JAD-200891
- Calderón-Garcidueñas, L., Torres-Jardón, R., Greenough, G. P., Kulesza, R., González-Maciél, A., Reynoso-Robles, R., et al. (2023b). Sleep matters: neurodegeneration spectrum heterogeneity, combustion and friction ultrafine particles, industrial nanoparticle pollution, and sleep disorders-denial is not an option. *Front. Neurol.* 14:1117695. doi: 10.3389/fneur.2023.1117695
- Calderón-Garcidueñas, L., Torres-Solorio, A. K., Kulesza, R. J., Torres-Jardón, R., González-González, L. O., García-Arreola, B., et al. (2020b). Gait and balance disturbances are common in young urbanites and associated with cognitive impairment. Air pollution and the historical development of Alzheimer's disease in the young. *Environ. Res.* 191:110087. doi: 10.1016/j.envres.2020.110087
- Calderón-Garcidueñas, L., Villarreal-Calderón, R., Valencia-Salazar, G., Henríquez-Roldán, C., Gutiérrez-Castrellón, P., Torres-Jardón, R., et al. (2008c). Systemic inflammation, endothelial dysfunction, and activation in clinically healthy children exposed to air pollutants. *Inhal. Toxicol.* 20, 499–506. doi: 10.1080/08958370701864797
- Calderón-Garcidueñas, L., Vojdani, A., Blaurock-Busch, E., Busch, Y., Friedle, A., Franco-Lira, M., et al. (2015b). Air pollution and children: neural and tight junction antibodies and combustion metals, the role of barrier breakdown and brain immunity in neurodegeneration. *J. Alzheimer Dis* 43, 1039–1058. doi: 10.3233/JAD-141365
- Casas-Muñoz, A., Velasco-Rojano, A. E., Rodríguez-Caballero, A., Prado-Solá, E., and Álvarez, M. G. (2023). ACEs and mental health problems as suicidality predictors in Mexican adolescents. *Child Abuse Negl.*:106440. doi: 10.1016/j.chiabu.2023.106440
- Caudillo, L., Salcedo, D., Peralta, O., Castro, T., and Alvarez-Ospina, H. (2020). Nanoparticle size distributions in Mexico City. *Atmos. Pollut. Res.* 11, 78–84. doi: 10.1016/j.apr.2019.09.017
- Cervantes-Aragón, I., Ramírez-García, S. A., Baltazar-Rodríguez, L. M., García-Cruz, D., and Castañeda-Cisneros, G. (2019). Aproximación genética en la esclerosis lateral amiotrófica. *Gac. Med. Mex.* 155, 513–521. doi: 10.24875/GMM.19004927

- Chen, H., Kwong, J. C., Copes, R., Tu, K., Villeneuve, P. J., van Donkelaar, A., et al. (2017). Living near major roads and the incidence of dementia, Parkinson's disease, and multiple sclerosis: a population-based Cohort study. *Lancet* 389, 718–726. doi: 10.1016/S0140-6736(16)32399-6
- Chen, W., Liao, G., Sun, F., Ma, Y., Chen, Z., Chen, H., et al. (2023). Foliar spray of La_2O_3 nanoparticles regulates the growth, antioxidant parameters, and nitrogen metabolism of fragrant rice seedlings in wet and dry nurseries. *Environ. Sci. Pollut. Res. Int.* 30, 80349–80363. doi: 10.1007/s11356-023-27892-4
- Chen, S., Yan, J., Li, J., and Lu, D. (2019). Magnetic ZnFe_2O_4 nanotubes for dispersive micro solid-phase extraction of trace rare earth elements prior to their determination by ICP-MS. *Mikrochim. Acta* 186:228. doi: 10.1007/s00604-019-3342-8
- Danmaliki, G. I., and Saleh, T. A. (2017). Effects of bimetallic Ce/Fe nanoparticles on the desulfurization of thiophenes using activated carbon. *Chem. Eng. J.* 307, 914–927. doi: 10.1016/j.cej.2016.08.143
- Del Tredec, K., and Braak, H. (2020). To stage, or not to stage. *Curr. Opin. Neurobiol.* 61, 10–22. doi: 10.1016/j.conb.2019.11.008
- Del Tredec, K., and Braak, H. (2022). Neuropathology and neuroanatomy of TDP-43 amyotrophic lateral sclerosis. *Curr. Opin. Neurol.* 35, 660–671. doi: 10.1097/WCO.0000000000001098
- Dunn, M. J., Jimenez, J. L., Baumgardner, D., Castro, T., McMurry, P. H., and Smith, J. N. (2004). Measurements of Mexico City nanoparticle size distributions: observations of new particle formation and growth. *Geophys. Res. Lett.* 31:31. doi: 10.1029/2004gl019483
- ENLACE (2013). Available at: <https://www.gob.mx/sep/prensa/comunicado-134-lapublica-publica-resultados-de-enlace-2013?state=published> (Accessed September 10, 2023)
- Ferrer, I. (2023). The unique neuropathological vulnerability of the human brain to aging. *Ageing Res. Rev.* 87:101916. doi: 10.1016/j.arr.2023.101916
- Frangou, S., Modabbernia, A., Williams, S. C. R., Papachristou, E., Doucet, G. E., Agartz, I., et al. (2022). Cortical thickness across the lifespan: data from 17, 075 healthy individuals aged 3–90 years. *Hum. Brain Mapp.* 43, 431–451. doi: 10.1002/hbm.25364
- García-Dolores, F., Tendilla-Beltrán, H., Flores, F., Carbajal-Rimoldi, L. A., Mendoza-Morales, R. C., Gomez-Mendoza, L. E., et al. (2023). Increased suicide rates in Mexico City during the COVID-19 pandemic outbreak: an analysis spanning from 2016 to 2021. *Heliyon* 9:e16420. doi: 10.1016/j.heliyon.2023.e16420
- González-Maciél, A., Reynoso-Robles, R., Torres-Jardón, R., Mukherjee, P. S., and Calderón-Garcidueñas, L. (2017). Combustion-derived nanoparticles in key brain target cells and organelles in young urbanites: culprit hidden in plain sight in Alzheimer's disease development. *J. Alzheimers Dis.* 59, 189–208. doi: 10.3233/JAD-170012
- Gustin, M. S., Dunham-Cheatham, S. M., Allen, N., Choma, N., Johnson, W., Lopez, S., et al. (2023). Observations of the chemistry and concentrations of reactive hg at locations with different ambient air chemistry. *Sci. Total Environ.* 904:166184. doi: 10.1016/j.scitotenv.2023.166184
- Gutiérrez-Pulido, H., Aguiar-Barrera, M. E., and Gutiérrez-González, P. (2020). Evidence of failure of control and fraud in results of the ENLACE test in secondary education. *Perfiles Educ.* 42, 123–141. doi: 10.22201/iisue.24486167e.2020.169.59168
- Guzman, M., Tian, W., Walker, C., and Herrera, J. E. (2022). Copper oxide nanoparticles doped with lanthanum, magnesium and manganese: optical and structural characterization. *R. Soc. Open Sci.* 9:220485. doi: 10.1098/rsos.220485
- He, D., Garg, S., Wang, Z., Li, L., Rong, H., and Ma, X. (2019). Silver sulfide nanoparticles in aqueous environments: formation, transformation and toxicity. *Environ. Sci. Nano* 6, 1674–1687.
- Hu, R., Zheng, L., Zhang, T., Gao, G., Cui, Y., Cheng, Z., et al. (2011). Molecular mechanism of hippocampal apoptosis of mice following exposure to titanium dioxide nanoparticles. *J. Hazard. Mater.* 191, 32–40. doi: 10.1016/j.jhazmat.2011.04.027
- Hurtado-Diaz, M., Riojas-Rodriguez, H., Rothenberg, S. J., Schnaas-Arrieta, L., Kloog, I., Just, A., et al. (2021). Prenatal $\text{PM}_{2.5}$ exposure and neurodevelopment at 2 years of age in a birth cohort from Mexico city. *Int. J. Hyg. Environ. Health* 233:113695. doi: 10.1016/j.ijheh.2021.113695
- Hurtle, B. T., Longxin, X., and Donnelly, C. J. (2023). Disrupting pathologic phase transitions in neurodegeneration. *J. Clin. Invest.* 133:e168549. doi: 10.1172/JCI168549
- Ibanez, A., Yokoyama, J. S., Possin, K. L., Matallana, D., Lopera, F., Nitrini, R., et al. (2021). The multi-partner consortium to expand dementia research in Latin America (ReDLat): driving multicentric research and implementation science. *Front. Neurol.* 12:631722. doi: 10.3389/fneur.2021.631722
- Irwin, D. J., White, M. T., Toledo, J. B., Xie, S. X., Robinson, J. L., Van Deerlin, V., et al. (2012). Neuropathologic substrates of Parkinson disease dementia. *Ann. Neurol.* 72, 587–598. doi: 10.1002/ana.23659
- Jellinger, K. A. (1991). Pathology of Parkinson's disease. Changes other than the nigrostriatal pathway. *Mol. Chem. Neuropathol.* 14, 153–197. doi: 10.1007/BF03159935
- Jellinger, K. A. (2022). Recent update on the heterogeneity of the Alzheimer's disease spectrum. *J. Neural Transm. (Vienna)* 129, 1–24. doi: 10.1007/s00702-021-02449-2
- Jellinger, K. A., Seppi, K., Wenning, G. K., and Poewe, W. (2002). Impact of coexistent Alzheimer pathology on the natural history of Parkinson's disease. *J. Neural Transm.* 109, 329–339. doi: 10.1007/s007020200027
- Jubeer, M., Manthrammel, M. A., Subha, P. A., Shkir, M., and Alfaify, S. A. (2023). Microwave-assisted synthesis of praseodymium (Pr)-doped ZnS QDs such as nanoparticles for optoelectronic applications. *Luminescence* 38, 1892–1903. doi: 10.1002/bio.4577
- Jung, M., Choi, H., and Mun, J. (2019). The autophagy research in electron microscopy. *Appl. Microsc.* 49:11. doi: 10.1186/s42649-019-0012-6
- Jung, C. R., Lin, Y. T., and Hwang, B. (2015). Ozone, particulate matter, and newly diagnosed Alzheimer's disease: a population-based cohort study in Taiwan. *J. Alzheimers Dis.* 44, 573–584. doi: 10.3233/JAD-140855
- Kapustin, D., Zarei, S., Wang, W., Binns, M. A., McLaughlin, P. M., Abrahao, A., et al. (2023). Neuropsychiatric symptom burden across neurodegenerative disorders and its association with function. *Can. J. Psychiatr.* 68, 347–358. doi: 10.1177/07067437221147443
- Karant, S., Nelson, P. T., Katsumata, Y., Kryscik, R. J., Schmitt, F. A., Fardo, D. W., et al. (2020). Prevalence and clinical phenotype of quadruple misfolded proteins in older adults. *JAMA Neurol.* 77, 1299–1307. doi: 10.1001/jamaneurol.2020.1741
- Kleinman, L. I., Springston, S. R., Wang, J., Daum, P. H., Lee, Y. N., Nunnermacker, L. J., et al. (2009). The time evolution of aerosol size distribution over the Mexico City plateau. *Atmos. Chem. Phys.* 9, 4261–4278. doi: 10.5194/acp-9-4261-2009
- Kopatz, V., Wen, K., Kovacs, T., Keimowitz, A. S., Pichler, V., Widder, J., et al. (2023). Micro- and Nanoplastics breach the blood-brain barrier (BBB): biomolecular Corona's role revealed. *Nanomaterials (Basel)* 13:1404. doi: 10.3390/nano13081404
- Kovacs, G. G., Milenkovic, I., Wöhrer, A., Höftberger, R., Gelpi, E., Haberler, C., et al. (2013). Non-Alzheimer neurodegenerative pathologies and their combinations are more frequent than commonly believed in the elderly brain: a community-based autopsy series. *Acta Neuropathol.* 126, 365–384. doi: 10.1007/s00401-013-1157-y
- Kritikos, M., Franceschi, A. M., Vaska, P., Clouston, S. A. P., Huang, C., Salerno, M., et al. (2022). Assessment of Alzheimer's disease imaging biomarkers in world trade center responders with cognitive impairment at midlife. *World J. Nucl. Med.* 21, 267–275. doi: 10.1055/s-0042-1750013
- Kumar, K. A. M., Hemanathan, E., Devi, P. R., Kumar, S. V., and Hariharan, R. (2020). Biogenic synthesis, characterization and biological activity of lanthanum nanoparticles. *Mater. Today Proc.* 21, 887–895. doi: 10.1016/j.matpr.2019.07.727
- Kumar, P., Morawska, L., Birmili, W., Paasonen, P., Hu, M., Kulmala, M., et al. (2014). Ultrafine particles in cities. *Environ. Int.* 66, 1–10. doi: 10.1016/j.envint.2014.01.013
- Lee, P. C., Liu, L. L., Sun, Y., Chen, Y. A., Liu, C. C., Li, C. Y., et al. (2016). Traffic-related air pollution increased the risk of Parkinson's disease in Taiwan: a nationwide study. *Environ. Int.* 96, 75–81. doi: 10.1016/j.envint.2016.08.017
- Li, C., and Tang, M. (2023). The toxicological effects of nano titanium dioxide on target organs and mechanisms of toxicity. *J. Appl. Toxicol.* doi: 10.1002/jat.4534
- Liu, L., Wang, J., Zhang, J., Huang, C., Yang, Z., and Cao, Y. (2023). The cytotoxicity of zinc oxide nanoparticles to 3D brain organoids results from excessive intracellular zinc ions and defective autophagy. *Cell Biol. Toxicol.* 39, 259–275. doi: 10.1007/s10565-021-09678-x
- López-Hernández, J. C., Bazán-Rodríguez, L., Pérez-Torres, T., Delgado-García García-Trejo, S., Cervantes-Urbe, R., Jorge de Saráchaga, A., et al. (2021). Síndrome de Vulpian-Bernhardt. Frecuencia, características clínicas y electrofisiológicas en un centro de atención de tercer nivel en México. *Rev. Neurol.* 72, 85–91. doi: 10.33588/rn.7203.2020126
- Manca, M., Standke, H. G., Browne, D. F., Huntley, M. L., Thomas, O. R., Orr, C. D., et al. (2023). Tau seeds occur before earliest Alzheimer's changes and are prevalent across neurodegenerative diseases. *Acta Neuropathol.* 146, 31–50. doi: 10.1007/s00401-023-02574-0
- Martínez, H. R., Escamilla-Ocañas, C. E., Cámara-Lemarroy, C. R., González-Garza, M. T., Moreno-Cuevas, J., and García-Sarreón, M. A. (2020). Increased cerebrospinal fluid levels of cytokines monocyte chemoattractant protein-1 (MCP-1) and macrophage inflammatory protein-1 β (MIP-1 β) in patients with amyotrophic lateral sclerosis. *Neurología (Engl Ed)* 35, 165–169. doi: 10.1016/j.nrl.2017.07.020
- Martínez, H. R., Molin-López, J. F., Cantú-Martínez, L., González-Garza, M. T., Moreno-Cuevas, J. E., Couret-Alcaraz, P., et al. (2011). Survival and clinical features in Hispanic amyotrophic lateral sclerosis patients. *Amyotroph. Lateral Scler.* 12, 199–205. doi: 10.3109/17482968.2010.550302
- McGuinn, L. A., Bellinger, D. C., Colicoin, E., Coull, B. A., Just, A. C., Kloog, I., et al. (2020). Prenatal $\text{PM}_{2.5}$ exposure and behavioral development in children from Mexico City. *Neurotoxicology* 81, 109–115. doi: 10.1016/j.neuro.2020.09.036
- Mohammadipour, A., Fazel, A., Haghiri, H., Motejaded, F., Rafatpanah, H., Zabihi, H., et al. (2014). Maternal exposure to titanium dioxide nanoparticles during pregnancy: impaired memory and decreased hippocampal cell proliferation in rat offspring. *Environ. Toxicol. Pharmacol.* 37, 617–625. doi: 10.1016/j.etap.2014.01.014
- Molina, L. T., Velasco, E., Retama, A., and Zavala, M. (2019). Experience from integrated air quality management in the Mexico City metropolitan area and Singapore. *Atmosphere* 10:512. doi: 10.3390/atmos10090512
- Montero-Calle, A., Coronel, R., Garranzo-Asensio, M., Solis-Fernandez, G., Rabano, A., de los Rios, V., et al. (2023). Proteomics analysis of prefrontal cortex of Alzheimer's disease patients revealed dysregulated proteins in the disease and novel proteins associated with amyloid- β pathology. *Cell. Mol. Life Sci.* 80:141. doi: 10.1007/s00188-023-04791-y

- Morel, E., Jreije, I., Tetreault, V., Hauser, C., Zerges, W., and Wilkinson, K. J. (2020). Biological impacts of Ce nanoparticles with different surface coatings as revealed by RNA-Seq in *Chlamydomonas reinhardtii*. *Nano* 19:100228. doi: 10.1016/j.nano.2020.100228
- Mortamais, M., Gutierrez, L. A., de Hoogh, K., Chen, J., Vienneau, D., Carrière, I., et al. (2021). Long-term exposure to ambient air pollution and risk of dementia: results of the prospective three-city study. *Environ. Int.* 148:106376. doi: 10.1016/j.envint.2020.106376
- Morton-Bermea, O., Amador-Muñoz, O., Martínez-Trejo, L., Hernández-Alvarez, E., Beramendi-Orosco, L., and García-Arreola, M. E. (2014). Platinum in PM 2.5 of the metropolitan area of Mexico City. *Environ. Geochem. Health* 36, 987–994. doi: 10.1007/s10653-014-9613-8
- Múgica, V., Hernández, S., Torres, M., and García, R. (2010). Seasonal variation of polycyclic aromatic hydrocarbon exposure levels in Mexico City. *J. Air Waste Manag. Assoc.* 60, 548–555. doi: 10.1016/j.jawm.2010.05.008
- Múgica-Alvarez, V., Figueroa-Lara, J., Romero-Romo, M., Sepulveda-Sanchez, J., and Lopez-Moreno, T. (2012). Concentrations and properties of airborne particles in the Mexico City subway system. *Atmos. Environ.* 49, 284–293. doi: 10.1016/j.atmosenv.2011.11.038
- Nag, S., Yu, L., Boyle, P. A., Leurgans, S. E., Schneider, J. A., and Bennett, D. A. (2018). TDP-43 pathology in anterior temporal pole cortex in aging and Alzheimer's disease. *Acta Neuropathol. Commun.* 6:33. doi: 10.1186/s40478-018-0531-3
- OECD (2023a), Mathematics performance (PISA) (indicator). doi: 10.1787/04711c74-en
- OECD (2023b), Reading performance (PISA) (indicator). doi: 10.1787/79913c69-en
- OECD (2023c) Available at: <https://www.oecdbetterlifeindex.org/countries/mexico/>
- Olivares, L., San Esteban, E., and Alter, M. (1972). Mexican "resistance" to amyotrophic lateral sclerosis. *Arch. Neurol.* 27, 397–402. doi: 10.1001/archneur.1972.00490170029005
- Parra, K. L., Alexander, G. E., Raichlen, D. A., Klimentidis, Y. C., and Furlong, M. A. (2022). Exposure to air pollution and risk of incident dementia in the UK biobank. *Environ. Res.* 209:112895. doi: 10.1016/j.envres.2022.112895
- Rahimi, J., and Kovacs, G. G. (2014). Prevalence of mixed pathologies in the aging brain. *Alzheimers Res. Ther.* 6:82. doi: 10.1186/s13195-014-0082-1
- Rajendran, R., Ragavan, R. P., Al-Sehemi, A. G., Uddin, M. S., Aleya, L., and Mathew, B. (2022). Current understandings and perspectives of petroleum hydrocarbons in Alzheimer's disease and Parkinson's disease: a global concern. *Environ. Sci. Pollut. Res. Int.* 29, 10928–10949. doi: 10.1007/s11356-021-17931-3
- Rhew, S. H., Kravchenko, J., and Lyerly, H. K. (2021). Exposure to low-dose ambient fine particulate matter PM2.5 and Alzheimer's disease, non-Alzheimer's dementia, and Parkinson's disease in North Carolina. *PLoS One* 16:e0253253. doi: 10.1371/journal.pone.0253253
- Robinson, J. L., Xie, S. X., Baer, D. R., Suh, E., Van Deerlin, V. M., Loh, N. J., et al. (2023). Pathological combinations in neurodegenerative disease are heterogeneous and disease-associated. *Brain* 146, 2557–2569. doi: 10.1093/brain/awad059
- Rüb, U., Stratmann, K., Heinsen, H., del Turco, D., Seidel, K., den Dunnen, W., et al. (2016). The brainstem tau cytoskeletal pathology of Alzheimer's disease: a brief historical overview and description of its anatomical distribution pattern, evolutionary features, pathogenetic and clinical relevance. *Curr. Alzheimer Res.* 13, 1178–1197. doi: 10.2174/1567205013666160606100509
- Russ, T. C., Cherrie, M. P. C., Dibben, C., Tomlinson, S., Reis, S., Dragosits, U., et al. (2021). Life course air pollution exposure and cognitive decline: modelled historical air pollution data and the Lothian birth cohort 1936. *J. Alzheimers Dis.* 79, 1063–1074. doi: 10.3233/JAD-200910
- Russell, L. L., and Rohrer, J. D. (2023). Defining the presymptomatic phase of frontotemporal dementia. *Curr. Opin. Neurol.* 36, 276–282. doi: 10.1097/WCO.0000000000001174
- Sadhu, A., Salunke, H. G., Shivaprasad, S. M., and Bhattacharyya, S. (2016). Extensive parallelism between crystal parameters and magnetic phase transitions of unusually ferromagnetic praseodymium manganite nanoparticles. *Inorg. Chem.* 55, 7903–7911. doi: 10.1021/acs.inorgchem.6b00815
- Servan-Mori, E., Ramirez-Baca, M. I., Fuentes-Rivera, E., García-Martínez, A., Quezada-Sánchez, A. D., Hernández-Chávez, M. d. C., et al. (2022). Predictors of maternal knowledge on early childhood development in highly marginalized communities in Mexico: implications for public policy. *Acta Psychol.* 230:103743. doi: 10.1016/j.actpsy.2022.103743
- Shi, L., Steenland, K., Li, H., Liu, P., Zhang, Y., Lyles, R. H., et al. (2021). A national cohort study (2000–2018) of long-term air pollution exposure and incident dementia in older adults in the United States. *Nat. Commun.* 12:6754. doi: 10.1038/s41467-021-27049-2
- Shi, L., Zhu, Q., Wang, Y., Hao, H., Zhang, H., Schwartz, J., et al. (2023). Incident dementia and long-term exposure to constituents of fine particle air pollution: a national cohort study in the United States. *Proc. Natl. Acad. Sci. U. S. A.* 120:e2211282119. doi: 10.1073/pnas.2211282119
- Srikanth Vallabani, N. V., Gruzieva, O., Elihn, K., Juárez-Facio, A. T., Steimer, S. S., Kuhn, J., et al. (2023). Toxicity and health effects of ultrafine particles: towards an understanding of the relative impacts of different transport modes. *Environ. Res.* 231:116186. doi: 10.1016/j.envres.2023.116186
- Tang, H., Zhang, Y., Yang, T., Wang, C., Zhu, Y., Qiu, L., et al. (2023). Cholesterol modulates the physiological response to nanoparticles by changing the composition of protein corona. *Nat. Nanotechnol.* 18, 1067–1077. doi: 10.1038/s41565-023-01455-7
- Thal, D. R., Rüb, U., Orantes, M., and Braak, H. (2002). Phases of a beta-deposition in the human brain and its relevance for the development of AD. *Neurology* 58, 1791–1800. doi: 10.1212/WNL.58.12.1791
- Ulugut, H., Trieu, C., Groot, C., van't Hoof, J. J., Tijms, B. M., Scheltens, P., et al. (2023). Overlap of neuroanatomical involvement in frontotemporal dementia and primary psychiatric disorders: a Meta-analysis. *Biol. Psychiatry* 93, 820–828. doi: 10.1016/j.biopsych.2022.05.028
- Urbano, T., Chiari, A., Malagoli, C., Cherubini, A., Bedin, R., Costanzini, S., et al. (2023). Particulate matter exposure from motorized traffic and risk of conversion from mild cognitive impairment to dementia: an Italian prospective cohort study. *Environ. Res.* 222:115425. doi: 10.1016/j.envres.2023.115425
- USEPA Criteria Pollutants. Available at: <https://www.epa.gov/criteria-air-pollutants>. (Accessed September 1, 2023)
- Velasco, E., and Retama, A. (2017). Ozone's threat hits back Mexico City. *Sustain. Cities Soc.* 31, 260–263. doi: 10.1016/j.scs.2016.12.015
- Velasco, E., Retama, A., Segovia, E., and Ramos, R. (2019). Particle exposure and inhaled dose while commuting by public transport in Mexico City. *Atmos. Environ.* 219:117044. doi: 10.1016/j.atmosenv.2019.117044
- Wakisaka, Y., Furuta, A., Tanizaki, Y., Kiyohara, Y., Iida, M., and Iwaki, T. (2003). Age-associated prevalence and risk factors of Lewy body pathology in a general population: the Hisayama study. *Acta Neuropathol.* 106, 374–382. doi: 10.1007/s00401-003-0750-x
- Wang, W., Li, S., Wang, X., Wang, J., and Zhang, Y. (2023). PbO nanoparticles increase the expression of ICAM-1 and VCAM-1 by increasing reactive oxygen species production in choroid plexus. *Environ. Sci. Pollut. Res. Int.* 30, 40162–40173. doi: 10.1007/s11356-022-25109-8
- Ward, C. D., and Gibb, W. R. (1990). Research diagnostic criteria for Parkinson's disease. *Adv. Neurol.* 53, 245–249.
- Wennberg, A. M., Whitwell, J. L., Tosakulwong, N., Weigand, S. D., Murray, M. E., Machulda, M. M., et al. (2019). The influence of tau, amyloid, alpha-synuclein, TDP-43, and vascular pathology in clinically normal elderly individuals. *Neurobiol. Aging* 77, 26–36. doi: 10.1016/j.neurobiolaging.2019.01.008
- Wildfire Smoke Shrouds Mexico City. NASA Observatory. Available at: <https://earthobservatory.nasa.gov/images/145062/wildfire-smoke-shrouds-mexico-city#:~:text=Fires%20near%20Mexico%20City%20have,levels%20considered%20to%20be%20safe> (Accessed September 4, 2023)
- Wolf, A., Zink, A., Stiegler, L. M. S., Branscheid, R., Zubiri, B. A., Walter, J., et al. (2023). Magnetic in situ determination of surface coordination motifs by utilizing the degree of particle agglomeration. *J. Colloid Interface Sci.* 648, 633–643. doi: 10.1016/j.jcis.2023.05.182
- Xu, C., and Qu, X. (2014). Cerium oxide nanoparticle: a remarkably versatile rare earth nanomaterial for biological applications. *NPG Asia Mater.* 6:e90. doi: 10.1038/am.2013.88
- Young, A. L., Vogel, J. W., Robinson, J. L., McMillan, C. T., Ossenkuppe, R., Volk, D. A., et al. (2023). Data-driven neuropathological staging and subtyping of TDP-43 proteinopathies. *Brain* 146, 2975–2988. doi: 10.1093/brain/awad145
- Zavala, M., Brune, W. H., Velasco, E., Retama, A., Cruz-Alavez, L. A., and Molina, L. T. (2020). Changes in ozone production and VOC reactivity in the atmosphere of the Mexico City metropolitan area. *Atmos. Environ.* 238:117747. doi: 10.1016/j.atmosenv.2020.117747
- Zeng, X., Macleod, J., Berriault, C., DeBono, N. L., Arrandale, V. H., Harris, A. M., et al. (2021). Aluminum dust exposure and risk of neurodegenerative diseases in a cohort of male miners in Ontario, Canada. *Scand. J. Work Environ. Health* 47, 531–539. doi: 10.5271/sjweh.3974
- Zhao, X., Sun, J., Zhou, L., Teng, M., Zhao, L., Li, Y., et al. (2023). Defining the size ranges of polystyrene nanoparticles according to their ability to cross biological barriers. *Environ. Sci. Technol.* 57, 10139–10149. doi: 10.1039/D3EN00491K
- Ziani, K., Ioniță-Mindrican, C.-B., Mititelu, M., Neacșu, S. M., Negrei, C., Moroșan, E., et al. (2023). Microplastics: a real global threat for environment and food safety: a state of the art review. *Nutrients* 15:617. doi: 10.3390/nu15030617