

Circulatory contributors to the phenotype in hereditary hemorrhagic telangiectasia

Claire L. Shovlin^{1,2*}

¹ NHLI Cardiovascular Sciences, Imperial Centre for Translational and Experimental Medicine, Imperial College London, London, UK, ² Respiratory Medicine, Hammersmith Hospital, Imperial College Healthcare NHS Trust, London, UK

OPEN ACCESS

Edited by:

Michelle Letarte,
University of Toronto and Hospital
for Sick Children, Canada

Reviewed by:

Michael L. Raff,
MultiCare Health System, USA
Hans Jurgen Mager,
St. Antonius Hospital, Netherlands
Raj Kasthuri,
University of North Carolina
at Chapel Hill, USA

*Correspondence:

Claire L. Shovlin,
NHLI Cardiovascular Sciences,
Imperial Centre for Translational
and Experimental Medicine, Imperial
College London, Hammersmith
Campus, Du Cane Road, London
W12 0NN, UK
c.shovlin@imperial.ac.uk

Specialty section:

This article was submitted to Genetic
Disorders, a section of the journal
Frontiers in Genetics

Received: 01 December 2014

Accepted: 25 February 2015

Published: 09 April 2015

Citation:

Shovlin CL (2015) Circulatory
contributors to the phenotype
in hereditary hemorrhagic
telangiectasia.
Front. Genet. 6:101.
doi: 10.3389/fgene.2015.00101

Hereditary hemorrhagic telangiectasia (HHT) is mechanistically and therapeutically challenging, not only because of the molecular and cellular perturbations that generate vascular abnormalities, but also the modifications to circulatory physiology that result, and are likely to exacerbate vascular injury. First, most HHT patients have visceral arteriovenous malformations (AVMs). Significant visceral AVMs reduce the systemic vascular resistance: supra-normal cardiac outputs are required to maintain arterial blood pressure, and may result in significant pulmonary venous hypertension. Secondly, bleeding from nasal and gastrointestinal telangiectasia leads to iron losses of such magnitude that in most cases, diet is insufficient to meet the ‘hemorrhage adjusted iron requirement.’ Resultant iron deficiency restricts erythropoiesis, leading to anemia and further increases in cardiac output. Low iron levels are also associated with venous and arterial thromboses, elevated Factor VIII, and increased platelet aggregation to circulating 5HT (serotonin). Third, recent data highlight that reduced oxygenation of blood due to pulmonary AVMs results in a graded erythrocytotic response to maintain arterial oxygen content, and higher stroke volumes and/or heart rates to maintain oxygen delivery. Finally, HHT-independent factors such as diet, pregnancy, sepsis, and other intercurrent illnesses also influence vascular structures, hemorrhage, and iron handling in HHT patients. These considerations emphasize the complexity of mechanisms that impact on vascular structures in HHT, and also offer opportunities for targeted therapeutic approaches.

Keywords: anemia, cardiac output, hypoxia, hemorrhage, iron deficiency, paradoxical emboli, pulmonary hypertension, venous thromboemboli

Introduction

Hereditary hemorrhagic telangiectasia (HHT) results from a single mutation in a causative gene such as *endoglin*, *ACVRL1* (encoding ALK-1), or *SMAD4*. The hallmark of HHT is the presence of arteriovenous malformations (AVMs), and smaller telangiectatic vessels. Additional phenotypic patterns are recognized in smaller numbers of patients (Shovlin, 2010; McDonald et al., 2011).

Hereditary hemorrhagic telangiectasia severity is usually assessed with reference to:

- the presence of vascular abnormalities at particular sites;
- their severity (by anatomic or physiologic measurements);

- hemorrhage, and/or
- organ-specific consequences due to blood bypassing critical capillary beds.

Recent data have begun to illuminate a pattern of marked environmental modification of specific aspects of the HHT phenotype, for example in relation to blood flow, bleeding, and thromboses. Many ‘environmental’ modifiers can be consequences of the HHT phenotype itself.

This mini review focuses on secondary and tertiary consequences of HHT vascular structures. These contribute to the full clinico-pathologic spectrum of HHT, and are relevant to angiogenic, developmental, and injury considerations presented elsewhere in this series.

Systemic AVMs and Cardiac Output

Systemic AVMs are one of the classical pathologies associated with high cardiac output states (Mehta and Dubrey, 2009; **Figure 1**), when cardiac index (cardiac output/body surface area) exceeds 3.9 L/min/m² (Anand and Florea, 2001). Reduced systemic vascular resistance due to the AVMs leads to a fall in arterial blood pressure. Resultant activation of sympathetic and neurohormonal systems increase cardiac output and maintain vital organ perfusion at the expense of salt and water retention (Anand and Florea, 2001; Mehta and Dubrey, 2009). The increases in cardiac output that are needed to preserve arterial blood pressure in the face of severe reductions in systemic vascular resistance may exceed the pump capacity of healthy hearts,

leading to high output cardiac failure (Anand and Florea, 2001; Mehta and Dubrey, 2009). High left atrial filling pressures lead to pulmonary venous hypertension (Anand and Florea, 2001; Mehta and Dubrey, 2009).

Relevance to the HHT Phenotype

All vessels, including abnormal HHT vascular structures, adapt to the volume and pressure of blood flowing through them. HHT vessels do not behave normally, for example, AVMs do not display the usual adaptation to optimal arterial wall thickness/ lumen radius ratios to minimize wall stress (Owens, 2010). Within specific vascular beds, increased flow modifies vascular structures. In HHT, this is best exemplified by the dilated feeding arteries and draining veins associated with pulmonary AVMs (**Figure 2**). These regress once pulmonary AVMs are embolized and such regression is one of the hallmarks of successful obliteration of the PAVM sacs.

More widely, higher circulating blood volumes are predicted to impact on HHT vascular structures. Multiple HHT series and case reports indicate that in women with HHT, pregnancy can result in the development of new telangiectasia/AVMs, enlargement of existing AVMs, and hemorrhage which may be life-threatening (Ference et al., 1994; Shovlin et al., 1995, 2008; de Gussem et al., 2014).

Relevance to HHT Clinical Trials

Hemodynamic parameters are increasingly used to evaluate treatment efficacy in HHT clinical trials. Reduction in cardiac index, measured by echocardiography, was the primary efficacy criterion in an evaluation of Bevacizumab in 25 patients with severe





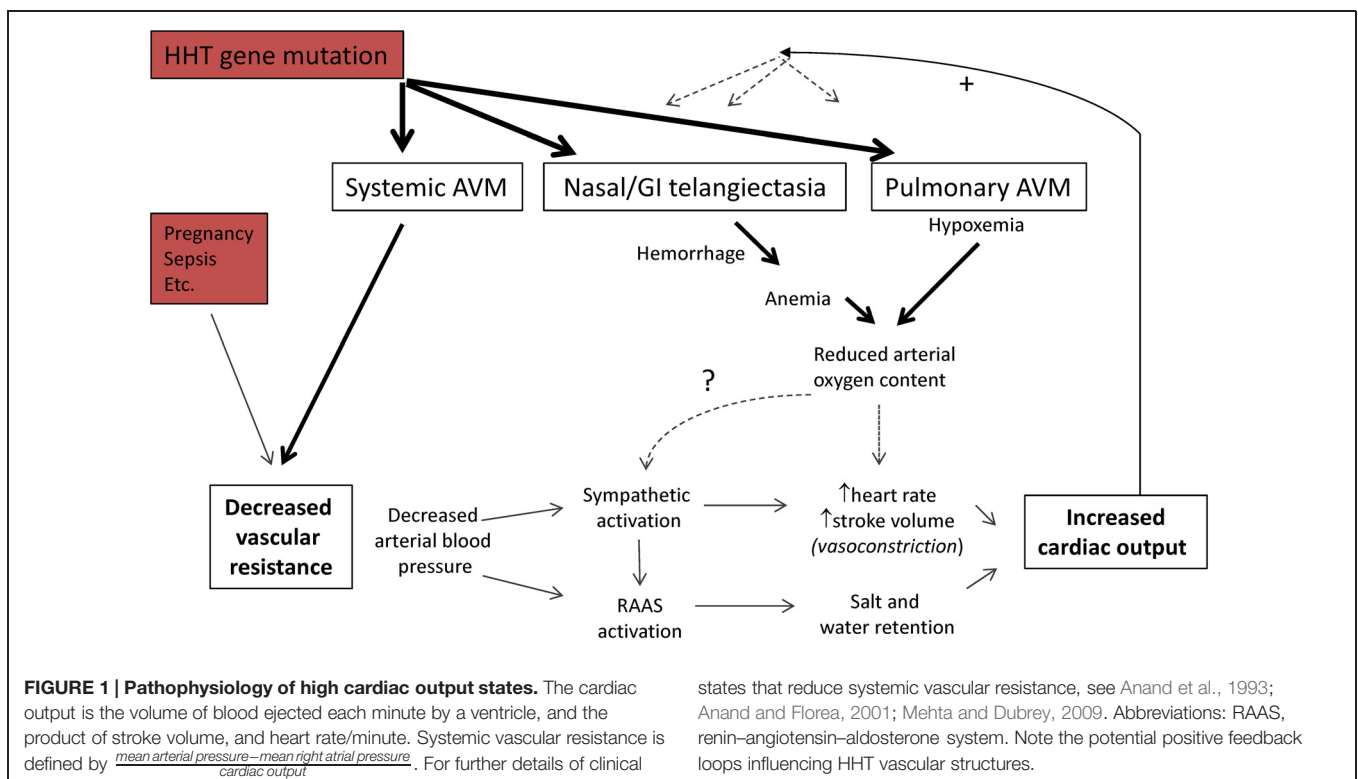

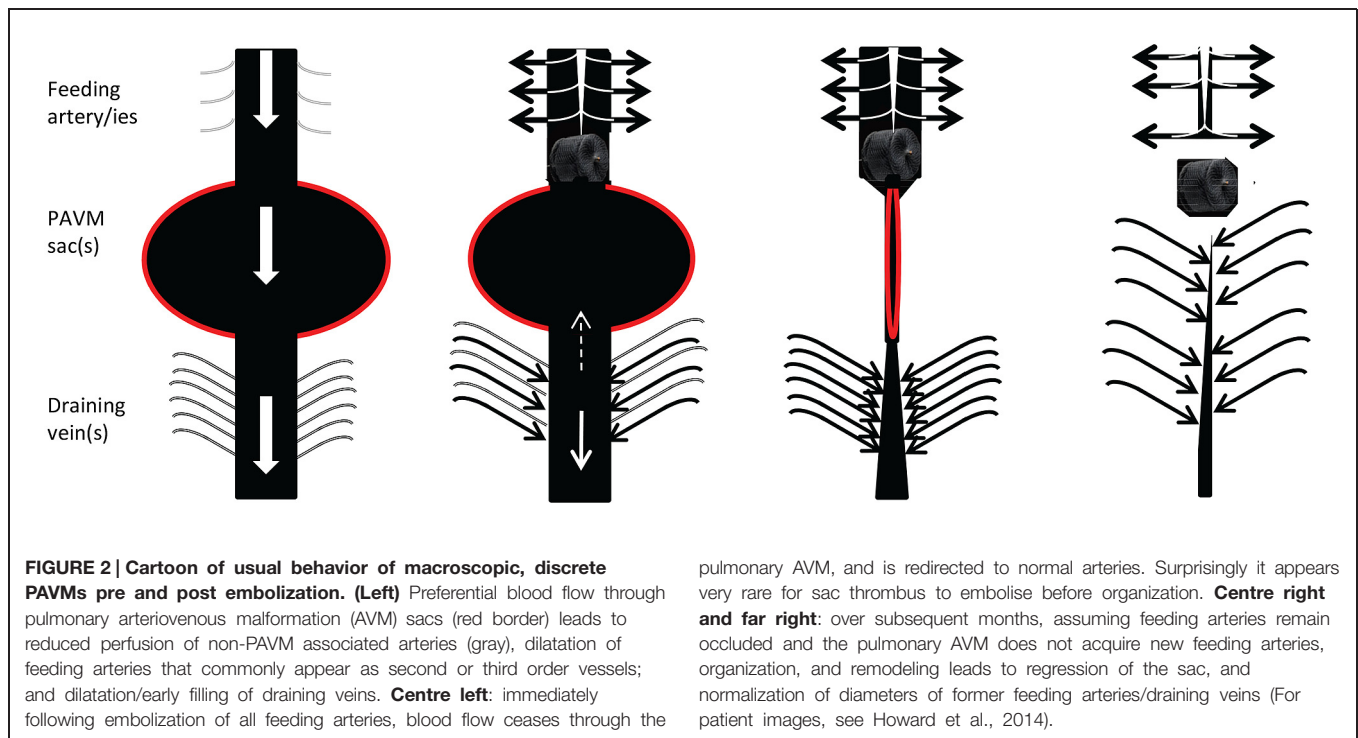

hepatic AVMs: 6 months treatment reduced the cardiac index from 5.1 L/min/m² to 4.1 L/min/m², and pulmonary hypertension regressed in five cases (Dupuis-Girod et al., 2012). In a separate study evaluating liver transplantation for severe hepatic AVMs, the mean cardiac index fell from 5.75 L/min/m² to 3.4 L/min/m² (Dupuis-Girod et al., 2010).

Hemorrhage, Iron Deficiency, and Anemia

Patients with HHT are prone to iron deficiency because of chronic and repeated blood losses from nasal and gastrointestinal telangiectasia. HHT telangiectasia have fragile walls, often lined by a single endothelial layer with no smooth muscle cells or pericytes, despite acting as conduits for blood at arterial pressure (Braverman et al., 1990).

Anemia develops because iron is required to synthesize hemoglobin. Iron handling is generally normal in HHT (Finnamore et al., 2013)- if total body iron stores fall, circulating levels of hepcidin also fall, facilitating iron absorption through the gastrointestinal tract, and iron recycling from hepatocytes and senescent erythrocytes (Ganz, 2013). Over time, if iron intake remains insufficient for needs, body stores are exhausted, leading to iron deficiency. The 'hemorrhage adjusted iron requirement' helps predict when iron deficiency is likely to occur, if additional iron supplements are not given (Finnamore et al., 2013).

Additional iron can be ingested orally, and/or administered through iron infusions. However, chronic anemia of a severity sufficient to require red cell (blood) transfusions is common in

HHT: One survey reported that 243/915 (26.6%) HHT patients had received a blood transfusion due to epistaxis (nosebleeds, Hoag et al., 2010), and another, that 39/220 (17.7%) patients had required blood transfusions on at least 10 separate occasions (Elphick and Shovlin, 2014).

Limiting HHT blood losses reduces the amount of iron required to avoid iron deficiency and anemia. Strategies include classical otorhinolaryngology surgery; limitation of epistaxis triggers such as hypertension (Purkey et al., 2014), allergic rhinitis/sinusitis (Purkey et al., 2014), dietary (Silva et al., 2013; Elphick and Shovlin, 2014), and drug precipitants (Folz et al., 2005; Devlin et al., 2013; Purkey et al., 2014); and newer medical treatments. Recent attention has focused on hormonal manipulations (Yaniv et al., 2009; Albiñana et al., 2010), thalidomide (Lebrin et al., 2010), tranexamic acid (Gaillard et al., 2014; Geithoff et al., 2014), and intranasal Bevacizumab (Karnezis and Davidson, 2012; Dupuis-Girod et al., 2014; Riss et al., 2014). There are a number of reports and small, uncontrolled case series reporting the benefits of systemic bevacizumab and other agents, though randomized trials are as yet lacking.

Anemia, Iron, and Cardiac Output

Chronic anemia leads to reduced systemic vascular resistance and high cardiac outputs in the general population (Porter and Watson, 1953; Anand et al., 1993; Hébert et al., 2004). Treatment of iron deficiency has beneficial effects in general heart failure (Ponikowski et al., 2014): benefits observed in the absence of anemia are attributed to the major iron requirements of tissues with high-energy demands such as the heart and skeletal muscle (Cohen-Solal et al., 2014).

For patients with HHT and hepatic AVMs, the largest prospective series identified iron deficiency anemia as the most common precipitant of high output cardiac failure (Buscarini et al., 2011). In the hepatic AVM-Bevacizumab trial (Dupuis-Girod et al., 2012), the relevance of reduced epistaxis (from 221 to 43 min/month), and modest hemoglobin increase, is not yet known.

Thromboses in a Hemorrhagic Condition

Despite their frequent hemorrhages, HHT patients are at risk of deep venous thromboses and pulmonary emboli, i.e., venous thromboemboli (VTE; Shovlin et al., 2007; Livesey et al., 2012). A study of 609 consecutive patients with HHT demonstrated an ~2.5-fold increase in VTE risk with low serum iron (Livesey et al., 2012). The association was evident in “healthy” HHT patients in the community, and appeared to be mediated through elevated coagulation factor VIII (Livesey et al., 2012), which is a well-established risk factor for first and recurrent VTE in the general population (Kyrle et al., 2000; Cosmi et al., 2008; Vormittag et al., 2009; Pabinger et al., 2013; Kovac et al., 2015).

Approximately 50% of HHT patients have pulmonary AVMs and are also at risk of paradoxical embolic strokes because systemic venous blood can bypass the normal pulmonary capillary filter (Shovlin, 2014a; Shovlin et al., 2014). In a study published 15 years ago, 34/67 patients with pulmonary AVMs had evidence of cerebral infarcts on MRI scans (Moussouttas et al., 2000). Myocardial infarcts are also attributed to paradoxical emboli in HHT patients with pulmonary AVMs (Clark et al., 2013). In a series of 497 consecutive patients with CT-proven pulmonary AVMs due to HHT, a low serum iron was a strong risk factor for a clinical ischemic stroke: for the same pulmonary AVMs, the stroke risk would approximately double with serum iron 6 $\mu\text{mol/L}$ compared to mid-normal range (Shovlin et al., 2014). Platelet studies confirmed overlooked data that iron deficiency is associated with exuberant platelet aggregation to 5HT/serotonin (Woods et al., 1977; Shovlin, 2014b; Shovlin et al., 2014).

Pulmonary AVMs and Hypoxemia

Pulmonary AVMs lead to low oxygen levels in the blood (hypoxemia) because they allow a fraction of pulmonary arterial blood to bypass the pulmonary capillary bed and hence gas exchange (Shovlin, 2014a).

However, in the chronic state, individuals with adequate iron supplies maintain their total arterial oxygen content (CaO_2) by increasing hemoglobin using an apparently graded erythrocytotic response (Santhirapala et al., 2014a). Similar findings are observed in the general population at altitude, when compensatory responses can be evident within 7 days (Ryan et al., 2014). For pulmonary AVM patients, compensations were shown to be less successful if iron deficiency was present (Santhirapala et al., 2014a). After successful embolization treatment of pulmonary AVMs, hematologic compensatory responses are lost. Patients appeared to reset to the same CaO_2 , unless there was an interim correction of iron deficiency (Santhirapala et al., 2014a).

Pulmonary AVMs also result in high cardiac outputs, with exact mechanisms differing to systemic AVMs, due to the lower blood oxygenation. At rest and on exercise, increased stroke volumes are utilized (Whyte et al., 1993; Howard et al., 2014; Vorselaars et al., 2014). The heart rate normally increases on standing, but in patients with pulmonary AVMs and a sudden drop in SaO_2 on standing, the heart rate increases further, inversely proportional to the fall in SaO_2 (Santhirapala et al., 2014b). After correction of hypoxemia by embolization treatments, hemodynamic compensatory responses are lost (Vorselaars et al., 2014).

The loss of both hematologic and hemodynamic compensatory responses following embolization helps explain why exercise capacity, and oxygen consumption are frequently no higher after embolization, despite substantial increases in SaO_2 (Howard et al., 2014; Shovlin, 2014a; Yasuda et al., 2015).

HHT-Independent Factors

Hemodynamics

HHT-independent causes of reduced systemic vascular resistance and high cardiac outputs include exercise, pyrexia, other forms of anemia, pregnancy, sepsis, liver cirrhosis, and use of systemic vasodilating agents (Anand and Florea, 2001; Mehta and Dubrey, 2009).

Hemorrhage

‘Hemorrhagic’ iron losses occur in multiple settings including menstruation, blood donation, and surgery. All lead to greater iron requirements for the HHT patient (Finnamore et al., 2013). Concurrent coagulation disorders, drugs (Devlin et al., 2013), and even dietary agents (Silva et al., 2013; Elphick and Shovlin, 2014) are reported to increase hemorrhagic losses in HHT.

Iron Handling

Iron handling is controlled by hepcidin, a liver-synthesized peptide hormone which is normally expressed at lower levels in iron deficiency, facilitating gastrointestinal iron absorption, and iron recycling from macrophages and hepatocytes, through the iron transporter ferroportin (Ganz, 2013). Active bleeding further represses hepcidin expression via erythroferrone (Kautz et al., 2014). However, inflammatory and other chronic disease states often result in inappropriately high hepcidin levels, and failure to absorb oral iron irrespective of doses ingested (Ganz, 2013). In HHT, the hepcidin/ferroportin axis appears to operate normally: generally, hepcidin levels are appropriately low in iron deficiency, displaying similar relationships to ferritin as for healthy controls (Finnamore et al., 2013). However, intercurrent illnesses are predicted to perturb these normal relationships, and aggravate iron deficiency.

Thromboses

A description of the potential causes of pathological venous and arterial thromboses is beyond the scope of this text. Surprisingly, of 379 patients with HHT who received antiplatelet or anticoagulant therapy (usually to treat or prevent VTE, ischemic strokes

or cardiac conditions), 153 (40.4%) reported no change in their nosebleeds, and 9 (2.4%) reported an improvement (Devlin et al., 2013).

Conversely, tamoxifen, raloxifene, tranexamic acid, thalidomide, and Bevacizumab that are used to treat HHT-related bleeding are also recognized in certain circumstances to expose patients to enhanced risk of thrombosis. To date, thrombotic events have not been reported in the HHT clinical trials, but a history of previous thrombosis is considered a contraindication to their use in HHT.

Conclusion

From a mechanistic perspective, these circulatory contributors to the phenotype in HHT increase the complexity of the disorder. New paradigms are added to current research foci,

and new ontology groupings to potential HHT modifier gene lists. Therapeutic targeting of hemorrhage and visceral AVMs in HHT remain major challenges. The states discussed above remind of the potential value of concurrent, simple treatment approaches, particularly preventing or correcting iron deficiency.

Acknowledgments

Dr. Shovlin thanks colleagues (especially Dr. James Jackson), students, and patients for helpful discussions. Work in Dr. Shovlin's laboratory is supported by donations from HHT families, including the Averil Macdonald and Margaret Straker Memorial Funds.

References

- Albiñana, V., Bernabeu-Herrero, M. E., Zarrabeitia, R., Bernabé, C., and Botella, L. M. (2010). Estrogen therapy for hereditary haemorrhagic telangiectasia (HHT): effects of raloxifene, on endoglin and ALK1 expression in endothelial cells. *Thromb. Haemost.* 103, 525–534. doi: 10.1160/TH09-07-0425
- Anand, I. S., Chandrashekar, Y., Ferrari, R., Poole-Wilson, P. A., and Harris, P. C. (1993). Pathogenesis of oedema in chronic severe anaemia: studies of body water and sodium, renal function, haemodynamic variables, and plasma hormones. *Br. Heart J.* 70, 357–362. doi: 10.1136/hrt.70.4.357
- Anand, I. S., and Florea, V. G. (2001). High output cardiac failure. *Curr. Treat. Options Cardiovasc. Med.* 3, 151–159.
- Braverman, I. M., Keh, A., and Jacobson, B. S. (1990). Ultrastructure and three-dimensional organization of the telangiectases of hereditary hemorrhagic telangiectasia. *J. Invest. Dermatol.* 95, 422–427. doi: 10.1111/1523-1747.ep12555569
- Buscarini, E., Leandro, G., Conte, D., Danesino, C., Daina, E., Manfredi, G., et al. (2011). Natural history and outcome of hepatic vascular malformations in a large cohort of patients with hereditary hemorrhagic telangiectasia. *Dig. Dis. Sci.* 56, 2166–2178. doi: 10.1007/s10620-011-1585-2
- Clark, K., Pyeritz, R. E., and Trerotola, S. O. (2013). Angina pectoris or myocardial infarctions, pulmonary arteriovenous malformations, hereditary haemorrhagic telangiectasia, and paradoxical emboli. *Am. J. Cardiol.* 112, 731–734. doi: 10.1016/j.amjcard.2013.04.052
- Cohen-Solal, A., Leclercq, C., Mebazaa, A., De Groote, P., Damy, T., Isnard, R., et al. (2014). Diagnosis and treatment of iron deficiency in patients with heart failure: expert position paper from French cardiologists. *Arch. Cardiovasc. Dis.* 107, 563–571. doi: 10.1016/j.acvd.2014.07.049
- Cosmi, B., Legnani, C., Cini, M., Favaretto, E., and Palareti, G. (2008). D-dimer and factor VIII are independent risk factors for recurrence after anticoagulation withdrawal for a first idiopathic deep vein thrombosis. *Thromb. Res.* 122, 610–617. doi: 10.1016/j.thromres.2007.12.024
- de Gussem, E. M., Lausman, A. Y., Beder, A. J., Edwards, C. P., Blanker, M. H., Terbrugge, K. G., et al. (2014). Outcomes of pregnancy in women with hereditary hemorrhagic telangiectasia. *Obstet. Gynecol.* 123, 514–520. doi: 10.1097/AOG.0000000000000120
- Devlin, H. L., Hosman, A. E., and Shovlin, C. L. (2013). Antiplatelets and anticoagulants in hereditary hemorrhagic telangiectasia. *New Engl. J. Med.* 368, 876–878. doi: 10.1056/NEJMc1213554
- Dupuis-Girod, S., Ambrun, A., Decullier, E., Samson, G., Roux, A., Fargeton, A. E., et al. (2014). ELLIPSE Study: a Phase 1 study evaluating the tolerance of bevacizumab nasal spray in the treatment of epistaxis in hereditary hemorrhagic telangiectasia. *MAbs* 6, 794–799. doi: 10.4161/mabs.28025
- Dupuis-Girod, S., Chesnais, A. L., Ginon, I., Dumortier, J., Saurin, J. C., Finet, G., et al. (2010). Long-term outcome of patients with hereditary hemorrhagic telangiectasia and severe hepatic involvement after orthotopic liver transplantation: a single-center study. *Liver Transpl.* 16, 340–347. doi: 10.1002/lt.21990
- Dupuis-Girod, S., Ginon, I., Saurin, J. C., Marion, D., Guillot, E., Decullier, E., et al. (2012). Bevacizumab in patients with hereditary hemorrhagic telangiectasia and severe hepatic vascular malformations and high cardiac output. *JAMA* 307, 948–955. doi: 10.1001/jama.2012.250
- Elphick, A., and Shovlin, C. L. (2014). Relationships between epistaxis, migraines, and triggers in hereditary hemorrhagic telangiectasia. *Laryngoscope* 124, 1521–1528. doi: 10.1002/lary.24526
- Ference, B. A., Shannon, T. M., White, R. I., Zawin, M., and Burdge, C. M. (1994). Life threatening pulmonary hemorrhage with pulmonary arteriovenous malformations and hereditary hemorrhagic telangiectasia. *Chest* 106, 1387–1392. doi: 10.1378/chest.106.5.1387
- Finnamore, H., Le Couteur, J., Hickson, M., Busbridge, M., Whelan, K., and Shovlin, C. L. (2013). Hemorrhage-adjusted iron requirements, hematinics and hepcidin define hereditary hemorrhagic telangiectasia as a model of hemorrhagic iron deficiency. *PLoS ONE* 8:e76516. doi: 10.1371/journal.pone.0076516
- Folz, B. J., Tennie, J., Lippert, B. M., and Werner, J. A. (2005). Natural history and control of epistaxis in a group of German patients with Rendu-Osler-Weber disease. *Rhinology* 43, 40–46.
- Gaillard, S., Dupuis-Girod, S., Boutitie, F., Rivière, S., Morinière, S., Hatron, P. Y., et al. (2014). Tranexamic acid for epistaxis in hereditary hemorrhagic telangiectasia patients: a European cross-over controlled trial in a rare disease. *J. Thromb. Haemost.* 12, 1494–1502. doi: 10.1111/jth.12654
- Ganz, T. (2013). Systemic iron homeostasis. *Physiol. Rev.* 93, 1721–1741. doi: 10.1152/physrev.00008.2013
- Geisthoff, U. W., Seyfert, U. T., Kübler, M., Bieg, B., Plinkert, P. K., and König, J. (2014). Treatment of epistaxis in hereditary hemorrhagic telangiectasia with tranexamic acid – a double-blind placebo-controlled cross-over phase IIIB study. *Thromb. Res.* 134, 565–571. doi: 10.1016/j.thromres.2014.06.012
- Hébert, P. C., Van der Linden, P., Biro, G., and Hu, L. Q. (2004). Physiologic aspects of anaemia. *Crit. Care Clin.* 20, 187–212. doi: 10.1016/j.ccc.2004.01.001
- Hoag, J. B., Terry, P., Mitchell, S., Reh, D., and Merlo, C. A. (2010). An epistaxis severity score for hereditary hemorrhagic telangiectasia. *Laryngoscope* 120, 838–843. doi: 10.1002/lary.20818
- Howard, L. S., Santhirapala, V., Murphy, K., Mukherjee, B., Busbridge, M., Tighe, H. C., et al. (2014). Cardiopulmonary exercise testing demonstrates maintenance of exercise capacity in hypoxemic patients with pulmonary arteriovenous malformations. *Chest* 146, 709–718. doi: 10.1378/chest.13-2988
- Karnezis, T. T., and Davidson, T. M. (2012). Treatment of hereditary hemorrhagic telangiectasia with submucosal and topical bevacizumab therapy. *Laryngoscope* 122, 495–497. doi: 10.1002/lary.22501
- Kautz, L., Jung, G., Valore, E. V., Rivella, S., Nemeth, E., and Ganz, T. (2014). Identification of erythroferrone as an erythroid regulator of iron metabolism. *Nat. Genet.* 46, 678–684. doi: 10.1038/ng.2996

- Kovac, M., Kovac, Z., Tomasevic, Z., Vucicevic, S., Djordjevic, V., Pruner, I., et al. (2015). Factor V Leiden mutation and high FVIII are associated with an increased risk of VTE in women with breast cancer during adjuvant tamoxifen – Results from a prospective, single center, case control study. *Eur. J. Intern. Med.* 26, 63–67. doi: 10.1016/j.ejim.2014.12.015
- Kyrle, P. A., Minar, E., Hirsch, M., Bialonczyk, C., Stain, M., Schneider, B., et al. (2000). High plasma levels of factor VIII and the risk of recurrent venous thromboembolism. *New Engl. J. Med.* 343, 457–462. doi: 10.1056/NEJM200008173430702
- Lebrin, F., Srun, S., Raymond, K., Martin, S., van den Brink, S., Freitas, C., et al. (2010). Thalidomide stimulates vessel maturation and reduces epistaxis in individuals with hereditary hemorrhagic telangiectasia. *Nat. Med.* 16, 420–428. doi: 10.1038/nm.2131
- Livesey, J. A., Manning, R. A., Meek, J. H., Jackson, J. E., Kulinskaya, E., Laffan, M. A., et al. (2012). Low serum iron levels are associated with elevated plasma levels of coagulation factor VIII and pulmonary emboli/deep venous thromboses in replicate cohorts of patients with hereditary haemorrhagic telangiectasia. *Thorax* 67, 328–333. doi: 10.1136/thoraxjnl-2011-201076
- McDonald, J., Bayrak-Toydemir, P., and Pyeritz, R. E. (2011). Hereditary hemorrhagic telangiectasia: an overview of diagnosis, management, and pathogenesis. *Genet. Med.* 13, 607–616. doi: 10.1097/GIM.0b013e3182136d32
- Mehta, P. A., and Dubrey, S. W. (2009). High output heart failure. *QJM* 102, 235–241. doi: 10.1093/qjmed/hcn147
- Moussouttas, M., Fayad, P., Rosenblatt, M., Hashimoto, M., Pollak, J., Henderson, K., et al. (2000). Pulmonary arteriovenous malformations: cerebral ischemia and neurologic manifestations. *Neurology* 55, 959–964. doi: 10.1212/WNL.55.7.959
- Owens, C. D. (2010). Adaptive changes in autogenous vein grafts for arterial reconstruction: clinical implications. *J. Vasc. Surg.* 51, 736–746. doi: 10.1016/j.jvs.2009.07.102
- Pabinger, I., Thaler, J., and Ay, C. (2013). Biomarkers for prediction of venous thromboembolism in cancer. *Blood* 122, 2011–2018. doi: 10.1182/blood-2013-04-460147
- Ponikowski, P., van Veldhuisen, D. J., Comin-Colet, J., Ertl, G., Komajda, M., Mareev, V., et al. (2014). Beneficial effects of long-term intravenous iron therapy with ferric carboxymaltose in patients with symptomatic heart failure and iron deficiency. *Eur. Heart J.* doi: 10.1093/eurheartj/ehu385 [Epub ahead of print].
- Porter, W. B., and Watson, J. G. (1953). The heart in anaemia. *Circulation* 8, 111–116. doi: 10.1161/01.CIR.8.1.111
- Purkey, M. R., Seeskin, Z., and Chandra, R. (2014). Seasonal variation and predictors of epistaxis. *Laryngoscope* 124, 2028–2033. doi: 10.1002/lary.24679
- Riss, D., Burian, M., Wolf, A., Kranebitter, V., Kaider, A., and Arnoldner, C. (2014). Intranasal submucosal bevacizumab for epistaxis in hereditary hemorrhagic telangiectasia: a double-blind, randomized, placebo-controlled trial. *Head Neck* [Epub ahead of print].
- Ryan, B. J., Wachsmuth, N. B., Schmidt, W. F., Byrnes, W. C., Julian, C. G., Lovering, A. T., et al. (2014). AltitudeOmics: rapid hemoglobin mass alterations with early acclimatization to and de-acclimatization from 5260 m in healthy humans. *PLoS ONE* 9:e108788. doi: 10.1371/journal.pone.0108788
- Santhirapala, V., Williams, L. C., Tighe, H. C., Jackson, J. E., and Shovlin, C. L. (2014a). Arterial oxygen content is precisely maintained by graded erythrocytic responses in settings of high/normal serum iron levels, and predicts exercise capacity: an observational study of hypoxaemic patients with pulmonary arteriovenous malformations. *PLoS ONE* 9:e90777. doi: 10.1371/journal.pone.0090777
- Santhirapala, V., Chamali, B., McKernan, H., Tighe, H. C., Williams, L. C., Springett, J. T., et al. (2014b). Orthodeoxia and postural orthostatic tachycardia in patients with pulmonary arteriovenous malformations: a prospective 8-year series. *Thorax* 69, 1046–1047. doi: 10.1136/thoraxjnl-2014-205289
- Shovlin, C. L. (2010). Hereditary hemorrhagic telangiectasia: pathogenesis, diagnosis and treatment. *Blood Rev.* 24, 203–219. doi: 10.1016/j.blre.2010.07.001
- Shovlin, C. L. (2014a). Pulmonary arteriovenous malformations. *Am. J. Respir. Crit. Care Med.* 190, 1217–1228. doi: 10.1164/rccm.201407-1254CI
- Shovlin, C. L. (2014b). Iron deficiency, ischaemic strokes, and right-to-left shunts: from pulmonary arteriovenous malformations to patent foramen ovale? *Intract. Rare Dis. Res.* 3, 60–64. doi: 10.5582/irdr.2014.01008
- Shovlin, C. L., Chamali, B., Santhirapala, V., Livesey, J. A., Angus, G., and Manning, R., et al. (2014). Ischaemic strokes in patients with pulmonary arteriovenous malformations and hereditary hemorrhagic telangiectasia: associations with iron deficiency and platelets. *PLoS ONE* 9:e88812. doi: 10.1371/journal.pone.0088812
- Shovlin, C. L., Sodhi, V., McCarthy, A., Lasjaunias, P., Jackson, J. E., and Sheppard, M. N. (2008). Estimates of maternal risks of pregnancy for women with hereditary haemorrhagic telangiectasia (Osler-Weber-Rendu syndrome): suggested approach for obstetric services. *BJOG* 115, 1108–1115. doi: 10.1111/j.1471-0528.2008.01786.x
- Shovlin, C. L., Sulaiman, N. L., Govani, F. S., Jackson, J. E., and Begbie, M. E. (2007). Elevated factor VIII in hereditary haemorrhagic telangiectasia (HHT): association with venous thromboembolism. *Thromb. Haemost.* 98, 1031–1039.
- Shovlin, C. L., Winstock, A. R., Peters, A. M., Jackson, J. E., and Hughes, J. M. B. (1995). Medical complications of pregnancy in hereditary haemorrhagic telangiectasia. *Quart. J. Med.* 88, 879–887.
- Silva, B. M., Hosman, A. E., Devlin, H. L., and Shovlin, C. L. (2013). Lifestyle and dietary influences on nosebleed severity in hereditary hemorrhagic telangiectasia. *Laryngoscope* 123, 1092–1099. doi: 10.1002/lary.23893
- Vormittag, R., Simanek, R., Ay, C., Dunkler, D., Quehenberger, P., Marosi, C., et al. (2009). High factor VIII levels independently predict venous thromboembolism in cancer patients: the cancer and thrombosis study. *Arterioscler. Thromb. Vasc. Biol.* 29, 2176–2181. doi: 10.1161/ATVBAHA.109.190827
- Vorselaars, V. M., Velthuis, S., Mager, J. J., Snijder, R. J., Bos, W. J., Vos, J. A., et al. (2014). Direct haemodynamic effects of pulmonary arteriovenous malformation embolisation. *Neth. Heart J.* 22, 328–333.
- Whyte, M. K., Hughes, J. M., Jackson, J. E., Peters, A. M., Hempleman, S. C., Moore, D. P., et al. (1993). Cardiopulmonary response to exercise in patients with intrapulmonary vascular shunts. *J. Appl. Physiol.* 75, 321–328.
- Woods, H. F., Youdim, M. B. H., Boullin, D., and Callender, S. (1977). “Monoamine metabolism and platelet function in iron-deficiency anaemia: iron metabolism,” in *Proceedings of the CIBA Foundation Symposium 51* (Amsterdam: Elsevier), 227–248.
- Yaniv, E., Preis, M., Hadar, T., Shvero, J., and Haddad, M. (2009). Antiestrogen therapy for hereditary hemorrhagic telangiectasia: a double-blind placebo-controlled clinical trial. *Laryngoscope* 119, 284–288. doi: 10.1002/lary.20065
- Yasuda, W., Jackson, J. E., Layton, D. M., and Shovlin, C. L. (2015). Hypoxaemia, sport and polycythaemia: a case from Imperial College London. *Thorax* doi: 10.1136/thoraxjnl-2014-206381

Conflict of Interest Statement: The author declares that the research was conducted in the absence of any commercial or financial relationships that could be construed as a potential conflict of interest.

Copyright © 2015 Shovlin. This is an open-access article distributed under the terms of the Creative Commons Attribution License (CC BY). The use, distribution or reproduction in other forums is permitted, provided the original author(s) or licensor are credited and that the original publication in this journal is cited, in accordance with accepted academic practice. No use, distribution or reproduction is permitted which does not comply with these terms.