### Check for updates

### OPEN ACCESS

EDITED BY Zhaokang Cheng, Washington State University Health Sciences Spokane, United States

REVIEWED BY Lauren Wasson, Harvard Medical School, United States Yuening Liu, Salk Institute for Biological Studies, United States

CORRESPONDENCE Pengbin Lai Zzsyynfm@126.com Jiapeng Kang 24520191153722@stu.xmu.edu.cn

<sup>†</sup>These authors share first authorship

<sup>+</sup>These authors have contributed equally to this work and share last authorship

RECEIVED 17 February 2024 ACCEPTED 24 June 2024 PUBLISHED 10 July 2024

#### CITATION

Zheng H, Kang H, Qiu Y, Xie L, Wu J, Lai P and Kang J (2024) Novel *PRKAR1A* mutation in Carney complex: a case report and literature review. *Front. Endocrinol.* 15:1384956. doi: 10.3389/fendo.2024.1384956

#### COPYRIGHT

© 2024 Zheng, Kang, Qiu, Xie, Wu, Lai and Kang. This is an open-access article distributed under the terms of the Creative Commons Attribution License (CC BY). The use, distribution or reproduction in other forums is permitted, provided the original author(s) and the copyright owner(s) are credited and that the original publication in this journal is cited, in accordance with accepted academic practice. No use, distribution or reproduction is permitted which does not comply with these terms.

# Novel *PRKAR1A* mutation in Carney complex: a case report and literature review

Huaqiang Zheng<sup>1†</sup>, Hong Kang<sup>2†</sup>, Yizhen Qiu<sup>3</sup>, Liangxiao Xie<sup>1</sup>, Jinzhi Wu<sup>1</sup>, Pengbin Lai<sup>1\*†</sup> and Jiapeng Kang<sup>4\*†</sup>

<sup>1</sup>Department of Endocrinology, Zhangzhou Municipal Hospital, Zhangzhou Municipal Hospital Affiliated of Fujian Medical University, Zhangzhou, China, <sup>2</sup>Department of Dermatology, Zhangzhou Municipal Hospital, Zhangzhou Municipal Hospital Affiliated of Fujian Medical University, Zhangzhou, China, <sup>3</sup>Department of Neurology Critical Care Medicine, Zhangzhou Municipal Hospital, Zhangzhou Municipal Hospital Affiliated of Fujian Medical University, Zhangzhou Municipal Hospital, Zhangzhou Municipal Hospital Affiliated of Fujian Medical University, Zhangzhou, China, <sup>4</sup>Department of Medical Oncology, Zhangzhou Municipal Hospital, Zhangzhou Municipal Hospital Affiliated of Fujian Medical University, Zhangzhou, China

**Objective:** Carney complex is a rare autosomal dominant syndrome that has been shown to be associated with inactivation due to *PRKAR1A* mutations. We revealed a novel *PRKAR1A* gene mutation in Chinese patient with Carney complex and review the literature to enhance understanding of Carney complex.

**Case presentation:** A 23-year-old Chinese male patient with a family history cardiac myxoma was admitted to our Department of Endocrinology because of central obesity and hyperpigmentation. Physical examination revealed a maximum blood pressure of 150/93mmHg, a waist circumference of 102cm, a weight of 70kg, a height of 170cm, and a BMI of 24.22kg/m2. Additionally, there was spotty skin pigmentation on the lip mucosa, purple striae on the abdomen, thin skin on both legs, and visible veins. Blood examination revealed hypercortisolemia, decreased adrenocorticotropic hormone (ACTH) levels and failure to suppress cortisol with low and high-dose dexamethasone suppression tests. Magnetic resonance imaging (MRI) scan revealed multiple small adrenal nodules and Retroperitoneal neurogenic tumor. Genetic testing showed a novel heterozygous mutation in exon 5 of PRKAR1A (c.500\_502 + 8delAAGGTAAGGGC). The patient underwent resection of the right adrenal gland and retroperitoneal neoplasms in 2020. Postoperative pathology following the right adrenal gland resection showed nodular hyperplasia of the adrenal cortex. The pathology from the retroperitoneal tumor resection revealed spindle cell tumors rich in pigment and cells. The patient was diagnosed as Carney complex according to Stratakis CA in 2001 guidelines. After long-term follow-up, the patient's condition was stable, with weight loss, waist circumference reduction, significantly lower cortisol levels, and normal blood lipids.

**Conclusion:** This case reported a Carney complex in a Chinese patient, characterized clinically by non-ACTH-dependent Cushing's syndrome, familial recurrent cardiac myxomas, psammomatous melanotic schwannoma (PMS) and skin and mucosal pigmentation. A novel subtype of *PRKAR1A* mutation was discovered, which may affect the characteristics of the *PRKAR1A* protein and contribute to the development of Carney complex.

#### KEYWORDS

Carney complex, PRKAR1A gene, gene mutation, case report, PPNAD

01

#### 10.3389/fendo.2024.1384956

### 1 Introduction

Carney complex is a rare autosomal dominant genetic disorder characterized by myxoma, skin pigmentation, and endocrine hyperfunction, which was first described by J. Aiden Carney in 1985 and later named Carney complex (1, 2). The epidemiology of Carney complex is still unclear, and up to now, more than 1,000 patients have been reported to have Carney complex worldwide. The pathogenesis of Carney complex has been confirmed to be related to gene mutations. Currently, the pathogenic genes reported include PRKAR1A (3), PRKACA (4), PRKACB (5), PDE11A (6), PDE8B (7), etc. In addition, researchers found that the CNC2 locus on chromosome 2p16 was also associated with the pathogenesis of Carney complex (8). Among which PRKAR1A gene mutation was founded in more than 70% of Carney complex cases (3). PRKAR1A is a tumor suppressor gene located in the 17q23-24 region of the human chromosome (Figure 1), encoding the regulatory subunit of cAMPdependent protein kinase A (PKA). PKA is an important signaling protein kinase involved in regulating cellular metabolism, differentiation, and proliferation (9, 10). Furthermore, PKA also is instrumental in maintaining cardiac function and is implicated in the pathogenesis of cardiac diseases (11). Mutations in the PRKAR1A gene lead to abnormalities in the cAMP/PKA signaling pathway, which can disrupt normal cellular function. These functional abnormalities may contribute to the development of skin pigmentation disorders and the formation of endocrine tumors, including primary pigmented nodular adrenocortical disease (PPNAD), growth hormone-secreting pituitary adenomas, thyroid tumors, and thyroid cancer in Carney complex patients. Non-endocrine tumors associated with *PRKARIA* mutations include cardiac myxomas, cutaneous myxomas, and melanotic schwannomas.

The diagnosis of Carney complex currently relies on clinical manifestations, family history, and molecular genetic testing. Treatment options for Carney complex are tailored to individual patients based on the specific disease manifestations and may include surgical resection of tumors, radiation therapy, and pharmacological interventions. In this article, we reported a case of Carney complex presenting with non-ACTH-dependent Cushing syndrome, familial recurrent cardiac myxomas, and mucocutaneous pigmentation. Additionally, we identified a novel *PRKAR1A* mutation in this patient, which may result in defects in protein kinase function and contribute to disease pathogenesis. This finding helps enhance our understanding of the diagnosis and treatment of Carney complex and may contribute to improved clinical outcomes for affected patients.

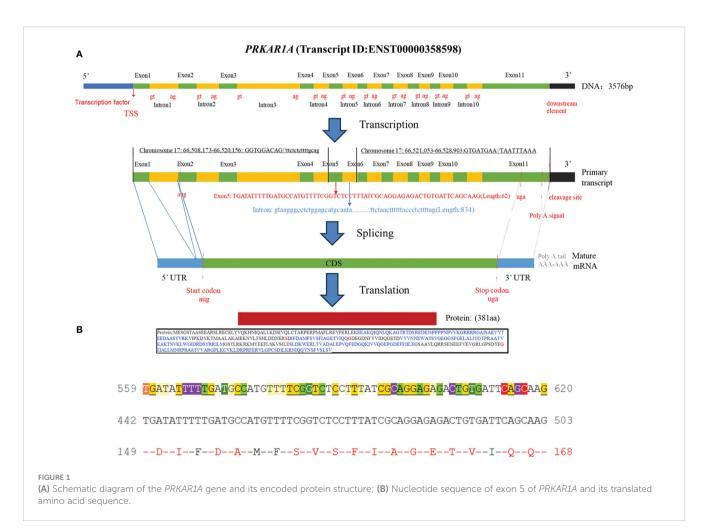

### 2 Case report

A 23-year-old Chinese male was admitted to our Endocrinology Department of Zhangzhou Municipal Hospital due to obesity and hyperpigmentation. Physical examination revealed that a maximum blood pressure 150/93mmHg, waist circumference 102cm, weight 70kg, height 170cm, BMI 24.22kg/m2, full moon face, several spotty skin pigmentation on the lip mucosa (Figure 2A), Buffalo hump (Figure 2B), central obesity and purple striae of the abdomen (Figure 2C), thin skin on both legs and bare veins (Figure 2D). The patient's signs and symptoms suggest Cushing's syndrome and should be further evaluated. He had medical history of recurrent cardiac myxoma and underwent cardiac myxoma surgery in 2006 and 2012 respectively, and recovered well after surgery. His father has a history of cardiac myxoma and underwent cardiac myxoma surgery in July 2018. The lab report indicates elevated serum cortisol levels, decreased serum adrenocorticotropic hormone (ACTH) levels, and elevated urinary free cortisol levels. The classic low-dose dexamethasone suppression test (1mg) shows no suppression of cortisol. Similarly, the high-dose dexamethasone suppression test (8mg) also indicates no suppression. Serum sex hormones and thyroid function tests are within normal limits (Table 1 "Before diagnosis"). These findings suggest an abnormal elevation in cortisol rhythm with reduced ACTH levels, and both the low-dose and highdose dexamethasone suppression tests indicate that cortisol is not suppressed, suggesting a non-ACTH-dependent Cushing's syndrome.

The magnetic resonance imaging (MRI) scan revealed multiple small nodules in the bilateral adrenal glands, with the larger one measuring about 0.8cmX0.6cm (Figure 2F). The lumbar L3-4 vertebral body was occupied retroperitoneally, suggesting neurogenic tumor (Figure 2G). Echocardiography (post-cardiac myxoma surgery) indicates an ejection fraction of 58%, with mild mitral and tricuspid regurgitation. In October 2020, the patient underwent laparoscopic-assisted right adrenalectomy and retroperitoneal neoplasms resection in the 900th Hospital. After right adrenalectomy, postoperative pathology showed irregular tissue, medium texture, gray-brown section, golden vellow foci, and nodular hyperplasia of the adrenal cortex. Combined with blood test results, the patient was diagnosed with primary pigmented nodular adrenal diseases (PPNAD). After retroperitoneal neoplasms resection, postoperative pathology showed a nodule measuring about 3.7cm×3.1cm×2.3cm, gray-black section, soft texture, clear boundary, spindle cell tumor rich in pigment and fat. Immunohistochemical staining showed: HMB45 +++, S-100 +, Ki-67 <1%, Melan A ++, SOX10 +++, P16 +, H3K27ME3 +, PAS + (positive for lamellar calcification bodies), diagnosed as psammomatous melanotic schwannoma (PMS). Plain and enhanced MRI scans of the brain showed bilateral paraventricular infarction, with no abnormalities in the pituitary gland. Color Doppler ultrasound showed abnormal echo nodules in the left testis and calcified plaques in the right testis. Cardiac color Doppler ultrasound showed a small amount of regurgitation in the mitral

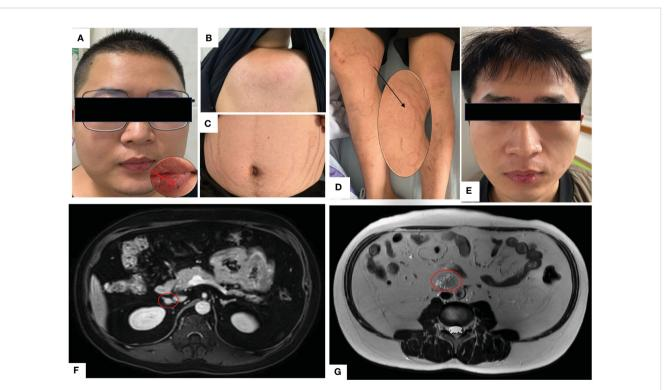

#### FIGURE 2

(A) Full moon face, pigmented moles on the lips; (B) Buffalo hump; (C) Purple lines on the abdomen; (D) Thin skin on both lower limbs, exposed veins; (E) Two years after undergoing unilateral adrenalectomy, the patient's full moon face disappeared during follow-up. (F) Abdominal MRI with contrast shows multiple small nodules in bilateral adrenal glands, with the largest nodule measuring approximately 10mmx9mm. (G) Abdominal MRI T2-weighted imaging demonstrates a mass in the retroperitoneal space at the level of the L3-4 vertebral bodies, measuring approximately 31mmx26mmx36mm.

Detection content	Before diagnosis	One years after unilateral adrenalectomy	Two years after unilateral adrenalectomy
Serum cortisol (0:00am)	21 (<10ug/dl)	-	-
Serum cortisol (8:00am)	23.5 (8.7-22.4ug/dl)	10.7 (8.7-22.4 ug/dl)	12.8 (8.7-22.4 ug/dl)
Serum cortisol (4:00pm)	21.1 (<10ug/dl)	-	-
Adrenocorticotropic hormone (ACTH)	0.58 (1.6-13.9pmol/L)	-	-
24 h Urinary cortisol	1431 (39-348ug/day)	460.2 (39-348ug/day)	-
Classic low-dose dexamethasone test (1mg)	Cortisol:246.4ug/L; ACTH:2.39pg/ml. Result: Not inhibited	-	-
High-dose dexamethasone suppression test (8mg)	Cortisol:296.7ug/L; ACTH:2.25pg/ml. Result: Not inhibited	-	-
Triglycerides (TG)	2.12 (0.56-1.7 mmol/L)	0.50 (0.56-1.7 mmol/L)	0.95 (0.56-1.7 mmol/L)
Total cholesterol (CHOL)	7.62 (3.0-6.0 mmol/L)	5.28 (3.0-6.0 mmol/L)	-
High Density Lipoprotein (HDL-C)	1.92 (0.8-1.7 mmol/L)	2.01 (0.8-1.7 mmol/L)	-
Low density lipoprotein (LDL-C)	4.43 (2-3.6 mmol/L)	2.91 (2-3.6 mmol/L)	2.69 (2-3.6 mmol/L)
Blood sugar	4.13 (3.5-6.0 mmol/L)	4.14 (3.5-6.0 mmol/L)	-
Free triiodothyronine (FT3)	3.98 (3.1-6.8 pmol/L)	5.38 (3.1-6.8 pmol/L)	-
Free thyroxine (FT4)	8.3 (7.5-21.1 pmol/L)	11.2 (7.5-21.1 pmol/L)	-
Thyroid-stimulating hormone 3 (TSH3)	1.22 (0.34-5.6 Uiu/mL)	2.06 (0.34-5.6 Uiu/mL)	-
Testosterone	2.05 (0.1-0.8ng/mL)	-	-
Progesterone	3.01 (1.27-2.67nmol/L)	-	-
Prolactin	8.10 (3.34-26.72ng/mL)	-	-
Growth hormone	0.157 (0.003-0.97ng/mL)	-	-

TABLE 1 Parameters for blood tests in the long-term follow-up of patients.

-, means that the examination was not performed in this follow-up.

and tricuspid valves, with no abnormalities in the overall systolic and diastolic function of the left ventricle. Thyroid ultrasound showed no obvious abnormalities.

With the consent of the patient and his family, we collected peripheral blood samples from the patient and his parents for whole exome sequencing. The genome sequence report revealed that a novel c.500\_502 + 8del in exon 5 of the *PRKAR1A* gene, situated on chromosome chr17:66520216 (Figure 3). According to the 2001 Stratakis CA Carney complex diagnostic criteria (12), the patient met the diagnostic criteria of labial nevus, cardiac myxoma, pigmented nodular adrenocortical disease (PPNAD), psammomatous melanotic schwannoma (PMS), and testicular calcification (Table 2), and was diagnosed with Carney complex. After long-term follow-up, the patient's condition was stable, with weight loss, facial moon facies disappeared (Figure 2E), waist circumference reduction, significantly lower cortisol levels, and normal blood lipids (Figure 4, Table 1).

## **3** Discussion

In this article, we described a typical case of Carney complex, in which the patient's clinical manifestations are characterized by nonACTH-dependent Cushing's syndrome, recurrent cardiac myxoma, psammomatous melanotic schwannoma (PMS) and skin mucosal lesions as the main clinical features. The patient's father also has a history of cardiac myxoma, and genetic testing indicates a deletion mutation (c.500\_502 + 8del) in the *PRKAR1A* gene for both the patient and the father. According to the Carney complex diagnostic criteria established by Stratakis CA in 2001 (12), the patient was diagnosed with Carney complex.

Carney complex is a rare autosomal dominant genetic syndrome caused mainly by mutations in the *PRKAR1A* gene, which encodes the regulatory subunit  $\alpha$  of the cAMP-dependent protein kinase A (PKA) (3, 10). More than 130 different *PRKAR1A* variants have been found in more than 400 unrelated families, with most mutations occurring in a single family, among which nonsense mutations, frameshift mutations, and splicing site mutations account for the majority (1).Most *PRKAR1A* gene mutations result in nonsense-mediated mRNA decay (NMD), leading to loss or dysfunction of the RI $\alpha$  protein encoded by *PRKAR1A* and activation of the cAMP-PKA signaling pathway, which is considered the most common cause of the disease (13, 14). In this study, we report a novel *PRKAR1A* gene deletion mutation (c.500\_502 + 8del) located in exon 5 at chromosome position

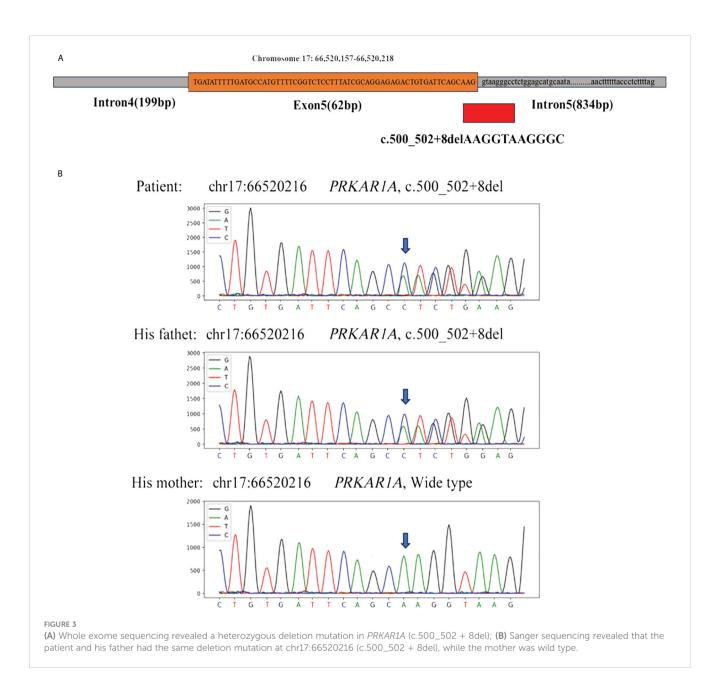

chr17:66520216-66520226, and this deletion mutation has not been previously reported in cases of Carney complex. To gain further insights into the functional impact of this mutation, we utilized the MutationTaster database (https://mutationtaster.org/) (15). According to the database analysis, the c.500\_502 + 8del mutation in PRKAR1A is predicted to be disease-causing. This prediction is based on the frameshift from the mutation, which alters splice sites and subsequently the amino acid sequence. These changes have the potential to influence the protein's features and contribute to the development of the disease. The HSF (16) and SpliceAI (17) databases indicate that the c.500\_502 + 8del mutation in the PRKAR1A gene disrupts the original Donor site, potentially affecting splicing. Thus, this mutation is related to the occurrence of Carney complex disease, and may alter the characteristics of proteins, contributing to the onset and progression of the patient's condition. Carney complex has a high phenotypic

variability, and the genotype-phenotype correlation is not yet clear. In this case, the same mutation was also found in the patient's father, while his mother had the wild type. Interestingly, with the same mutation type, his father only exhibited cardiac myxomas and lip pigmentations, with the onset of cardiac myxomas occurring later in life. However, *PRKAR1A* gene mutation testing is helpful for the diagnosis of Carney complex. Therefore, Genetic testing is recommended for relatives of suspected or confirmed Carney complex patients.

The clinical manifestations of Carney complex are complex, mainly manifested as dysfunction of the endocrine system, various pigmented lesions of the skin and mucosa, and tumorous diseases. Endocrine over-activation is one of the main characteristics of the disease in patients with Carney complex. Patients with Carney complex may have dysfunction of various endocrine glands, including the pituitary, adrenal glands, thyroid glands, gonadal

TABLE 2 Diagr	nostic criteria	for CNC	by Stratakis	CA in	2001.
---------------	-----------------	---------	--------------	-------	-------

	Content		
Major criteria	1. Spotty skin pigmentation in typical distribution.		
	2. Cutaneous/mucosal or cardiac myxoma.		
	3. Breast myxomatosis.		
	4. PPNAD or paradoxically positive Liddle's test		
	5. Acromegaly secondary to GH adenoma.		
	6. Large calcified testicular tumor (LCCSCT) thyroid carcinoma.		
	7. Psammomatous melanotic schwannoma (PMS).		
	8. Multiple epithelioid blue nevus.		
	9. Breast ductal adenoma.		
	10. Osteochondromyxoma.		
	11. Thyroid carcinoma or multiple hypoechoic nodules on thyroid ultrasonography		
Supplemental criteria	1. Affected first – degree relative.		
	2. Activating mutations of PRKACA and PRKACB.		
	3. Inactivating mutation of <i>PRKAR1A</i> gene.		
Diagnostic criteria	1. Consistent with two or more major criteria.		
	2. Meets one or more major criteria, and at the same time, meets one or more of the supplementary criteria.		

glands, and gastrointestinal tract. This leads to aberrant secretion of corresponding hormones ensues, giving rise to symptoms such as obesity, hyperlipidemia, osteoporosis (18) and hyperthyroidism (19). Primary pigmented nodular adrenocortical disease (PPNAD) represents the most prevalent endocrine tumor in Carney complex, with an incidence ranging from 25% to 60%

(20). Pathologically, it is characterized by bilateral adrenal glands exhibiting multiple pigmented nodules accompanied by cortical atrophy. Clinical manifestations primarily encompass features associated with Cushing's syndrome, including moon face, buffalo hump, acne, hirsutism, plethora, striae, and skin atrophy. Additionally, other endocrine and metabolic symptoms such as secondary amenorrhea, hypertension, and osteoporosis may also manifest. Long-term glucocorticoid replacement therapy after bilateral adrenalectomy is the classic method for PPNAD, but patients must receive lifelong glucocorticoid replacement therapy and adrenal crisis is prone to occur during treatment. Therefore, unilateral adrenalectomy has been reported in recent years as a safe and effective method for treating PPNAD, which can provide longterm relief of Cushing's syndrome symptoms (21). However, some scholars believe that for patients with Carney complex who undergo unilateral adrenalectomy, retaining adrenal function may increase the risk of recurrence or incomplete cure. In this case, patient's clinical symptoms improved significantly after unilateral adrenalectomy, but the blood cortisol remained elevated. Therefore, the surgical treatment plan for PPNAD patients should fully evaluate the condition of bilateral adrenal lesions, and for PPNAD patients who underwent unilateral adrenalectomy, close follow-up should be conducted after surgery to enhance their overall quality of life.

Myxoma is one of the common tumor types in Carney complex, which can occur in the heart (22), bone (23), skin (1)and other sites. Cardiac myxoma occurs in about 20-40% of Carney complex patients, and early Carney complex patients with cardiac myxoma as the first diagnosis are easily missed (24). Cardiac myxoma can occur in any one or more chambers of the heart, and its recurrence risk is as high as 22%, which is easy to lead to embolic stroke and heart failure, which significantly increases the mortality of Carney complex (25). In this case, the patient had cardiac myxoma as the first manifestation in the early stage, and the cardiac myxoma recurred after surgery. Brain tumor MRI showed bilateral

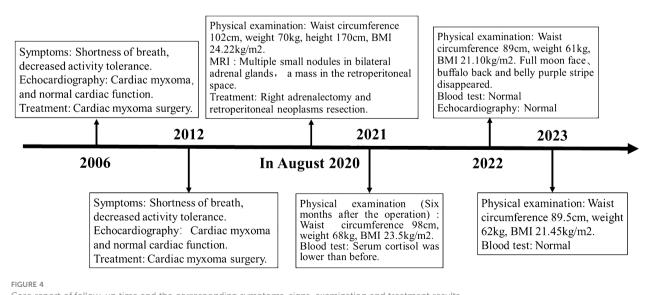

Case report of follow-up time and the corresponding symptoms, signs, examination and treatment results.

paraventricular infarction, but fortunately did not lead to stroke. Therefore, prompt initiation of treatment is imperative for patients with cardiac myxoma, particularly those presenting at an early age, atypical location, multiple or recurrent case. Vigilance towards Carney complex-associated cardiac myxoma should be exercised. Once diagnosed, timely intervention measures must be implemented alongside regular follow-up using cardiac color Doppler ultrasound to significantly enhance patient prognosis and mitigate the risk of embolism and sudden death.

Skin lesions are the most prominent feature of patients with Carney complex, with more than 80% of patients having skin manifestations (26). The main clinical manifestations include freckles, pigmented nevus, and skin myxoma. Skin lesions can be surgically removed, and since they are benign tumors, follow-up observation is also possible. Psammomatous melanotic schwannoma (PMS) is a rare tumor in Carney complex. Pathologically, it is characterized by multicentricity, hyperpigmentation, and easy calcification, and is distributed in the digestive tract, paraspinal sympathetic nerve chain, and chest wall. It is characterized by pain and symptoms of nerve root lesions. Symptomatic patients should undergo MRI examinations of the brain, spine, chest, abdomen, pelvis, and peritoneum (27). In addition, Carney complex has also been reported in various tumor diseases, such as breast cancer (28), testicular tumor (29), and thyroid tumor (30, 31). Treatment plans are determined according to tumor location, size, function, benign and malignant, and clinical manifestations.

In summary, Carney complex is a rare multiple tumor syndrome characterized by pigmented lesions of the skin and mucosa, myxoma, and multiple endocrine and non-endocrine tumors. In this paper, we report a typical case of Carney complex in a patient who achieved a favorable prognosis through multidisciplinary systematic treatment. However, this study has some limitations. Firstly, after being diagnosed at our hospital, the patient chose to undergo surgical treatment elsewhere, resulting in insufficient information on the surgical procedures. Secondly, owing to the rarity of Carney complex, there is presently insufficient clinical data available for comparative analysis. Due to its rare and complex clinical manifestations, diagnosis is often delayed. Therefore, we advocate for comprehensive history taking, particularly past medical and family history, and thorough physical examinations for suspected Carney complex patients. Biochemical tests, imaging studies, histological examinations, and genetic testing should be conducted to aid in diagnosis. Once diagnosed, appropriate treatment measures should be taken for lesions affecting different systems, prioritizing those that are life-threatening and prognostically significant. For patients with Carney complex, we recommend long-term follow-up to improve quality of life and overall survival. Family members of patients diagnosed with Carney complex should undergo relevant screening, including endocrine evaluations, echocardiography, and genetic testing, to detect and treat potential lesions early.

Furthermore, the development of Carney complex is closely related to mutations in the *PRKAR1A* gene. Developing targeted therapies against *PRKAR1A* mutations will aid in the treatment of Carney complex, and this will be the focus of our future research.

### Data availability statement

The raw data supporting the conclusions of this article will be made available by the authors, without undue reservation.

### Ethics statement

Written informed consent was obtained from the individual(s) for the publication of any potentially identifiable images or data included in this article.

### Author contributions

HZ: Data curation, Writing – original draft, Writing – review & editing. HK: Writing – review & editing. YQ: Formal Analysis, Writing – original draft. LX: Writing – review & editing. JW: Writing – review & editing. PL: Writing – review & editing. JK: Data curation, Supervision, Writing – original draft, Writing – review & editing.

## Funding

The author(s) declare that no financial support was received for the research, authorship, and/or publication of this article.

## Conflict of interest

The authors declare that the research was conducted in the absence of any commercial or financial relationships that could be construed as a potential conflict of interest.

### Publisher's note

All claims expressed in this article are solely those of the authors and do not necessarily represent those of their affiliated organizations, or those of the publisher, the editors and the reviewers. Any product that may be evaluated in this article, or claim that may be made by its manufacturer, is not guaranteed or endorsed by the publisher.

# References

1. Correa R, Salpea P, Stratakis CA. Carney complex: an update. *Eur J Endocrinol.* (2015) 173(4):M85–97. doi: 10.1530/EJE-15-0209

2. Carney JA, Gordon H, Carpenter PC, Shenoy BV, Go VL. The complex of myxomas, spotty pigmentation, and endocrine overactivity. *Medicine (Baltimore)*. (1985) 64(4):270-83. doi: 10.1097/00005792-198507000-00007

3. Bertherat J, Horvath A, Groussin L, Grabar S, Boikos S, Cazabat L, et al. Mutations in regulatory subunit type 1A of cyclic adenosine 5'-monophosphatedependent protein kinase (PRKAR1A): phenotype analysis in 353 patients and 80 different genotypes. *J Clin Endocrinol Metab.* (2009) 94(6):2085–91. doi: 10.1210/ jc.2008-2333

 Bosco Schamun MB, Correa R, Graffigna P, de Miguel V, Fainstein Day P. Carney complex review: genetic features. *Endocrinol Diabetes Nutr (Engl Ed)*. (2018) 65(1):52– 9. doi: 10.1016/j.endinu.2017.09.006

5. Forlino A, Vetro A, Garavelli L, Ciccone R, London E, Stratakis CA, et al. PRKACB and Carney complex. *New Engl J Med.* (2014) 370(11):1065–77. doi: 10.1056/ NEJMc1309730

6. Sun Q, Song J, Feng W, Wang C, Yang X, Zhang M, et al. Carney complex presenting as subclinical Cushing syndrome in a child due to a novel Phosphodiesterase 11A mutation. *Heliyon*. (2022) 8(12):e12077. doi: 10.1016/j.heliyon.2022.e12077

7. Horvath A, Giatzakis C, Tsang K, Greene E, Osorio P, Boikos S, et al. A cAMPspecific phosphodiesterase (PDE8B) that is mutated in adrenal hyperplasia is expressed widely in human and mouse tissues: a novel PDE8B isoform in human adrenal cortex. *Eur J Hum Genet.* (2008) 16(10):1245–53. doi: 10.1038/ejhg.2008.85

8. Matyakhina L, Pack S, Kirschner LS, Pak E, Mannan P, Jaikumar J, et al. Chromosome 2 (2p16) abnormalities in Carney complex tumors. J Med Genet. (2003) 40(4):268–77. doi: 10.1136/jmg.40.4.268

 Cho-Chung YS, Pepe S, Clair T, Budillon A, Nesterova M. cAMP-dependent protein kinase: role in normal and Malignant growth. *Crit Rev Oncol/Hematol.* (1995) 21(1-3):33–61. doi: 10.1016/1040-8428(94)00166-9

10. Jafari N, Del Rio J, Akimoto M, Byun JA, Boulton S, Moleschi K, et al. Noncanonical protein kinase A activation by oligomerization of regulatory subunits as revealed by inherited Carney complex mutations. *Proc Natl Acad Sci USA*. (2021) 118(21):e2024716118. doi: 10.1073/pnas.2024716118

11. Liu Y, Chen J, Fontes SK, Bautista EN, Cheng Z. Physiological and pathological roles of protein kinase A in the heart. *Cardiovasc Res.* (2022) 118(2):386–98. doi: 10.1093/cvr/cvab008

12. Stratakis CA, Kirschner LS, Carney JA. Clinical and molecular features of the Carney complex: diagnostic criteria and recommendations for patient evaluation. *J Clin Endocrinol Metab.* (2001) 86:4041–6. doi: 10.1210/jcem.86.9.7903

13. Horvath A, Bossis I, Giatzakis C, Levine E, Weinberg F, Meoli E, et al. Large deletions of the PRKAR1A gene in Carney complex. *Clin Cancer Res: an Off J Am Assoc Cancer Res.* (2008) 14(2):388–95. doi: 10.1158/1078-0432.CCR-07-1155

14. Ito S, Hashimoto A, Yamaguchi K, Kawamura S, Myoen S, Ogawa M, et al. A novel 8.57-kb deletion of the upstream region of PRKAR1A in a family with Carney complex. *Mol Genet Genom Med.* (2022) 10(3):e1884. doi: 10.1002/mgg3.1884

15. Steinhaus R, Proft S, Schuelke M, Cooper DN, Schwarz JM, Seelow D. MutationTaster2021. *Nucleic Acids Res.* (2021) 49(W1):w446–51. doi: 10.1093/nar/gkab266

16. Desmet FO, Hamroun D, Lalande M, Collod-Béroud G, Claustres M, Béroud C. Human Splicing Finder: an online bioinformatics tool to predict splicing signals. *Nucleic Acids Res.* (2009) 37(9):e67. doi: 10.1093/nar/gkp215

17. De Sainte Agathe JM, Filser M, Isidor B, Besnard T, Gueguen P, Perrin A, et al. SpliceAI-visual: a free online tool to improve SpliceAI splicing variant interpretation. *Hum Genomics.* (2023) 17(1):7. doi: 10.1186/s40246-023-00451-1

18. Papanastasiou L, Fountoulakis S, Voulgaris N, Kounadi T, Choreftaki T, Kostopoulou A, et al. Identification of a novel mutation of the PRKAR1A gene in a patient with Carney complex with significant osteoporosis and recurrent fractures. *Hormones (Athens).* (2016) 15(1):129–35. doi: 10.14310/horm.2002.1627

19. Wang H, Mao M, Liu D, Duan L. Association between subclinical hyperthyroidism and a PRKAR1A gene variant in Carney complex patients: A case report and systematic review. *Front Endocrinol (Lausanne)*. (2022) 13:951133. doi: 10.3389/fendo.2022.951133

20. Maillet M, Bourdeau I, Lacroix A. Update on primary micronodular bilateral adrenocortical diseases. *Curr Opin Endocrinol Diabetes Obes.* (2020) 27(3):132–9. doi: 10.1097/MED.00000000000538

21. Kyrilli A, Lytrivi M, Bouquegneau MS, Demetter P, Lucidi V, Garcia C, et al. Unilateral adrenalectomy could be a valid option for primary nodular adrenal disease: evidence from twins. *J Endocr Soc.* (2019) 3(1):129–34. doi: 10.1210/js.2018-00261

22. Xu J, Ye M, Li P, Xu S, Zhang M, Shi L, et al. A case report and literature review of Carney complex with atrial adenomyxoma. *BMC Endocr Disord*. (2023) 23(1):35. doi: 10.1186/s12902-023-01285-7

23. Golden T, Siordia JA. Osteochondromyxoma: review of a rare Carney complex criterion. J Bone Oncol. (2016) 5(4):194–7. doi: 10.1016/j.jbo.2016.07.002

24. Pitsava G, Zhu C, Sundaram R, Mills JL, Stratakis CA. Predicting the risk of cardiac myxoma in Carney complex. *Genet Med: Off J Am Coll Med Genet.* (2021) 23 (1):80–5. doi: 10.1038/s41436-020-00956-3

25. Mahilmaran A, Seshadri M, Nayar PG, Sudarsana G, Abraham KA. Familial cardiac myxoma: Carney's complex. *Tex Heart Inst J.* (2003) 30(1):80–2.

26. Rothenbuhler A, Stratakis CA. Clinical and molecular genetics of Carney complex. *Best Pract Res Clin Endocrinol Metab.* (2010) 24(3):389–99. doi: 10.1016/j.beem.2010.03.003

27. Sarfo A, Helm K, Flamm A. Cutaneous myxomas and a psammomatous melanotic schwannoma in a patient with Carney complex. *J Cutan Pathol.* (2019) 46 (2):93–6. doi: 10.1111/cup.13385

28. Fujimoto A, Sakakibara A, Numajiri Y, Matsuura K, Kawasaki T, Osaki A, et al. Carney complex with multiple breast tumors including breast cancer: a case report. Oxf Med Case Reports. (2022) 2022(6):omac063. doi: 10.1093/omcr/omac063

29. Potić Floranović M, Ristić Petrović A, Stojnev S, Potić M, Petrović F, Janković Veličkovic L. Large-cell calcifying Sertoli cell tumor with macrocalcification in partially resected testis of young adult patient. *Malays J Pathol.* (2018) 40(3):343–8.

30. Carney JA, Lyssikatos C, Seethala RR, Lakatos P, Perez-Atayde A, Lahner H, et al. The spectrum of thyroid gland pathology in Carney complex: the importance of follicular carcinoma. *Am J Surg Pathol.* (2018) 42(5):587–94. doi: 10.1097/PAS.000000000000975

31. Sachdev C, Gattani RG, Agrawal J. Carney complex and its association with thyroid cancer, molecular pathway, and treatment. *Cureus*. (2023) 15(11):e48503. doi: 10.7759/cureus.48503