

OPEN ACCESS

EDITED BY
Sally Radovick,
Rutgers, The State University of New Jersey,
United States

REVIEWED BY
Suhash Chakraborty,
Hindustan Aeronautics Limited, India
Hae Soon Kim,
Ewha Womans University Seoul Hospital,
Republic of Korea

*CORRESPONDENCE
Ji-Eun Lee

☑ anicca@inha.ac.kr

RECEIVED 08 December 2023 ACCEPTED 26 March 2024 PUBLISHED 18 April 2024

CITATION

Joo EY, Yoo MJ, Kim SJ, Jang W and Lee J-E (2024) Case report: Development of central precocious puberty in a girl with late-diagnosed simple virilizing congenital adrenal hyperplasia complicated with Williams syndrome. *Front. Endocrinol.* 15:1352552. doi: 10.3389/fendo.2024.1352552

COPYRIGHT

© 2024 Joo, Yoo, Kim, Jang and Lee. This is an open-access article distributed under the terms of the Creative Commons Attribution License (CC BY). The use, distribution or reproduction in other forums is permitted, provided the original author(s) and the copyright owner(s) are credited and that the original publication in this journal is cited, in accordance with accepted academic practice. No use, distribution or reproduction is permitted which does not comply with these terms.

Case report: Development of central precocious puberty in a girl with late-diagnosed simple virilizing congenital adrenal hyperplasia complicated with Williams syndrome

Eun Young Joo¹, Myung Ji Yoo¹, Su Jin Kim¹, Woori Jang² and Ji-Eun Lee^{1*}

¹Department of Pediatrics, Inha University College of Medicine, Inha University Hospital, Incheon, Republic of Korea, ²Department of Laboratory Medicine, Inha University College of Medicine, Inha University Hospital, Incheon, Republic of Korea

Congenital adrenal hyperplasia (CAH) and Williams Syndrome (WS; MIM # 194050) are distinct genetic conditions characterized by unique clinical features. 21-Hydroxylase deficiency (21-OHD; MIM #201910), the most common form of CAH, arises from mutations in the *CYP21A2* gene, resulting in virilization of the external genitalia in affected females, early puberty in males, and short stature. Williams syndrome, caused by a microdeletion of 7q11.23, presents with distinctive facial features, intellectual disability, unique personality traits, early puberty, and short stature. This case report describe the clinical features of a 4-year-old girl referred due to progressive virilization and developmental delay. Genetic analysis confirmed concurrent CAH and WS, identifying a novel mutation in the *CYP21A2* gene (c.1442T>C). Following corticosteroid therapy initiation, the patient developed central precocious puberty. This case report delves into the pubertal change patterns in a patient affected by overlapping genetic conditions, providing valuable insights in to the intricate clinical manifestation and management of these rare complex disorders.

KEYWORDS

case report, congenital adrenal hyperplasia, simple virilizing type, central precocious puberty, late diagnosis, Williams syndrome

1 Introduction

Congenital adrenal hyperplasia (CAH) comprises a family of autosomal recessive disorders characterized by impaired cortisol synthesis from cholesterol by the adrenal cortex, thereby affecting the production of glucocorticoids, mineralocorticoids and sex hormones. The most common type of CAH is 21-Hydroxylase deficiency (21-OHD, MIM #201910), which result

from mutations in the *CYP21A2* gene. Notably, 21-OHD is classified into classic and non-classic CAH, with classic CAH further subdivided into salt-losing and simple virilizing types. Typically, patients with classic CAH exhibit adrenal insufficiency, hyperpigmentation due to increased adrenocorticotropic hormone (ACTH) levels, and virilization in the female due to excessive adrenal androgen biosynthesis (1, 2). Most patients with classic CAH are diagnosed during infancy through newborn screening (NBS) for 17-hydroxyprogesterone (17-OHP). Growth, precocious puberty, and obesity are notable concerns in pediatric patients with CAH, given the need for lifelong steroid use following diagnosis. The estimated prevalence of classic CAH is 1 in 10,000– 20,000 live births (3, 4).

Williams Syndrome (WS) (synonym: Williams-Beuren Syndrome, MIM # 194050) is a genetic developmental disorder caused by a microdeletion of 7q11.23. WS is characterized by developmental delay, distinctive facial features, unique personality characteristics, cardiovascular disease, and renal and urinary tract abnormalities (5). Short stature and early puberty are additional concerns in children with WS. The prevalence of WS is estimated to affect approximately 1 in 7,500-10,000 individuals (5, 6).

The Concomitant occurrence of multiple genetic disorders is not uncommon. Molecular analysis has revealed that 4.9% of patients are diagnosed with multiple genetic disorders (7).. In this case, we identified the simultaneous presence of CAH and WS by focusing on developmental delays, which are rare in CAH cases.

We present a rare case of concurrent CAH and WS in a patient exhibiting progressive clitoromegaly, premature pubarche, and developmental delay. This case may shed light on the pubertal characteristics of a patient with simultaneous CAH and WS.

2 Case presentation

A 4-year- and-2-month-old girl was referred for evaluating precocious development of pubic hair and progressive clitoromegaly over the past 6 months. She displayed rapid height growth and skin hyperpigmentation over the course of one to two years. Despite experiencing developmental delays such as incomplete toilet training and delayed language development, she exhibited a unique personality including overfriendliness and social disinhibition.

She was born to healthy and non-consanguineous parents (Korean father and Vietnamese mother) at 40 weeks of gestational age and a birth weight of 2.8 kg (16.2 percentile for gestational age). There was no history of genital ambiguity or intellectual disability in any family member, including siblings.

Based on physical examination at birth, the patient had typical female external genitalia with no signs of virilization or hyperpigmentation. The NBS result for classical CAH was within the normal range (17-OHP 2.97 ng/mL, reference ≤ 6.0 ng/mL). At the first visit, her height and weight measured 108.5 cm (Height-z 1.18) and 18.2 kg (Weight-z 0.69), respectively. The patient exhibited distinctive facial features, including acne on the forehead, bitemporal narrowing, periorbital fullness, a wide mouth, a small chin, a broad nose with microdontia, and malocclusion. While facial acnes, pubic hair growth, and

hyperpigmentation were present, no breast engorgement was observed (sexual maturity rating [SMR] B1 PH2). Genital examination revealed clitoromegaly, with the clitoris measuring 25 mm in length and 15 mm in diameter (mean clitoral diameter 3.4 mm in 4-8 years old (8), (Prader scale 1).

A 60-minute ACTH stimulation test confirmed the diagnosis of primary adrenal insufficiency. (ACTH basal 306 pg/mL, cortisol peak 4.79 µg/dL, 17-OHP peak > 150 ng/mL) Aldosterone and plasma renin activity (PRA) were elevated without serum electrolyte imbalance (Table 1). The patient had a 46, XX karyotype. Molecular analysis of CYP21A2 was conducted using multiplex ligationdependent probe amplification (MLPA) and sequence-specific differential PCR amplification of the CYP21A2 and CYP21A1P genes (9). Compound heterozygote variants were identified, including a pathogenic variant of c.518T>A (p. Ile173Asn) and a novel likely-pathogenic variant of c.1442T>C (p. Leu481Pro) in the CYP21A2 gene. (Figure 1A). The classic CAH, potentially of the simple virilizing type, was diagnosed based on the results of the 60minute ACTH stimulation test, CYP21A2 mutation genotype, and biochemical abnormalities. Further genetic testing with the familial members was not pursed due to their refusal. The patient's bone age was found to be advanced by over three years. Abdominal Magnetic resonance imaging (MRI) showed normal ovaries, uterus, and adrenal glands, except for malrotation of the right kidney. The patient was diagnosed with moderate intellectual disability (K-WPPSI-IV, FSIQ 45; classified as extremely low: <70). The diagnosis of WS was confirmed through chromosomal microarray analysis with the CytoScan Dx Assay (Thermo Fisher Scientific., Santa Clara, CA, USA), which identified a 1.4-MB microdeletion in 7q11.23 (Figure 1B).

Two months after starting hydrocortisone therapy (13 mg/m2/ day), the intensity of hyperpigmentation decreased gradually, and acne occurrence became less frequent. To ensure the effective suppression of adrenal androgens, the hydrocortisone replacement dosage was appropriately adjusted (up to 18 mg/m2/ day) over the course of six months. Fludrocortisone was introduced to reduce the administered hydrocortisone dose and achieve biochemical control of elevated PRA levels. During six months' treatment period, the patient experienced breast engorgement (SMR B2 B2), which coincided with the cessation of progressive pubarche and a reduction in clitoromegaly (from 15 mm to 10 mm in diameter). After one year of hydrocortisone therapy, the patient exhibited an accelerated growth rate, rapid weight gain, further advanced bone age, and progressive precocious thelarche. A gonadotropin-releasing hormone (GnRH) stimulation test was performed, revealing results consistent with central precocious puberty (Table 1). Subsequently, GnRH analogue(GnRHa) therapy was initiated.

3 Discussion

In this study, we present a case of concurrent 21-OHD CAH and WS, aiming to evaluate pubertal changes in the affected patient. The gene implicated in 21-OHD CAH, *CYP21A2*, is located on

TABLE 1 Changes in physical examination findings and laboratory parameters.

Laboratory exam		Reference range	At diagnosis (4yr 2mo)		After 6mo (4yr 8mo)	After 1 yr (5yr 2mo)
Height-z (cm)			1.18 (108.5)		1.38 (113.3)	1.54 (116.2)
Weight-z (kg)			0.69 (18.2)		1.09 (20.7)	1.8 (24.0)
BMI-z (kg/m2)			- 0.22 (15.5)		0.30 (16.1)	1.34 (17.8)
SMR			B1 PH2		B2 PH2	B3 PH2
Clitoromegaly (length x diameter)			25 mm x 15 mm		25 mm x 10 mm	20 mm x 4 mm
△BA-CA (years)			3.75		4.25	4.75
Electrolyte	Na	133-145 (mEq/L)	137.7		135.6	137.0
	K	3.5-5.5 (mEq/L)	4.47		4.16	4.19
ACTH (8am)		10-60 (pg/mL)	306.2		33.5	44.70
17-OHP		0.03-0.9 (ng/mL)	50.7		16.63	31.8
Aldosterone		3-35 (ng/dL)	45.64		19.7	41.63
Plasma renin activity		0.5-5.8 (ng/mL/hr)	7.76		5.29	5.02
ACTH stimulation test	Cortisol (0/30/60min)	Peak cortisol ≥ 18 μg/dL	0 min 30 min 60 min	5.18 5.48 4.79	-	-
	17-OHP (ng/mL)		0 min 30 min 60 min	118.9 >150 >150		
DHEAS		5–57 (μg/dL)	99.7		40.3	32.5
Testosterone		0.03-0.1 (ng/mL)	0.49		0.32	0.28
Estradiol		< 15 (pg/mL)	11.78		35.62	34.0
GnRH stimulation test	LH (mIU/mL)	basal/peak	2.0/4.23		1.21/3.83	1.04/5.29
	FSH (mIU/mL)	basal/peak	3.02/14.97		4.87/13.83	4.11/11.07
Treatment	Hydrocortisone	(mg/m2/day)	13		18	18
	Fludrocortisone	(mg)			0.05	0.1
	GnRH agonist					Start

SMR, sexual maturity rating; BA, bone age; CA, chronological age; ACTH, adrenocorticotrophic hormone; LH, luteinizing hormone; FSH, follicle-stimulating hormone; 17-OHP, 17-hydroxyprogesterone; DHEAS, dehydroepiandrosterone sulfate; GnRH, gonadotropin releasing hormone; Na, sodium; K, potassium.

chromosome 6p21.3, whereas the locus for WS is located on chromosome 7q11.23. Both genetic disorders are associated with early puberty and short stature. However, developmental delays and renal anomalies are not typical feature of CAH patients. Given the presence of multiple atypical clinical features in our patient, we investigated the possibility of other concomitant genetic disorders. Advance in accurate diagnosis may lead to improved prognosis through the implementation of appropriate management strategies.

CAH is the most common cause of atypical genitalia among female patients with the normal 46, XX karyotype. In the present case, the early diagnosis was delayed until virilization in external genitalia was observed, as the patient initially had normal NBS results and typical female external genitalia at birth. The falsenegative rate of NBS, using 17-OHP for classical CAH, ranges between 2% and 9%. This rate tends to be higher in patient with the simple virilizing form (10). In the case, compound heterozygote

with variants in the *CYP21A2* gene was confirmed. While one variant, c.518T>A (p.Ile173Asn), is a known pathogenic variant associated with the simple virilizing type, the other mutation, c.1442T>C (p.Leu481Pro), is a novel likely-pathogenic variant. Based on the patient's endocrinological characteristics, the p.L481P variant was considered indicative of the simple virilizing type of classic CAH. However, further research is required to comprehensively elucidate its implications.

Based on patient's intellectual disability, we considered the possibility of other coexisting disorders, leading to a diagnosis of WS. Individuals with CAH typically have normal neurodevelopment and intelligence, except in cases of salt-wasting adrenal crisis-induced brain damage (11, 12). However, children diagnosed with WS demonstrated a wide range of intellectual disabilities, range from profound impairment to nearly normal functioning (5). In the current case report, the patient also presented with delayed

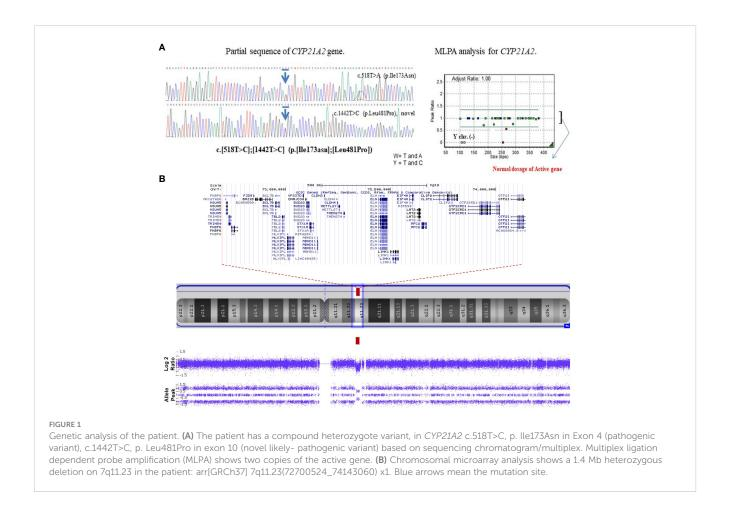

language development. Typically, individuals with WS exhibit better verbal ability compared to nonverbal abilities although this difference tends to be less pronounced in children compared to adults (13)

Early or precocious puberty can present as a manifestation of both CAH and WS. CAH is a prevalent cause contributing to peripheral precocious puberty. It is well-established that excessive androgens levels precipitate early puberty and epiphyseal fusion (2). In patient with CAH, delayed diagnosis and inadequate control of adrenal androgen secretion are risk factors for the progression to central precocious puberty. Moreover, chronic hyperandrogenemia has the potential to activate the hypothalamic-pituitary axis. However, untreated female CAH patients may not initially exhibit early breast budding due to the suppressive effects of hyperandrogenemia on the development of breast tissue. In a previous case study, signs of breast development were reportedly observed following continued treatment (14). The authors observed a delayed diagnosis, with initial absence of breast engorgement, findings similar to those of the current case report. However, they also noted progression to central precocious puberty following treatment. Proper glucocorticoid treatment has been reported to induce a sudden decrease in androgen levels, thereby stimulating the pituitary gland to release gonadotropins (1) Therefore, it is crucial to recognize that initiating corticosteroid treatment may trigger central precocious puberty during the management of patients with late- diagnosed CAH.

Early puberty has been reported in up to 50% of patient with WS, whereas central precocious puberty has been noted in 3-18% of these individuals (5, 15, 16).. The mechanism underlying pubertal changes in WS is yet to be fully elucidated. Approximately 50% of patients with WS present with short stature, which is evident and becomes more apparent over time. Patients with WS tend to have a low birth weight, experience decreased linear growth in childhood and early puberty, and undergo a reduced growth spurt in adolescence (15, 17)

In both CAH and WS, pubertal changes may contribute to short stature, and GnRHa therapy has been shown to improve final adult height in females with secondary central precocious puberty (15, 18, 19). Patients with CAH may initially appear taller than those without CAH at the onset of puberty; however, a meta-analysis has indicated that the final adult height tends to be shorter (Height-z: -1.38 SDS) (20–22). Growth impairment in patients with CAH may be attributed to glucocorticoid therapy and precocious puberty. Early diagnosis of CAH can enhance the prognosis of precocious puberty and the patient's final adult height. Irrespective of the specific type of CAH, mineralocorticoids may offer potential benefits in terms of enhancing final adult height by reducing the overall dosage of glucocorticoid (22). In the present case, mineralocorticoids therapy was utilized to promote appropriate growth and mitigate excessive weight gain by reducing the dosage of glucocorticoid.

4 Conclusion

To the best of our knowledge, this is the first case report detailing late-diagnosed simple virilizing CAH alongside concomitant WS. To mitigate underdiagnoses and enhance prognostic outcomes, it is imperative to contemplate concomitant disorders presenting with atypical multiple clinical features.

Data availability statement

The datasets for this article are not publicly available due to concerns regarding participant/patient anonymity. Requests to access the datasets should be directed to the corresponding author.

Ethics statement

The studies involving humans were approved by the Inha University Hospital IRB (No.2023-09-008). The studies were conducted in accordance with the local legislation and institutional requirements. Written informed consent for participation in this study was provided by the participants' legal guardians/next of kin. Written informed consent was obtained from the minor(s)' legal guardian/next of kin for the publication of any potentially identifiable images or data included in this article.

Author contributions

EJ: Conceptualization, Data curation, Methodology, Writing – original draft, Writing – review & editing. MY: Data curation,

Writing – review & editing. SK: Conceptualization, Data curation, Methodology, Writing – review & editing. WJ: Data curation, Formal analysis, Writing – review & editing. J-EL: Conceptualization, Data curation, Writing – review & editing.

Funding

The author(s) declare that no financial support was received for the research, authorship, and/or publication of this article.

Acknowledgments

We appreciate our patient and her family for their participation in this study.

Conflict of interest

The authors declare that the research was conducted in the absence of any commercial or financial relationships that could be construed as a potential conflict of interest.

Publisher's note

All claims expressed in this article are solely those of the authors and do not necessarily represent those of their affiliated organizations, or those of the publisher, the editors and the reviewers. Any product that may be evaluated in this article, or claim that may be made by its manufacturer, is not guaranteed or endorsed by the publisher.

References

- 1. White PC, Speiser PW. Congenital adrenal hyperplasia due to 21-hydroxylase deficiency. *Endocr Rev.* (2000) 21:245–91. doi: 10.1210/edrv.21.3.0398
- 2. Witchel SF. Congenital adrenal hyperplasia. J Pediatr Adolesc Gynecol. (2017) 30:520–34. doi: 10.1016/j.jpag.2017.04.001
- 3. Kim JH, Choi S, Lee YA, Lee J, Kim SG. Epidemiology and long-term adverse outcomes in Korean patients with congenital adrenal hyperplasia: a nationwide study. *Endocrinol Metab.* (2022) 37:138–47. doi: 10.3803/EnM.2021.1328
- 4. Navarro-Zambrana AN, Sheets LR. Ethnic and national differences in congenital adrenal hyperplasia incidence: a systematic review and meta-analysis. *Hormone Res Paediatrics*. (2023) 96:249–58. doi: 10.1159/000526401
- 5. Morris CA. Williams Syndrome. In: Adam MP, Feldman J, Mirzaa GM, Pagon RA, Wallace SE, Bean LJH, Gripp KW, Amemiya A, editors. *GeneReviews*[®]. University of Washington. Seattle. Seattle (WA) (1993–2024).
- 6. Strømme P, Bjømstad PG, Ramstad K. Prevalence estimation of Williams syndrome. J Child Neurol. (2002) 17:269–71. doi: 10.1177/088307380201700406
- 7. Posey JE, Harel T, Liu P, Rosenfeld JA, James RA, Coban Akdemir ZH, et al. Resolution of disease phenotypes resulting from multilocus genomic variation. $N\,Engl\,J\,Med.$ (2017) 376:21–31. doi: 10.1056/NEJMoa1516767
- 8. Brodie KE, Grantham EC, Huguelet PS, Caldwell BT, Westfall NJ, Wilcox DT. Study of clitoral hood anatomy in the pediatric population. *J Pediatr Urol.* (2016) 12:177.e1–5. doi: 10.1016/j.jpurol.2015.12.006
- 9. Choi JH, Jin HY, Lee BH, Ko JM, Lee JJ, Kim GH, et al. Clinical phenotype and mutation spectrum of the CYP21A2 gene in patients with steroid 21-hydroxylase deficiency. *Exp Clin Endocrinol Diabetes*. (2011) 120:23–7. doi: 10.1055/s-0031-1287789

- 10. Schreiner F, Brack C, Salzgeber K, Vorhoff W, Woelfle J, Gohlke B. False negative 17-hydroxyprogesterone screening in children with classical congenital adrenal hyperplasia. *Eur J Pediatr.* (2008) 167:479–81. doi: 10.1007/s00431-007-0505-0
- 11. Karlsson L, Gezelius A, Nordenström A, Hirvikoski T, Lajic S. Cognitive impairment in adolescents and adults with congenital adrenal hyperplasia. *Clin Endocrinol (Oxf)*. (2017) 87:651–9. doi: 10.1111/cen.13441
- 12. Messina V, Karlsson L, Hirvikoski T, Nordenström A, Lajic S. Cognitive function of children and adolescents with congenital adrenal hyperplasia: importance of early diagnosis. *J Clin Endocrinol Metab.* (2020) 105:e683–91. doi: 10.1210/clinem/dgaa016
- 13. Miezah D, Porter M, Batchelor J, Boulton K, Campos Veloso G. Cognitive abilities in Williams syndrome. *Res Dev Disabil.* (2020) 104:103701. doi: 10.1016/j.ridd.2020.103701
- 14. Alla A, Draoui N, Rami I, Rouf S, Saadi H, Kamaoui I, et al. A rare case report about a congenital adrenal hyperplasia by 21-hydroxylase lock in its pure virilizing form discovered in adolescence. *Ann Med Surg (Lond)*. (2022) 78:103673. doi: 10.1016/j.amsu.2022.103673
- 15. Kim YM, Cho JH, Kang E, Kim GH, Seo EJ, Lee BH, et al. Endocrine dysfunctions in children with Williams-Beuren syndrome. *Ann Pediatr Endocrinol Metab.* (2016) 21:15–20. doi: 10.6065/apem.2016.21.1.15
- 16. Levy-Shraga Y, Gothelf D, Pinchevski-Kadir S, Katz U, Modan-Moses D. Endocrine manifestations in children with Williams-Beuren syndrome. *Acta Paediatr.* (2018) 107:678-84. doi: 10.1111/apa.14198
- 17. de Sousa Lima Strafacci A, Fernandes Camargo J, Bertapelli F, Guerra Júnior G. Growth assessment in children with Williams-Beuren syndrome: a systematic review. *J Appl Genet.* (2020) 61:205–12. doi: 10.1007/s13353-020-00551-x

- 18. Güven A, Cebeci AN, Hancili S. Gonadotropin releasing hormone analog treatment in children with congenital adrenal hyperplasia complicated by central precocious puberty. *Hormones (Athens).* (2015) 14:265–71. doi: 10.14310/horm.2002.1555
- 19. Yi KH. Effect on final height of gonadotropin-releasing hormone agonist (gnrha) in children with congenital adrenal hyperplasia. J Korean Soc Pediatr Endocrinol. (2005) 10:50–6.
- 20. Dörr HG, Penger T, Albrecht A, Marx M, Völkl TMK. Birth size in neonates with congenital adrenal hyperplasia due to 21-hydroxylase deficiency. *J Clin Res Pediatr Endocrinol.* (2019) 11:41–5. doi: 10.4274/jcrpe.galenos.2018.2018.0149
- 21. Manoli I, Kanaka-Gantenbein C, Voutetakis A, Maniati-Christidi M, Dacou-Voutetakis C. Early growth, pubertal development, body mass index and final height of patients with congenital adrenal hyperplasia: factors influencing the outcome. *Clin Endocrinol (Oxf)*. (2002) 57:669–76. doi: 10.1046/j.1365-2265.2002.01645.x
- 22. Muthusamy K, Elamin MB, Smushkin G, Murad MH, Lampropulos JF, Elamin KB, et al. Clinical review: Adult height in patients with congenital adrenal hyperplasia: a systematic review and metaanalysis. *J Clin Endocrinol Metab.* (2010) 95:4161–72. doi: 10.1210/jc.2009-261