Check for updates

#### **OPEN ACCESS**

EDITED BY Libo Chen, Shanghai Jiao Tong University, China

#### REVIEWED BY Adnan Işgör, Memorial Sisli Hospital, Türkiye Yong Wang, Zhejiang University, China

\*CORRESPONDENCE Shang-Tong Lei Ieisht781920@163.com

<sup>†</sup>These authors have contributed equally to this work

#### SPECIALTY SECTION

This article was submitted to Thyroid Endocrinology, a section of the journal Frontiers in Endocrinology

RECEIVED 18 January 2023 ACCEPTED 23 March 2023 PUBLISHED 18 April 2023

#### CITATION

Ge J-N, Yu S-T, Sun B-H, Wei Z-G, Zhang Z-C, Chen W-S, Li T-T and Lei S-T (2023) A novel anatomy-based five-settlement method for endoscopic thyroid lobectomy and ipsilateral central compartment neck dissection via gasless unilateral axillary approach: a preliminary report. *Front. Endocrinol.* 14:1147313. doi: 10.3389/fendo.2023.1147313

#### COPYRIGHT

© 2023 Ge, Yu, Sun, Wei, Zhang, Chen, Li and Lei. This is an open-access article distributed under the terms of the Creative Commons Attribution License (CC BY). The use, distribution or reproduction in other forums is permitted, provided the original author(s) and the copyright owner(s) are credited and that the original publication in this journal is cited, in accordance with accepted academic practice. No use, distribution or reproduction is permitted which does not comply with these terms. A novel anatomy-based fivesettlement method for endoscopic thyroid lobectomy and ipsilateral central compartment neck dissection *via* gasless unilateral axillary approach: a preliminary report

Jun-Na Ge<sup>†</sup>, Shi-Tong Yu<sup>†</sup>, Bai-Hui Sun, Zhi-Gang Wei, Zhi-Cheng Zhang, Wei-Sheng Chen, Ting-Ting Li and Shang-Tong Lei<sup>\*</sup>

Department of General Surgery & Guangdong Provincial Key Laboratory of Precision Medicine for Gastrointestinal Tumor, Nanfang Hospital, The First School of Clinical Medicine, Southern Medical University, Guangzhou, Guangdong, China

**Background:** Endoscopic thyroidectomy (ET) *via* gasless unilateral axillary (GUA) approach has been widely implemented worldwide. Based on our concept of mesothyroid excision in open surgery, we proposed a novel anatomy-based five-settlement method in ET *via* the GUA approach. This preliminary report aimed to explore the efficacy and safety of this method in patients with papillary thyroid carcinoma (PTC).

**Methods:** PTC patients who underwent endoscopic ET and unilateral central compartment neck dissection (CCND) *via* GUA approach with the five-settlement method at the Department of General Surgery, Nanfang Hospital, Southern Medical University from March 2020 to December 2021 were retrospectively collected. The data included general clinicopathological characteristics, surgical information (including duration, complication, and clinicopathological features), and hospital stay information, and other medical records were documented.

**Results:** In total, 521 patients underwent lobectomy and CCND under the GUA approach with the five-settlement method. The mean number of lymph nodes yielded (LNY) and positive lymph nodes (PLN) was 5.7  $\pm$  4.3 (range, 1–30) and 1.0  $\pm$  1.8 (range, 0–12), respectively. The incidence of transient recurrent laryngeal nerve injury was 1.1%. Chyle leakage and Horner's syndrome respectively occurred in one patient (0.2%). Five (0.9%) patients

developed a hematoma. No severe complications or conversion to open surgery have occurred.

**Conclusion:** The five-settlement method could be implemented safely and efficiently in ET+CCND *via* the GUA approach in selected PTC patients.

KEYWORDS

endoscopic thyroidectomy, thyroid cancer, membrane anatomy, mesothyroid excision, surgical technique

### **1** Introduction

## 2 Method

Thyroid nodules are more common in young women than in men (1). Traditional open thyroidectomy requires an obvious scar in the anterior neck that may pose severe social-physiological depressions in those patients (2, 3). It has been decades since the endoscopic technique was initially introduced to thyroid surgery; since the axillary approach was initially described by Ikeda et al. in 2002 (4, 5) and modified by Chung et al. in 2006 (6, 7), endoscopic thyroidectomy (ET) technique *via* gasless unilateral axillary (GUA) approach has been accepted for thyroid patients who want to avoid neck incision (8).

ET via GUA approach has several merits: a lateral view that was similar to the open surgery; less discomfort when swallowing due to the strap muscles being intact; and shorter access route required compared with other remote access approaches, for instance, the breast approach (8). However, GUA approach requires a learning curve to achieve excellence for novice surgeons (9). When the established working space is narrow, the exposure of the dorsal of the thyroid gland or inferior boundary of central compartment lymph nodes (CCLN) would be difficult. Under this circumstance, it requires the surgeons drag the thyroid for better exposure using one hand. Thus single-hand manipulation would increase surgical difficulty. Therefore, we establish an anatomy-based novel five-settlement method in ET via GUA approach, utilizing a specially designed retractor to achieve two-hand manipulation. The core concept of the technique is to take advantage of the cervical fascia connecting the thyroid gland and the CCLN to lift them with the retractor, then expose the posterior boundary of the thyroid gland and CCLN, and gradually dissociate the tissues from the thyroid gland and CCLN with five specific sequences to settle down each anatomical landmarks: The sternocleidomastoid muscle (SCM), the carotid sheath, the esophagus, the recurrent laryngeal nerve (RLN), and the trachea are dissociated one by one, and membrane anatomy was carried out.

In this study, we reported our experience of this novel anatomybased five-settlement method in endoscopic thyroid lobectomy and unilateral central compartment neck dissection (ET+CCND) in papillary thyroid carcinoma (PTC) patients.

### 2.1 Patients

Data on included PTC patients who underwent ET+CCND *via* GUA approach with the five-settlement method at the department of general surgery, Nanfang Hospital, Southern Medical University from March 2020 to December 2021 were retrospectively collected. The data included general clinicopathological characteristics, surgical information (including duration, complication, etc.), hospital stay information, and other medical records were documented. The time point of follow-up was December 2022.

Patient inclusion criteria included the following: (1) patients diagnosed with unilateral cT1N0M0 PTC confirmed by ultrasoundguided FNA before surgery, (2) patients who underwent GUA lobectomy with unilateral CCND, (3) patients who have strong desire for cervical cosmesis, and (4) patients who refuse to receive the active surveillance. The exclusion criteria were as follows: (1) largest tumor size > 2 cm; (2) patients with lateral neck lymph nodes metastasis, distant metastasis, or a suspicious invasion to the adjacent organs such as the RLN, esophagus, and trachea; and (3) patients who were not suitable for endoscopic surgery due to past medical history of neck surgery or irradiation. Laryngoscopy was conducted in all patients to assess the function of vocal cords before and after surgery. This study was approved by the Ethics Committee of our institution (NFEC-2021-324), and informed consent was obtained from all enrolled patients. All procedures performed in this study involving human participants were in accordance with the Declaration of Helsinki (as revised in 2013).

### 2.2 Surgical procedures

The concept of the five-settlement method of ET+CCND *via* GUA approach was similar to the idea of total mesothyroid excision as we described in open surgery (10), which is following the fascia tissue in the neck, the thyroid gland and CCLN was *en bloc* removed.

A 5-cm vertical skin incision was made starting from the anterior axillary line, along with the natural wrinkles at the axilla,

and the anterior surface of the pectoralis major muscle was dissected using an electric cautery under direct vision until the SCM was exposed. A 5-mm port was placed at the groove made by the upper lateral quadrant of the breast parenchyma and the anterior axillary line, 3–5 cm away from the incision, and then a 30° rigid endoscope was inserted through the axillary incision.

# 2.3 Five-settlement method (right thyroid gland as a demonstration)

#### 2.3.1 The settlement of clavicular head of SCM

Remove the tissues and dissect the deep cervical fascia between the clavicular head and sternal head of SCM with harmonic scalpels (Johnson & Johnson, Cincinnati, OH, USA). By adjusting the retractor to elevate the sternal head of SCM, the clavicular head of SCM was settled (Figure 1).

#### 2.3.2 The settlement of carotid sheath

The harmonic scalpels were used to dissect the deep cervical fascia between the internal jugular vein (IJV) and the SCM longitudinally with grasping forceps to create tension between the CH and SCM while separating the omohyoid muscle (OHM) from the deep cervical fascia. Next, the sternothyroid muscle (STM) was grasped laterosuperiorly with the forceps and dissected laterally along the IJV, where the middle thyroid veins were identified and ligated. After that, the retractor was placed between the thyroid gland and the SCM to maintain the working space. It further expanded the retrovisceral space from the sternal notch toward the superior pole of the thyroid, while the inferior thyroid artery (ITA) and esophagus were identified and preserved (Figure 2).

#### 2.3.3 The settlement of esophagus

The buccopharyngeal fascia (posterior part of visceral fascia) was dissected from clavicular level to the level of the superior pole of the thyroid gland, and the tissue above the esophagus (harboring the lymph nodes of Level VIb on the right side) was separated from the inferior to superior direction. The posterior boundary of manipulation is the prevertebral fascia. Then, RLN was exposed and located by intraoperative neuromonitoring (IONM). The NIM-Response<sup>®</sup> 3.0 system was used for neuromonitoring (Medtronic Xomed Inc., Jacksonville, FL, USA) (Figure 3).

#### 2.3.4 The settlement of RLN

Similar to open surgery, the RLN was exposed from the starting point (level of the clavicular) to the ending point (entering the larynx), and the branches innervating the trachea and esophagus should be dissected. The CCLN above the RLN was dissected along the trace of RLN by dissecting the pretrachea space. On the left side, the RLN travels longitudinally in the tracheoesophageal groove, and several holes could be made above the RLN by forceps for dissection. On the right side, after the settlement of the esophagus, the retractor was adjusted to lift the thyroid gland and CCLN upwardly, expanding the surgical plate to the level of pretrachea space. During the dissection, the ITA was ligated while the branches into parathyroid glands (PTGs) were preserved. Then, the superior thyroid vessels were individually ligated by the harmonic scalpel with the exposure of cricothyroid space, while the external branch of the superior laryngeal nerve and superior PTGs were properly preserved. Furthermore, the RLN ending point was exposed (Figure 4).

#### 2.3.5 The settlement of trachea

After the settlement of the RLN, the pretracheal space was entered and expanded by dissecting tissues above the RLN at the level of the clavicular. Then, prelaryngeal lymph nodes were dissected. Next, the thymus was exposed when dissecting the inferior margin of the CCLN, while inferior PTGs were preserved. Next, the STM was exposed by adjusting the retractor, and the thyroid gland and the CCLN were freed from the muscle and trachea (Figure 5). Last, the procedure was completed with *en bloc* removal of the unilateral thyroid gland and CCLN. The specimen was placed into a bag and retrieved from the incision (Figure 6).

The procedure on the left side is similar to the left side, since there is no Level VIb lymph node on the left side. Thus, the RLN was directly settled down because the nerve travels along the tracheoesophageal groove.

#### 2.4 Postoperative management

Transient RLN injury was defined as vocal cord paralysis that recovered within 6 months or defined as a permanent complication.

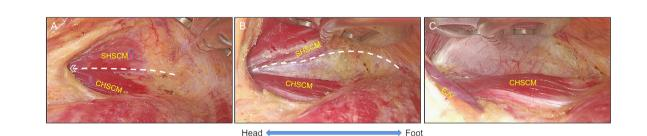

#### FIGURE 1

The settlement of clavicular head of SCM. (A) The clavicular and sternal head of sternocleidomastoid muscle (CHSCM and SHSCM) were exposed. (B) The space between CHSCM and SHSCM was created, and then the retractor was placed under the SHSCM (white line); (C) The working space was maintained by the retractor, and then deep cervical fascia was revealed and the settlement of CHSCM was done. CHSCM, clavicular head of the sternocleidomastoid muscle; SHSCM, sternal head of the sternocleidomastoid muscle; EJV, external jugular vein. White lines with angle represent cutting lines.

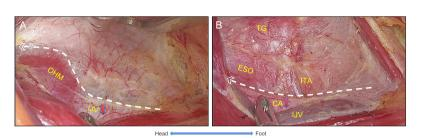

#### FIGURE 2

The settlement of carotid sheath. (A) The visceral fascia was dissected longitudinally to expose the OHM and IJV, and IJV was settled. (B) The inner side of the carotid sheath and the visceral fascia were dissected longitudinally, the CA was settled, and then ITA and esophagus were exposed. OHM, omohyoid muscle; IJV, internal jugular vein; CA, carotid artery; ITA, inferior thyroid artery; ESO, esophagus; TG, thyroid gland.

The hospital discharge was arranged according to the patients' condition. Follow-up was usually performed at 1, 3, and 6 months and then every 6 months thereafter.

### 2.5 Statistical analysis

Continuous variables are presented as the mean  $\pm$  SD or mean (range). Data were analyzed with SPSS 26.0 software (IBM Corp., Armonk, NY, USA).

### **3** Results

### 3.1 Patients' characteristics

Five hundred twenty-one patients underwent lobectomy and CCND under the GUA approach with the five-settlement method (Table 1). No cases required conversion to open surgery, and all patients achieved an excellent cervical cosmetic outcome. Of the 521

### **3.2 Complications**

22) months.

The postoperative complications of ET *via* the GUA approach are presented in Table 2. The incidence of transient RLN injury was 1.1%. All patients recovered within 6 months postoperatively. No patient experienced permanent RLN injury. Chyle leakage occurred

patients, 108 (20.7%) were men and 413 (79.3%) were women. The

mean patient age was 37.5  $\pm$  9.6 years (range, 18–66 years). The

mean BMI was  $22.5 \pm 3.0$  (range, 16.8–30.1). The mean operative times were 90.3  $\pm 22.8$  (range, 43–162) min. The mean bleeding volume during the surgery was  $3.4 \pm 2.7$  (range, 2–20) ml. The mean

size of tumor was  $0.7 \pm 0.3$  (range, 0.1-1.9) cm. The mean number of lymph nodes yielded (LNY), and positive lymph nodes (PLN)

were 5.7  $\pm$  4.3 (range, 1–30) and 1.0  $\pm$  1.8 (range, 0–12),

respectively. The mean postoperative hospital stay was  $3.4 \pm 0.8$ 

days (range, 3-5 days). No patient experienced structural recurrence with a mean follow-up of  $18.5 \pm 6.1$  (range, 12-

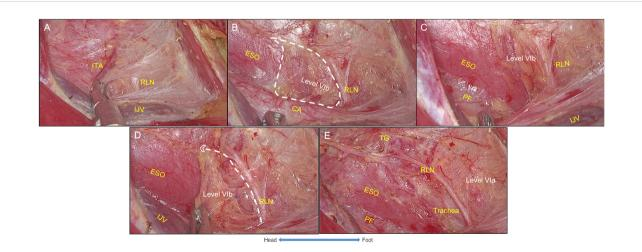

#### FIGURE 3

The settlement of esophagus. (A) The right RLN was identified at the starting point. (B) The buccopharyngeal fascia was dissected to expose the esophagus and level VIb, and ITA was ligated. (C) The posterior boundary of the surgical space should be prevertebral fascia. (D) The right RLN was traced toward to the ending point, while Level VIb was settled. (E) The settlement of esophagus was completed. RLN, recurrent laryngeal nerve; IJV, internal jugular vein; ITA, inferior thyroid artery; CA, carotid artery; PF, prevertebral fascia; ESO, esophagus; TG, thyroid gland. White lines with angle represent cutting lines.

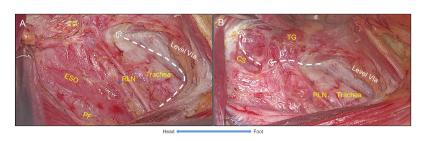

#### FIGURE 4

The settlement of RLN. (A) While the RLN was traced, the pretracheal space was expanded to reveal level VIa. (B) Line  $\alpha$  shows that the superior vessels of the thyroid gland were ligated by exposing the cricothyroid space while the superior parathyroid gland was preserved, and Line  $\beta$  shows that the thyroid gland was resected with the entering point of RLN exposed and the RLN freed from the thyroid gland. Thus, the settlement of RLN was completed. TG, thyroid gland; RLN, recurrent laryngeal nerve; ESO, esophagus; PF, prevertebral fascia; CS, cricothyroid space. White lines with angle represent cutting lines.

in one patient (0.2%) who recovered after symptomatic treatment. One (0.2%) patient with right PTC was observed to have Horner's syndrome on postoperative day 1; this was alleviated after 6 months with persistent slight ptosis and myosis. Five (0.9%) patients developed a hematoma. No patient experienced postoperative bleeding or conversion to open surgery. No patient experienced injuries to the esophagus or trachea.

### 4 Discussion

Boundaries have been expanded by thyroid surgery with several remote access approaches over the past decades (8). Several approaches have been developed, including transaxillary (11), breast (12), postauricular (13), and transoral approaches (14–16). Abundant evidence has been obtained for these approaches concerning their technical feasibility, safety, patient satisfaction, and cost-effectiveness.

This preliminary study comprised specific manipulation procedures with a considerable number of patients. One advantage of the procedure is that it is safe and does not require  $CO_2$  gas insufflation, which reduces gas-related complications while maintaining a clear operative field (17). Better exposure to the surgical field, especially the posterior boundary of the thyroid and CCLN, facilitates *en bloc* removal thyroid gland, and CCLN is another advantage of the technique. Since traditional ET, exposure to the RLN, esophagus, and inferior boundaries of CCLN is difficult due to the limitations of instruments. It requires surgeons to drag the thyroid gland with the grasp forceps. Therefore, one-hand manipulation could increase the difficulty of the surgery and also weaken the thoroughness of surgery. In the current study, we induct our technique into five specific procedures with the settlement of each anatomical landmarks. In addition, the retractor was utilized to drag the thyroid gland and CCLN upward to substitute the grasp forceps; thus, a two-hand manipulation could be achieved with a simplified procedure. Swallowing disorder following GUA thyroidectomy is less severe than open surgery. Hyun et al. reported that a comparative study showed that open surgery allowed adhesion of the strap muscle and subplatysmal muscle flap, resulting in dysphagia (18). However, the GUA approach did not require the dissection of the strap muscle. Therefore, the GUA approach provides better functional preservation of anterior neck sensory and swallow as a promising advantage. Last but not least, the GUA approach minimizes the size and visibility of skin scars by hiding them in the axilla, which is completely covered by the patient's arm, which provides a cosmetic advantage (19).

To compare our technique with previous GUA approach reports based on the endoscopic platform, we have reviewed the literature and summarized it in Table 3. The mean age of patients received ranged from 35 to 42.6 (20, 23–28). The mean BMI ranging

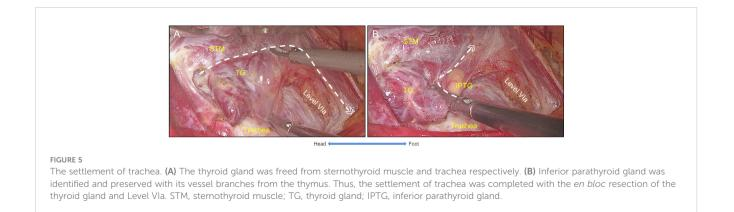

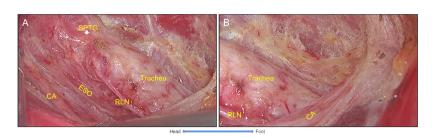

#### FIGURE 6

The view of unilateral ET+CCND via GUA approach with the five-settlement method. (A) The endoscopic lobectomy and central neck compartment dissection was completed with the superior parathyroid gland preserved. (B) The lower boundary of the central compartment was exposed (carotid artery), and the thymus and inferior parathyroid gland were preserved (IPTG within the thymus and retracted underneath the carotid artery). ET+CCND, endoscopic thyroid lobectomy, and ipsilateral central compartment neck dissection; GUA, gasless unilateral axillary; SPTG, superior parathyroid gland.

from 23.4 to 24.5 was only reported in three pieces of literature (20, 24, 27). Our enrolled patients' age and BMI were similar. Surgical time was reported diversely, with a mean ranging from 86.9 to 193.3 min. The mean surgical time in the current study was 90.3  $\pm$ 22.8 min, which was not worse than the previous reports. Transient and permanent RLN injury was 0-6.8% and 0-2.4%, respectively. In the current study, transient RLN injury occurred in six patients (1.1%), and no permanent injury occurred. We believed that our technique could facilitate the management of RLN since the magnified view of endoscopy and better exposure of RLN provided by the technique. No postoperative bleeding was experienced, and only five cases of hematoma/seroma were similar to previous reports. Chyle leakage and Horner's syndrome, respectively, occurred in one patient. These were relatively rare complications. We believed that the thermal damage to the cervical sympathetic nerve could explain the occurrence of Horner's syndrome. Min et al. recommend that a safe distance to the prevertebral fascia is necessary when using a

TABLE 1 Baseline characteristics of PTC patients underwent ET via GUA approach with five-settlement method.

Characteristics		n = 521
Sex: n (%)		
	Female	413 (79.3%)
	Male	108 (20.7%)
Age (mean ± SD; year)		37.5 ± 9.6
BMI (mean $\pm$ SD; kg/m <sup>2</sup> )		22.5 ± 3.0
Operative time (mean ± SD; min)		90.3 ± 22.8
Blood loss (mean ± SD; ml)		3.4 ± 2.7
Tumor size (mean ± SD; cm)		0.7 ± 0.3
Hashimoto's thyroiditis: n (%)		132(25.3%)
Lymph node yielded (mean ± SD)		5.7 ± 4.3
Positive central lymph node (mean $\pm$ SD)		1.0 ± 1.8
Postoperative hospital stay (mean ± SD; day)		3.4 ± 0.8

harmonic scalpel to remove the thyroid lobe (29). Roh et al. reported four (1.4%) cases of chyle leakage in 283 PTC patients undergoing thyroidectomy and CCND. They recommended that these patients should be treated with pressure dressings and a medium-chain triglyceride diet. In the current study, only one patient experienced chyle leakage and recovered within 2 days after the surgery under a symptomatic treatment.

The number of lymph node yielded (LNY) was reported with a mean ranging from 3.15 to 5.13. In this cohort, the mean of LNY and PLN was  $5.7 \pm 4.3$  and  $1.0 \pm 1.8$ , retrieved from a unilateral CCND, respectively. The optimal LNY in bilateral CCND to decrease the chance of recurrence in the central neck for PTC was 11 (30), consistent with the current study. We believe that, in the five-settlement method, the inferior thyroid artery was easier to identify, and deep cervical fascia and the cervical segment of the esophagus were then exposed. Then, the posterior boundary of the thyroid gland and CCLN was managed with a better surgical view. Therefore, membrane anatomy was carried out to dissect the thyroid and CCLN between fascial tissue with less bleeding and complications, as we initially described in open surgery and ET (3, 10).

The current study has several limitations, including the discrepancy in the cohorts and the short follow-up duration. The present cohort included patients in the early stage. Therefore, a prospective comparison study is warranted to evaluate further the

TABLE 2 The complication rates of PTC patients underwent ET *via* GUA approach with five-settlement method.

Complication: n (	%)	
	Transient RLN injury	6 (1.1%)
	Permanent RLN injury	0
	Postoperative bleeding	0
	Hematoma/seroma	5 (0.9%)
	Esophageal injury	0
	Trachea injury	0
	Chylous fistula	1 (0.2%)
	Horner's syndrome	1 (0.2%)

$\chi_{133}$ $36.9 \pm 9.9$ NA $127.0 \pm 40.0$ $42.6 \pm 10.0$ $3.0$ $42.6$ $194.9 \pm 60.0$ $39.4 \pm 10.3$ $3.0$ $25.0$ $25.0$ $39.4 \pm 10.3$ $NA$ $193.3 \pm 5.0$ $50.0$ $38.1 \pm 8.4$ $NA$ $193.3 \pm 5.0$ $33.0$ $38.1 \pm 8.4$ $NA$ $93.5 \pm 22.0$ $33.0$ $35.3 \pm 9.5$ $NA$ $93.5 \pm 22.0$ $14.0$ $35.0 \pm 9.0$ $3.0$ $3.0$ $3.0$ $3.0$ $35.0 \pm 3.0$ $3.0$ $3.0$ $3.0$ $3.0$ $35.0 \pm 3.0$ $3.0$ $3.0$ $3.0$ $3.0$ $35.0 \pm 3.0$ $3.0$ $3.0$ $3.0$ $3.0$ $35.0 \pm $	Transient RLN Permanent RLN injury injury	Postoperative bleeding	Hematoma/ seroma	Esophageal injury	Trachea injury	Number of retrieved LNs
15 $42.6 \pm 10.0$ $23.4 \pm 184.9 \pm 26.0$ $84$ $39.4 \pm 10.3$ $NA$ $29.3 \pm 26.0$ $84$ $39.4 \pm 10.3$ $NA$ $52.6$ $200$ $38.1 \pm 8.4$ $NA$ $193.3 \pm 52.6$ $200$ $38.1 \pm 8.4$ $NA$ $52.6$ $88$ $35.3 \pm 9.5$ $NA$ $93.5 \pm 22.0$ $88$ $35.3 \pm 9.5$ $NA$ $93.5 \pm 22.0$ $88$ $35.3 \pm 9.5$ $NA$ $93.5 \pm 22.0$ $735$ $39.0 \pm 9.0$ $24.0 \pm 116.0 \pm 14.0$ $51$ $35.0 \pm 9.0$ $NA$ $93.5 \pm 22.0$ $51$ $39.0 \pm 9.0$ $24.0 \pm 116.0 \pm 14.0$ $51$ $35.0 \pm 9.0$ $NA$ $93.5 \pm 22.0$ $51$ $93.0 \pm 9.0$ $93.4$ $14.0 \pm 14.0$ $51$ $93.0 \pm 9.0$ $93.4$ $93.4$ $51$ $93.71 \pm 8.5$ $NA$ $86.9 \pm 31.3$ </td <td>13 (6.5%) 2 (1.8%)</td> <td>0</td> <td>4 (0.7%)</td> <td>1 (0.2%)</td> <td>3 (0.5%)</td> <td><math>4.6 \pm 3.2</math></td>	13 (6.5%) 2 (1.8%)	0	4 (0.7%)	1 (0.2%)	3 (0.5%)	$4.6 \pm 3.2$
$84$ $39.4 \pm 10.3$ NA $193.3 \pm 52.6$ $200$ $38.1 \pm 8.4$ NA $102.0 \pm 33.0$ $200$ $38.1 \pm 8.4$ NA $33.0$ $88$ $35.3 \pm 9.5$ NA $93.5 \pm 22.0$ $88$ $35.3 \pm 9.5$ NA $93.5 \pm 22.0$ $35$ $39.0 \pm 9.0$ $24.0 \pm 116.0 \pm 116.0 \pm 14.0$ $51$ $35.0 \pm 9.0$ $3.0$ $14.0$ $51$ $35.0 (SD was not)$ NA $86.9 \pm 31.3$ $105$ $37.1 \pm 8.5$ NA $86.9 \pm 31.3$	0	0	0	0	0	NA
$200$ $38.1 \pm 8.4$ NA $102.0 \pm$ $88$ $35.3 \pm 9.5$ NA $93.5 \pm 22.0$ $88$ $35.3 \pm 9.5$ NA $93.5 \pm 22.0$ $35$ $39.0 \pm 9.0$ $24.0 \pm$ $116.0 \pm$ $35$ $39.0 \pm 9.0$ $3.0 \pm$ $14.0$ $51$ $35.0 (SD was not)$ NA $86.9 \pm 31.3$ $51$ $37.1 \pm 8.5$ NA $86.9 \pm 31.3$	5 (6.0%) 2 (2.4%)	0	5 (6.0%)	0	0	NA
88 $35.3 \pm 9.5$ NA $93.5 \pm 22.0$ $35$ $39.0 \pm 9.0$ $24.0 \pm$ $116.0 \pm$ $35$ $39.0 \pm 9.0$ $24.0 \pm$ $116.0 \pm$ $51$ $35.0 (SD was not)$ $NA$ $141.6 \pm$ $51$ $35.0 (SD was not)$ $NA$ $141.6 \pm$ $105$ $37.1 \pm 8.5$ $NA$ $86.9 \pm 31.3$	5 (2.5%) 0	0	0	0	0	4.9 ± 4.2
$35$ $39.0 \pm 9.0$ $24.0 \pm$ $116.0 \pm$ $3.0$ $3.0$ $14.0$ $14.0$ $51$ $35.0$ (SD was not     NA $141.6 \pm$ $51$ $35.0$ (SD was not     NA $34.4$ $34.4$ $34.4$ $34.4$ $105$ $37.1 \pm 8.5$ NA $86.9 \pm 31.3$	6 (6.8%) 0	0	1 (1.1%)	0	0	$4.3 \pm 3.0$
51         35.0 (SD was not given)         NA         141.6 ± 34.4           105         37.1 ± 8.5         NA         86.9 ± 31.3           24.5         74.5         109.0 ±	2 (5.7%) 0	1 (2.9%)	0	0	0	$4.0 \pm 1.6$
105 37.1 ± 8.5 NA 86.9 ± 31.3	2 (3.9%) 0	0	1 (2.0%)	0	0	3.2 ± 3.2
24 5 + 109 0 +	5 (3.9%) 0	0	0	0	0	$5.1 \pm 2.3$
55 41.6 ± 7.3 1.3 10.3	2 (3.6%) 1 (1.8%)	0	0	0	0	NA

effectiveness of the technique with open study or other endoscopic techniques.

In summary, the five-settlement method is an innovative and effective option for ET in PTC patients.

### Data availability statement

The raw data supporting the conclusions of this article will be made available by the authors, without undue reservation.

### Ethics statement

The studies involving human participants were reviewed and approved by Ethics Committee of Nanfang Hospital. The patients/ participants provided their written informed consent to participate in this study.

### Author contributions

All authors made substantive intellectual contributions to this study to qualify as authors. S-TL conceived of the design of the study. J-NG modified the design of the study. S-TL, S-TY, J-NG, and B-HS performed the study, collected the data, and contributed to the design of the study. Z-GW and Z-CZ analyzed the data. S-TY drafted the manuscript. W-SC and T-TL edited the manuscript. All authors read and approved the final manuscript. All authors have agreed to be accountable for all aspects of the work in ensuring that questions related to the accuracy or integrity of any part of the work are appropriately investigated and resolved.

### Funding

This work was supported by grants from the National Natural Science Foundation of China (82203778), Guangdong Provincial Key Laboratory of Precision Medicine for Gastrointestinal Cancer (2020B121201004), the Guangdong Basic and Applied Basic Research Foundation (2020A1515110925, 2022A1515010621), Science and Technology Program of Guangzhou (202102020180), the President Funding of Nanfang Hospital (2018C024), and Hightech, Major and Unique Clinical Technology Projects of Guangzhou (2023P-TS02).

### Conflict of interest

The authors declare that the research was conducted in the absence of any commercial or financial relationships that could be construed as a potential conflict of interest.

TABLE 3 Characteristics of patients who underwent GUAET and CCND in the literature.

### Publisher's note

All claims expressed in this article are solely those of the authors and do not necessarily represent those of their affiliated

### References

1. Durante C, Grani G, Lamartina L, Filetti S, Mandel SJ, Cooper DS. The diagnosis and management of thyroid nodules: a review. *JAMA* (2018) 319(9):914–24. doi: 10.1001/jama.2018.0898

2. Juarez MC, Ishii L, Nellis JC, Bater K, Huynh PP, Fung N, et al. Objectively measuring social attention of thyroid neck scars and transoral surgery using eye tracking. *Laryngoscope* (2019) 129(12):2789–94. doi: 10.1002/lary.27933

3. Li T, Zhang Z, Chen W, Yu S, Sun B, Deng X, et al. Comparison of quality of life and cosmetic result between open and transaxillary endoscopic thyroid lobectomy for papillary thyroid microcarcinoma survivors: A single-center prospective cohort study. *Cancer Med* (2022) 11(22):4146–56. doi: 10.1002/cam4.4766

4. Ikeda Y, Takami H, Sasaki Y, Kan S, Niimi M. Endoscopic resection of thyroid tumors by the axillary approach. J Cardiovasc Surg (Torino) (2000) 41(5):791–2.

5. Takami H, Ikeda Y. Minimally invasive thyroidectomy. ANZ J Surg (2002) 72 (11):841–2. doi: 10.1046/j.1445-2197.2002.02559.x

 Yoon JH, Park CH, Chung WY. Gasless endoscopic thyroidectomy via an axillary approach: experience of 30 cases. Surg Laparosc Endosc Percutan Tech (2006) 16 (4):226–31. doi: 10.1097/00129689-200608000-00006

7. Kang SW, Lee SC, Lee SH, Lee KY, Jeong JJ, Lee YS, et al. Robotic thyroid surgery using a gasless, transaxillary approach and the da Vinci s system: The operative outcomes of 338 consecutive patients. *Surgery* (2009) 146(6):1048–55. doi: 10.1016/ j.surg.2009.09.007

8. Berber E, Bernet V, Fahey TJ 3rd, Kebebew E, Shaha A, Stack BC Jr, et al. American Thyroid association statement on remote-access thyroid surgery. *Thyroid* (2016) 26(3):331–7. doi: 10.1089/thy.2015.0407

9. Dabsha A, Khairallah S, Elkharbotly I, Hossam E, Hanafy A, Kamel M, et al. Learning curve and volume outcome relationship of endoscopic trans-oral versus transaxillary thyroidectomy; a systematic review and meta-analysis. *Int J Surg* (2022) 104:106739. doi: 10.1016/j.ijsu.2022.106739

10. Lei S, Ding Z, Ge J, Liu H, Li G. Anatomy of mesothyroid: Value of mesothyroid excision in thyroid cancer patients. *Hepatogastroenterology* (2014) 61(136):2181-4.

11. Duncan TD, Ejeh IA, Speights F, Rashid QN, Ideis M. Endoscopic transaxillary near total thyroidectomy. JSLS (2006) 10(2):206–11.

12. Ohgami M, Ishii S, Arisawa Y, Ohmori T, Noga K, Furukawa T, et al. Scarless endoscopic thyroidectomy: Breast approach for better cosmesis. *Surg Laparosc Endosc Percutan Tech* (2000) 10(1):1-4. doi: 10.1097/00129689-200002000-00001

13. Lee KE, Kim HY, Park WS, Choe JH, Kwon MR, Oh SK, et al. Postauricular and axillary approach endoscopic neck surgery: A new technique. *World J Surg* (2009) 33 (4):767–72. doi: 10.1007/s00268-009-9922-8

14. Witzel K, Rahden von BH, Kaminski C, Stein HJ. Transoral access for endoscopic thyroid resection. *Surg Endosc* (2008) 22(8):1871–5. doi: 10.1007/s00464-007-9734-6

15. Udelsman R, Anuwong A, Oprea AD, Rhodes A, Prasad M, Sansone M, et al. Trans-oral vestibular endocrine surgery: A new technique in the united states. *Ann Surg* (2016) 264(6):e13–6. doi: 10.1097/SLA.00000000002001

16. Anuwong A, Ketwong K, Jitpratoom P, Sasanakietkul T, Duh QY. Safety and outcomes of the transoral endoscopic thyroidectomy vestibular approach. *JAMA Surg* (2018) 153(1):21–7. doi: 10.1001/jamasurg.2017.3366

17. Park JO, Lee DH, Kim MR, Kim SY, Han JH, Sun DI. Transoral endoscopic thyroidectomy using a self-retaining retractor as an alternative to carbon dioxide gas

organizations, or those of the publisher, the editors and the reviewers. Any product that may be evaluated in this article, or claim that may be made by its manufacturer, is not guaranteed or endorsed by the publisher.

insufflation: A comparative analysis of 131 cases. Oral Oncol (2021) 121:105463. doi: 10.1016/j.oraloncology.2021.105463

18. Hyun K, Byon W, Park HJ, Park Y, Park C, Yun JS, et al. Comparison of swallowing disorder following gasless transaxillary endoscopic thyroidectomy versus conventional open thyroidectomy. *Surg Endosc* (2014) 28(6):1914–20. doi: 10.1007/s00464-013-3413-6

19. Lee DW, Ko SH, Song CM, Ji YB, Kim JK, Tae K, et al. Comparison of postoperative cosmesis in transaxillary, postauricular facelift, and conventional transcervical thyroidectomy. *Surg Endosc* (2020) 34(8):3388–97. doi: 10.1007/s00464-019-07113-1

20. Cabot JC, Lee CR, Brunaud L, Kleiman DA, Chung WY, Fahey TJ 3rd, et al. Robotic and endoscopic transaxillary thyroidectomies may be cost prohibitive when compared to standard cervical thyroidectomy: A cost analysis. *Surgery* (2012) 152 (6):1016–24. doi: 10.1016/j.surg.2012.08.029

21. Lee MC, Park H, Choi IJ, Lee BC, Lee GH. Comparative study of a gasless transaxillary approach versus a bilateral axillo-breast approach for endoscopic thyroidectomy in a single institute. *Head Neck* (2013) 36(5):702-8. doi: 10.1002/ hed.23349

22. Kwak HY, Kim SH, Chae BJ, Song BJ, Jung SS, Bae JS. Learning curve for gasless endoscopic thyroidectomy using the trans-axillary approach: CUSUM analysis of a single surgeon's experience. *Int J Surg* (2014) 12(12):1273-7. doi: 10.1016/j.ijsu.2014.10.028

23. Xu JJ, Zhang LZ, Zhang QH, Guo HW, Tan Z, Wang JF, et al. Clinical application of the gasless unilateral axillary approach in endoscopic thyroid surgery. *Zhonghua Er Bi Yan Hou Tou Jing Wai Ke Za Zhi* (2020) 55(10):913–20. doi: 10.3760/cma.j.cn115330-20200225-00126

24. Xu S, Wang P, Miao B, Xu T, Zhang Y, Wang J, et al. Endoscopic thyroidectomy using gasless axillary approach for low-risk papillary thyroid carcinoma. *Zhejiang Da Xue Xue Bao Yi Xue Ban* (2021) 50(6):716–21. doi: 10.3724/zdxbyxb-2021-0291

25. Cong R, Li X, Ouyang H, Xue W, Zhang Z, Xia F. Gasless, endoscopic transaxillary thyroid surgery: Our series of the first 51 human cases. *World J Surg Oncol* (2022) 20(1):9. doi: 10.1186/s12957-021-02484-z

26. Sun B, Li P, Cong R, Zhou D, Zhang Z, Xia F, et al. Gasless endoscopic transaxillary thyroid surgery: CUSUM analysis of a single surgeon's experience from 105 preliminary procedures. *Surg Endosc* (2022) 36(11):8270–9. doi: 10.1007/s00464-022-09273-z

27. Chen D, Bai B, Liu Z, Yu Y. Effect of gasless endoscopic thyroidectomy through an axillary approach on the recurrent laryngeal nerve injury in patients with thyroid cancer. *Am J Transl Res* (2022) 14(10):7512–9.

28. Kang SW, Jeong JJ, Yun JS, Sung TY, Lee SC, Lee YS, et al. Gasless endoscopic thyroidectomy using trans-axillary approach; surgical outcome of 581 patients. *Endocr J* (2009) 56(3):361–9. doi: 10.1507/endocrj.K08E-306

29. Min Y, Chen H, Wang X, Huang Y, Yin G. Case report and literature review: Horner syndrome subsequent to endoscopic thyroid surgery. *BMC Surg* (2021) 21 (1):36. doi: 10.1186/s12893-020-01042-w

30. Yu ST, Ge JN, Sun BH, Wei ZG, Xiao ZZ, Zhang ZC, et al. Lymph node yield in the initial central neck dissection (CND) associated with the risk of recurrence in papillary thyroid cancer: A reoperative CND cohort study. *Oral Oncol* (2021) 123:105567. doi: 10.1016/j.oraloncology.2021.105567