Check for updates

OPEN ACCESS

EDITED BY Ivan Pećin, University Hospital Centre Zagreb, Croatia

REVIEWED BY Katarina Lalic, University of Belgrade, Serbia Dirk Jacobus Blom, University of Cape Town, South Africa

*CORRESPONDENCE Joanna Rogozik 🛙 rogozikjmd@gmail.com

RECEIVED 14 April 2024 ACCEPTED 27 August 2024 PUBLISHED 17 September 2024

CITATION

Rogozik J, Grabowski M and Główczyńska R (2024) Challenges in the management of familial hypercholesterolemia: a case report. Front. Cardiovasc. Med. 11:1417432. doi: 10.3389/fcvm.2024.1417432

COPYRIGHT

© 2024 Rogozik, Grabowski and Główczyńska. This is an open-access article distributed under the terms of the Creative Commons Attribution License (CC BY). The use, distribution or reproduction in other forums is permitted, provided the original author(s) and the copyright owner(s) are credited and that the original publication in this journal is cited, in accordance with accepted academic practice. No use, distribution or reproduction is permitted which does not comply with these terms.

Challenges in the management of familial hypercholesterolemia: a case report

Joanna Rogozik*, Marcin Grabowski and Renata Główczyńska

First Department of Cardiology, Medical University of Warsaw, Warsaw, Poland

Background: Familial hypercholesterolemia (FH) is a serious genetic condition that results in abnormally high levels of low-density lipoprotein cholesterol (LDL-C) in the bloodstream, significantly increasing the risk of early onset of cardiovascular disease. The heterozygous form of FH (HeFH) is widespread, affecting around 1 in 500 people worldwide.

Case report: In this clinical report, we present the case of a patient who suffers from HeFH due to a mutation in the LDL receptor (LDLR) gene. A woman exhibited intolerance to statin therapy and did not attain adequate reduction in low-density lipoprotein cholesterol (LDL-C) levels on ezetimibe monotherapy. Genetic testing confirmed the presence of a pathogenic variant for FH with the deletion of exons 7–14. The administration of alirocumab (a dose of 150 mg sc) as the primary therapy did not exhibit the desired therapeutic outcome. Consequently, the patient was given inclisiran therapy (a dose of 284 mg sc), which significantly reduced LDL cholesterol levels after 3 months of treatment and during the 1-year follow-up.

Conclusion: Inclisiran therapy has shown promising results for individuals with HeFH who experience statin intolerance. This therapy works by using a small interfering RNA (siRNA) to target the mRNA of proprotein convertase subtilisin/kexin type 9 (PCSK9), which leads to a significant reduction of LDL-C levels. This approach can be an alternative for patients without significant reductions in LDL-C levels with PCSK9 inhibitor therapy. For HeFH patients with limited treatment options due to statin intolerance and genetic mutations, inclisiran can represent a promising therapeutic option.

KEYWORDS

case report, familial hypercholesterolemia, inclisiran, LDLR gene, PCSK9

Introduction

Familial hypercholesterolemia (FH) is a severe genetic disorder that leads to high levels of low-density lipoprotein cholesterol (LDL-C) in the blood and increases the risk of early onset of cardiovascular diseases (CVD) (1). It is an autosomal codominant disease and the most common form of monogenic hypercholesterolemia (2, 3). Cholesterol-lowering therapies have been found to reduce the risk of mortality and major cardiovascular events in individuals with FH. The heterozygous FH (HeFH) form is quite prevalent, with 1 in 500 individuals affected worldwide (4, 5). The estimated prevalence of FH in Poland is 1 in 250 individuals (6, 7).

According to the latest guidelines on lipid-lowering treatment of the European Society of Cardiology (8), patients with FH who have not achieved target LDL-C levels should be treated with proprotein convertase subtilisin/kexin type 9 (PCSK9) inhibitors. This group includes human monoclonal antibodies, i.e., alirocumab and evolocumab, by inhibiting the binding

of PCSK9 to low-density lipoprotein receptor (LDLR), increases the number of available LDL receptors thereby reducing LDL-C levels from the circulation (9–14). Inclisiran is a novel small interfering RNA (siRNA) that is administered subcutaneously and works by inhibiting the synthesis of PCSK9 in the liver. This mechanism leads to a significant reduction in circulating LDL-C levels. Inclisiran is a first-in-class drug that has shown high effectiveness as a treatment for patients with hypercholesterolemia (15).

This study presents a case report of a woman with HeFH triggered by a mutation in the LDLR gene. The patient had a complete intolerance to statins, which led to the decision to initiate alirocumab therapy. Unfortunately, the therapy turned out to be ineffective. However, the latest treatment method with inclisiran was implemented which resulted in a significant reduction of LDL levels and the risk of adverse cardiovascular events.

Case report

Patient information and clinical findings

In December 2021, a 42-year-old woman was referred to our Outpatient Lipid Clinic (University Clinic Center of the Medical University of Warsaw) for the management of FH. The individual had a genetically confirmed mutation in the LDLR gene and had a family history with documented premature CVD. Carotid ultrasound revealed the presence of atherosclerosis plaques. On physical examination, the patient had corneal arcus, a typical finding in severe hypercholesterolemia. The patient's hypercholesterolemia was found to have no underlying secondary causes such as diabetes mellitus, thyroid gland disorders, renal or hepatic dysfunctions, or hypertension. Additionally, the patient was not taking any systemic corticosteroids or estrogens. In Table 1 we presented patient characteristics based on Dutch Lipid Clinic Network.

Previously, the patient was administered atorvastatin and rosuvastatin, leading to myalgia and elevated creatine kinase (CK) levels. The patient's intolerance to statins was confirmed, and during ezetimibe monotherapy, the patient did not achieve the desired therapeutic outcome. In the absence of any lipid-lowering treatment, the patient had the following lipid values: total cholesterol (TC) 315 mg/dL, non-HDL cholesterol (n-HDL) 250 mg/dL, high-density lipoprotein cholesterol (HDL-C) 65 mg/dL, triglycerides (TG) 58 mg/dL and LDL-C 238 mg/dL (calculated using Friedewald formula).

Genetic analysis

The Dutch Clinic Lipid Network (DLCN score)—17 points indicated that the patient had a definite clinical diagnosis of HeFH. The genetic using direct sequencing and MLPA techniques test confirmed the presence of a pathogenic variant for FH, classified as c.2311 + 36G > C/p. (deletion of exons 7–14 of the LDLR gene in heterozygosis). This particular variant has a 50% chance of being passed down to first-degree relatives.

Therapeutic intervention

The patient had met the necessary criteria in the Polish FH treatment program to receive alirocumab, which was administered subcutaneously at a dose of 150 mg every 2 weeks. The woman underwent clinical evaluation and lab test follow-up after 3 months of treatment. Alirocumab was welltolerated. No adverse effects were reported. The results of the laboratory tests showed that there was no significant decrease in LDL cholesterol. After unsuccessful treatment with a PCSK-9 inhibitor, the decision was made to begin administering inclisiran therapy. The patient was given 284 mg of inclisiran subcutaneously and follow-up tests were conducted after 3 months. The results showed a significant decrease in LDL cholesterol along with detailed lipid profile parameters: TC 114 mg/dL, non-HDL at 45 mg/dL, HDL-C at 69 mg/dL, TG at 53 mg/dL and LDL-C at 34 mg/dL. The next drug administration was scheduled in 6 months. Following a year of administering inslisiran, a noticeable positive therapeutic effect with LDL-C 54 mg/dL has been consistently observed and maintained. Individual LDL-C values over time are illustrated in Figure 1.

Discussion

FH is primarily caused by loss-of-function mutations in the gene responsible for encoding LDLR, apolipoprotein B (APOB) genes, or gain-of-function mutations in the PCSK9 gene. These mutations are observed in over 90% of patients (16). Typically, HeFH is caused by a single pathogenic variant in one of three main genes: LDLR, APOB, and PCSK9 (17). Although genetic testing is the most reliable way to diagnose FH, it is not always available or affordable. However, clinical scores based on criteria such as the DCLN score, WHO, Simon Broome Register, MEDPED, Montreal-FH-Score (18), and JAS FH criteria (19) can be used to diagnose FH without genetic testing. These criteria help classify FH as certain, probable, or possible (18, 20, 21). Early diagnosis and treatment of FH is crucial to normalize life expectancy.

In this research, we present a case study of a patient diagnosed with HeFH resulting from a mutation in the LDLR gene. In monogenic FH, the LDLR gene is found to be dysfunctional in 60%–90% of cases, leading to impaired LDL clearance from the bloodstream (17, 22). The LDL receptor gene is located on the short arm of chromosome 19 (19p13.2) and consists of 18 coding regions (exons).

The American College of Medical Genetics and Genomics (ACMG) introduced an algorithm in 2015 that categorizes all variants of LDLR gene mutations into five groups: pathogenic, likely pathogenic, variant of unknown significance (VUS), likely benign, and benign (23, 24). Deletions encompassing exon 7–14 within the LDLR gene identified in the patient based on the algorithm mentioned above are classified as pathogenic.

TABLE 1 Patient characteristics based on Dutch Lipid Clinic Network.

Dutch lipid clinic network criteria	Patient's personal history	Point
Family history		
First-degree relative with premature coronary or vascular disease, or a first-degree relative with LDL- C >the 95th percentile	Yes Father had MI at 40 years of age Grandmother had a stroke at 60 years old	1
First-degree relative with tendinous xanthomata and/or arcus corneal, or children aged <18 years with LDL-C >95th percentile	Yes Son with confirmed FH	2
Clinical history		
Patient with premature CAD	No	2
Patient with premature vascular disease	No	1
Physical examination		
Tendinous xanthomata	No	6
Arcus corneal before age 45 years	Yes	4
LDL-C levels (without treatment)		
LDL-C ≥8.5 mmol/L (≥325 mg/dL)		8
LDL-C 6.5-8.4 mmol/L (251-325 mg/dL)		5
LDL-C 5.0-6.4 mmol/L (191-250 mg/dL)	LDL-C 250 mg/dL	3
LDL-C 4.0-4.9 mmol/L (155-190 mg/dL)		1
DNA analysis		
Functional mutation in the LDLR, apoB, or PCSK9 genes	Yes LDLR 7–14 exon deletion	8
A "definite" FH diagnosis requires >8 points	Definitive diagnosis	17

Points where the patient met the DCLN criteria and the summary score are highlighted in bold.

APOB, apolipoprotein B; CAD, coronary artery disease; FH, familial hypercholesterolemia; LDL-C, low-density lipoprotein cholesterol concentration; LDLR, low-density lipoprotein receptor; MI, myocardial infarction.

The patient under consideration has a confirmed mutation in the LDLR gene, with a heterozygous variant. In addition, she has been diagnosed with complete statin intolerance (SI). Discontinuation of statin therapy is most frequently caused by statin-associated muscle symptoms (SAMS), which are also the most common adverse effects of statins (25, 26). Other potential statin-related adverse effects include neurocognitive disorders, hepatotoxicity, haemorrhagic stroke, and renal toxicity (27, 28). The issue of statin intolerance and the resulting discontinuation of statin therapy is a persistent clinical challenge that is prevalent on a global scale (29, 30). According to the subgroup analysis of a 2022 meta-analysis titled "Prevalence of statin intolerance", the prevalence of statin intolerance (SI) was found to be 9.0% in primary prevention patients with FH (31). Alirocumab, a monoclonal antibody that targets protease PCSK9, has proven to be highly effective in patients with atherosclerotic CVD and/or HeFH who require further reduction in LDL-C levels. Studies have shown that alirocumab can achieve reductions of between 55% and 60% in LDL-C levels in such patients (32). In a recent clinical trial, ODYSSEY OUTCOMES, it was found that the use of alirocumab, a PCSK9 inhibitor, significantly reduced the risk of major adverse cardiovascular events (MACE) when compared to a placebo (33). Non-responsiveness to human PCSK9 monoclonal antibodies is exceedingly low. However, in the rare cases where non-responsiveness does occur, clinicians are concerned about the potential presence of anti-drug antibodies. Phase 3 ODYSSEY studies examined apparent

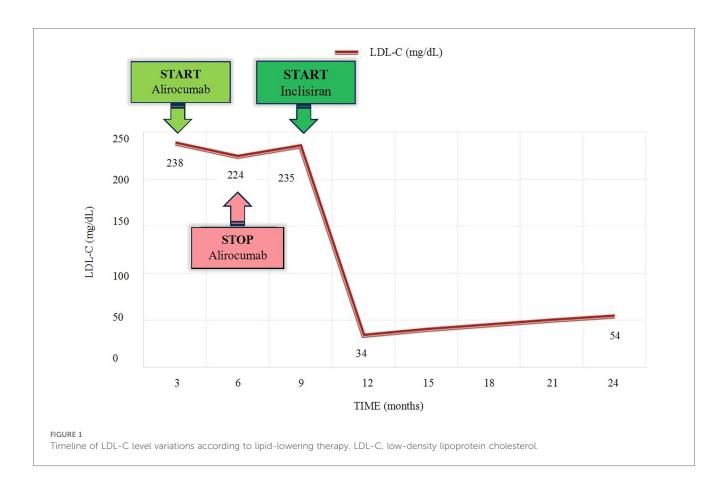

hyporesponsiveness to alirocumab, defined as <15% LDL-C reduction from and was reported in 1% of the patient study population appeared to be due to lack of adherence to therapy, a theoretical and rare possibility of biological non-responsiveness due to persistent antidrug antibodies, or other causes, as yet unidentified (34).

Alirocumab was found to be highly tolerable in our patient. According to the patient's self-report, all prescribed doses were administered as scheduled following prior training, and no reported adverse effects. In the study, inclisiran was administered by healthcare professionals on site, while patients selfadministered four out of six doses of alirocumab at home. Nonadherence to the prescribed dosage regimen may have contributed to the observed lack of treatment response.

Inclisiran is a novel small interfering RNA (siRNA) that selectively targets the liver and suppresses the translation of PCSK9, a protein that regulates cholesterol metabolism. This leads to increased recycling of LDL receptors, which in turn increases the uptake of LDL-C and reduces its levels in the bloodstream. In clinical trials known as ORION, inclisiran has shown significant efficacy in reducing LDL-C levels when used as an adjunct to maximally tolerated statin therapy, specifically in patients with HeFH (15, 35, 36). On the 510th day of the study, it was observed that 99% of all patients who were enrolled and administered inclisiran achieved a significant 39.7% reduction in LDL-C levels (15). In the presented case the attainment of the therapeutic goal became possible solely due to the application of insclisiran. The present state of the patient is stable, and she gave her consent to proceed with the inclisiran therapy.

Conclusions

In the case of a patient with HeFH, the process of selecting a suitable treatment option posed a considerable challenge due to their inability to tolerate statins and inadequate response to alirocumab. This rare condition is not commonly encountered in clinical practice, making it a complex case to manage effectively. However, with the use of inclisiran, a modern therapy, it was possible to effectively lower LDL-C levels and significantly decrease the patient's cardiovascular risk.

Data availability statement

The raw data supporting the conclusions of this article will be made available by the authors, without undue reservation.

Ethics statement

The studies involving humans were approved by Bioethics Committee at the Medical University of Warsaw. The studies were conducted in accordance with the local legislation and institutional requirements. Written informed consent for participation was not required from the participants or the participants' legal guardians/next of kin in accordance with the national legislation and institutional requirements. Written informed consent was obtained from the individual(s) for the publication of any potentially identifiable images or data included in this article.

Author contributions

JR: Conceptualization, Data curation, Formal Analysis, Investigation, Methodology, Visualization, Writing – original draft, Writing – review & editing. MG: Conceptualization, Formal Analysis, Supervision, Validation, Writing – original draft, Writing – review & editing. RG: Formal Analysis, Investigation, Supervision, Validation, Writing – original draft, Writing – review & editing.

References

1. Ezhov MV, Bazhan SS, Ershova AI, Meshkov AN, Sokolov AA, Kukharchuk VV, et al. Clinical guidelines for familial hypercholesterolemia. Ateroscleroz. (2019) 15 (1):58–98. https://ateroskleroz.elpub.ru/jour/article/view/211?locale=en_US

2. Kannel WB. Contribution of the Framingham study to preventive cardiology. J Am Coll Cardiol. (1990) 15:206–11. doi: 10.1016/0735-1097(90)90203-2

3. Genest J, Hegele RA, Bergeron J, Brophy J, Carpentier A, Couture P, et al. Canadian cardiovascular society position statement on familial hypercholesterolemia. *Can J Cardiol.* (2014) 30(12):1471–81. doi: 10.1016/j.cjca. 2014.09.028

4. Beheshti SO, Madsen CM, Varbo A, Nordestgaard BG. Worldwide prevalence of familial hypercholesterolemia: meta-analyses of 11 million subjects. *J Am Coll Cardiol.* (2020) 75:2553–66. doi: 10.1016/j.jacc.2020.03.057

5. Hu P, Dharmayat KI, Stevens CAT, Sharabiani MTA, Jones RS, Watts GF, et al. Prevalence of familial hypercholesterolemia among the general population and patients with atherosclerotic cardiovascular disease: a systematic review and metaanalysis. *Circulation*. (2020) 141(22):1742–59. doi: 10.1161/CIRCULATIONAHA. 119.044795

6. Podgórski M, Szatko K, Stańczyk M. "Apple does not fall far from the tree" subclinical atherosclerosis in children with familial hypercholesterolemia. *Lipids Health Dis.* (2020) 19:169. doi: 10.1186/s12944-020-01335-2

7. Cohen JC, Boerwinkle E, Mosley TH Jr, Hobbs HH. Sequence variations in PCSK9, low LDL, and protection against coronary heart disease. *N Engl J Med.* (2006) 354:1264–72. doi: 10.1056/NEJMoa054013

8. EAS Familial Hypercholesterolaemia Studies Collaboration (FHSC). Global perspective of familial hypercholesterolaemia: a cross-sectional study from the EAS familial hypercholesterolaemia studies collaboration (FHSC). *Lancet.* (2021) 398 (10312):1713–25. doi: 10.1016/S0140-6736(21)01122-3

9. Mach F, Baigent C, Catapano AL, Koskinas KC, Casula M, Badimon L, et al. 2019 ESC/EAS guidelines for the management of dyslipidaemias: lipid modification to reduce cardiovascular risk. *Eur Heart J*. (2020) 41(1):111–88. doi: 10.1093/eurheartj/ ehz455

10. Stein EA, Mellis S, Yancopoulos GD, Stahl N, Logan D, Smith WB, et al. Effect of a monoclonal antibody to PCSK9 on LDL cholesterol. *N Engl J Med.* (2012) 366 (12):1108–18. doi: 10.1056/NEJMoa1105803

11. Sabatine MS, Giugliano RP, Wiviott SD, Raal FJ, Blom DJ, Robinson J, et al. Efficacy and safety of evolocumab in reducing lipids and cardiovascular events. *N Engl J Med.* (2015) 372(16):1500–9. doi: 10.1056/NEJMoa1500858

12. Blom DJ, Hala T, Bolognese M, Lillestol MJ, Toth PD, Burgess L, et al. A 52week placebo-controlled trial of evolocumab in hyperlipidemia. *N Engl J Med.* (2014) 370:1809–19. doi: 10.1056/NEJMoa1316222

13. Robinson JG, Farnier M, Krempf M, Bergeron J, Luc G, Averna M, et al. Efficacy and safety of alirocumab in reducing lipids and cardiovascular events. *N Engl J Med.* (2015) 372(16):1489–99. doi: 10.1056/NEJMoa1501031

Funding

The author(s) declare that no financial support was received for the research, authorship, and/or publication of this article.

Conflict of interest

The authors declare that the research was conducted in the absence of any commercial or financial relationships that could be construed as a potential conflict of interest.

Publisher's note

All claims expressed in this article are solely those of the authors and do not necessarily represent those of their affiliated organizations, or those of the publisher, the editors and the reviewers. Any product that may be evaluated in this article, or claim that may be made by its manufacturer, is not guaranteed or endorsed by the publisher.

14. Sabatine MS, Giugliano RP, Keech AC, Honarpour N, Wiviott SD, Murphy SA, et al. Evolocumab and clinical outcomes in patients with cardiovascular disease. N Engl J Med. (2017) 376(18):1713–22. doi: 10.1056/NEJMoa1615664

15. Raal FJ, Kallend D, Ray KK, Turner T, Koenig W, Wright RS, et al. ORION-9 Investigators, et al. Inclisiran for the treatment of heterozygous familial hypercholesterolemia. N Engl J Med. (2020) 382(16):1520–30. doi: 10.1056/ NEJMoa1913805

16. Youngblom E, Pariani M, Knowles JW. Familial hypercholesterolemia. In: GeneReviews. Seattle, WA, USA: University of Washington (1993).

17. Graham CA, Latten MJ, Hart PJ. Molecular diagnosis of familial hypercholesterolaemia. *Curr Opin Lipidol.* (2017) 28:313–20. doi: 10.1097/MOL. 00000000000430

18. Ruel I, Brisson D, Aljenedil S, Awan Z, Baass A, Bélanger A, et al. Simplified Canadian definition for familial hypercholesterolemia. *Can J Cardiol.* (2018) 34 (9):1210–4. doi: 10.1016/j.cjca.2018.05.015

19. Harada-Shiba M, Arai H, Ishigaki Y, Ishibashi S, Okamura T, Ogura M, et al. Guidelines for diagnosis and treatment of familial hypercholesterolemia 2017. *J Atheroscler Thromb.* (2018) 25:751–70. doi: 10.5551/jat.CR003

20. Mach F, Baigent C, Catapano AL, Koskinas KC, Casula M, Badimon L, et al. 2019 ESC/EAS guidelines for the management of dyslipidaemias: lipid modification to reduce cardiovascular risk: the task force for the management of dyslipidaemias of the European Society of Cardiology (ESC) and European atherosclerosis society (EAS). *Eur Heart J.* (2020) 41(1):111–88. doi: 10.1093/eurheartj/ehz455

21. Risk of fatal coronary heart disease in familial hypercholesterolaemia. Scientific steering committee on behalf of the Simon Broome register group. *Br Med J.* (1991) 303(6807):893–6. doi: 10.1136/bmj.303.6807.893

22. Genetics Home Reference, LDLR Gene. Available online at: https://ghr.nlm.nih. gov/gene/LDLR (accessed on March 19, 2024).

23. Richards S, Aziz N, Bale S, Bick D, Das S, Gastier-Foster J, et al. ACMG Laboratory Quality Assurance Committee. Standards and guidelines for the interpretation of sequence variants: a joint consensus recommendation of the American College of Medical Genetics and Genomics and the Association for Molecular Pathology. *Genet Med.* (2015) 17(5):405–24. doi: 10.1038/gim.2015.30

24. Chora JR, Medeiros AM, Alves AC, Bourbon M. Analysis of publicly available LDLR, APOB, and PCSK9 variants associated with familial hypercholesterolemia: application of ACMG guidelines and implications for familial hypercholesterolemia diagnosis. *Genet Med.* (2018) 20:591–8. doi: 10.1038/gim.2017.151

25. Rosenson RS, Baker S, Banach M, Borow KM, Braun LT, Bruckert E, et al. Optimizing cholesterol treatment in patients with muscle complaints. J Am Coll Cardiol. (2017) 70:1290–301. doi: 10.1016/j.jacc.2017.07.752

26. Toth PP, Patti AM, Giglio RV, Nikolic D, Castellino G, Rizzo M, et al. Management of statin intolerance in 2018: still more questions than answers. *Am J Cardiovasc Drugs*. (2018) 18:157–73. doi: 10.1007/s40256-017-0259-7

27. Banach M, Rizzo M, Toth PP, Farnier M, Davidson MH, Al-Rasadi K, et al. Statin intolerance – an attempt at a unified definition. Position paper from an International Lipid Expert Panel. *Arch Med Sci.* (2015) 11(1):1–23. doi: 10.5114/ aoms.2015.49807

28. Stroes ES, Thompson PD, Corsini A, Vladutiu GD, Raal FJ, Ray KK, et al. Statinassociated muscle symptoms: impact on statin therapy—european atherosclerosis society consensus panel statement on assessment, a etiology and management. *Eur Heart J.* (2015) 36(17):1012–22. doi: 10.1093/eurheartj/ehv043

29. Roth GA, Mensah GA, Johnson CO, Addolorato G, Ammirati E, Baddour LM, et al. Global burden of cardiovascular diseases and risk factors, 1990–2019: update from the GBD 2019 study. *J Am Coll Cardiol.* (2020) 76(25):2982–3021. doi: 10. 1016/j.jacc.2020.11.010

30. Stone NJ, Robinson JG, Lichtenstein AH, Bairey Merz CN, Blum CB, Eckel RH, et al. 2013 ACC/AHA guideline on the treatment of blood cholesterol to reduce atherosclerotic cardiovascular risk in adults: are port of the American College of Cardiology/American Heart Association task force on practice guidelines. J Am Coll Cardiol. (2014) 63(25 Pt B):2889–934. doi: 10.1016/j.jacc.2013.11.002

31. Bytyçi I, Penson PE, Mikhailidis DP, Wong ND, Hernandez AV, Sahebkar A, et al. Prevalence of statin intolerance: a meta-analysis. *Eur Heart J.* (2022) 43 (34):3213–23. doi: 10.1093/eurheartj/ehac015

32. Baum SJ, Toth PP, Underberg JA, Jellinger P, Ross J, Wilemon K. PCSK9 inhibitor access barriers-issues and recommendations: improving the access process for patients, clinicians and payers. *Clin Cardiol.* (2017) 40(4):243–54. doi: 10.1002/ clc.22713

33. Hagström E, Steg PG, Szarek M, Bhatt DL, Bittner VA, Danchin N, et al. Apolipoprotein B, residual cardiovascular risk after acute coronary syndrome, and effects of alirocumab. *Circulation*. (2022) 146:657–72. doi: 10.1161/CIRCULATIONAHA.121.057807

34. Bays HE, Rosenson RS, Baccara-Dinet MT, Louie MJ, Thompson D, Hovingh GK. Assessment of the 1% of patients with consistent <15% reduction in low-density lipoprotein cholesterol: pooled analysis of 10 phase 3 ODYSSEY alirocumab trials. *Cardiovasc Drugs Ther.* (2018) 32(2):175–80. doi: 10.1007/s10557-018-6784-z

35. Ray KK, Wright RS, Kallend D, Koenig W, Leiter LA, Raal FJ, et al. ORION-10 and ORION-11 investigators, et al. Two phase 3 trials of inclisiran in patients with elevated LDL cholesterol. *N Engl J Med.* (2020) 382(16):1507–19. doi: 10.1056/NEJMoa1912387

36. Ray KK, Kallend D, Leiter LA, Raal FJ, Koenig W, Jaros MJ, et al. ORION-11 Investigators, et al. Effect of inclisiran on lipids in primary prevention: the ORION-11 trial. *Eur Heart J.* (2022) 43(48):5047–57. doi: 10.1093/eurheartj/ ehac615