Check for updates

OPEN ACCESS

EDITED BY Teresa Strisciuglio, University of Naples Federico II, Italy

REVIEWED BY

Christian Hendrik Heeger, University of Lübeck, Germany Vincenzo Mirco La Fazia, Texas Cardiac Arrhythmia Institute, United States

*CORRESPONDENCE Juntao Wang 237165650@qq.com Jingquan Zhong 2198762000778@email.sdu.edu.cn

[†]These authors have contributed equally to this work

RECEIVED 25 January 2024 ACCEPTED 22 April 2024 PUBLISHED 02 May 2024

CITATION

Yang X, Lin M, Zhang Y, Wang J and Zhong J (2024) Radiofrequency catheter ablation for re-do procedure after single-shot pulmonary vein isolation with pulsed field ablation for paroxysmal atrial fibrillation: case report. Front. Cardiovasc. Med. 11:1376229. doi: 10.3389/fcvm.2024.1376229

COPYRIGHT

© 2024 Yang, Lin, Zhang, Wang and Zhong. This is an open-access article distributed under the terms of the Creative Commons Attribution License (CC BY). The use, distribution or reproduction in other forums is permitted, provided the original author(s) and the copyright owner(s) are credited and that the original publication in this journal is cited, in accordance with accepted academic practice. No use, distribution or reproduction is permitted which does not comply with these terms.

Radiofrequency catheter ablation for re-do procedure after singleshot pulmonary vein isolation with pulsed field ablation for paroxysmal atrial fibrillation: case report

Xinyan Yang^{1,2†}, Mingjie Lin^{2†}, Yan Zhang², Juntao Wang^{1,2*} and Jingguan Zhong^{1,2*}

¹State Key Laboratory for Innovation and Transformation of Luobing Theory, and Key Laboratory of Cardiovascular Remodeling and Function Research, Chinese Ministry of Education, Chinese National Health Commission and Chinese Academy of Medical Sciences, and Department of Cardiology, Qilu Hospital of Shandong University, Jinan, China, ²Department of Cardiology, Cheeloo College of Medicine, Qilu Hospital (Qingdao), Shandong University, Qingdao, China

Background: Catheter ablation is frequently used to manage recurrent atrial fibrillation (AF) resistant to drug therapy, with pulmonary vein isolation (PVI) as a key tactic. Pulsed field ablation (PFA) has emerged as an innovative technology for PVI but poses challenges for redo procedures.

Case presentation: We report on a 73-year-old female patient who experienced recurrent AF after initial successful PVI using a novel PFA technology and subsequently underwent radiofrequency catheter ablation during a repeat intervention. The reconnection of pulmonary veins was discovered primarily in the anterior region of the right superior PV and the superior portion of the left superior PV. An anatomically-based segmental approach and larger circumferential PVI, followed by additional linear ablations at non-PV trigger sites, proved decisive in preventing further recurrence of atrial tachycardia.

Conclusion: While PFA exhibits promise as a secure and efficient modality for PVI, it necessitates excellent contact quality to ensure lasting results. For patients experiencing AF recurrences post-PFI, expanded strategies incorporating both comprehensive PVI and linear ablations at targeted non-PV sites might enhance treatment outcomes.

KEYWORDS

atrial fibrillation, catheter ablation, pulsed field ablation, re-do procedure, reconnection

1 Introduction

Catheter ablation is often recommended as the primary treatment for patients with symptomatic, recurrent atrial fibrillation (AF) that has not responded to drug therapy (1). Achieving effective and lasting pulmonary vein isolation (PVI) remains the cornerstone of AF ablation (2, 3).

Pulsed field ablation (PFA) represents an innovative technology designed for PVI, offering the distinct advantage of selective electroporation (4).

Despite these advances, there is currently no established consensus or strategy concerning redo procedures following initial single-shot PVI using PFA. In this report, we discuss a case involving a patient with recurrent AF who underwent radiofrequency catheter ablation after initially receiving PVI with PFA.

2 Case report

A 73-year-old female patient, presenting with recurrent episodes of palpitations, was diagnosed with paroxysmal AF one month prior to her admission to the hospital. She has no history of other cardiovascular conditions. She underwent an initial catheter ablation procedure using PFA technology. PVI was achieved with a lassoshaped PFA catheter (Shineyo Medical). The position and attachment of the catheter are determined based on pulmonary venography. The generator outputs ranged between 1,000 and 1,500 V per application. Each vein was treated with (5) applications following the instructions of catheter. Verification of entrance and exit blockages was carried out using the PFA catheter in its expanded form at the ostia of the pulmonary veins. Repeated atrial electrical stimulation cannot induce rapid atrial tachycardia. Postprocedurally, the patient was prescribed a daily regimen of rivaroxaban at a dose of 15 mg and amiodarone at a dose of 200 mg.

During the outpatient appointment ten months post-ablation, the 12-lead electrocardiogram displayed a recurrence of atrial fibrillation with a ventricular rate at 145 beats per minute. Re-do procedure was performed under minimal sedation and local anesthesia. 3D electroanatomic mapping system was used for re-do procedure (CARTO3 V6, Biosense Webster). A multipolar mapping catheter (PentaRay, Biosense Webster) was used to evaluate electrical conduction during sinus rhythm. The reconnections of PVs were mainly distributed in the anterior region of the right superior PV, the superior portion of the left superior PV. Special PV potentials were found at the edge of initial ablation line (Figure 1). To achieve complete and durable PVI, an anatomically-based, potential-guided segmental approach and larger circumferential PVI was performed by a standard irrigated ablation catheter (ThermoCool SmartTouch SF catheter, 43°C, 45W, NAVI-STAR; 4-mm-tip; Biosense Webster). After completing PVI, AF was still inducible by atrial burst pacing. Therefore, we performed linear ablations of the posterior wall, i.e., roof and bottom empirically. During the linear ablation, the tachycardia was terminated. Considering that the patient was undergoing a second procedure, the superior vena cava is a common site of focal triggers, so we also performed an ablation. Finally, the atrial tachycardia could not induce with atrial burst pacing. Six months following the repeat procedure, the patient remained free of any recurrence of atrial tachycardia.

3 Discussion

Durable PVI remains the goal of AF ablation strategies. Rates of PVs reconnections following PVI employing either cryoballoon or radiofrequency ablation have been reported to vary widely, ranging from 22 to 38 percent and reaching as high as 62.5 percent in some cases (6).

PFA is an emerging ablation technology that, while promising, still experiences varying degrees of PV reconnection. Studies by Federico et al. and the IMPULSE trial revealed disparate rates of durable isolation using PFA, with 64.2% and 96% respectively (7–9). In the latest study by Rocca et al, the 1-year freedom from any atrial tachyarrhythmia was comparable among patients with

PFA, cryoballoon, and radiofrequency ablation (10). Significant lower PV reconnection rate was observed after PFA (19.1%) during repeat ablation. These studies indicate that PFA can achieve more sustained pulmonary vein isolation rates; however, further exploration of ablation strategies is needed to improve the success rate of PFA ablation.

Federico et al. have demonstrated the prevalent sites of PV reconnections in patients undergoing repeat procedures, as identified by 3D electroanatomic mapping. In their study, 19 out of 53 patients (35.8%) exhibited such reconnections (9). The most frequently observed areas for PV reconnection were found to be the anterior region of the right superior PV, the posterior-inferior segment of the right inferior PV, and the posterior-superior portion of the left superior PV. These findings align with those noted in our case (6, 9). The geometry of the PFA catheter and the applied contact force may also play crucial roles during ablation procedures with PFA (8). The employment of intracardiac echocardiography potentially enhances the safety and effectiveness of ablation procedures. However, reported by Russo et al, PFA can be executed with consistent speed, security, and efficacy. Employing ICE for guidance during PVI did not demonstrate an enhancement in procedural metrics (11).

Re-do strategies after initial single-shot PVI with PFA are still being refined. At present, the approaches to re-do procedures typically involve additional ablation using one of several modalities: cryoballoon, radiofrequency, or a repeat PFA. When it comes to repeat ablations involving either the cryoballoon or PFA methods, challenges may arise due to catheter designs possibly causing inadequate tissue contact in previously treated areas during subsequent interventions. On the other hand, radiofrequency catheter ablation has the potential to be advantageous as a more targeted approach for re-do procedures.

Cardiac electrophysiology experts have assessed various approaches for subsequent interventions following initial cryoballoon and radiofrequency ablation treatments using radiofrequency catheter ablation. These strategies encompass either solely re-isolating the PV in a segmental fashion or implementing an anatomicallydriven PVI alongside targeted, segmental isolation based on electrical potential signals. This tailored approach has been deemed to be both safe and efficacious (12).

The superior vena cava, posterior wall, coronary sinus, vein of Marshall, and the annuli of both the mitral and tricuspid valves are frequently identified as non-pulmonary vein (non-PV) trigger sites. Non-PV triggers tend to be more prevalent in certain populations, such as females, older individuals, patients with obstructive sleep apnea, and those with hypertrophic cardiomyopathy. During repeat ablation procedures, it is crucial to target these areas when a trigger has been pinpointed. Empirical ablation may also be justifiable in particular scenarios to enhance the likelihood of maintaining a rhythm free of atrial arrhythmias (13). Based on our case analysis, we posited that re-isolating PVs-with an expanded approach tailored anatomically and directed by mapping potentials-could prove beneficial. This strategy would include segmental approaches and linear ablations such as isolating the posterior wall, creating lines at the mitral isthmus and cavotricuspid isthmus, and isolating the superior vena cava, all of which should be based on potential map guidance.

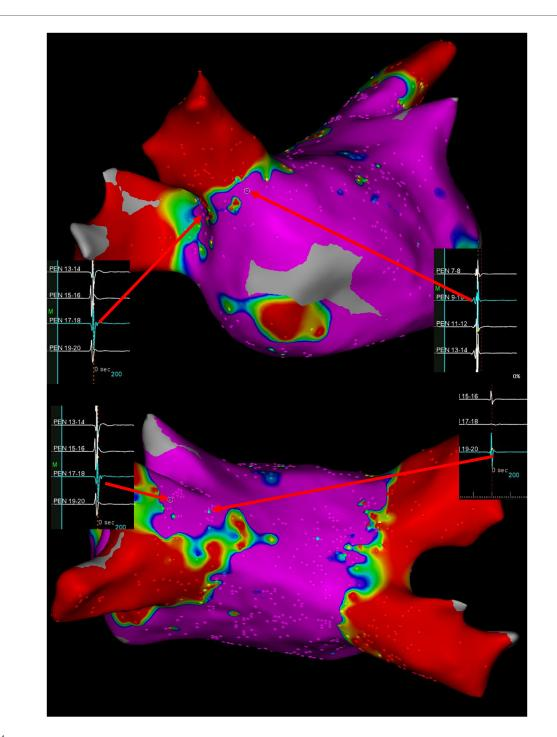

FIGURE 1

Ultra-high-density bipolar voltage maps and visualization of gaps at time of re-do procedure. Arrows depict the potential of pulmonary vein antrum. Color coding magenta is bipolar voltage >0.5 mV and red is bipolar voltage <0.1 mV.

4 Conclusions

While PFA is recognized as a secure and efficient technology, it requires optimal contact to boost the rate of effective isolation. In cases where patients experience recurrent AF following PFA, adopting an expanded PVI strategy paired with supplemental linear ablation may prove to be an effective tactic. However, additional research is required to assess the histological alterations that follow radiofrequency ablation during repeat interventions post-PFA.

Data availability statement

The original contributions presented in the study are included in the article/Supplementary Material, further inquiries can be directed to the corresponding authors.

Ethics statement

Written informed consent was obtained from the individual(s) for the publication of any potentially identifiable images or data included in this article.

Author contributions

XY: Conceptualization, Data curation, Writing – original draft, Writing – review & editing. ML: Conceptualization, Data curation, Writing – original draft, Writing – review & editing. YZ: Writing – original draft, Writing – review & editing. JW: Conceptualization, Data curation, Funding acquisition, Writing – original draft, Writing – review & editing. JZ: Conceptualization, Data curation, Funding acquisition, Writing – original draft, Writing – review & editing.

Funding

The author(s) declare financial support was received for the research, authorship, and/or publication of this article.

References

1. Turagam MK, Musikantow D, Whang W, Koruth JS, Miller MA, Langan MN, et al. Assessment of catheter ablation or antiarrhythmic drugs for first-line therapy of atrial fibrillation: a meta-analysis of randomized clinical trials. *JAMA Cardiol.* (2021) 6:697. doi: 10.1001/jamacardio.2021.0852

2. Haïsaguerre M, Jaïs P, Shah DC, Takahashi A, Hocini M, Quiniou G, et al. Spontaneous initiation of atrial fibrillation by ectopic beats originating in the pulmonary veins. N Engl J Med. (1998) 339:659–66. doi: 10.1056/NEJM199809033391003

3. Charitakis E, Metelli S, Karlsson LO, Antoniadis AP, Rizas KD, Liuba I, et al. Comparing efficacy and safety in catheter ablation strategies for atrial fibrillation: a network meta-analysis. *BMC Med.* (2022) 20:193. doi: 10.1186/s12916-022-02385-2

4. Ekanem E, Reddy VY, Schmidt B, Reichlin T, Neven K, Metzner A, et al. Multinational survey on the methods, efficacy, and safety on the post-approval clinical use of pulsed field ablation (MANIFEST-PF). *Europace*. (2022) 24:1256–66. doi: 10.1093/ europace/euac050

5. Kuck KH, Albenque JP, Chun KJ, Fürnkranz A, Busch M, Elvan A, et al. Repeat ablation for atrial fibrillation recurrence post cryoballoon or radiofrequency ablation in the FIRE AND ICE trial. *Circ Arrhythm Electrophysiol.* (2019) 12:e007247. doi: 10.1161/CIRCEP.119.007247

6. Manolis AS, Manolis AA. Pulmonary vein reconnection following cryo-ablation: mind the 'gap' in the carinae and the left atrial appendage ridge. *Indian Pacing Electrophysiol J.* (2019) 19:125–8. doi: 10.1016/j.ipej.2019.07.001

7. Reddy VY, Anic A, Koruth J, Petru J, Funasako M, Minami K, et al. Pulsed field ablation in patients with persistent atrial fibrillation. *J Am Coll Cardiol.* (2020) 76:1068–80. doi: 10.1016/j.jacc.2020.07.007

This work was supported by Natural Science Foundation of China (81970282, 82270331) and by Qingdao Key Clinical Specialty Elite Discipline (QDZDZK-2022008). The funding sources had no roles in the design and conduct of the study; collection, management, analysis, and interpretation of the data; preparation, review, or approval of the manuscript; and decision to submit the manuscript for publication.

Conflict of interest

The authors declare that the research was conducted in the absence of any commercial or financial relationships that could be construed as a potential conflict of interest.

Publisher's note

All claims expressed in this article are solely those of the authors and do not necessarily represent those of their affiliated organizations, or those of the publisher, the editors and the reviewers. Any product that may be evaluated in this article, or claim that may be made by its manufacturer, is not guaranteed or endorsed by the publisher.

8. Reddy VY, Dukkipati SR, Neuzil P, Anic A, Petru J, Funasako M, et al. Pulsed field ablation of paroxysmal atrial fibrillation: 1-year outcomes of IMPULSE, PEFCAT, and PEFCAT II. *JACC Clin Electrophysiol.* (2021) 7:614–27. doi: 10.1016/j.jacep.2021.02.014

9. Magni FT, Scherr D, Manninger M, Sohns C, Sommer P, Hovakimyan T, et al. Electrophysiological findings during re-do procedures after single-shot pulmonary vein isolation for atrial fibrillation with pulsed field ablation. *J Interv Card Electrophysiol.* (2023) 66:1729–37. doi: 10.1007/s10840-023-01559-z

10. Della Rocca DG, Marcon L, Magnocavallo M, Mene R, Pannone L, Mohanty S, et al. Pulsed electric field, cryoballoon, and radiofrequency for paroxysmal atrial fibrillation ablation: a propensity score-matched comparison. *Europace*. (2024) 26:1–10. doi: 10.1093/europace/euae016 [Epub ahead of print].

11. Dello Russo A, Tondo C, Schillaci V, Casella M, Iacopino S, Bianchi S, et al. Intracardiac echocardiography-guided pulsed-field ablation for successful ablation of atrial fibrillation: a propensity-matched analysis from a large nationwide multicenter experience. *J Interv Card Electrophysiol.* (2023). doi: 10.1007/s10840-023-01699-2

12. Kettering K, Weig HJ, Busch M, Schneider KM, Eick C, Weretka S, et al. Catheter ablation of persistent atrial fibrillation: anatomically based circumferential pulmonary vein ablation in combination with a potential-guided segmental approach to achieve complete pulmonary vein isolation. *J Interv Card Electrophysiol.* (2011) 30:63–72. doi: 10.1007/s10840-010-9533-1

13. Briceño DF, Patel K, Romero J, Alviz I, Tarantino N, Della Rocca DG, et al. Beyond pulmonary vein isolation in nonparoxysmal atrial fibrillation: posterior wall, vein of marshall, coronary Sinus, superior vena Cava, and left atrial appendage. *Card Electrophysiol Clin.* (2020) 12:219–31. doi: 10.1016/j.ccep.2020.01.002