Check for updates

#### **OPEN ACCESS**

EDITED BY Paul C. Tang, University of Michigan, United States

REVIEWED BY Alina Nicoara, Duke University, United States Luise Holzhauser, University of Pennsylvania, United States

\*CORRESPONDENCE Aleem Siddique ⊠ aleem.siddique@unmc.edu

RECEIVED 05 November 2022 ACCEPTED 24 April 2023 PUBLISHED 26 May 2023

#### CITATION

Mitra A and Siddique A (2023) Tricuspid regurgitation in the setting of LVAD support. Front. Cardiovasc. Med. 10:1090150. doi: 10.3389/fcvm.2023.1090150

#### COPYRIGHT

© 2023 Mitra and Siddique. This is an openaccess article distributed under the terms of the Creative Commons Attribution License (CC BY). The use, distribution or reproduction in other forums is permitted, provided the original author(s) and the copyright owner(s) are credited and that the original publication in this journal is cited, in accordance with accepted academic practice. No use, distribution or reproduction is permitted which does not comply with these terms.

# Tricuspid regurgitation in the setting of LVAD support

#### Ananya Mitra<sup>1</sup> and Aleem Siddique<sup>2\*</sup>

<sup>1</sup>College of Medicine, University of Nebraska Medical Center, Omaha, NE, United States, <sup>2</sup>Division of Cardiothoracic Surgery, Department of Surgery, University of Nebraska Medical Center, Omaha, NE, United States

Tricuspid valve regurgitation (TR) is a common complication of end-stage heart failure. Increased pulmonary venous pressures caused by left ventricular (LV) dysfunction can result in a progressive dilation of the right ventricle and tricuspid valve annulus, resulting in functional TR. Here, we review what is known about TR in the setting of severe LV dysfunction necessitating long-term mechanical support with left ventricular assist devices (LVADs), including the occurrence of significant TR, its pathophysiology, and natural history. We examine the impact of uncorrected TR on LVAD outcomes and the impact of tricuspid valve interventions at the time of LVAD placement, revealing that TR frequently improves after LVAD placement with or without concomitant tricuspid valve intervention such that the benefit of concomitant intervention remains controversial. We summarize the current evidence on which to base medical decisions and provide recommendations for future directions of study to address outstanding questions in the field.

#### KEYWORDS

left ventricular assist device (LVAD), tricuspid regurgitation, heart failure, right ventricular (RV) failure, prognosis, management, tricuspid valve procedures

# 1. Introduction

Heart failure with reduced ejection fraction (HFrEF) is a complex syndrome where cardiac output is unable to meet metabolic demands and accommodate venous return; the only curative treatment is cardiac transplantation (1). The relative paucity of organs for transplantation has led to the adoption of left ventricular assist devices (LVADs) to durably support circulation in select individuals. LVADs have proven superior to optimal medical therapy in trials and registry data (2–4). Current best data suggest a 1-year survival rate of more than 80% with LVAD therapy (5).

Functional tricuspid regurgitation (TR) is present to some degree in 88% of patients with HFrEF (6). In patients with significant left ventricular (LV) dysfunction warranting isolated LVAD support, the prevalence rate of severe TR is 11.7% (5). TR is associated with worse outcomes in patients undergoing LVAD implantation—the duration of postoperative inotropic support, hospital stay, and temporary right ventricular assist device (RVAD) requirement are all increased in patients with significant preimplant TR (7). Furthermore, there is a concern over decreased survival rates (7).

An understanding of the pathophysiology, clinical significance, and best management of TR in the setting of LVAD support is necessary, given the prevalence and impact of TR in this population, and this is the focus of this review.

# 2. Pathophysiology of functional tricuspid regurgitation

There is a close relationship between TR and left and right ventricular (RV) dysfunction. In patients under consideration for LVAD therapy, the underlying cardiomyopathy results in severe LV dysfunction. Chronic volume and pressure overload of the left heart leads to cardiac remodeling with ventricular dilation and hypertrophy.

The increased left-sided pressure results in WHO group 2 pulmonary hypertension (PH) and transmission of the hydrostatic pressure to the RV via the pulmonary vasculature. Functional TR is thus strongly linked to the severity of PH (8). The increased afterload causes RV geometric changes (9). In addition, the underlying cardiomyopathy may affect the RV muscle directly, causing RV dysfunction and RV pressure/volume overload.

Geometric changes include enlargement of the RV apically, lengthening of the ventricle, annular dilation of the tricuspid valve (TV), and papillary muscle displacement, leading directly to tricuspid regurgitation (10, 11). Annular dilation and annular area have been linked to the severity of TR (8, 12). Frequently, these patients also suffer from chronic atrial fibrillation, which contributes to dilation of the right atrium (RA) and tricuspid annulus (13). The geometric changes in the RV pull the papillary muscles outward, restricting or tethering/tenting the leaflets of the TV (11, 13, 14). Although TV leaflet tethering is most strongly associated with RV size and geometry, LV function is an independent and weaker contributor (15). This contribution of LV dysfunction may be explained by a displacement of the septal RV papillary muscle and apical displacement of the anterior papillary muscle seen with LV dilation (8, 12, 16). Tethering of the TV leaflets is sufficient to induce regurgitation in patients even in the absence of significant annular dilation (15). Both annular dilation alone and isolated papillary muscle displacement have been confirmed to cause TR in a porcine *in vitro* model (17).

A positive feedback loop compounds the issue with an increase in volume, worsening geometric changes, and progression of the TR unless the loop is successfully interrupted (**Figure 1**) (18). Chronic TR results in irreversible cardiac remodeling (19).

# 3. Natural history and impact of uncorrected TR in LVAD placement

RV function is known to be critical to successful LVAD placement (20). As the pathophysiology of TR affects RV function, there are concerns around the clinical impact of significant TR in patients requiring LVAD placement. A review of 2,527 patients in the INTERMACS registry associated the presence of moderate and severe TR pre-LVAD implantation with worse long-term survival (21). Indeed, long-term survival is worse in patients with both preimplant RV dysfunction and preimplant significant TR, suggesting a synergistic detrimental effect (22).

It has been hypothesized that an acute increase in venous return and RV stroke volume from the LVAD can lead to worsening RVF and TR. Conversely, LVAD placement has the potential to interrupt the cycle of volume and pressure overload and improve TR through direct LV unloading.

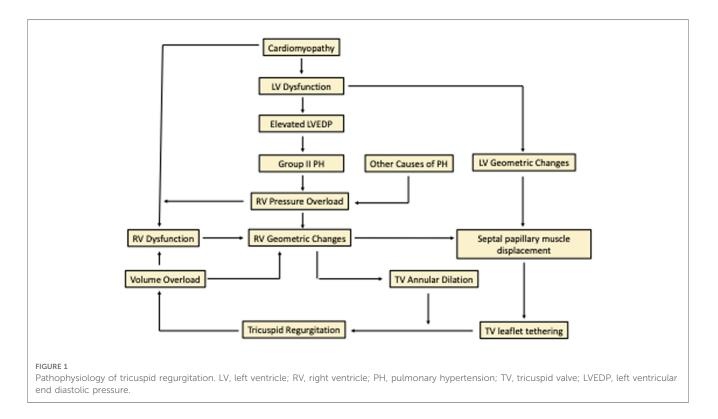

In examining the effect of LVAD placement in offloading the LV, significant reverse cardiac remodeling was noted within 40 days of implant in hearts explanted at the time of transplant (23). Multiple studies have demonstrated improvements after LVAD placement in pulmonary artery pressures, pulmonary vascular resistance (PVR), pulmonary capillary wedge pressures, and in RV and TV function (22, 24-30). TR improvement after LVAD placement was seen more in patients with a higher PVR, which is likely, as such patients gain from LVAD placement through a substantial decline in PVR (29). Significant echocardiographic improvement in moderate to severe TR occurs in 55%-81% of patients (22, 25, 28, 29). These findings are noted early in the postoperative period, and TR continues to improve over a longer-term follow-up (22, 30). However, not all patients with significant TR show improvement in TV function, and a proportion of patients experience a worsening of TR after LVAD implantation (27, 31).

# 3.1. Effect of preoperative TR on early and late RV function

A study of first-generation LVADs showed that 75% of patients with Grade III or IV TR developed early RVF post-LVAD placement compared with only 12% of patients with grade I or II TR (32). With the continuous flow HeartMate II LVAD, severe preoperative TR was identified as one of several independent predictors for early biventricular support (30). In a randomized trial of LVAD placement with a similar incidence of moderate to severe preoperative TR in both arms (approximately onequarter), RVF requiring RVAD placement was low and did not vary between the axial flow HeartMate II and the centrifugal flow HeartMate 3 devices (33). In comparison, when looking exclusively at patients with moderate to severe TR undergoing mostly HeartMate 3 placement without TV surgery, the incidence of severe RVF was higher-inotropic support for more than 14 days was needed in 37.5% of patients, and 14.3% of patients required RVAD support (34). Preimplant TR, in combination with elevated RA pressure and end-organ dysfunction, was associated with an increase in early mortality after continuous flow LVAD placement in a large study of the EUROMACS registry (22). These data underline the early hazards related to significant TR.

Late RVF, occurring in 12% of LVAD recipients, is noted to be a frequent cause of death beyond the first year of implant and linked to worse long-term survival (35–37). Preimplantation significant TR was identified as the strongest independent predictor for late RVF; up to 81.2% of patients with late RVF had preimplant moderate or severe TR (38).

# 3.2. Persistent/residual TR after LVAD placement

Critically, patients with residual TR have been identified to have increased long-term mortality, and the persistence of

significant TR after LVAD placement is associated with a decline in RV function (22, 29, 31). Table 1 summarizes studies examining the late effects of TR after LVAD placement.

Several authors have attempted to identify factors that might predict persistent TR after LVAD placement. In one study, residual TR was associated with preoperative TV annulus diameter but not with leaflet tethering (31). Patients with atrial fibrillation are less likely to see an improvement in TR post-LVAD placement, probably because the etiology of their TR includes RA dilation from atrial fibrillation and is less positively impacted by LVAD implantation (29). Atrial fibrillation has also been weakly associated with a progression of TR after LVAD placement (39).

# 4. Impact of concomitant TV surgery at LVAD implant

While significant TR is frequently identified in patients undergoing LVAD placement, the decision to opt for concomitant tricuspid valve intervention (TVI) is controversial. Intervention at the time of LVAD placement could consist of tricuspid valve repair (TVr) or replacement. In practice, repair with an annuloplasty ring has been the dominant mode of TVI (40). Performance of a TVI increases cardiopulmonary bypass (CPB) time and may require cardiac arrest; both of which have the potential to increase operative risk and RVF (26, 41).

Initial experience in a cohort with older-generation LVADs showed a reduction in inotrope use, renal dysfunction, and length of hospital stay in patients of the TVI group as well as a non-significant reduction in the use of RVADs (42). A more recent study of continuous flow LVADs comparing concomitant TVI with isolated LVAD placement in patients with severe TR found a decrease in 30-day readmissions with TVI (43). However, there was no difference in RVF, survival, or TR recurrence.

Two small series identified no substantial difference in outcomes for patients undergoing TVI with LVAD placement and those receiving LVAD implants without TVI, but the groups without TVI did not have significant TR, rendering the comparison difficult (44, 45). Others, including a meta-analysis, found no outcome benefit to TVI, including in clinical measures of RVF or survival (21, 41, 46). A recent propensity-matched cohort of the EUROMACS registry identified patients undergoing TVI to have an intensive care unit (ICU) stay lengthened by 4 days with no benefit in clinical outcomes (26). In this cohort, moderate to severe TR was less prevalent in patients with TVI immediately after surgery but became comparable with time.

A large single-center series with a mix of continuous flow LVADs revealed an improvement in TR with TVI at the expense of increased bleeding and transfusion and no improvement in clinical outcomes (47).

Of concern, TVI was associated with increases in operative time, length of inotropic support, ventilatory support, and ICU stay as well as morbidities such as bleeding, transfusion, RVF, and renal failure in three small single-center series (48–50). In a

Author, date, journal	Study groups	Outcomes	Key results	Limitations
Nakanishi et al. (2018). American Journal of Cardiology (33)	A total of 274 patients who underwent continuous-flow LVAD placement between 2007 and 2016.	TV annulus and RVF	Greater TV annulus diameter was associated with late RVF with a hazard ratio of 1.221 and diameter measurements of 43.9 vs. 38.2 mm. p < 0.001	Retrospective single-center study.
Nakanishi et al. (2018). Journal of American Heart Association (31)	A total of 127 patients who underwent isolated LVAD placement between 2007 and 2016.	TV annulus and residual TR after LVAD placement	Greater preoperative TV annulus was associated with increased residual TR. $p = 0.017$	Retrospective single-center study.
		Clinical impact of persistent TR	Residual TR was significantly associated with mortality with a hazard ratio of 5.01. $p < 0.001$	
Gonzalez-Fernandez et al. (2019). American Journal of Cardiology (36)	A total of 156 patients who underwent LVAD placement between 2009 and 2018.	Late RVF	A small percentage (10.3) of patients developed late RVF.	Retrospective single-center study.
		Preoperative TR and late RVF	Moderate to severe TR was an independent predictor of late RVF. Hazard ratio 5.50 p = 0.02	
Veen et al. (2021). European Journal of Cardio-Thoracic Surgery (22)	A total of 2,496 patients who underwent LVAD placement between 2005 and 2018 (EUROMACS registry).	Preoperative TR and 30-day mortality	No significant difference in 30-day morality was seen between mild vs. moderate/severe TR. 10.8% vs. $10.9%$ . p = 0.99	Registry data. Mix of LVADs implanted, limited the ability to determine the impact of a specific device.
		Preoperative TR, RV dysfunction, and long- term survival	The long-term survival rate was lower in patients with moderate/severe TR and RV dysfunction compared with those with good RV function and mild/no TR. 54% vs. 68%	
		Effect of LVAD placement on TR	Moderate/severe TR decreased to mild/none post-LVAD placement in ~65% patients.	
		Clinical impact of persistent TR	Persistent TR post-LVAD placement was associated with increased mortality with a hazard ratio of 1.16. p = 0.001	
Zadok et al. (2022). Adult Circulatory Support (29)	A total of 121 patients who underwent LVAD placement between 2009 and 2018.	Effect of LVAD placement on TR	A total of 55% of patients with moderate to severe TR had insignificant TR by 1-year follow- up.	Retrospective single-center study. Some echocardiographic data were missing during the follow- up.
		Clinical impact of persistent TR	Those with persistent TR post-LVAD showed a worsening of RV function, decline in RV work index, and higher loop diuretic use but no significant difference in long-term survival.	

TABLE 1 Summary of studies examining long-term results with significant preoperative TR that is not corrected at LVAD placement.

LVAD, left ventricular assist device; RVF, right ventricular failure; TR, tricuspid regurgitation; RV, right ventricle; TV, tricuspid valve.

larger study of patients with moderate to severe TR from the STS database, LVAD placement with concomitant TVI, in comparison with LVAD alone, did not affect RVAD use or death but did increase the risk for renal failure, transfusion, reoperation, ventilator, ICU, and hospital length of stay. Similarly, an analysis of the INTERMACS database associated TVI with increased bleeding, arrhythmia, stroke, and mortality (51).

Methodological concerns in these studies include their retrospective nature, unequal comparator groups particularly with respect to TR severity, and the possibility of selection bias. The TVVAD study randomized patients at a single center with moderate or severe TR to LVAD alone or with concomitant TVI and utilized a primary endpoint of RVF. This study predominantly utilized the current generation of continuous flow LVAD (HeartMate 3, Abbott). Early published results demonstrate an improvement in TR with no substantive clinical benefit, including in the primary endpoint, survival, or adverse events (34). The parameter of quality of life measured by using the Kansas City Cardiomyopathy Questionnaire was also similar between the two groups.

Long-term failure of TVr is an additional concern. In 156 patients with continuous flow LVADs, 37.8% were identified as having a failed TVr defined as moderate or severe TR on any postoperative echocardiographic follow-up (52). Postintervention significant TR (recurrent TR) has been associated with RVF and worse heart failure-free outcomes (46, 52).

Taken together, the data do not currently support TVI at the time of LVAD placement for patients with significant TR. Clinical benefit has not been conclusively demonstrated, and risks such as bleeding, organ dysfunction, and prolongation of various indices of hospital care have been identified and are likely a sequela of prolonging CPB.

Why is TV surgery not helpful for this patient population despite the association of preoperative TR with worse post-LVAD clinical outcomes? There are several hypotheses, and the following are some of them: (1) TR improves in the majority of patients with LVAD therapy such that TVI for all would "overtreat"; (2) TR persists in some patients despite TVI raising the possibility that a different surgical strategy might be more effective in the long-term treatment of TR; (3) TR develops *de novo* in some patients who do not have significant TR at LVAD implant, thus making it hard to draw meaningful comparisons with a control "no pre-operative TR" group; (4) TR is a marker of ventricular dysfunction, does not directly affect clinical outcomes, and thus, interventions aimed at TR do not improve outcomes; and (5) TV surgery involves operative time and risk that negate the benefit.

# 5. *De novo* significant tricuspid regurgitation after LVAD placement

During the follow-up of LVAD recipients, incidence rates range from 6% to 20% of the development of significant TR in patients with none or mild preoperative TR (22, 28, 29, 31). The function of the RV in this subpopulation has not been defined in the available literature and no preoperative clinical/echocardiographic or operative parameters that predict the development of TR after LVAD placement have been identified (28, 29). It is unclear whether this subset of patients with *de novo* TR carries a risk of RVF or worse long-term prognosis compared with patients with insignificant TR or resolved TR after LVAD placement; this is an area for future investigations.

### 6. Future directions

Several outstanding questions related to the natural history and best management of TR in the setting of LVAD therapy remain, which should guide future directions of study (Table 2).

It remains unclear whether TR is a marker for RV dysfunction and a predictor of worse clinical outcomes in LVAD recipients or whether it is a causative agent. Longer-term follow-up of the randomized TVVAD trial will be important to clarify the predictors of worse clinical outcomes, the role of TVI, the

TABLE 2 Future directions for understanding and managing tricuspid regurgitation in the setting of LVAD support.

#### Future directions

Identify patients with preoperative TR at the greatest risk for early RV dysfunction after LVAD placement and direct such patients toward preoperative optimization and biventricular strategies including cardiac transplantation. Identify subsets of patients with significant preoperative TR who might benefit from concomitant TV intervention at LVAD placement. Tailor the TV surgical technique and intervention to the individual TV and RV geometry for achieving best long-term results. Examine the effect of LVAD settings on TR. Examine independently the impact of future LVAD designs on TR. Focus on surveillance and management of patients with TR *after* LVAD placement. Investigate the role of percutaneous TV interventions particularly for patients with TR after LVAD placement.

Identify patient populations at risk of developing *de novo* TR after LVAD placement; understand its natural history and impact.

TR, tricuspid regurgitation; LVAD, left ventricular assist device; TV, tricuspid valve; RV, right ventricle.

durability of TVr, and the clinical impact of persistent or recurrent TR.

It is possible that the particular unloading pattern (axial vs. centrifugal flow) of the LVAD implanted affects TR in a way that has not been well defined. In addition, the setting of the LVAD might be impactful with a higher speed unloading the LV more but also, perhaps, increasing venous return. Most published studies include a heterogenous group of LVADs. Future studies of advancing LVAD technology, or studies that include historical devices, separate based upon the type of LVAD based on the LVAD implanted and also to examine the effect of LVAD setting on TR.

Subgroups of patients with significant TR that might benefit from concomitant TVI should be studied. These could include those with TR pathophysiology least likely to respond to isolated LVAD placement. Potential candidates would be patients (1) with severe TR, as most studies to date combine moderate and severe TR, (2) with a dilated TV annulus, (3) with tethered leaflets, and (4) with preoperative atrial fibrillation, as it contributes to the pathophysiology of TR and is associated with persistent TR after LVAD placement. Similarly, if subgroups with the highest early RVF risk are identified, they might be preferred for heart transplantation over LVAD placement.

The current preferred strategy for TVr with an annuloplasty needs re-evaluation. In a non-LVAD setting of TV repair with annuloplasty, TV tethering was the strongest predictor of residual TR (53). Based on TV pathology, certain patients, such as those with significant TV tethering, may warrant a consideration of complex repairs or valve replacement (53, 54). What is the role of percutaneous TVI with edge-to-edge repair in this population? Benefits might lie in avoiding prolongation of the index operation and shifting the focus on patients with TR after LVAD placement.

Patients with TR after LVAD placement could be classified as persistent, recurrent after TVI, or *de novo*. They warrant more attention through heightened surveillance and an understanding of the etiology of their TR, natural history, and best management.

### 7. Conclusion

Significant TR is commonly found in patients with severe LV dysfunction under consideration for LVAD placement. Although its pathophysiology is delineated, and it has been linked to worse clinical outcomes, the best management of significant TR at the time of LVAD placement and afterward remains unclear. TR after LVAD placement is of particular concern as it is linked to progressive RV dysfunction and associated morbidity. These patients warrant further study to understand their best management.

### Author contributions

AM and AS outlined the manuscript together. AM wrote the preliminary draft. AS edited and provided additions to the manuscript significantly. Both AM and AS worked on the manuscript revisions, figures, and tables. All authors contributed to the article and approved the submitted version.

# Conflict of interest

The authors declare that the research was conducted in the absence of any commercial or financial relationships that could be construed as a potential conflict of interest.

### References

1. Peura JL, Colvin-Adams M, Francis GS, Grady KL, Hoffman TM, Jessup M, et al. Recommendations for the use of mechanical circulatory support: device strategies and patient selection. *Circulation*. (2012) 126(22):2648–67. doi: 10.1161/CIR. 0b013e3182769a54

2. Rose EA, Gelijns AC, Moskowitz AJ, Heitjan DF, Stevenson LW, Dembitsky W, et al. Long-term use of a left ventricular assist device for end-stage heart failure. *N Engl J Med.* (2001) 345(20):1435–43. doi: 10.1056/NEJMoa012175

3. Slaughter MS, Rogers JG, Milano CA, Russell SD, Conte JV, Feldman D, et al. Advanced heart failure treated with continuous-flow left ventricular assist device. *N Engl J Med.* (2009) 361(23):2241–51. doi: 10.1056/NEJMoa0909938

4. Mehra MR, Cleveland JC, Uriel N, Cowger JA, Hall S, Horstmanshof D, et al. Primary results of long-term outcomes in the MOMENTUM 3 pivotal trial and continued access protocol study phase: a study of 2200 HeartMate 3 left ventricular assist device implants. *Eur J Heart Fail.* (2021) 23(8):1392–400. doi: 10.1002/ejhf.2211

5. Molina EJ, Shah P, Kiernan MS, Cornwell WK, Copeland H, Takeda K, et al. The Society of Thoracic Surgeons INTERMACS 2020 annual report. *Ann Thorac Surg.* (2021) 111(3):778–92. doi: 10.1016/j.athoracsur.2020.12.038

6. Benfari G, Antoine C, Miller WL, Thapa P, Topilsky Y, Rossi A, et al. Excess mortality associated with functional tricuspid regurgitation complicating heart failure with reduced ejection fraction. *Circulation*. (2019) 140(3):196–206. doi: 10. 1161/CIRCULATIONAHA.118.038946

7. Piacentino V 3rd, Williams ML, Depp T, Garcia-Huerta K, Blue L, Lodge AJ, et al. Impact of tricuspid valve regurgitation in patients treated with implantable left ventricular assist devices. *Ann Thoracic Surg.* (2011) 91(5):1342–6. doi: 10.1016/j. athoracsur.2011.01.053

8. Spinner EM, Lerakis S, Higginson J, Pernetz M, Howell S, Veledar E, et al. Correlates of tricuspid regurgitation as determined by 3D echocardiography: pulmonary arterial pressure, ventricle geometry, annular dilatation, and papillary muscle displacement. *Circ Cardiovasc Imaging*. (2012) 5(1):43–50. doi: 10.1161/ CIRCIMAGING.111.965707

9. Koelling T, Aaronson K, Cody R, Bach D, Armstrong W. Prognostic significance of mitral regurgitation and tricuspid regurgitation in patients with left ventricular systolic dysfunction. *American Heart Journal.* (2002) 144(3):524–9. doi: 10.1067/mhj.2002.123575

10. Westaby S. Tricuspid regurgitation in left ventricular assist device patients. Eur J Cardiothorac Surg. (2012) 41(1):217-8. doi: 10.1016/j.ejcts.2011.06.019

11. Sukmawan R, Watanabe N, Ogasawara Y, Yamaura Y, Yamamoto K, Wada N, et al. Geometric changes to tricuspid valve tenting in tricuspid regurgitation secondary to pulmonary hypertension quantified by novel system with transthoracic real-time 3-dimensional echocardiography. *J Am Soc Echocardiogr*. (2007) 20(5):470–7. doi: 10.1016/j.echo.2006.10.001

12. Park YH, Song JM, Lee EY, Kim YJ, Kang DH, Song JK. Geometric and hemodynamic determinants of functional tricuspid regurgitation: a real-time threedimensional echocardiography study. *Int J Cardiol.* (2008) 124(2):160–5. doi: 10.1016/j.ijcard.2006.12.036

13. Dahou A, Levin D, Reisman M, Hahn RT. Anatomy and physiology of the tricuspid valve. *JACC Cardiovasc Imaging.* (2019) 12(3):458–68. doi: 10.1016/j.jcmg. 2018.07.032

14. Topilsky Y, Khanna A, Tourneau TL, Park S, Michelena H, Suri R, et al. Clinical context and mechanism of functional tricuspid regurgitation in patient with and without pulmonary hypertension. *Cardiovascular Imaging*. (2012) 5(3):314–23. doi: 10.1161/CIRCIMAGING.111.967919

15. Fukuda S, Gillinov AM, Song JM, Daimon M, Kongsaerepong V, Thomas JD, et al. Echocardiographic insights into atrial and ventricular mechanisms of functional tricuspid regurgitation. *Am Heart J.* (2006) 152(6):1208–14. doi: 10.1016/j.ahj.2006.07.027

16. Spinner E, Sundareswaran K, Das LP, Thourani V, Oshinski J, Yoganathan A. Altered right ventricular papillary muscle position and orientation in patients with

### Publisher's note

All claims expressed in this article are solely those of the authors and do not necessarily represent those of their affiliated organizations, or those of the publisher, the editors and the reviewers. Any product that may be evaluated in this article, or claim that may be made by its manufacturer, is not guaranteed or endorsed by the publisher.

a dilated left ventricle. J Thorac Cardiovasc Surg. (2011) 141(3):744–9. doi: 10.1016/ j.jtcvs.2010.05.034

17. Spinner E, Shannon P, Buice D, Jimenez JH, Veledar E, del Nido P, et al. In vitro characterization of the mechanisms responsible for functional tricuspid regurgitation. *Circulation*. (2011) 124:920–9. doi: 10.1161/CIRCULATIONAHA.110.003897

18. Ramsdell G, Nelson J, Pislaru S, Ramakrishna H. Tricuspid regurgitation in congestive heart failure: management strategies and analysis of outcomes. J Cardiothorac Vasc Anesth. (2021) 35(4):1205–14. doi: 10.1053/j.jvca.2020.06.022

19. Zoghbi W, Adams D, Bonow R, Enriquez-Sarano M, Foster E, Grayburn P, et al. Recommendations for noninvasive evaluation of native valvular regurgitation: a report from the American Society of Echocardiography developed in collaboration with the Society for Cardiovascular Magnetic Resonance. J Am Soc Echocardiogr. (2017) 30 (4):303–71. doi: 10.1016/j.echo.2017.01.007

20. Marciniak A, Glover K, Sharma R. Cohort profile: prevalence of valvular heart disease in community patients with suspected heart failure in UK. *BMJ Open.* (2017) 7(1):e012240. doi: 10.1136/bmjopen-2016-012240

21. Song H, Gelow J, Mudd J, Hollifield K, Naftel D, Kirklini J. Limited utility of tricuspid valve repair at the time of left ventricular assist device implantation. *Ann Thorac Surg.* (2016) 101(6):2168–74. doi: 10.1016/j.athoracsur.2016.03.040

22. Veen K, Mokhles M, Soliman O, de By TMMH, Mohacsi P, Schoenrath F, et al. Clinical impact and "natural" course of uncorrected tricuspid regurgitation after implantation of a left ventricular assist device: an analysis of the European Registry for Patients with Mechanical Circulatory Support (EUROMACS). *Eur J Cardiothorac Surg.* (2021) 59(1):207–16. doi: 10.1093/ejcts/ezaa294

23. Madigan J, Barbone A, Choudhri A, Morales D, Cai B, Oz M, et al. Time course of reverse remodeling of left ventricle during support with a left ventricular assist device. J Thorac Cardiovasc Surg. (2001) 121(5):902–8. doi: 10.1067/mtc.2001.112632

24. Frazier O, Benedict C, Radovancevic B, Bick R, Springer W, Macris M, et al. Improved left ventricular function after chronic left ventricular unloading. *The Annals of thoracic surgery.* (1996) 62(3):681–2. doi: 10.1016/s0003-4975(96)00437-7

25. Morgan J, Paone G, Nemeh H, Murthy R, Williams C, Tita C, et al. Impact of continuous-flow left ventricular assist device support on right ventricular function. *J Heart Lung Transplant.* (2013) 32(4):398–403. doi: 10.1016/j.healun.2012.12.018

26. Veen KM, Caliskan K, de By TMMH, Mokhles MM, Soliman OI, Mohacsi P, et al. Outcomes after tricuspid valve surgery concomitant with left ventricular assist device implantation in the EUROMACS registry: a propensity score matched analysis. *Eur J Cardiothorac Surg.* (2019) 56(6):1081–89. doi: 10.1093/ejcts/ezz208

27. Lee S, Kamdar F, Madlon-Kay R, Boyle A, Colvin-Adams M, Pritzker M, et al. Effects of the HeartMate II continuous-flow left ventricular assist device on right ventricular function. *J Heart Lung Transplant*. (2010) 29(2):209–15. doi: 10.1016/j. healun.2009.11.599

28. Mulzer J, Mueller M, Knierim J, Lanmueller P, Potapov E. Myocardial function recovery interventional assessment and surgical pump removal. *Ann Cardiothorac Surg.* (2021) 10(3):402–4. doi: 10.21037/acs-2020-cfmcs-12

29. Zadok O, Ben-Avraham B, Barac Y, Hammer Y, Rubachevski V, Shaul A, et al. Natural history and prognosis of patients with unrepaired tricuspid regurgitation undergoing implantation of left ventricular assist device. *ASAIO J.* (2022) 68 (4):508–15. doi: 10.1097/MAT.00000000001521

30. Alturi P, Fairman A, MacArthur JW, Goldstone AB, Cohen JE, Howard JL, et al. Continuous flow left ventricular assist device implant significantly improves pulmonary hypertension, right ventricular contractility, and tricuspid valve competence. J Card Surg. (2013) 28(6):770–5. doi: 10.1111/jocs.12214

31. Nakanishi K, Homma S, Han J, Takayama H, Colombo P, Yuzefpolskaya M, et al. Prevalence, predictors, and prognostic value of residual tricuspid regurgitation in patients with left ventricular assist device. *J Am Heart Assoc.* (2018) 7(13): e008813. doi: 10.1161/JAHA.118.008813

32. Potapov EV, Stepanenko A, Dandel M, Kukucka M, Lehmkuhl HB, Weng Y, et al. Tricuspid incompetence and geometry of the right ventricle as predictors of

right ventricular function after implantation of a left ventricular assist device. J Heart Lung Transplant. (2008) 27(12):1275-81. doi: 10.1016/j.healun.2008.08.012

33. Mehra M, Uriel N, Naka Y, Cleveland J, Yuzefpolskaya M, Salerno C, et al. A fully magnetically levitated left ventricular assist device—final report. *N Engl J Med.* (2019) 380:1618–27. doi: 10.1056/NEJM0a1900486

34. Pla MM, Chiang Y, Nicoara A, Poehlein E, Green CL, Gross R, et al. Surgical treatment of tricuspid valve regurgitation in patients undergoing left ventricular assist device implantation: interim analysis of the TVVAD trial. *J Thorac Cardiovasc Surg.* (2022):S0022-5223(22)01243-0.doi: 10.1016/j.jtcvs.2022.10.054. [Epub ahead of print]

35. Nakanishi K, Homma S, Han J, Takayama H, Colombo P, Yuzefpolskaya M, et al. Useless of tricuspid annular diameter to predict late right sided heart failure in patients with left ventricular assist device. *Am J Cardiol.* (2018) 122(1):115–20. doi: 10.1016/j.amjcard.2018.03.010

36. Takeda K, Takayama H, Colombo P, Yuzefpolskaya M, Fukuhara S, Han J, et al. Incidence and clinical significance of late right heart failure during continuous-flow left ventricular assist device support. *J Heart Lung Transplant.* (2015) 34 (8):1024–32. doi: 10.1016/j.healun.2015.03.011

37. Stulak J, Mehta V, Schirger J, Aaronson K, Joyce L, Daly R, et al. Temporal differences in causes of mortality after left ventricular assist device implantation. *Ann Thorac Surg.* (2015) 99(6):1969–74. doi: 10.1016/j.athoracsur.2015.01.036

38. Gonzalez-Fernandez O, Bouzas-Crus N, Ferrera C, Woods A, Robinson-Smith N, Tovey S, et al. Effect of preoperative tricuspid and/or mitral regurgitation on development of late right-sided heart failure after insertion of HeartWare left ventricular assist device. *Am J Cardiol.* (2020) 125(2):236–43. doi: 10.1016/j. amjcard.2019.10.005

39. Anwer L, Tchantchaleishvili V, Poddi S, Daly R, Joyce L, Kushwaha S, et al. Atrial fibrillation should guide prophylactic tricuspid procedures during left ventricular assist device implantation. *Am Soc Artif Intern Organs.* (2018) 64 (5):586–93. doi: 10.1097/MAT.00000000000098

40. Robertson J, Grau-Sepulveda M, Okada S, O'Brien S, Brennan M, Shah A, et al. Concomitant tricuspid valve surgery during implantation of continuous-flow left ventricular assist devices: a Society of Thoracic Surgeons database analysis. *J Heart Lung Transplant.* (2014) 33(6):609–17. doi: 10.1016/j.healun.2014.01.861

41. Dunlay S, Deo S, Park S. Impact of tricuspid valve surgery at the time of left ventricular assist device insertion on postoperative outcomes. *Am Soc Artif Intern Organs.* (2015) 61(1):15–20. doi: 10.1097/MAT.00000000000145

42. Piacentino V, Troupes CD, Ganapathi AM, Blue LJ, Mackensen GB, Swaminathan M, et al. Clinical impact of concomitant tricuspid valve procedures during left ventricular assist device implantation. *Ann Thorac Surg.* (2011) 92 (4):1414–8. doi: 10.1016/j.athoracsur.2011.05.084

43. Critsinelis A, Kurihara C, Kawabori M, Sugiura T, Loor G, Frazier OH, et al. Outcomes in patients who underwent a concomitant tricuspid valve procedure

during left ventricular assist device implantation. J Card Surg. (2019) 34 (12):1458–64. doi: 10.1111/jocs.14304

44. Pal JD, Klodell CT, John R, Pagani FD, Rogers JG, Farrar DJ, et al. Low operative mortality with implantation of continuous-flow ventricular assist device and impact of concurrent cardiac procedures. *Circulation*. (2009) 120(11 Suppl):S215–9. doi: 10. 1161/CIRCULATIONAHA.108.844274

45. Krishan K, Nair A, Pinney S, Adams DH, Anyanwu AC. Liberal use of tricuspidvalve annuloplasty during left-ventricular assist device implantation. *Eur J Cardiothorac Surg.* (2012) 41(1):213–7. doi: 10.1016/j.ejcts.2011.05.047

46. Fujino T, Imamura T, Nitta D, Kim G, Smith B, Kalantari S, et al. Effect of concomitant tricuspid valve surgery with left ventricular assist device implantation. *Ann Thorac Surg.* (2020) 110(3):918–24. doi: 10.1016/j.athoracsur.2019.12.047

47. Han J, Takeda K, Takayama H, Kurlansky PA, Mauro CM, Colombo PC, et al. Durability and clinical impact of tricuspid valve procedures in patients receiving a continuous-flow left ventricular assist device. *J Thorac Cardiovasc Surg.* (2016) 151 (2):520–7. doi: 10.1016/j.jtcvs.2015.09.082

48. Zhigalov K, Szczechowicz M, Mashhour A, Kadyraliev BK, Mkalaluh S, Easo J, et al. Left ventricular assist device implantation with concomitant tricuspid valve repair: is there really a benefit? *J Thorac Dis.* (2019) 11(Suppl 6):S902–12. doi: 10. 21037/jtd.2018.11.116

49. Oezpeker C, Zittermann A, Paluszkiewicz L, Piran M, Puehler T, Sayin AO, et al. Tricuspid valve repair in patients with left-ventricular assist device implants and tricuspid valve regurgitation: propensity score-adjusted analysis of clinical outcome. *Interact Cardiovasc Thorac Surg.* (2015) 21(6):741-7. doi: 10.1093/icvts/ivv260

50. Saeed D, Kidambi T, Shalli S, Lee R, Cotts W, McGee E. Tricuspid valve repair with left ventricular assist device implantation: is it warranted? *J Heart Lung Transplant.* (2011) 30(5):530–5. doi: 10.1016/j.healun.2010.12.002

51. Mullan C, Caraballo C, Ravindra NG, Miller PE, Mori M, McCullough M, et al. Clinical impact of concomitant tricuspid valve procedures during left ventricular assist device implantation. *J Heart Lung Transplant.* (2020) 39(9):926–33. doi: 10.1016/j. healun.2020.05.007

52. Barac Y, Nicoara A, Bishawi M, Schroder J, Daneshmand M, Hashmi N, et al. Durability and efficacy of tricuspid valve repair in patients undergoing left ventricular assist device implantation. *JACC Heart Fail.* (2020) 8(2):141–50. doi: 10. 1016/j.jchf.2019.08.016

53. Fukuda S, Song JM, Gillinov M, McCarthy PM, Daimon M, Kongsaerepong V, et al. Tricuspid valve tethering predicts residual tricuspid regurgitation after tricuspid annuloplasty. *Circulation.* (2005) 111(8):975–9. doi: 10.1161/01.CIR.0000156449. 49998.51

54. Raja S, Gilles D. Basis for intervention on functional tricuspid regurgitation. *Semin Thorac Cardiovasc Surg.* (2010) 22(1):79-83. doi: 10. 1053/j.semtcvs.2010.05.005