#### Check for updates

#### **OPEN ACCESS**

EDITED BY Anat Galor, University of Miami, United States

REVIEWED BY Mee Kum Kim, Seoul National University, Republic of Korea Pramila Singh, Charles River Laboratories, France Naoyuki Tanimoto, University of Kiel, Germany

\*CORRESPONDENCE Victor L. Perez, ⊠ victor.perez.quinones@duke.edu

RECEIVED 12 October 2022 ACCEPTED 14 July 2023 PUBLISHED 21 July 2023

#### CITATION

Ruiz-Lozano RE, Azar NS, Mousa HM, Quiroga-Garza ME, Komai S, Wheelock-Gutierrez L, Cartes C and Perez VL (2023), Ocular surface disease: a known yet overlooked side effect of topical glaucoma therapy. *Front. Toxicol.* 5:1067942. doi: 10.3389/ftox.2023.1067942

#### COPYRIGHT

© 2023 Ruiz-Lozano, Azar, Mousa, Quiroga-Garza, Komai, Wheelock-Gutierrez, Cartes and Perez. This is an open-access article distributed under the terms of the Creative Commons Attribution License (CC BY). The use, distribution or reproduction in other forums is permitted, provided the original author(s) and the copyright owner(s) are credited and that the original publication in this journal is cited, in accordance with accepted academic practice. No use, distribution or reproduction is permitted which does not comply with these terms.

# Ocular surface disease: a known yet overlooked side effect of topical glaucoma therapy

Raul E. Ruiz-Lozano<sup>1</sup>, Nadim S. Azar<sup>2</sup>, Hazem M. Mousa<sup>2</sup>, Manuel E. Quiroga-Garza<sup>2</sup>, Seitaro Komai<sup>2</sup>, Lorena Wheelock-Gutierrez<sup>3</sup>, Cristian Cartes<sup>4</sup> and Victor L. Perez<sup>2</sup>\*

<sup>1</sup>Tecnologico de Monterrey, Escuela de Medicina y Ciencias de La Salud, Monterrey, Mexico, <sup>2</sup>Department of Ophthalmology, Foster Center for Ocular Immunology at Duke Eye Center, Duke University School of Medicine, Durham, NC, United States, <sup>3</sup>Asociación Para Evitar La Ceguera en México, I.A.P, Mexico City, Mexico, <sup>4</sup>Unidad Oftalmología, Departamento de Especialidades, Facultad de Medicina, Universidad de La Frontera, Temuco, Chile

Ocular surface disease (OSD), a disorder affecting the lacrimal and meibomian glands and the corneal and conjunctival epithelium, is a well-known complication of topical glaucoma therapy. OSD can present as a new or pre-existing condition that virtually any anti-glaucoma formulation can exacerbate. As such, both glaucoma and OSD frequently coexist. Typical OSD symptoms include ocular discomfort, redness, burning, and dryness, whereas signs include periorbital and eyelid skin pigmentation, conjunctival scarring, and superficial punctate keratitis. Pressure-lowering eyedrops can cause toxic, allergic, and inflammatory reactions on the ocular surface. The latter can result from either preservatives or direct toxicity from the active molecule. Although usually mild, OSD can cause significant symptoms that lead to poor quality of life, decreased compliance to therapy, glaucoma progression, and worse visual outcomes. Given the chronic nature of glaucoma, lack of curative therapy, and subsequent lifelong treatment, addressing OSD is necessary. This manuscript aims to provide an up-to-date overview of OSD's signs, symptoms, and pathogenic mechanisms from glaucoma therapy toxicity.

#### KEYWORDS

alpha-adrenergic agonists, beta blockers, carbonic anhydrase inhibitors, dry eye disease, nitric oxide-donating prostaglandin analogs, ocular surface disease, prostaglandin analogs, rho-kinase inhibitors

# **1** Introduction

Glaucoma is a group of diseases leading to progressive optic neuropathy, characterized by visual field and optic nerve head changes (Aguayo Bonniard et al., 2016). It is the primary cause of irreversible blindness worldwide, with a prevalence ranging from 2.0% in Europeans to 7.3% among individuals of African descent (Sun et al., 2022). Unfortunately, the lack of a cure renders glaucoma therapy lifelong (Aguayo Bonniard et al., 2016). Moreover, disease progression requiring more than one anti-glaucomatous agent occurs in approximately 40% of glaucoma patients. The latter results in chronic exposure and toxicity to the active molecules and associated preservatives (Anwar et al., 2013).

Ocular surface disease (OSD) represents a spectrum of diseases, including conjunctivitis, lid disease, allergic manifestations, superficial punctate keratitis, and dry eye disease (DED)

Drug class	Mechanisms of action	Examples	References	
Increased uv	eoscleral and trabecular meshwork outflow			
PGAs	- Causes relaxation of the ciliary muscle by binding to the FP and EP-1, -2, -3, and -4 receptors causes relaxation of the ciliary muscle	Latanoprost, bimatoprost, unoprostone, travoprost, and tafluprost	Nilsson et al. (2006); Alm and Nilsson. (2009); Agarwal and Agarwal. (2018); Karli et al. (2018)	
	- Degrades the ECM by activating MMPs-1, -2, -3, and -9 in ciliary body smooth muscle cells	-		
Decrease aqu	eous humor production			
Beta blockers	- Antagonize the effects of catecholamines on $\beta$ 2-adrenoreceptors in the ciliary epithelium	Cardioselective: betaxolol	Nyborg and Nielsen. (1995); Kiland et al. (2004 Servat and Bernardino. (2011)	
	- Vasoconstriction of ciliary arteries	<i>Non-selective</i> : timolol, carteolol, levubonolol, and metipranolol	_	
CAIs	- Inhibit carbonic anhydrase isoenzymes present in the ciliary processes	Dorzolamide and brinzolamide	Sugrue et al. (1990); Mincione et al. (2007); Shahidullah et al. (2009)	
	- Inhibition of HCO3 <sup>-</sup> and CO2 interconversion			
Alpha agonists	- Activation of α1- and α2-adrenoreceptors inhibits adenylate cyclase, causing a decrease in cAMP.	Apraclonidine and brimonidine	Bausher and Horio, (1995); Servat and Bernardino, (2011)	
Increased tra	becular meshwork outflow			
Cholinergics	- Acts on iris muscles' muscarinic receptors, causing pupillary and ciliary muscle contraction, decreasing resistance to aqueous humor outflow	Pilocarpine, bethanecol, and carbachol	Kam and Sullivan, (2011); Zhang et al. (2017)	
Mixed mecha	inisms			
ROCK inhibitors	- Inhibits ROCK and NE transporters in the trabecular pathway, which reduces aqueous humor production, increases trabecular outflow, and decreases EVP.	Netarsudil, fasudil, and ripasudil	Serle et al. (2018); Batra et al. (2021)	
NO- donating PGA	- LBN is metabolized into butanediol mononitrate, a NO- donating moiety, and latanoprost acid (increases uveoscleral outflow)	Latanoprostene bunod	Lo et al. (2022)	
	- NO increases TM outflow via TM and Schlemm's canal relaxation			

#### TABLE 1 Mechanisms of action of pressure-lowering medications.

PGAs, prostaglandin analogs; FP, F prostanoid; EP, E prostanoid; ECM, extracellular matrix; MMPs, matrix metalloproteinases; CAIs, carbonic anhydrase inhibitors; HCO<sub>3</sub><sup>-</sup>, bicarbonate; CO<sub>2</sub>, carbon dioxide; cAMP, cyclic adenosine monophosphate; ROCK, rho-kinase; NE, norepinephrine; EVP, episcleral venous pressure; NO, nitric oxide; LBN, latanoprostene bunod; TM, trabecular meshwork.

(Fechtner et al., 2010; Saade et al., 2015; Gomes et al., 2017). Both glaucoma and OSD are prevalent in the elderly and frequently coexist in the same patient (Fechtner et al., 2010). Up to 66% of patients with severe OSD have glaucoma (Fechtner et al., 2010), whereas the prevalence of OSD in patients using topical antiglaucoma agents is as high as 59% (Zhang et al., 2019). Patients with prior DED, those exposed to preserved pressure-lowering medications (PLMs), and those requiring  $\geq 1$  agent (Saade et al., 2015), are at an increased risk of experiencing worse OSD symptoms. Furthermore, dry eye symptoms can result in increased patient depression, anxiety, and poor quality of life (QoL), which, in turn, is associated with poor compliance to glaucoma therapy and an increased risk of glaucoma progression (Stringham et al., 2018; Tirpack et al., 2019; Rodriguez-Garcia et al., 2022). Thus, addressing OSD in patients with glaucoma is necessary.

This review discusses the pathogenic mechanisms and diagnosis of ocular surface toxicity induced by anti-glaucoma agents, with emphasis on the newer drugs: the rho-kinase (ROCK) inhibitors and nitric oxide (NO)-donating prostaglandin analogs (PGAs).

## 2 Mechanism of action of pressurelowering medications

The mechanism of action of PLMs can be divided into those decreasing the aqueous humor production and those increasing the trabecular meshwork or uveoscleral outflow. Regarding the latter, PGAs are the first-line PLM for managing ocular hypertension (OHT) and glaucoma. They exert their effects by binding to E prostanoid and F prostanoid receptors, leading to ciliary muscle relaxation and increased aqueous humor outflow through the uveoscleral pathway (Yamagishi-Kimura et al., 2022). PGAs also induce the expression of matrix metalloproteinases (MMPs) that disrupt the extracellular matrix (ECM), leading to increased trabecular meshwork outflow. Hence, PGAs lower intraocular

pressure (IOP) by increasing flow through both pathways (Heo et al., 2020).

Table 1 describes the mechanism of action of each PLM class. However, in the following subsections, we will discuss the mechanism of action of the newer classes of PLMs: the ROCK inhibitors and the NO-donating PGAs.

## 2.1 Rho-kinase (ROCK) inhibitors

Rho-associated coiled-coil-containing protein kinase (ROCK) is the most studied downstream effector of RhoA, a guanosine triphosphate (GTP)-ase member of the Rho subfamily of the Ras protein family. Rho is activated in the GTP-binding state. The process is aided by bioactive receptors like endothelin-1 and transforming growth factor (TGF)- $\beta$ , which activates GTPase activating proteins (GAP) and guanine nucleotide exchange factors (GEFs), leading to Rho activation through GTP-binding (Berrino and Supuran, 2019).

ROCKs exhibit two isoforms (ROCK-I and ROCK-II) expressed in many body organs, with varying extents of the subtype involved in each organ and cell tissue. Within the eye, ROCKs are expressed in the trabecular meshwork. In a calcium-independent manner, ROCKs contract the trabecular meshwork by phosphorylating LIM kinases and myosin light chain (MLC) phosphatase. This creates resistance to aqueous humor outflow in the trabecular meshwork (Berrino and Supuran, 2019; Bhargava et al., 2022). ROCK inhibitors decrease actin fiber density in the trabecular meshwork and increase endothelial cell permeability in Schlemm's canal, ultimately counteracting this outflow resistance (Moura-Coelho et al., 2019).

Netarsudil, a specific ROCK inhibitor, has an amplified impact as it is also a norepinephrine transporter (NET) inhibitor that further decreases aqueous humor production and venous pressure in episcleral vessels (Bhargava et al., 2022).

# 2.2 Nitric oxide (NO)-donating prostaglandin analogs (PGAs)

Under physiologic conditions, NO is expressed by trabecular meshwork cells, Schlemm's canal, and the ciliary body. NO reduces IOP by increasing aqueous humor outflow from the trabecular meshwork by activating the soluble guanylate cyclase (sGC)cyclic guanosine monophosphate (cGMP) pathway and by decreasing aqueous humor production through ion channel modulation. cGMP regulates the action of various downstream effectors, including protein kinase G (PKG), that relaxes vascular smooth muscle (Mao et al., 2020). Via the NO/sGC/cGMP pathway, PKG activates MLC phosphatase, which, in turn, dephosphorylates MLC, leading to the relaxation of trabecular meshwork and Schlemm's canal cells. The hindmost decreases aqueous humor outflow resistance (Gao et al., 2017). In addition, inducible NO synthase can be activated in trabecular meshwork cells when anterior chamber perfusion pressure becomes elevated (Wu and Ma, 2012).

Latanoprostene bunod is a NO-donating prostaglandin F2 $\alpha$  analog recently approved by the FDA (2017) for managing

glaucoma (Krauss et al., 2011). When topically administered, the compound is split into the conventional drug and NO, potentiating the IOP-lowering effect (Krauss et al., 2011; Mao et al., 2020). Thus, NO-donating PGAs offer two mechanisms of action. The NO component promotes outflow through the conventional pathway, and the prostaglandin component facilitates flow through the uveoscleral pathway space (Cavet et al., 2015).

# 3 General mechanisms of ocular surface toxicity caused by pressure-lowering medications

The lacrimal functional unit (LFU) is comprised of the eyelids, meibomian glands (MGs), the main and accessory lacrimal glands, the lacrimal drainage system, the ocular surface (cornea and conjunctiva), and the intertwined innervation (Baudouin et al., 2013). A healthy ocular surface relies on the LFU, which is responsible for the adequate production, distribution, and clearance of the tear film. The latter, in turn, preserves homeostasis of the ocular surface epithelium and protects it from physical damage and exposure (Kawakita, 2018). Dysfunction of one or more components of the LFU 1) hinders the composition of tears, and thus its ability to protect the surface epithelium; 2) disrupts the innate and adaptive immune and inflammatory pathways that protect the ocular surface from external stimuli (i.e., exposure, infection); and 3) stimulate the production of proinflammatory cytokines [i.e., interferon (IFN)-y, interleukin (IL)-1, -6, -8, tumor necrosis factor (TNF)-a, intercellular adhesion molecule (ICAM)-1, among others] by the ocular surface immune and epithelial cells (Roy et al., 2022).

In this regard, PLMs for the management of OHT and glaucoma have been shown to cause damage to the LFU through a myriad of mechanisms, including a decrease in conjunctival goblet cell (GC) density, squamous metaplasia (Baudouin et al., 2008), conjunctival human leukocyte antigen (HLA)-DR overexpression (Baudouin et al., 2008), and disruption of the degrading-remodeling effect between MMPs and tissue inhibitors of metalloproteinases (TIMPs) in the ECM compounds, including collagen fibers (Karli et al., 2018). Moreover, the need for fixed combinations, commonly required by patients exhibiting disease progression and lifelong treatment, as well as the vehicles and preservatives contained in drug formulations [i.e., benzalkonium chloride (BAK)], will result in a significant number of patients experiencing ocular surface damage (Tiedemann et al., 2019; Rodriguez-Garcia et al., 2022). Additionally, an impression cytology study reported significant overexpression of C-C chemokine receptors (CCR)-type 4 and 5 in the conjunctival epithelium of glaucoma subjects chronically treated with PLMs compared with controls (Baudouin et al., 2008). CCR4 is expressed by the Th2 pathway, which is involved in IgEmediated allergic diseases, whereas CCR5 is expressed by the Th1 pathway, which has a role in type IV hypersensitivity reactions and the immune response to infections (Baudouin et al., 2005) (Figure 1). These findings suggest that, aside from the inflammatory and toxic mechanisms, allergy may also play a role in the ocular surface damage experienced by glaucoma patients treated with PLMs. Table 2 and Table 3 present the ocular surface

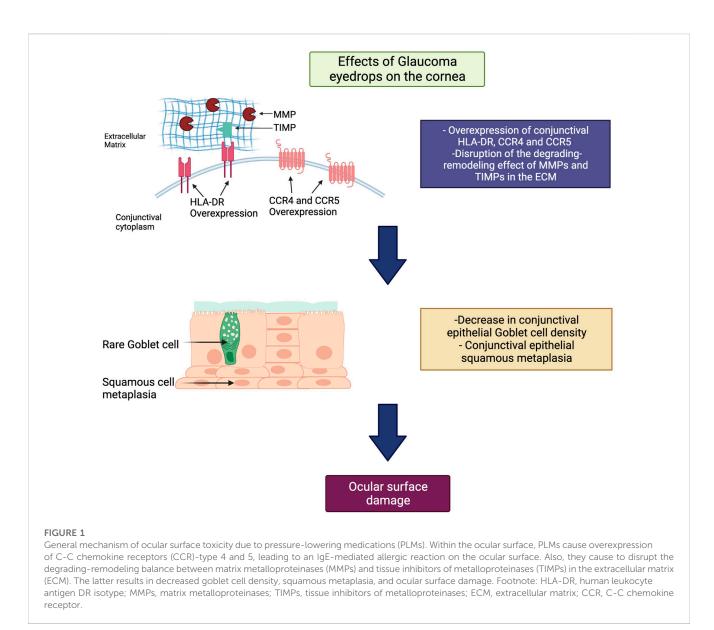

disease manifestations of PLMs preserved with BAK and other additives, respectively (Figure 2).

# 4 Specific ocular surface disease changes caused by pressure-lowering medications

## 4.1 $\beta$ -Adrenergic antagonists ( $\beta$ -blockers)

#### 4.1.1 Contact dermatitis

Periocular contact dermatitis is a frequent adverse effect of topical anti-glaucomatous agents, mainly  $\beta$ -blockers (Horcajada-Reales et al., 2015) (Figure 3A). It may present as erythema with or without eczema and crusting of the eyelids. Koch et al. reported sensitization to a single  $\beta$ -blocker despite previous exposure to other  $\beta$ -blockers in three patients (Koch, 1995). This was also reported by Perez-Rodriguez et al. in a patient sensitized to 0.005% latanoprost

but not to 0.03% bimatoprost (Perez-Rodriguez et al., 2008) and by Geyer et al. in 15 patients with proven allergy to 0.5% apraclonidine but without cross-reactivity to 0.25% clonidine hydrochloride (Geyer et al., 2000). Contrariwise, other authors report positive patch testing for multiple  $\beta$ -blockers, suggesting cross-sensitization (Horcajada-Reales et al., 2015). While some authors suggest crossreactivity between multiple  $\beta$ -blockers might result from a common lateral aliphatic chain acting as an antigenic determinant others hypothesize that positive reactions could be related to multiple sensitizations instead of cross-reactivity. Allergic contact dermatitis in patients naïve to other PLMs from the same or other group has been reported with dorzolamide, brimonidine tartrate, and cholinergic agonists (i.e., pilocarpine) (Grey and Warshaw, 2016).

Interestingly, other studies report the development of a clinically apparent allergic reaction but with negative patch testing. Giordano-Labadie et al. reported the case of a patient who developed negativepatch chronic eczema for timolol, carteolol, and befunolol. The

#### TABLE 2 Human studies reporting ocular surface disease manifestations of BAK-containing pressure-lowering medications.

Drug class (frequency)		Periocular changes	Lacrimal drainage system	Meibomian glands	Conjunctiva	Cornea	References
PGAs Freq	Frequent	Eyelash bristles	Epiphora	MG atrophy	Hyperemia	SPK	Inoue et al. (2012b); Lopilly Park et al. (2012); Sakata et al. (2013); Peace et al (2015); El Hajj Moussa et al. (2018); Sta et al. (2018); Chang et al. (2021); Singl et al. (2022); Di Maria et al. (2023)
		Skin pigmentation		MG dropout	SQ metaplasia	↓CCT	
				↓TF stability	↓GCD	↑DCC	
				↓MAD		Irregular LTE	-
				↓MAA		↑Nerve tortuosity	_
						↓ECD	
	Rare	DUES	Fibrosis	None	DICC	PSK	
		Periocular CD	NLDO				
		Periocular ACD					
Beta	Frequent	Periocular CD	↓Schirmer	MG atrophy	Hyperemia	SPK	Jappe et al. (2006); Hegde et al. (2007);
blockers		Periocular ACD	_	MG dropout	SQ metaplasia	↑DCC	Servat and Bernardino, (2011); Frezzotti et al. (2014); Ortiz-Basso et al. (2018);
				↓TF stability	↓GCD	Irregular LTE	Staso et al. (2018); Kim et al. (2021b); Chang et al. (2021); Singh et al. (2022)
						↓ECD	
	Rare	DI-ectropion	NLDO	None	DICC	PSK	
CAIs	Frequent	Periocular ACD	Epiphora	MG atrophy	Hyperemia	SPK	Delaney et al. (2002); Hong et al. (2006 Hordo et al. (2007). Sorrat and Pornardin
				MG dropout	Allergy		Hegde et al. (2007); Servat and Bernardin (2011); Ortiz-Basso et al. (2019); Chang
				↓TF stability	SQ metaplasia		et al. (2021); Singh et al. (2022)
	Rare	DI-ectropion	NLDO	None	DICC	PSK	_
						Corneal failure	
Alpha agonists	Frequent	Periocular ACD	Epiphora	MG atrophy	Hyperemia	SPK	Servat and Bernardino, (2011); Aydin Kurna et al. (2014); Ortiz-Basso et al. (2018); Duru and Ozsaygili, (2020); Char et al. (2021); Singh et al. (2022)
agomsts				MG dropout	Allergy	-	
				↓TF stability			
	Rare	Periocular CD	NLDO	None	Edema	None	
		DI-ectropion					
Miotics	Frequent	nt Periocular CD	None	MG atrophy	Hyperemia	SPK	Servat and Bernardino, (2011); Grey a Warshaw, (2016); Zhang et al. (2017); Ortiz-Basso et al. (2018); Chang et al. (2021); Singh et al. (2022)
				MG dropout	SQ metaplasia	Haze	
				↓TF stability			
	Rare	Periocular ACD	NLDO	None	DICC	PSK	
ROCK inhibitors	Frequent	Eyelid erythema	Epiphora	None	Hyperemia	SPK	Wisely et al. (2020); Kim et al. (2021a Batra et al. (2021); Meirick et al. (2022
					Hemorrhage	Cornea verticillata	
	Rare	Eyelid wound dehiscence	Transient punctal stenosis	None	None	Reticular bullous epithelial edema	
NO- donating PGAs	Frequent	Skin pigmentation	None	None	Hyperemia	SPK	Kawase et al. (2016); Lo et al. (2022)
PGAS	Rare	None	None	None	None	None	

BAK, benzalkonium chloride; PGAs, prostaglandin analogs; MG, Meibomian gland; TF, tear film; MAD, mean acinar density; MAA, mean acinar area; SQ, squamous; GCD, goblet cell density; SPK, superficial punctate keratitis; CCT, central corneal thickness; DC, dendritic cell density; LTE, limbal transition epithelium; ECD, endothelial cell density; DUES, deepening upper eyelid sulcus; CD, contact dermatitis; ACD, allergic contact dermatitis; NLDO, nasolacrimal duct obstruction; DICC, drug-induced cicatrizing conjunctivitis; PSK, pseudo-dendritic keratitis; DI, drug-induced; CAIs, carbonic anhydrase inhibitors; ROCK, rho kinase; NO, nitric oxide.

Drug class	Findings	Polyquad	Sofzia	Purite	References		
PGAs	Periocular changes	Skin pigmentation	Skin pigmentation	-	Kammer et al. (2010); Mizoue et al. (2014); Lopes et al. (2015); Peace et al. (2015); El Hajj Moussa et al. (2018); Ortiz-Basso et al. (2018); Muz et al. (2021)		
			DUES				
_	LD system	↓Schirmer	Not reported	-			
		↓tear film stability					
	Meibomian	MG dropout	MG dropout	-			
	glands	↓tear film stability	↓tear film stability				
	Conjunctiva	Hyperemia	Hyperemia	-			
		Edema					
	Cornea	Punctate keratitis	Punctate keratitis	-			
		↓Corneal hysteresis	kerauns				
Beta blockers	Periocular changes	Not reported <sup>‡</sup>	-	-	Schnober et al. (2015)		
	LD system	Not reported <sup>‡</sup>	-	-			
	Meibomian glands	Not reported <sup>‡</sup>	-	-			
	Conjunctiva	Hyperemia <sup>‡</sup>	-	-			
	Cornea	Punctate keratitis <sup>‡</sup>	-	-			
Alpha	Periocular changes	-	-	Eyelid edema	Whitson et al. (2006); Duru and Ozsaygili. (2020)		
agonists				Periocular CD			
	LD system	-	-	↓Schirmer			
	Meibomian glands	-	-	Not reported			
_	Conjunctiva	Hyperemia	-	Hyperemia			
		Allergic conjunctivitis		Allergic conjunctivitis			
				↓Goblet cell density			
	Cornea	-	-	Punctate keratitis			
				PSK			

TABLE 3 Human studies reporting ocular surface disease manifestations of non-BAK preserved pressure lowering medications.\*\*

\*Blank cells indicate that there are no available formulations containing of the drug class and the preservative.

<sup>†</sup>There are no available formulations of Polyquad-, Sofzia, and Purite-preserved carbonic anhydrase inhibitors, miotics, rho kinase inhibitors, and nitric-oxide donating PGAs.

\*Polyquad-preserved beta blockers only exist in fixed combinations with prostaglandin analogs (travoprost).

BAK, benzalkonium chloride; PGAs, prostaglandin analogs; DUES, deepening upper eyelid sulcus; LD, lacrimal drainage; MG, Meibomian gland; CD, contact dermatitis; PSK, pseudo-dendritic keratitis.

authors suggested cross-reactivity occurred after drugs were metabolized to a common aldehyde rather than a reaction to an individual hapten (Giordano-Labadie et al., 1997). Written informed consent was obtained from all patients to publish the clinical images used throughout the manuscript.

#### 4.1.2 Meibomian gland dysfunction (MGD)

Sullivan and coworkers hypothesized that the drug action of anti-glaucomatous agents might contribute to DED

development by a direct effect on MGs (Zhang et al., 2017; Han et al., 2018; Han et al., 2020). They performed a series of experiments in which they cultured immortalized human MG epithelial cells (iHMGEC) with different concentrations of several  $\alpha$ -adrenergic agonists (brimonidine, clonidine, phenylephrine) (Han et al., 2018), dorzolamide (Han et al., 2020), pilocarpine, and timolol (Zhang et al., 2017). Using clinical doses of 0.5% timolol and 4% pilocarpine (See Section 4.5.2), Zhang et al. demonstrated they both caused significant

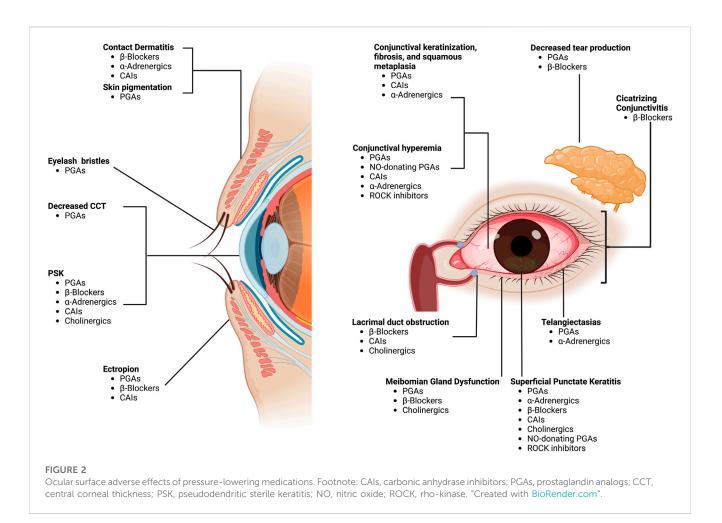

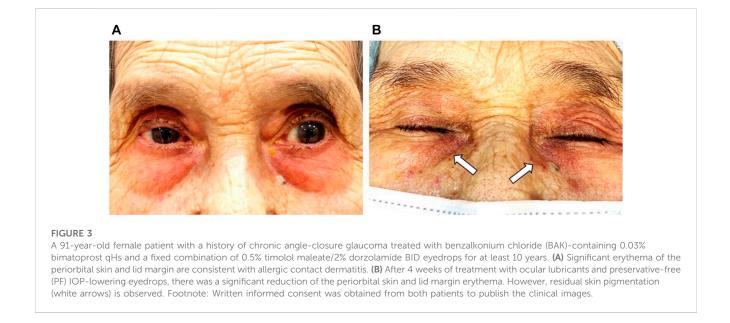

cell atrophy and death of iHMGEC (Zhang et al., 2017). Regarding timolol, MG dropout might be associated with the blockade of  $\beta_3$ -adrenoreceptors, which has been found in MGs of

murine models (Knop et al., 2011). These receptors mediate fat oxidation and increase lipolysis; thus, beta-adrenergic blockade might cause detrimental effects on iHMGEC (Zhang et al., 2017).

References	Cell type	Agents used	Study description	Preservatives	Findings
Park et al. (2011)	<i>Ex-vivo</i> orbital fat	PGAs	Evaluate the adipocyte density in orbital fat after exposure to preserved PGAs	BAK, PQ	The mean adipocyte density was significantly increased in eyes exposed to preserved PGAs, suggesting adipocyte atrophy
Choi et al. (2012)	Orbital adipocytes	PGAs	Evaluate the effects of PF PGAs in orbital fat	None	LAT, TRV, BIM, and TAF inhibited intracellular lipid accumulation and preadipocyte differentiation
Seibold et al. (2013)	In vitro subcutaneous adipocytes	BBs and PGAs	Compare the short-term effects of PF-TIM, various PGAs, and BAK alone on adipocyte cytotoxicity and preadipocyte proliferation	BAK	PF-TIM and BAK alone yielded anti- proliferative effects on pre-adipocytes and cytotoxic effects on mature adipocytes compared with the minimal toxicity caused by PGAs
Lopilly Park et al. (2012)	<i>Ex-vivo</i> tears	PGAs and BBs	Proteomic analysis of tears from patients using TIM, or various preserved PGAs, including LAT, TRV, or BIM for >1 year	BAK	Increased levels of MMP-1, MMP-3, MMP- 9, IL-1β, IL-6, and decreased levels of TIMP- 1 and TIMP-2 in PGA treated eyes compared with TIM
Mohammed et al. (2020)	<i>Ex-vivo</i> tears	PGAs	Evaluate the profile of inflammatory cytokines among various preserved and PF PGAs	BAK, PQ	BAK-preserved PGAs induced significant mRNA and protein expression of IL-1β, IL- 6, and IL-8 compared with PQ and PF- PGAs
Zhang et al. (2017)	In vitro	BBs and miotics	Evaluate the effects of PF TIM and PIL in MG epithelial cells	None	TIM and PIL resulted in dose-dependent atrophy and dropout of MG epithelial cells
	MGs				
Han et al. (2018)	In vitro MGs	AAs	Evaluate the effects of various AAs on the structure and function of MG epithelial cells	None	Brimonidine elicits a dose-dependent differentiation of MG epithelial cells, increasing neutral lipidsand lysosome levels
Dub ( 1 (2010)		DC A.		DAK DO	
Rath et al. (2019)	In vitro MGs	PGAs	Evaluate the effects of various preserved and PF PGAs on MG epithelial cells	BAK, PQ	Cell viability was significantly reduced in BAK-containing PGAs and BAK alone compared with PF PGAs and TRV with PQ
Ammar et al. (2010)	<i>In vitro</i> cornea and conjunctiva	PGAs	Percentage of living epithelial cells to different preserved PGAs	BAK, PQ, SZ	PQ and SZ resulted in higher percentages of living cells compared with BAK
Whitson and Petroll (2012)	In vitro cornea	PGAs	Evaluate the toxicity of preserved and PF PGAs in the corneal epithelium	BAK, PQ	BAK-containing formulations resulted in significantly greater toxicity and less cell viability
Paimela et al. (2012)	In vitro cornea	PGAs	Determine the cytotoxic and inflammatory effects of preserved LAT and TRV	BAK, PQ	PQ-containing TRV activated NF-ĸB and significantly increased IL-6 and IL-8 compared with BAK
Yuan et al. (2016)	In vitro cornea	Miotics	Evaluate the cytotoxic effects of pilocarpine in stromal cells	None	Pilocarpine can induce apoptosis of corneal stromal cells in a dose-dependent manner
Liang et al. (2022)	<i>In vitro</i> conjunctiva and cornea	PGAs	Effects of preserved and PF PGAs in a wound-healing epithelial cell model	BAK, PQ, SZ	BAK significantly delayed healing through decreased Ki-67-positive cell numbers and actin disorganization compared to PQ, SZ, and PF-PGAs
Hedengran et al. (2022)	In vitro conjunctiva	PGAs	Viability of goblet cells and secretion of cytokines and mucins after exposure to TRV	BAK, PQ	PQ-containing TRV resulted in no goblet cell loss. Both PQ and BAK showed no differences in mucin and IL-6 and IL-8 secretion
Hedengran et al. (2021)	In vitro conjunctiva	CAIs, AAs, and miotics	Evaluate the effects of BAK-containing PLMs in conjunctival GCs	BAK	BAK-preserved LAT, followed by DORZ, resulted in significantly less GC density. BRIM did not affect GC survival

#### TABLE 4 Recent relevant ex-vivo and in-vitro human studies reporting ocular surface disease manifestations of PLMs.

PLMs, pressure-lowering medications; PGAs, prostaglandin analogs; BAK, benzalkonium chloride; PQ, polyquad; PF, preservative-free; LAT, latanoprost; TRV, travoprost; BIM, bimatoprost; TAF, tafluprost; BSs, beta blockers; TIM, timolol; MMP, matrix metalloproteinase; TIMP, tissue inhibitor of metalloproteinase; IL, interleukin; MGs; Meibomian glands; AAs, alpha agonists; SZ; Sofzia; NF-kB, nuclear factor kappa beta; GC, goblet cells.

Arici et al. reported significantly lower TFBUT scores, a surrogate marker of increased evaporation due to MGD, in patients treated with BAK-containing 0.5% betaxolol or 0.5%

timolol eyedrops compared with controls (Arici et al., 2000). Table 4 presents the recent relevant *ex-vivo* and *in-vitro* human studies reporting OSD manifestations of preserved PLMs.

#### 4.1.3 conjunctival goblet cell (GC) dropout

β-blockers cause abnormal keratinization, squamous metaplasia, inflammation leading to GC loss, and subconjunctival fibrosis (Singh et al., 2022). An impression cytology study reported that 50% and 55% of samples treated with BAK-containing 0.5% betaxolol or 0.5% timolol, respectively, were classified as grade 2, defined as the presence of large and multinucleated epithelial cells and a marked reduction of GCs, or grade 3, defined as even larger epithelial cells and complete absence of GCs (Arici et al., 2000). Terai et al. performed a histological analysis of human conjunctiva, evaluating the effect of BAK-containing 0.5% timolol and 0.005% latanoprost on MMPs and TIMPs expression and ECM organization (Terai et al., 2009). Compared with latanoprost, timolol-treated eyes exhibited overexpression of CD68 antibodies, an indicator of inflammatory infiltration. The latter suggests that chronic exposure to timolol eyedrops might result in conjunctival scarring and the potential for filtering surgery (trabeculectomy) failure (Terai et al., 2009).

A study performed by Aydin Kurna and coworkers evaluated the effect of different anti-glaucoma formulations, including preserved and preservative-free (PF)-timolol, and preserved formulations of latanoprost, bimatoprost, travoprost, and brimonidine (Aydin Kurna et al., 2014). At the 12-month follow-up, a significant increase in superior-central and inferior-nasal squamous metaplasia was observed in the brimonidine and both preserved and PF-timolol maleate groups. In PGA-treated eyes, an increase in the inferior-nasal squamous metaplasia was only reported in the BAK-containing travoprost group. Regarding GC loss, significant superior-central and inferior-nasal loss were observed in the PF-timolol and BAK-travoprost groups. In contrast, a consequential inferior-nasal loss was documented in the preserved-latanoprost and -brimonidine groups (Aydin Kurna et al., 2014).

# 4.1.4 drug-induced cicatrizing conjunctivitis (DICC)

DICC, also known as "pseudo-pemphigoid," is the development of conjunctival scarring after exposure to an inciting agent (Singh et al., 2022). It may be non-progressive or progressive, depending on whether the scarring process stabilizes (or not) after the withdrawal of the inciting agent (Singh et al., 2022). Although DICC can be associated with any anti-glaucoma medication, β-blockers are, by far, the most frequently reported. In 41 patients with DICC, βblocker exposure was reported in 36 cases (88%). Timolol maleate was the culprit in 73% of cases (Thorne et al., 2004). The pathogenic mechanism of DICC consists of an inflammatory and immunological process leading to limbal stem cell deficiency, subconjunctival fibrosis, and fornix foreshortening, mainly of the inferior bulbar and palpebral conjunctiva (Vazirani et al., 2020). However, ocular signs may involve the entire surface, including punctum scarring, periocular hypopigmentation, obstructive MGD, eyelash overgrowing (distichiasis), malposition (trichiasis), and lid margin keratinization (Singh et al., 2022).

Histopathological findings of DICC are very similar to those encountered in other cicatrizing conditions such as ocular mucous membrane pemphigoid (OMMP), notably showing increased proliferation of the basal cells of the conjunctival epithelium, marked infiltration of inflammatory cells such as macrophages, neutrophils, and T-lymphocytes in the acute phase, and fibroblast stimulation resulting in fibrosis in the chronic phase (Elder and Lightman, 1994; Singh et al., 2022). However, a notable distinction between DICC and OMMP can be made with direct immunofluorescence (DIF). While DIF following a conjunctival biopsy of a patient with OCP shows linear deposition of IgA, IgG, IgM, and complement C3 on the conjunctival epithelial basement membrane zone, DIF in pseudo-pemphigoid cases such as DICC is usually negative for these observations and require clinical diagnoses (Singh et al., 2022).

Gibran reported the case of an 85-year-old woman with an 8year BAK-containing latanoprost and apraclonidine use to manage pseudo-exfoliative glaucoma in her left eye (Gibran, 2004). Symptoms included painful red eye and blurred vision, whereas signs included keratoconjunctivitis sicca, fornix foreshortening, and corneal scarring with active neovascularization in the left eye. The right eye was normal (Gibran, 2004). A similar case of a patient exposed to multiple BAK-containing drugs, including latanoprost, dorzolamide, brinzolamide, pilocarpine, and brimonidine, was also reported by Kahana et al. (Kahana et al., 2007). In both cases, BAK was deemed responsible for the development of DICC (Gibran, 2004; Kahana et al., 2007).

#### 4.1.5 Lacrimal drainage obstruction (LDO)

Topical anti-glaucoma agents can cause isolated canalicular and lacrimal occlusion, as well as a more extensive cicatrizing process known as drug-induced cicatrizing conjunctivitis (DICC, See Section 4.1.4) (Kashkouli et al., 2008). Narioka et al. found a decrease in the lumen width of the nasolacrimal drainage (NLD) system after exposure to 0.5% timolol, located mainly in the middle and lower regions (Narioka and Ohashi, 2007). These findings imply that timolol caused vasodilation of the blood vessels in the NLD system's cavernous body, suggesting that the autonomic nervous system may partially control tear drainage through the NLD system (Narioka and Ohashi, 2007). In a large prospective and controlled case series of 627 eyes from 384 patients, Kashkouli et al. reported significant lacrimal drainage obstruction (LDO) in patients using combined formulations of timolol/dorzolamide and timolol/ dorzolamide/pilocarpine. Timolol alone did not cause substantial obstruction, which suggests that fixed combinations of PLMs had an increased risk of LDO (Kashkouli et al., 2008).

## 4.2 Prostaglandin analogs (PGAs)

#### 4.2.1 Skin pigmentation

Eyelid pigmentation (0%-26%) and eyelash bristles (0%-77%) represent a frequent periorbital manifestation associated with PGAs, with an increased frequency if used for >3 months (S et al., 2018) (Figure 3B). Inoue et al. reported there were no significant differences in the frequency (4%-6%) of eyelid pigmentation after >3 months of latanoprost, tafluprost, bimatoprost, travoprost, or isopropyl unoprostone use (Inoue et al., 2012a). Eyelash bristles, however, occurred significantly less with unoprostone (8%) compared with the other four drugs (26%–54%).

#### 4.2.2 Meibomian gland dysfunction (MGD)

Mocan et al. reported a significantly higher prevalence of MGD in glaucoma patients managed with PGA monotherapy than those

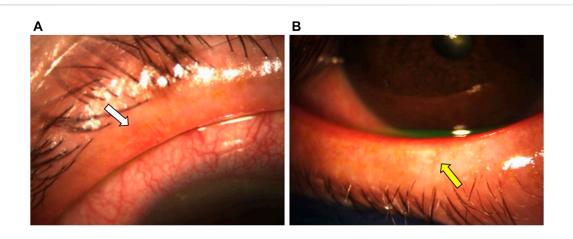

FIGURE 4

A 61-year-old female patient with a 7-year history of primary open-angle glaucoma (POAG) was treated with BAK-containing 0.005% latanoprost qHs eyedrops. (A,B) Significant lid margin erythema, telangiectasias (white arrow), meibomian gland clogging (yellow arrow). Footnote: Written informed consent was obtained from the patient to publish the clinical images.

treated with other PLMs (92% vs 58%). The obstructive form of MGD was documented in 96% of patients from the PGA group (Mocan et al., 2016). Moreover, other ocular surface parameters, including the Ocular Surface Disease Index (OSDI), tear-film breakup time (TFBUT), lissamine green staining, and Schirmer scores were significantly worse in patients treated with PGA monotherapy compared to healthy controls (Mocan et al., 2016). The pathogenic mechanisms of MGD in patients treated with PGA remains poorly understood. Some authors suggest that subclinical inflammation of the conjunctiva results in MG dropout and dysfunction (Agnifili et al., 2018). Agnifili et al. reported a significant reduction in the mean acinar area (MAA) and density (MAD), which are respective surrogates of reduced meibum production and glandular dropout, and higher interstice inhomogeneity, which reflects MG and tarsal inflammation, in patients treated with PGAs (Agnifili et al., 2018). These findings were significantly higher in preservative PGA-treated patients than those managed with PF-PGAs. In another study, Arita et al. reported significantly higher lid margin abnormalities (i.e., vascular tortuosity, irregular lid margin, replacement of the mucocutaneous junction, and plugged MG orifices) (Figures 4A,B), which are associated with MGD and conjunctival inflammation, and higher Meibo-scores, implying increased MG dropout, in patients treated with PGA compared with β-blocker treated eyes and healthy controls (Arita et al., 2012) (Figure 5). The authors suggest that the lid margin abnormalities in glaucomatreated eyes support the hypothesis that subclinical inflammation predates MG alterations (Arita et al., 2012). Recurrent inflammation resulting from prolonged exposure to PGA might lead to meibum stagnation with subsequent keratinization of MG orifices (i.e., obstructive MGD) (S et al., 2018).

#### 4.2.3 Conjunctival hyperemia

A recent meta-analysis performed by Tang et al. reported that the frequency of conjunctival hyperemia was significantly higher in bimatoprost (40%) compared with travoprost (39%) and latanoprost (28%) (Tang et al., 2019). Although unclear, PGAs are suspected of

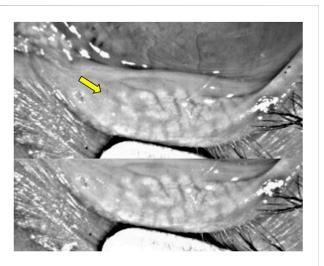

**FIGURE 5** Keratograph analysis from a patient with a 12-year history of POAG treated with BAK-containing 0.005% latanoprost qHs eyedrops showing significant meibomian gland dropout (yellow arrow).

inducing the production of NO synthase, which may lead to conjunctival hyperemia due to their vasodilatory properties (Astin et al., 1994) (Figure 6A).

#### 4.2.4 Conjunctival goblet cell (GC) dropout

Human studies report GC loss after long-term treatment with BAK-containing PGA eyedrops and after short-term exposure to BAK alone (Pisella et al., 2004). On the other hand, Mastropasqua et al. described an increase in GC density after 6 months of therapy with PF-tafluprost. This finding can be explained by the ability of PG to stimulate the secretion and proliferation of mucin in numerous mucosal surfaces, including the conjunctiva (Mastropasqua et al., 2013). Interestingly, the authors report a transient increase in GC density after 1 month of preserved latanoprost. The GC density,

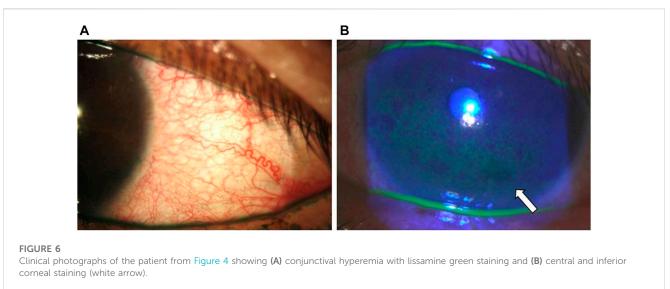

however, returned to baseline after 6 months, suggesting that over time, the positive effect of the PG derivative is nullified by the preservative (Mastropasqua et al., 2013).

#### 4.2.5 Tear film

Using the Schirmer test I, Agnifili et al. compared tear production between healthy controls and groups of patients using several anti-glaucoma regimes, including combinations of preserved PGAs with timolol maleate and PF-bimatoprost and timolol (Agnifili et al., 2018). The tear production of healthy controls was significantly higher than in all therapy groups, including the fixed combination of PF-bimatoprost and timolol (18.4 ± 5.5 mm *vs.* 9.8 ± 3.5 mm). Interestingly, the unfixed combination of latanoprost and timolol yielded significantly worse Schirmer scores than the fixed combinations of timolol and different PGAs (latanoprost, travoprost, and bimatoprost) (Agnifili et al., 2018).

#### 4.2.6 Corneal thickness

A significant reduction in the central corneal thickness (CCT) was documented in human eyes after 8 weeks of treatment with either 0.03% bimatoprost, 0.004% travoprost, or 0.005% latanoprost compared with controls. No difference between PGAs was found (Hatanaka et al., 2009). Human studies have shown central corneal thinning after long-term exposure to PGAs, possibly due to increased activity of MMPs relative to TIMPs in the corneal epithelium and stroma (Lopilly Park et al., 2012). Upregulation of MMPs, mainly MMP-2 and -9, has been reported in stromal tissue after corneal ablative procedures and corneal erosions (Jadczyk-Sorek et al., 2022). In another study, Lopilly Park et al. did not find a significant reduction in the CCT of human eyes after 1 year of treatment with PGAs (Lopilly Park et al., 2012). In the same study, however, the authors reported that rabbit corneas exhibited corneal thinning caused by a decrease in collagen type 1 after PGA treatment. Also, a significant increase in MMP-1 and MMP-9 and a reduction in TIMP-1 were found in rabbit corneas (Lopilly Park et al., 2012). Differences in the collagen distribution between the human and rabbit corneas might also explain humans' lack of significant corneal thinning. Table 5 presents the recent relevant *in-vivo*, *ex-vivo*, and *in-vitro* animal studies reporting OSD manifestations of preserved PLMs.

#### 4.2.7 Pseudodendritic keratitis (PSK)

PSK is uncommon in patients using PLMs. It is characterized by pseudodendritic central and lower corneal lesions surrounded by SPK (Chang et al., 2021). A recent retrospective case series reported 31 events (19 patients) of PSK, 52% of them associated with PGAs and 97% to BAK-containing PLMs (Chang et al., 2021). Management includes using therapeutic soft contact lens, lubricant eyedrops, andto discontinuation, decrease, or change of the PLM used (Chang et al., 2021). Due to their similarities, PSK could get confused with herpetic simplex keratitis. However, the latter is characterized by dendrites with central fluorescein staining and terminal bulbs that can be found anywhere in the cornea (Chang et al., 2021).

### 4.3 Carbonic anhydrase inhibitors (CAIs)

#### 4.3.1 Contact dermatitis

Delaney et al. reported periocular contact dermatitis in 14 patients after 20.4 weeks of initiating BAK-containing dorzolamide. Of those, 13 patients were using preserved  $\beta$ blockers for 34.2 months (Delaney et al., 2002). Dermatitis wholly resolved in 8 cases (57%) after discontinuing dorzolamide, and in the remaining 6 (43%), resolution occurred after the topical  $\beta$ -blocker was also stopped. Negative patch testing to  $\beta$ -blockers, BAK, and dorzolamide was reported in all cases. The authors hypothesized that a false-negative reaction, or simply irritation rather than sensitization, might have occurred (Delaney et al., 2002).

#### 4.3.2 Drug-induced ectropion

Hegde et al. reported 13 patients who developed drug-induced ectropion after exposure to dorzolamide (7 cases, 53%), brimonidine (3 cases, 23%), and other agents, including  $\beta$ -blockers, latanoprost, and preserved lubricant eyedrops (Hegde et al., 2007). This effect was reversible after drug discontinuation and a short course of

References	Cell type	Agents used	Study description	Preservatives	Findings
Krauss et al. (2011)	<i>In vivo</i> OHT model in monkeys, dogs, and rabbits	NO-donating PGAs	To compare the hypotensive effects between LAT and NO-donating LAT	ВАК	NO-donating LAT was more effective in lowering the intraocular pressure with no ocular side effects reported
Taketani et al. (2014)	<i>In vitro</i> mouse adipocytes	PGAs	Evaluate the effects of all PGAs on adipogenesis	None	All PGAs, except unoprostone, promoted lipolysis and suppressed adipogenesis, potentially explaining DUES
Jiang et al. (2022)	<i>Ex-vivo</i> mouse MGs	PGAs	Evaluate the effects of LAT on chemokine and cytokine secretion	None	LAT induced inflammation in Meibomian gland epithelial cells and suppressed differentiation by overexpressing of IL-1β, IL- 6, TNF-α, MMP-9, among other cytokines
Young et al. (1990)	<i>Ex-vivo</i> rabbit conjunctiva	Miotics and BBs	To evaluate the effects of PIL and TIM on the conjunctiva	BAK	PIL produced higher myofibroblastic cell proliferation and thickened conjunctival epithelium and stroma
Pisella et al. (2000)	In vivo and ex-vivo rabbit cornea and conjunctiva	BBs	Evaluate the ocular surface tolerance to preserved and PF TIM	ВАК	The PF-formulation exhibited significantly decreased TFBUT compared with BAK- containing TIM. Furthermore, PF- formulations also had less histological stromal edema
Liang et al. (2011)	<i>In vivo</i> rabbit cornea and conjunctiva	BBs and PGAs	Assess the toxicological profile of TRV/ TIM and LAT/TIM fixed combinations	BAK, PQ	BAK-containing LAT/TIM produced more hyperemia, chemosis, tearing, and cytotoxicity (assessed by IVCM) compared to PQ-preserved TRV/TIM
Ayaki et al. (2012)	<i>In vitro</i> rabbit and bovine cornea	CAIs, PGAs, BBs, and AAs	To evaluate <i>in-vitro</i> cytotoxicity on corneal epithelial cells of BAK- containing PLMs	ВАК	Decreased cell viability scores across most CAIs, B-blockers, and PGAs, or their fixed combinations
Shin et al. (2015)	<i>Ex-vivo</i> rat conjunctiva, cornea, and aqueous humor	AAs	Evaluate effect of brimonidine in the level of various inflammatory markers	PUR	Corneoconjunctival levels of inflammatory markers (TNFa, IL-1a, IL-1b, IL-6) were significantly lower in the brimonidine group, but increased in the aqueous humor
Lee et al. (2015)	<i>In vivo</i> rabbit cornea and conjunctiva	PGAs	Evaluate the ocular surface effects of various preserved PGAs	BAK, PQ	Decreased conjunctival goblet cell density, increased corneal pyknotic changes, and increased tear IL-6 were found in BAK- containing formulations
Kim et al. (2015)	In vivo mouse cornea	PGAs	Evaluate the effects of preserved and PF PGAs	BAK, PQ	PQ and PF formulations showed less SPK, epithelial desquamation, anisocytosis, and cell shrinkage compared with BAK
Lin et al. (2018)	<i>In vitro</i> rabbit, monkey, dog, pig, and human corneas	ROCK inhibitors	Preclinical characterization of netarsudil comparing its effects with other rho-associated protein kinase inhibitors	None	Netarsudil exhibited significant intraocular pressure reductions with only mild hyperemia
	<i>In vivo</i> rabbit conjunctiva		innotors		
Leary et al. (2021)	<i>In vivo</i> dog conjunctiva	ROCK inhibitors	Evaluate the safety and efficacy of netarsudil	ВАК	Increased conjunctival hyperemia in treated eyes compared with balance salt solution

#### TABLE 5 Recent relevant in-vivo, ex-vivo, and in-vitro animal studies reporting ocular surface disease manifestations of PLMs.

PLMs, pressure-lowering medications; NO, nitric oxide; PGAs, prostaglandin analogs; LAT, latanoprost; BAK, benzalkonium chloride; DUES, deepening upper eyelid sulcus; MGs, Meibomian glands; IL, interleukin; TNF, tumor necrosis factor; MMP, matrix metalloproteinase; BBs, beta blockers; PIL, pilocarpine; TIM, timolol; PF, preservative-free; TFBUT, tear film breakup time; TRV, travoprost; PQ, polyquad; IVCM, in-vivo confocal microscopy; CAIs, carbonic anhydrase inhibitors; AAs, alpha agonists; ROCK, rho kinase.

topical steroids in 9 cases. However, the remaining patients who did not receive steroids were successfully managed with surgical correction (Hegde et al., 2007).

#### 4.3.3 Meibomian gland dysfunction (MGD)

Han et al. reported that, compared with the therapeutic concentration ( $50 \mu g/mL$ ) of dorzolamide, a 10-fold higher concentration of  $500 \mu g/mL$  significantly reduces iHMGEC proliferation while increasing iHMGEC differentiation (Han

et al., 2020). The authors suggest that dorzolamide might enhance the expression of hypoxia-inducible factor (HIF)-1 $\alpha$ , which facilitates iHMGEC differentiation by triggering a cellular response to hypoxic stress. However, the therapeutic concentration of dorzolamide did not elicit such an effect (Han et al., 2020).

#### 4.3.4 Conjunctival hyperemia

he incidence of hyperemia in dorzolamide users ranges from 7% to 21% (Adamsons et al., 1998; Ott et al., 2005); however,

brinzolamide, another CAI, has a lower prevalence (<3%) of hyperemia due to its physiological pH, which enhances tolerability and compliance (Lusthaus and Goldberg, 2017).

#### 4.4 α-Adrenergic agonists

#### 4.4.1 Meibomian gland dysfunction (MGD)

Brimonidine triggers the upregulation of sterol regulatory element-binding protein (SREBP)-1, a lipogenesis regulator that synthesizes lipid, cholesterol, and fatty acid production enzymes. Moreover, brimonidine enhances the conversion of SREBP-1 to its mature form, thus promoting lipid accumulation and differentiation iHMGECs (Han et al., 2018). The authors conclude that dry eye symptoms associated with brimonidine, including blurry vision, ocular discomfort, and DED, might be related to corneal toxicity, GC loss, and conjunctival inflammation rather than MG dropout (Han et al., 2020).

#### 4.4.2 Conjunctival allergy

Allergic reactions are another frequent side effect of alpha agonists. Although unclear, the pathogenic mechanism could be related to a volume decrease and subsequent widening of the intracellular spaces between conjunctival cells, leading to an entry portal for external allergens (Yeh et al., 2021). Butler et al. reported an incidence of allergic reaction in 48% of apraclonidine users (Araie et al., 2015). This side effect was more common in women and led to drug discontinuation after an average latency of 4.7 months (Butler et al., 1995). In the case of brimonidine, the incidence of allergy ranges from 4.7% to 25%, occurring at a mean time interval of 6–9 months (Yeh et al., 2021). The prevalence of hyperemia is 13% and 8% for apraclonidine and brimonidine users, respectively (Robin et al., 1995; Mundorf et al., 2003).

### 4.5 Cholinergic agents

#### 4.5.1 Contact dermatitis

Allergic contact dermatitis has been previously reported in topical pilocarpine users. O'Donnell and Foulds presented a patient with negative patch testing to topical PLM ingredients at days 4 and 7 (O'Donnell and Foulds, 1993). However, using the prick-testing method with unpreserved pilocarpine elicited a 10mm wheal after 30 min, a finding suggestive of contact urticaria. In a similar fashion, Cusano et al. described of a patient with 1year history of eyelid dermatitis and negative patch testing, but who developed an inflammatory reaction after repeated open application Test with pilocarpine eye drops (Cusano et al., 1993).

#### 4.5.2 Meibomian gland dysfunction (MGD)

Zhang et al. reported significant cell atrophy and death of cultured immortalized human MG epithelial cells (iHMGEC) with 0.04% pilocarpine, a tenfold lower than the clinical dose (Zhang et al., 2017). The standard 0.4% pilocarpine-induced impaired cellular adherence, perinuclear vesicle accumulation, which heralds cell death, and decreased survival of iHMGEC. Although elusive, pilocarpine-induced MG dropout might be

related to its effects on muscarinic acetylcholine receptor 3, present in iHMGEC (Wu et al., 2020).

#### 4.6 Rho-kinase (ROCK) inhibitors

#### 4.6.1 Postoperative eyelid wound dehiscence

It is defined as a break or split in the eyelid after a previously closed surgical incision site (Sandy-Hodgetts et al., 2015). Kim et al. reported the case of an 81-year-old male with glaucoma managed with PLMs, including 0.02% netarsudil. The patient underwent upper eyelid Mohs surgery and lid repair due to basal cell carcinoma. Interestingly, the patient suffered three episodes of wound dehiscence, requiring repair in two (Kim et al., 2021). After the last episode, the patient discontinued the netarsudil eyedrops, and 2 weeks later, he developed granulation tissue, and the wound healed appropriately. In diabetic foot ulcer rat models, overexpression of ROCK1 has been shown to increase wound healing (Wang et al., 2022). Inhibition of MLC-phosphatases by the ROCK pathway leads to long-lasting contraction of myofibroblasts, which is required for wound healing (Saha et al., 2022). Thus, ROCK inhibition with netarsudil could lead to poor wound healing.

#### 4.6.2 Conjunctival hyperemia

The Rho Kinase Elevated IOP Treatment (ROCKET) Trials reported an incidence of conjunctival hyperemia of 50%-53% and 59% in eyes receiving 0.02% netarsudil once and twice daily, respectively. These results were significantly higher than the 8%-11% incidence of conjunctival hyperemia in eyes receiving 0.5% timolol twice daily (Serle et al., 2018). In a rabbit model, Watabe and coworkers demonstrated that ROCK inhibitors caused vasodilation of the ciliary arteries due to a calcium-independent mechanism. This contrasts with the PLMs tafluprost, a PGA, and levobunolol, a βblocker, which cause relaxation of the ciliary arteries by decreasing calcium concentration in the intracellular space (Watabe et al., 2011). As stated above, ROCKs contract the trabecular meshwork by phosphorylation of MLCs. Thus, conjunctival hyperemia associated with ROCK inhibitors could be related to vasodilation of ciliary arteries due to smooth muscle relaxation secondary to MLC phosphorylation (Watabe et al., 2011).

#### 4.6.3 Subconjunctival hemorrhage

Singh et al. reported a higher incidence of subconjunctival hemorrhage in patients managed with once-a-day 0.02% netarsudil eyedrops compared with twice-a-day 0.5% timolol (17% vs 2%). Among patients managed with netarsudil, the hemorrhage was mild in 92% of cases, self-limiting in 96%, and requiring drug discontinuation in 1% (Singh et al., 2020).

# 4.6.4 Drug-induced cicatrizing conjunctivitis (DICC)

Meirick et al. reported 16 patients who developed reversible punctum stenosis after an average time of 14 months of 0.02% netarsudil use. Of those, 13 (81%) patients had symptomatic epiphora, leading to drug discontinuation in 7 cases. Histopathological analysis from the conjunctiva and punctum of one patient showed nonspecific lymphocytic inflammation without eosinophils (Meirick et al., 2022). This contrasts with the findings encountered in eyes with the non-reversible scarring inflammation in DICC, which is typically associated with  $\beta$ -blockers (Singh et al., 2022). Punctal scarring has not been reported with ripasudil, another ROCK inhibitor. Compared with ripasudil, netarsudil has a NET inhibitor function. However, the effect of NET inhibition and punctum scarring remains unknown (Meirick et al., 2022).

#### 4.6.5 Corneal edema

Wisely et al. reported five patients who developed reticular bullous corneal epithelial edema after a mean time of 5.4 (range: 2–8) weeks of netarsudil use (Wisely et al., 2020). Four patients had a prior history of corneal edema due to different causes. The remaining patient had a previous history of anterior uveitis, which predisposes to corneal edema. In all cases, the epithelial edema resolved after a mean time of 7.4 (range: 2–12) weeks of discontinuing netarsudil (Wisely et al., 2020).

ROCKs and tight junctions, including zonula occludins (ZO)-1, oversee osmotic regulation in epithelial surfaces (Chmiel and Gardel, 2022). ROCK inhibitors could lead to epithelial edema by increasing the permeability of tight junctions, thus allowing fluid to percolate from the corneal stroma into the epithelium (Chmiel and Gardel, 2022; Lyons et al., 2022). Corneas with a prior history of developing corneal edema might be more susceptible to ROCK inhibition (Wisely et al., 2020). However, the latter remains unknown.

## 4.7 Nitric oxide (NO)-donating prostaglandin analogs (PGAs)

#### 4.7.1 Conjunctival hyperemia

The prevalence of hyperemia associated with latanoprostene bunod ranges from 2% to 18% (Lo et al., 2022). Besides the NO synthase induced vasodilation (See Section 4.1.3), another potential mechanism of conjunctival hyperemia could be related to the proinflammatory properties of the prostaglandin F2 $\alpha$  molecule itself (Kawase et al., 2016).

#### 4.7.2 Superficial punctate keratitis (SPK)

In an open-label clinical study of healthy subjects, Araie et al. reported a prevalence of 54.2% of SPK among healthy users of oncea-day 0.024% latanoprostene bunod. However, in all cases, the SPK was mild and clinically insignificant (Araie et al., 2015). In a recent meta-analysis of randomized controlled trials (RCTs), the prevalence of SPK ranged from 1.1% to 4.3% (Lo et al., 2022).

# **5** Preservatives

Preservative agents, including BAK, polyquaternium-1 (Polyquad), Sofzia<sup>®</sup>, and Purite<sup>®</sup>, influence corneal penetration of the active substance through their surface wetting properties and provide bacteriostatic activity (Servat and Bernardino, 2011). Within the eye, the lipophilic nature of most preservatives renders immediate binding to ocular tissues after application. However, many animal and human studies have shown that preservatives are culprits of inducing or worsening ophthalmic formulations' toxic, allergic, and inflammatory reactions, including PLMs (Kim et al., 2015; Muz et al., 2021).

BAK is the most frequently used preservative in ophthalmic preparations (Muz et al., 2021). It is commonly used as a cationic surfactant, a phase transfer agent in the chemical industry, and a biocidal agent due to its activity against fungi and Gram-positive and Gram-negative bacteria (Muz et al., 2021). However, BAK-preserved formulations have been shown to trigger dose-dependent inflammation, tear instability, increased osmolarity, corneal and conjunctival epithelial cytotoxicity, squamous metaplasia, and GC loss (Kim et al., 2015). To reduce the toxicity of BAK-preserved formulations, less toxic formulations were designed, including Sofzia<sup>®</sup>, Polyquad, and Purite<sup>®</sup>. However, PF antiglaucoma formulations are available and should be considered first-line, mainly in patients with preexisting OSD.

Damage to the limbal stem cells (LSCs) and corneal epitheliopathy has been associated with multiple PLMs. However, studies suggest that preservatives, rather than the active ingredient, have been identified as culprits. LSCs, which have a high proliferation, differentiation, and migration capacity, reside in the corneoscleral limbus (Guclu et al., 2021). LSCD results from an impaired function and reduced number of LSCs which, in turn, can lead to corneal conjunctivalization, persistent epithelial defects (PEDs), scarring, and vision loss. The concept of "iatrogenic LSCD" in eyes managed with PLMs was first coined by Schwartz and Holland (Schwartz and Holland, 2001). Güçlü et al. evaluated the limbal epithelium thickness (LET) in patients treated with either one, two, three, or four-drug regimens of BAK-containing antiglaucoma medications (Guclu et al., 2021). The authors found no difference in the LET between treated groups; however, it was significantly lower compared to non-treated healthy eyes (64.1  $\pm$ 9.1  $\mu$ m vs. 76.0  $\pm$  11.5  $\mu$ m). Moreover, there was a positive correlation between increased LET and increased Schirmer (r =0.4), TFBUT (r = 0.37), and central corneal epithelial thickness (CCET; r = 0.37) (Guclu et al., 2021). A decreased significant LET is also reported in DED patients (Francoz et al., 2011). PLMs might decrease LET due to increased epithelial turnover or chronic inflammation (Francoz et al., 2011). On the other hand, the association between decreased LET and decreased CCET may result from decreased proliferation, differentiation, and migration of reduced LSCs (Guclu et al., 2021).

A morphologic IVCM study by Mastropasqua et al. analyzed the density of dendritic cells (DCs) and the regularity of the limbal transition epithelium (LTE) in eyes treated with single, double, and triple or more anti-glaucoma eyedrops regimes (Mastropasqua et al., 2015). Eyes managed with preserved  $\beta$ -blockers and preserved PGAs exhibited higher DCs density and worsened LTE irregularity compared with PF-drugs. A higher DC density results from BAK-induced local immune system activation, whereas the LTE irregularity, observed as punctate reflecting elements with IVCM analysis, represents an additional sign of inflammation (Mastropasqua et al., 2015). Moreover, eyes treated with preserved drugs significantly increased HLA-DR and IL-6 compared with PF drugs. This supports the theory that inflammation might be the initial cascade step leading to limbal abnormalities (Mastropasqua et al., 2015).

Superficial punctate keratitis (SPK) encircles a group of corneal epithelial lesions with varying morphology and can be observed as

corneal staining at the slit-lamp. The prevalence of SPK in antiglaucoma eyedrop users is reported to be as high as 70% (Lajmi et al., 2021) (Figure 6B). Using in vivo confocal microscopy (IVCM), Mastropasqua et al. reported that the central corneal DC density significantly increased in patients with preserved compared to those receiving PF PGAs and  $\beta$ -blockers (Mastropasqua et al., 2016). Additionally, the corneal DC density significantly correlated with corneal staining and OSDI scores (p < 0.001). These results resemble those found in the limbal epithelium, suggesting an increased inflammatory response in the corneal epithelium with a subsequent increase in signs and symptoms (Mastropasqua et al., 2016). Ye et al. reported a significant association between increased fluorescein staining and epithelial thickness in the central and paracentral cornea, indicating that abnormal staining might predict corneal epithelial thinning (Ye et al., 2022). SPK is also reported in 5%-10% of patients using netarsudil and in 1%-4% of latanoprostene bunod users (Batra et al., 2021; Lo et al., 2022).

# 6 Ocular surface disease and quality of life in glaucoma patients

Quality of life (QoL) refers to patients' perception of their daily wellbeing (Kumar et al., 2020). Unfortunately, QoL can be severely affected in patients with glaucoma and OSD, which often coexist (Camp et al., 2015; Tirpack et al., 2019). Studies report a significant association between the increased number of PLMs and decreased emotional wellbeing scores, with African American patients experiencing worse QoL scores (Camp et al., 2015). Abegão Pinto et al. prospectively evaluated the change in visual-related QoL, assessed by the Glaucoma Symptom Scale (GSS), in patients with glaucoma after switching from preserved IOP-lowering therapy to PF-timolol/dorzolamide fixed combination (TDFC). After 8 weeks of treatment with PF-TDFC, there was a significant improvement in the GSS-related symptom, function, and total scores (Abegao Pinto et al., 2014). Accordingly, Kumar et al. found significantly worse QoL scores between patients using BAK-containing travoprost and the PF-travoprost and control groups (Kumar et al., 2020). Interestingly, there was no difference between the reported QoL in the PF-travoprost and control groups, suggesting the harmful role of preservatives in OSD and QoL in glaucoma patients (Kumar et al., 2020).

# 7 Future directions

OSD symptoms are detrimental to glaucoma patients' perceived QoL, compliance to therapy, reliability of diagnostic tests, poor surgical outcomes, and disease progression and visual outcomes (Zhang et al., 2019). Thus, addressing OSD in glaucoma is crucial. A survey-based study reported that 100% of Canadian glaucoma specialists agreed that a good approach to OSD in patients might improve QoL, whereas 97% agreed that it could result in enhanced glaucoma outcomes (Muzychuk et al., 2020). Furthermore, only 22% agreed that OSD is currently being managed appropriately, and 92% agreed that a stepwise approach should be undertaken to address OSD in glaucoma. Accordingly, the authors proposed an algorithm consisting of 1) optimizing topical glaucoma medications by using combined and PF formulations; 2) promoting ocular surface health (i.e., PF-lubricants and gels, omega-3 fatty acid supplementation); 3) enhancing OSD therapy with steroids immunomodulatory drugs (i.e., cyclosporine A, autologous serum); and 4) considering surgical interventions (Muzychuk et al., 2020). In this regard, minimally invasive glaucoma surgery and slow delivery systems such as the bimatoprost implant have emerged as a possible solution for reducing IOP with fewer ocular surface adverse effects compared with traditional surgical and non-surgical IOP-lowering methods (Schoenberg et al., 2015; Schweitzer et al., 2020; Shirley, 2020). A recent prospective cohort study reported a significant reduction in the number of PLMs, a substantial improvement in OSDI and TFBUT scores, and conjunctival hyperemia in patients who underwent combined cataract surgery with trabecular micro-bypass stent(s) implantation (Schweitzer et al., 2020). More randomized prospective trials with extensive follow-up are required to assess the direct impact of MIGS on the ocular surface.

# 8 Conclusion

OSD is a frequently overlooked condition resulting from glaucoma therapy, with age, use of BAK-containing and multiple anti-glaucoma medications, concomitant systemic comorbidities, and previous DED as the most frequent associated risk factors. Eye care specialists must remain aware of the adverse effects of PLMs and, thus, actively inquire about ocular surface symptoms. Upon diagnosis of OSD, a severity-based, stepladder approach consisting of optimizing glaucoma treatment by switching to fixed and PF combinations, using PF ocular lubricants, prescribing short courses of topical steroids with or without immunomodulatory therapy, and considering early surgical intervention are required to enhance medication adherence and improve glaucoma outcomes.

# Author contributions

Design of the work: RR-L, SK, and LW-G. Conceptualization: NA, HM, and VP. Literature investigation and selection: RR-L, NA, HM, SK, MQ-G, LW-G, and CC. Main writing: RR-L. Manuscript reviewing: RR-L, NA, HM, SK, MQ-G, LW-G, and CC. Figures and table editing: RR-L, NA, MQ-G, LW-G, and CC. Critical reviewing: LW-G, CC, and VP. Project coordination: VP. All authors contributed to the article and approved the submitted version.

# **Conflict of interest**

The authors declare that the research was conducted in the absence of any commercial or financial relationships that could be construed as a potential conflict of interest.

# Publisher's note

All claims expressed in this article are solely those of the authors and do not necessarily represent those of their affiliated organizations, or those of the publisher, the editors and the reviewers. Any product that may be evaluated in this article, or claim that may be made by its manufacturer, is not guaranteed or endorsed by the publisher.

# References

Abegao Pinto, L., Vandewalle, E., Gerlier, L., Stalmans, I., and Cosopt, U. D. S. S. G. (2014). Improvement in glaucoma patient quality of life by therapy switch to preservative-free timolol/dorzolamide fixed combination. *Ophthalmologica* 231 (3), 166–171. doi:10.1159/000356468

Adamsons, I. A., Polis, A., Ostrov, C. S., and Boyle, J. E. (1998). Two-year safety study of dorzolamide as monotherapy and with timolol and pilocarpine. *J. Glaucoma* 7 (6), 395–401. doi:10.1097/00061198-199812000-00007

Agarwal, P., and Agarwal, R. (2018). Trabecular meshwork ECM remodeling in glaucoma: Could RAS be a target? *Expert Opin. Ther. Targets* 22 (7), 629–638. doi:10. 1080/14728222.2018.1486822

Agnifili, L., Mastropasqua, R., Fasanella, V., Brescia, L., Scatena, B., Oddone, F., et al. (2018). Meibomian gland features and conjunctival goblet cell density in glaucomatous patients controlled with prostaglandin/timolol fixed combinations: A case control, cross-sectional study. *J. Glaucoma* 27 (4), 364–370. doi:10.1097/IJG.000000000000899

Aguayo Bonniard, A., Yeung, J. Y., Chan, C. C., and Birt, C. M. (2016). Ocular surface toxicity from glaucoma topical medications and associated preservatives such as benzalkonium chloride (BAK). *Expert Opin. Drug Metab. Toxicol.* 12 (11), 1279–1289. doi:10.1080/17425255.2016.1209481

Alm, A., and Nilsson, S. F. (2009). Uveoscleral outflow--a review. *Exp. Eye Res.* 88 (4), 760–768. doi:10.1016/j.exer.2008.12.012

Ammar, D. A., Noecker, R. J., and Kahook, M. Y. (2010). Effects of benzalkonium chloride-preserved, polyquad-preserved, and sofZia-preserved topical glaucoma medications on human ocular epithelial cells. *Adv. Ther.* 27 (11), 837–845. doi:10.1007/s12325-010-0070-1

Anwar, Z., Wellik, S. R., and Galor, A. (2013). Glaucoma therapy and ocular surface disease: Current literature and recommendations. *Curr. Opin. Ophthalmol.* 24 (2), 136–143. doi:10.1097/ICU.0b013e32835c8aba

Araie, M., Sforzolini, B. S., Vittitow, J., and Weinreb, R. N. (2015). Evaluation of the effect of latanoprostene bunod ophthalmic solution, 0.024% in lowering intraocular pressure over 24 h in healthy Japanese subjects. *Adv. Ther.* 32 (11), 1128–1139. doi:10. 1007/s12325-015-0260-y

Arici, M. K., Arici, D. S., Topalkara, A., and Guler, C. (2000). Adverse effects of topical antiglaucoma drugs on the ocular surface. *Clin. Exp. Ophthalmol.* 28 (2), 113–117. doi:10.1046/j.1442-9071.2000.00237.x

Arita, R., Itoh, K., Maeda, S., Maeda, K., Furuta, A., Tomidokoro, A., et al. (2012). Effects of long-term topical anti-glaucoma medications on meibomian glands. *Graefes Arch. Clin. Exp. Ophthalmol.* 250 (8), 1181–1185. doi:10.1007/s00417-012-1943-6

Astin, M., Stjernschantz, J., and Selen, G. (1994). Role of nitric oxide in PGF2 alpha-induced ocular hyperemia. *Exp. Eye Res.* 59 (4), 401-407. doi:10. 1006/exer.1994.1124

Ayaki, M., Iwasawa, A., and Niwano, Y. (2012). Cell viability score as an integrated indicator for cytotoxicity of benzalkonium chloride-containing antiglaucoma eyedrops. *Biocontrol Sci.* 17 (3), 121–128. doi:10.4265/bio.17.121

Aydin Kurna, S., Acikgoz, S., Altun, A., Ozbay, N., Sengor, T., and Olcaysu, O. O. (2014). The effects of topical antiglaucoma drugs as monotherapy on the ocular surface: A prospective study. *J. Ophthalmol.* 2014, 460483. doi:10.1155/2014/460483

Batra, M., Gupta, S., Nair, A. B., Dhanawat, M., Sandal, S., and Morsy, M. A. (2021). Netarsudil: A new ophthalmic drug in the treatment of chronic primary open angle glaucoma and ocular hypertension. *Eur. J. Ophthalmol.* 31 (5), 2237–2244. doi:10.1177/ 11206721211008783

Baudouin, C., Aragona, P., Messmer, E. M., Tomlinson, A., Calonge, M., Boboridis, K. G., et al. (2013). Role of hyperosmolarity in the pathogenesis and management of dry eye disease: Proceedings of the OCEAN group meeting. *Ocul. Surf.* 11 (4), 246–258. doi:10.1016/j.jtos.2013.07.003

Baudouin, C., Liang, H., Bremond-Gignac, D., Hamard, P., Hreiche, R., Creuzot-Garcher, C., et al. (2005). CCR 4 and CCR 5 expression in conjunctival specimens as differential markers of T(H)1/T(H)2 in ocular surface disorders. *J. Allergy Clin. Immunol.* 116 (3), 614–619. doi:10.1016/j.jaci.2005.05.033

Baudouin, C., Liang, H., Hamard, P., Riancho, L., Creuzot-Garcher, C., Warnet, J. M., et al. (2008). The ocular surface of glaucoma patients treated over the long term expresses inflammatory markers related to both T-helper 1 and T-helper 2 pathways. *Ophthalmology* 115 (1), 109–115. doi:10.1016/j.ophtha.2007.01.036

Bausher, L. P., and Horio, B. (1995). Regulation of cyclic AMP production in adult human ciliary processes. *Exp. Eye Res.* 60 (1), 43–48. doi:10.1016/s0014-4835(05) 80082-x

Berrino, E., and Supuran, C. T. (2019). Rho-kinase inhibitors in the management of glaucoma. *Expert Opin. Ther. Pat.* 29 (10), 817–827. doi:10.1080/13543776.2019. 1670812

Bhargava, M., Sen, S., Bhambhani, V., Paul, R. S., and Dutta, C. (2022). Reticular epithelial corneal edema as a novel side-effect of Rho Kinase Inhibitors: An Indian scenario. *Indian J. Ophthalmol.* 70 (4), 1163–1170. doi:10.4103/ij0.IJO\_2865\_21

Butler, P., Mannschreck, M., Lin, S., Hwang, I., and Alvarado, J. (1995). Clinical experience with the long-term use of 1% apraclonidine. Incidence of allergic

reactions. Arch. Ophthalmol. 113 (3), 293-296. doi:10.1001/archopht.1995. 01100030047020

Camp, A., Wellik, S. R., Tzu, J. H., Feuer, W., Arheart, K. L., Sastry, A., et al. (2015). Dry eye specific quality of life in veterans using glaucoma drops. *Cont. Lens Anterior Eye* 38 (3), 220–225. doi:10.1016/j.clae.2015.02.001

Cavet, M. E., Vollmer, T. R., Harrington, K. L., VanDerMeid, K., and Richardson, M. E. (2015). Regulation of endothelin-1-induced trabecular meshwork cell contractility by latanoprostene bunod. *Invest. Ophthalmol. Vis. Sci.* 56 (6), 4108–4116. doi:10.1167/iovs. 14-16015

Chang, H. L., Kuo, B. I., Wu, J. H., Huang, W. L., Su, C. C., and Chen, W. L. (2021). Anti-glaucoma agents-induced pseudodendritic keratitis presumed to be herpetic simplex keratitis: A clinical case series. *Sci. Rep.* 11 (1), 21443. doi:10.1038/s41598-021-01073-0

Chmiel, T. A., and Gardel, M. L. (2022). Confluence and tight junction dependence of volume regulation in epithelial tissue. *Mol. Biol. Cell.* 33 (11), ar98. doi:10.1091/mbc. E22-03-0073

Choi, H. Y., Lee, J. E., Lee, J. W., Park, H. J., Lee, J. E., and Jung, J. H. (2012). *In vitro* study of antiadipogenic profile of latanoprost, travoprost, bimatoprost, and tafluprost in human orbital preadiopocytes. *J. Ocul. Pharmacol. Ther.* 28 (2), 146–152. doi:10.1089/ jop.2011.0160

Cusano, F., Luciano, S., Capozzi, M., and Verrilli, D. A. (1993). Contact dermatitis from pilocarpine. *Contact Dermat.* 29 (2), 99. doi:10.1111/j.1600-0536.1993.tb03495.x

Delaney, Y. M., Salmon, J. F., Mossa, F., Gee, B., Beehne, K., and Powell, S. (2002). Periorbital dermatitis as a side effect of topical dorzolamide. *Br. J. Ophthalmol.* 86 (4), 378–380. doi:10.1136/bjo.86.4.378

Di Maria, A., Tredici, C., Cozzupoli, G. M., Vinciguerra, P., and Confalonieri, F. (2023). Effects of prostaglandin analogues on epiphora persistence after EN-DCR: A hypothesis-generating study. *Eur. J. Ophthalmol.* 33 (1), 182–187. doi:10.1177/11206721221106138

Duru, Z., and Ozsaygili, C. (2020). Preservative-free versus preserved brimonidine % 0.15 preparations in the treatment of glaucoma and ocular hypertension: Short term evaluation of efficacy, safety, and potential advantages. *Cutan. Ocul. Toxicol.* 39 (1), 21–24. doi:10.1080/15569527.2019.1680685

El Hajj Moussa, W. G., Farhat, R. G., Nehme, J. C., Sahyoun, M. A., Schakal, A. R., Jalkh, A. E., et al. (2018). Comparison of efficacy and ocular surface disease Index score between bimatoprost, latanoprost, travoprost, and tafluprost in glaucoma patients. *J. Ophthalmol.* 2018, 1319628. doi:10.1155/2018/1319628

Elder, M. J., and Lightman, S. (1994). The immunological features and pathophysiology of ocular cicatricial pemphigoid. *Eye (Lond)* 8, 196–199. doi:10. 1038/eye.1994.45

Fechtner, R. D., Godfrey, D. G., Budenz, D., Stewart, J. A., Stewart, W. C., and Jasek, M. C. (2010). Prevalence of ocular surface complaints in patients with glaucoma using topical intraocular pressure-lowering medications. *Cornea* 29 (6), 618–621. doi:10.1097/ ICO.0b013e3181c325b2

Francoz, M., Karamoko, I., Baudouin, C., and Labbe, A. (2011). Ocular surface epithelial thickness evaluation with spectral-domain optical coherence tomography. *Invest. Ophthalmol. Vis. Sci.* 52 (12), 9116–9123. doi:10.1167/iovs.11-7988

Frezzotti, P., Fogagnolo, P., Haka, G., Motolese, I., Iester, M., Bagaglia, S. A., et al. (2014). *In vivo* confocal microscopy of conjunctiva in preservative-free timolol 0.1% gel formulation therapy for glaucoma. *Acta Ophthalmol.* 92 (2), e133–e140. doi:10.1111/aos.12261

Gao, N., Tsai, M. H., Chang, A. N., He, W., Chen, C. P., Zhu, M., et al. (2017). Physiological vs. pharmacological signalling to myosin phosphorylation in airway smooth muscle. *J. Physiol.* 595 (19), 6231–6247. doi:10.1113/JP274715

Geyer, O., Schmidt, K. G., Pianka, P., Neudorfer, M., and Lazar, M. (2000). Clonidine provides an allergy-free alternative in glaucoma patients with proven allergy to apraclonidine. *Graefes Arch. Clin. Exp. Ophthalmol.* 238 (2), 149–152. doi:10.1007/pl00007883

Gibran, S. K. (2004). Unilateral drug-induced ocular pseudopemphigoid. *Eye (Lond)* 18 (12), 1270. doi:10.1038/sj.eye.6701385

Giordano-Labadie, F., Lepoittevin, J. P., Calix, I., and Bazex, J. (1997). Contact allergy to beta blockaders in eye drops: Cross allergy? *Ann. Dermatol Venereol.* 124 (4), 322–324.

Gomes, J. A. P., Azar, D. T., Baudouin, C., Efron, N., Hirayama, M., Horwath-Winter, J., et al. (2017). TFOS DEWS II iatrogenic report. *Ocul. Surf.* 15 (3), 511–538. doi:10. 1016/j.jtos.2017.05.004

Grey, K. R., and Warshaw, E. M. (2016). Allergic contact dermatitis to ophthalmic medications: Relevant allergens and alternative testing methods. *Dermatitis* 27 (6), 333–347. doi:10.1097/DER.0000000000224

Guclu, H., Cinar, A. K., Cinar, A. C., Akaray, I., Sambel Aykutlu, M., Sakallioglu, A. K., et al. (2021). Corneal epithelium and limbal region alterations due to glaucoma medications evaluated by anterior segment optic coherence tomography: A case-control study. *Cutan. Ocul. Toxicol.* 40 (2), 85–94. doi:10.1080/15569527.2021.1902341

Han, X., Liu, Y., Kam, W. R., and Sullivan, D. A. (2018). Effect of brimonidine, an a2 adrenergic agonist, on human meibomian gland epithelial cells. *Exp. Eye Res.* 170, 20–28. doi:10.1016/j.exer.2018.02.009

Han, X., Yang, S., Kam, W. R., Sullivan, D. A., and Liu, Y. (2020). The carbonic anhydrase inhibitor dorzolamide stimulates the differentiation of human meibomian gland epithelial cells. *Curr. Eye Res.* 45 (12), 1604–1610. doi:10.1080/02713683.2020. 1772832

Hatanaka, M., Vessani, R. M., Elias, I. R., Morita, C., and Susanna, R. (2009). The effect of prostaglandin analogs and prostamide on central corneal thickness. *J. Ocul. Pharmacol. Ther.* 25 (1), 51–53. doi:10.1089/jop.2007.0125

Hedengran, A., Begun, X., Mullertz, O., Mouhammad, Z., Vohra, R., Bair, J., et al. (2021). Benzalkonium chloride-preserved anti-glaucomatous eye drops and their effect on human conjunctival goblet cells *in vitro. Biomed. Hub.* 6 (2), 69–75. doi:10.1159/ 000517845

Hedengran, A., Freiberg, J. C., Hansen, P. M., Jacobsen, J., Larsen, S. W., Harloff-Helleberg, S., et al. (2022). Generic benzalkonium chloride-preserved travoprost eye drops are not identical to the branded polyquarternium-1-preserved travoprost eye drop: Effect on cultured human conjunctival goblet cells and their physicochemical properties. *Acta Ophthalmol.* 100 (7), 819–827. doi:10.1111/aos.15163

Hegde, V., Robinson, R., Dean, F., Mulvihill, H. A., and Ahluwalia, H. (2007). Druginduced ectropion: What is best practice? *Ophthalmology* 114 (2), 362–366. doi:10.1016/ j.ophtha.2006.09.032

Heo, J. Y., Ooi, Y. H., and Rhee, D. J. (2020). Effect of prostaglandin analogs: Latanoprost, bimatoprost, and unoprostone on matrix metalloproteinases and their inhibitors in human trabecular meshwork endothelial cells. *Exp. Eye Res.* 194, 108019. doi:10.1016/j.exer.2020.108019

Hong, S., Lee, C. S., Seo, K. Y., Seong, G. J., and Hong, Y. J. (2006). Effects of topical antiglaucoma application on conjunctival impression cytology specimens. *Am. J. Ophthalmol.* 142 (1), 185–186. doi:10.1016/j.ajo.2006.02.056

Horcajada-Reales, C., Rodriguez-Soria, V. J., and Suarez-Fernandez, R. (2015). Allergic contact dermatitis caused by timolol with cross-sensitivity to levobunolol. *Contact Dermat.* 73 (6), 368–369. doi:10.1111/cod.12448

Inoue, K., Shiokawa, M., Higa, R., Sugahara, M., Soga, T., Wakakura, M., et al. (2012a). Adverse periocular reactions to five types of prostaglandin analogs. *Eye (Lond)* 26 (11), 1465–1472. doi:10.1038/eye.2012.195

Inoue, K., Shiokawa, M., Sugahara, M., Higa, R., Wakakura, M., and Tomita, G. (2012b). Iris and periocular adverse reactions to bimatoprost in Japanese patients with glaucoma or ocular hypertension. *Clin. Ophthalmol.* 6, 111–116. doi:10.2147/OPTH. S27489

Jadczyk-Sorek, K., Garczorz, W., Bubala-Stachowicz, B., Francuz, T., and Mrukwa-Kominek, E. (2022). Increased matrix metalloproteinase-2 and matrix metalloproteinase-3 concentrations in corneal epithelium of patients with recurrent corneal erosions. J. Ophthalmol. 2022, 5024037. doi:10.1155/2022/5024037

Jappe, U., Uter, W., Menezes de Padua, C. A., Herbst, R. A., and Schnuch, A. (2006). Allergic contact dermatitis due to beta-blockers in eye drops: A retrospective analysis of multicentre surveillance data 1993-2004. *Acta Derm. Venereol.* 86 (6), 509–514. doi:10. 2340/00015555-0162

Jiang, X. Y., Yang, P. S., Xiao, O., Yu, K., Wang, S. Y., Yang, S. J., et al. (2022). Effects of PPAR- $\gamma$  and RXR- $\alpha$  on mouse meibomian gland epithelial cells during inflammation induced by latanoprost. *Exp. Eye Res.* 224, 109251. doi:10.1016/j.exer.2022.109251

Kahana, A., Marcet, M. M., Albert, D. M., and Thliveris, A. T. (2007). Drug-induced cicatrising granulomatous conjunctivitis. *Br. J. Ophthalmol.* 91 (5), 691–692. doi:10. 1136/bjo.2006.099085

Kam, W. R., and Sullivan, D. A. (2011). Neurotransmitter influence on human meibomian gland epithelial cells. *Invest. Ophthalmol. Vis. Sci.* 52 (12), 8543–8548. doi:10.1167/iovs.11-8113

Kammer, J. A., Katzman, B., Ackerman, S. L., and Hollander, D. A. (2010). Efficacy and tolerability of bimatoprost versus travoprost in patients previously on latanoprost: A 3-month, randomised, masked-evaluator, multicentre study. *Br. J. Ophthalmol.* 94 (1), 74–79. doi:10.1136/bjo.2009.158071

Karli, S., Ayala-Haedo, J. A., Feuer, W. J., Fernandez, M., Dubovy, S., and Wester, S. T. (2018). Effect of prostaglandin analogs on matrix metalloproteinases and tissue inhibitor of metalloproteinases in eyelid muscle specimens. *Clin. Ophthalmol.* 12, 2039–2046. doi:10.2147/OPTH.S178106

Kashkouli, M. B., Rezaee, R., Nilforoushan, N., Salimi, S., Foroutan, A., and Naseripour, M. (2008). Topical antiglaucoma medications and lacrimal drainage system obstruction. *Ophthalmic Plast. Reconstr. Surg.* 24 (3), 172–175. doi:10.1097/IOP.0b013e3181706829

Kawakita, T. (2018). Regeneration of lacrimal gland function to maintain the health of the ocular surface. *Invest. Ophthalmol. Vis. Sci.* 59 (14), DES169–DES173. doi:10.1167/iovs.17-23576

Kawase, K., Vittitow, J. L., Weinreb, R. N., Araie, M., and Group, J. S. (2016). Longterm safety and efficacy of latanoprostene bunod 0.024% in Japanese subjects with openangle glaucoma or ocular hypertension: The JUPITER study. *Adv. Ther.* 33 (9), 1612–1627. doi:10.1007/s12325-016-0385-7 Kiland, J. A., Gabelt, B. T., and Kaufman, P. L. (2004). Studies on the mechanism of action of timolol and on the effects of suppression and redirection of aqueous flow on outflow facility. *Exp. Eye Res.* 78 (3), 639–651. doi:10.1016/j.exer.2003.11.001

Kim, H. M., Tran, A. Q., Yang, C., and Dagi Glass, L. R. (2021a). Netarsudil-related eyelid wound dehiscence. *J. Glaucoma* 30 (2), 206–208. doi:10.1097/IJG. 000000000001698

Kim, J. H., Kim, E. J., Kim, Y. H., Kim, Y. I., Lee, S. H., Jung, J. C., et al. (2015). *In vivo* effects of preservative-free and preserved prostaglandin analogs: Mouse ocular surface study. *Korean J. Ophthalmol.* 29 (4), 270–279. doi:10.3341/kjo.2015.29.4.270

Kim, M., Jang, H., and Rho, S. (2021b). Risk factors for periorbital dermatitis in patients using dorzolamide/timolol eye drops. *Sci. Rep.* 11 (1), 17896. doi:10.1038/ s41598-021-97565-0

Knop, E., Knop, N., Millar, T., Obata, H., and Sullivan, D. A. (2011). The international workshop on meibomian gland dysfunction: Report of the subcommittee on anatomy, physiology, and pathophysiology of the meibomian gland. *Invest. Ophthalmol. Vis. Sci.* 52 (4), 1938–1978. doi:10.1167/iovs.10-6997c

Koch, P. (1995). Allergic contact dermatitis due to timolol and levobunolol in eyedrops, with no cross-sensitivity to other ophthalmic beta-blockers. *Contact Dermat.* 33 (2), 140–141. doi:10.1111/j.1600-0536.1995.tb00530.x

Krauss, A. H., Impagnatiello, F., Toris, C. B., Gale, D. C., Prasanna, G., Borghi, V., et al. (2011). Ocular hypotensive activity of BOL-303259-X, a nitric oxide donating prostaglandin F2a agonist, in preclinical models. *Exp. Eye Res.* 93 (3), 250–255. doi:10. 1016/j.exer.2011.03.001

Kumar, S., Singh, T., Ichhpujani, P., Vohra, S., and Thakur, S. (2020). Correlation of ocular surface disease and quality of life in Indian glaucoma patients: BAC-preserved versus BAC-free travoprost. *Turk J. Ophthalmol.* 50 (2), 75–81. doi:10.4274/tjo.galenos. 2019.29000

Lajmi, H., Hmaied, W., Achour, B. B., and Zahaf, A. (2021). Risk factors for ocular surface disease in Tunisian users of preserved antiglaucomatous eye drops. *J. Curr. Ophthalmol.* 33 (2), 128–135. doi:10.4103/JOCO.JOCO\_226\_20

Leary, K. A., Lin, K. T., Steibel, J. P., Harman, C. D., and Komaromy, A. M. (2021). Safety and efficacy of topically administered netarsudil (Rhopressa) in normal and glaucomatous dogs with ADAMTS10-open-angle glaucoma (ADAMTS10-OAG). *Vet. Ophthalmol.* 24 (1), 75–86. doi:10.1111/vop.12734

Lee, H. J., Jun, R. M., Cho, M. S., and Choi, K. R. (2015). Comparison of the ocular surface changes following the use of two different prostaglandin F2 $\alpha$  analogues containing benzalkonium chloride or polyquad in rabbit eyes. *Cutan. Ocul. Toxicol.* 34 (3), 195–202. doi:10.3109/15569527.2014.944650

Liang, H., Baudouin, C., Daull, P., Garrigue, J. S., and Brignole-Baudouin, F. (2022). *In vitro* corneal and conjunctival wound-healing assays as a tool for antiglaucoma prostaglandin formulation characterization. *Front. Biosci. (Landmark Ed.* 27 (5), 147. doi:10.31083/j.fbl2705147

Liang, H., Brignole-Baudouin, F., Pauly, A., Riancho, L., and Baudouin, C. (2011). Polyquad-preserved travoprost/timolol, benzalkonium chloride (BAK)-preserved travoprost/timolol, and latanoprost/timolol in fixed combinations: A rabbit ocular surface study. *Adv. Ther.* 28 (4), 311–325. doi:10.1007/s12325-011-0003-7

Lin, C. W., Sherman, B., Moore, L. A., Laethem, C. L., Lu, D. W., Pattabiraman, P. P., et al. (2018). Discovery and preclinical development of netarsudil, a novel ocular hypotensive agent for the treatment of glaucoma. *J. Ocul. Pharmacol. Ther.* 34 (1-2), 40–51. doi:10.1089/jop.2017.0023

Lo, T. C., Chen, Y. Y., Hung, M. C., and Chou, P. (2022). Latanoprostene bunod 0.024% in the treatment of open-angle glaucoma and ocular hypertension: A meta-analysis. *J. Clin. Med.* 11 (15), 4325. doi:10.3390/jcm11154325

Lopes, J. F., Hubatsch, D. A., and Amaris, P. (2015). Effect of benzalkonium chloridefree travoprost on intraocular pressure and ocular surface symptoms in patients with glaucoma previously on latanoprost: An open-label study. *BMC Ophthalmol.* 15, 166. doi:10.1186/s12886-015-0151-7

Lopilly Park, H. Y., Kim, J. H., Lee, K. M., and Park, C. K. (2012). Effect of prostaglandin analogues on tear proteomics and expression of cytokines and matrix metalloproteinases in the conjunctiva and cornea. *Exp. Eye Res.* 94 (1), 13–21. doi:10. 1016/j.exer.2011.10.017

Lusthaus, J. A., and Goldberg, I. (2017). Brimonidine and brinzolamide for treating glaucoma and ocular hypertension; a safety evaluation. *Expert Opin. Drug Saf.* 16 (9), 1071–1078. doi:10.1080/14740338.2017.1346083

Lyons, L. J., Wu, K. Y., Baratz, K. H., and Sit, A. J. (2022). Honeycomb epithelial edema associated with rho kinase inhibition: A case series and review of the literature. *Cornea* 41 (2), 243–248. doi:10.1097/ICO.00000000002694

Mao, Y. J., Wu, J. B., Yang, Z. Q., Zhang, Y. H., and Huang, Z. J. (2020). Nitric oxide donating anti-glaucoma drugs: Advances and prospects. *Chin. J. Nat. Med.* 18 (4), 275–283. doi:10.1016/S1875-5364(20)30035-2

Mastropasqua, L., Agnifili, L., Fasanella, V., Curcio, C., Ciabattoni, C., Mastropasqua, R., et al. (2013). Conjunctival goblet cells density and preservative-free tafluprost therapy for glaucoma: An *in vivo* confocal microscopy and impression cytology study. *Acta Ophthalmol.* 91 (5), e397–e405. doi:10.1111/aos.12131

Mastropasqua, R., Agnifili, L., Fasanella, V., Curcio, C., Brescia, L., Lanzini, M., et al. (2015). Corneoscleral limbus in glaucoma patients: *In vivo* confocal microscopy and immunocytological study. *Invest. Ophthalmol. Vis. Sci.* 56 (3), 2050–2058. doi:10.1167/ iovs.14-15890

Mastropasqua, R., Agnifili, L., Fasanella, V., Lappa, A., Brescia, L., Lanzini, M., et al. (2016). *In vivo* distribution of corneal epithelial dendritic cells in patients with glaucoma. *Invest. Ophthalmol. Vis. Sci.* 57 (14), 5996–6002. doi:10.1167/iovs.16-20333

Meirick, T. M., Mudumbai, R. C., Zhang, M. M., and Chen, P. P. (2022). Punctal stenosis associated with topical netarsudil use. *Ophthalmology* 129 (7), 765–770. doi:10. 1016/j.ophtha.2022.02.025

Mincione, F., Scozzafava, A., and Supuran, C. T. (2007). The development of topically acting carbonic anhydrase inhibitors as anti-glaucoma agents. *Curr. Top. Med. Chem.* 7 (9), 849–854. doi:10.2174/156802607780636735

Mizoue, S., Nakano, T., Fuse, N., Iwase, A., Matsumoto, S., and Yoshikawa, K. (2014). Travoprost with sofZia<sup>®</sup> preservative system lowered intraocular pressure of Japanese normal tension glaucoma with minimal side effects. *Clin. Ophthalmol.* 8, 347–354. doi:10.2147/OPTH.S57640

Mocan, M. C., Uzunosmanoglu, E., Kocabeyoglu, S., Karakaya, J., and Irkec, M. (2016). The association of chronic topical prostaglandin analog use with meibomian gland dysfunction. J. Glaucoma 25 (9), 770–774. doi:10.1097/IJG.000000000000495

Mohammed, I., Kulkarni, B., Faraj, L. A., Abbas, A., Dua, H. S., and King, A. J. (2020). Profiling ocular surface responses to preserved and non-preserved topical glaucoma medications: A 2-year randomized evaluation study. *Clin. Exp. Ophthalmol.* 48 (7), 973–982. doi:10.1111/ceo.13814

Moura-Coelho, N., Tavares Ferreira, J., Bruxelas, C. P., Dutra-Medeiros, M., Cunha, J. P., and Pinto Proenca, R. (2019). Rho kinase inhibitors-a review on the physiology and clinical use in Ophthalmology. *Graefes Arch. Clin. Exp. Ophthalmol.* 257 (6), 1101–1117. doi:10.1007/s00417-019-04283-5

Mundorf, T., Williams, R., Whitcup, S., Felix, C., and Batoosingh, A. (2003). A 3month comparison of efficacy and safety of brimonidine-purite 0.15% and brimonidine 0.2% in patients with glaucoma or ocular hypertension. *J. Ocul. Pharmacol. Ther.* 19 (1), 37–44. doi:10.1089/108076803762718097

Muz, O. E., Dagdelen, K., Pirdal, T., and Guler, M. (2021). Comparison of BAKpreserved latanoprost and polyquad-preserved travoprost on ocular surface parameters in patients with glaucoma and ocular hypertension. *Int. Ophthalmol.* 41 (11), 3825–3835. doi:10.1007/s10792-021-01947-2

Muzychuk, A., Racine, L., Robert, M. C., Birt, C., Penner, V., Harasymowycz, P., et al. (2020). Management of ocular surface disease in glaucoma: A survey of Canadian glaucoma specialists. *J. Glaucoma* 29 (12), 1162–1172. doi:10.1097/IJG. 000000000001659

Narioka, J., and Ohashi, Y. (2007). Effects of beta-adrenergic antagonist on width of nasolacrimal drainage system lumen. *J. Ocul. Pharmacol. Ther.* 23 (5), 467–475. doi:10. 1089/jop.2007.0025

Nilsson, S. F., Drecoll, E., Lutjen-Drecoll, E., Toris, C. B., Krauss, A. H., Kharlamb, A., et al. (2006). The prostanoid EP2 receptor agonist butaprost increases uveoscleral outflow in the cynomolgus monkey. *Invest. Ophthalmol. Vis. Sci.* 47 (9), 4042–4049. doi:10.1167/iovs.05-1627

Nyborg, N. C., and Nielsen, P. J. (1995). Beta-adrenergic receptors regulating vascular smooth muscle tone are only localized to the intraocular segment of the long posterior ciliary artery in bovine eye. *Surv. Ophthalmol.* 39 (1), 866–875. doi:10.1016/s0039-6257(05)80075-x

O'Donnell, B. F., and Foulds, I. S. (1993). Contact allergic dermatitis and contact urticaria due to topical ophthalmic preparations. *Br. J. Ophthalmol.* 77 (11), 740–741. doi:10.1136/bjo.77.11.740

Ortiz-Basso, T., Galmarini, A., Vigo, R. L., Gonzalez-Barlatay, J. M., and Premoli, E. J. (2018). The relationship between topical anti-glaucoma medications and the development of lacrimal drainage system obstruction. *Arq. Bras. Oftalmol.* 81 (6), 490–493. doi:10.5935/0004-2749.20180095

Ott, E. Z., Mills, M. D., Arango, S., Getson, A. J., Assaid, C. A., and Adamsons, I. A. (2005). A randomized trial assessing dorzolamide in patients with glaucoma who are younger than 6 years. *Arch. Ophthalmol.* 123 (9), 1177–1186. doi:10.1001/archopht.123. 9.1177

Paimela, T., Ryhanen, T., Kauppinen, A., Marttila, L., Salminen, A., and Kaarniranta, K. (2012). The preservative polyquaternium-1 increases cytoxicity and NF-kappaB linked inflammation in human corneal epithelial cells. *Mol. Vis.* 18, 1189–1196.

Park, J., Cho, H. K., and Moon, J. I. (2011). Changes to upper eyelid orbital fat from use of topical bimatoprost, travoprost, and latanoprost. *Jpn. J. Ophthalmol.* 55 (1), 22–27. doi:10.1007/s10384-010-0904-z

Peace, J. H., Ahlberg, P., Wagner, M., Lim, J. M., Wirta, D., and Branch, J. D. (2015). Polyquaternium-1-Preserved travoprost 0.003% or benzalkonium chloride-preserved travoprost 0.004% for glaucoma and ocular hypertension. *Am. J. Ophthalmol.* 160 (2), 266–274.e1. doi:10.1016/j.ajo.2015.04.041

Perez-Rodriguez, E., Gonzalez-Perez, R., Poza, P., Feliciano, L., Lopez-Correcher, B., and Matheu, V. (2008). Contact dermatitis caused by latanoprost-containing eye drops with good tolerance to bimatoprost eye drops. *Contact Dermat.* 58 (6), 370–371. doi:10. 1111/j.1600-0536.2007.01297.x

Pisella, P. J., Debbasch, C., Hamard, P., Creuzot-Garcher, C., Rat, P., Brignole, F., et al. (2004). Conjunctival proinflammatory and proapoptotic effects of latanoprost and preserved and unpreserved timolol: An *ex vivo* and *in vitro* study. *Invest. Ophthalmol. Vis. Sci.* 45 (5), 1360–1368. doi:10.1167/iovs.03-1067

Pisella, P. J., Fillacier, K., Elena, P. P., Debbasch, C., and Baudouin, C. (2000). Comparison of the effects of preserved and unpreserved formulations of timolol on the ocular surface of albino rabbits. *Ophthalmic Res.* 32 (1), 3–8. doi:10.1159/000055579

Rath, A., Eichhorn, M., Trager, K., Paulsen, F., and Hampel, U. (2019). *In vitro* effects of benzalkonium chloride and prostaglandins on human meibomian gland epithelial cells. *Ann. Anat.* 222, 129–138. doi:10.1016/j.aanat.2018.12.003

Robin, A. L., Ritch, R., Shin, D., Smythe, B., Mundorf, T., and Lehmann, R. P. (1995). Topical apraclonidine hydrochloride in eyes with poorly controlled glaucoma. The apraclonidine maximum tolerated medical therapy study group. *Trans. Am. Ophthalmol. Soc.* 93, 421–438.

Rodriguez-Garcia, A., Babayan-Sosa, A., Ramirez-Miranda, A., Santa Cruz-Valdes, C., Hernandez-Quintela, E., Hernandez-Camarena, J. C., et al. (2022). A practical approach to severity classification and treatment of dry eye disease: A proposal from the Mexican dry eye disease expert panel. *Clin. Ophthalmol.* 16, 1331–1355. doi:10.2147/ OPTH.S351898

Roy, N. S., Yu, Y., Ying, G. S., Maguire, M. G., Asbell, P. A., and Group, D. S. (2022). Effect of omega-3 on HLA-DR expression by conjunctival cells and tear cytokine concentrations in the dry eye assessment and management study. *Eye Contact Lens* 48 (9), 384–390. doi:10.1097/ICL.00000000000916

Saade, C. E., Lari, H. B., Berezina, T. L., Fechtner, R. D., and Khouri, A. S. (2015). Topical glaucoma therapy and ocular surface disease: A prospective, controlled cohort study. *Can. J. Ophthalmol.* 50 (2), 132–136. doi:10.1016/j.jcjo.2014.11.006

Saha, B. C., Kumari, R., Kushumesh, R., Ambasta, A., and Sinha, B. P. (2022). Status of Rho kinase inhibitors in glaucoma therapeutics-an overview. *Int. Ophthalmol.* 42 (1), 281–294. doi:10.1007/s10792-021-02002-w

Sakata, R., Shirato, S., Miyata, K., and Aihara, M. (2013). Recovery from deepening of the upper eyelid sulcus after switching from bimatoprost to latanoprost. *Jpn. J. Ophthalmol.* 57 (2), 179–184. doi:10.1007/s10384-012-0219-3

Sandy-Hodgetts, K., Carville, K., and Leslie, G. D. (2015). Determining risk factors for surgical wound dehiscence: A literature review. *Int. Wound J.* 12 (3), 265–275. doi:10. 1111/iwj.12088

Schnober, D., Hubatsch, D. A., and Scherzer, M. L. (2015). Efficacy and safety of fixedcombination travoprost 0.004%/timolol 0.5% in patients transitioning from bimatoprost 0.03%/timolol 0.5% combination therapy. *Clin. Ophthalmol.* 9, 825–832. doi:10.2147/OPTH.S80880

Schoenberg, E. D., Blake, D. A., Swann, F. B., Parlin, A. W., Zurakowski, D., Margo, C. E., et al. (2015). Effect of two novel sustained-release drug delivery systems on bleb fibrosis: An *in vivo* glaucoma drainage device study in a rabbit model. *Transl. Vis. Sci. Technol.* 4 (3), 4. doi:10.1167/tvst.4.3.4

Schwartz, G. S., and Holland, E. J. (2001). Iatrogenic limbal stem cell deficiency: When glaucoma management contributes to corneal disease. *J. Glaucoma* 10 (6), 443–445. doi:10.1097/00061198-200112000-00001

Schweitzer, J. A., Hauser, W. H., Ibach, M., Baartman, B., Gollamudi, S. R., Crothers, A. W., et al. (2020). Prospective interventional cohort study of ocular surface disease changes in eyes after trabecular micro-bypass stent(s) implantation (iStent or iStent inject) with phacoemulsification. *Ophthalmol. Ther.* 9 (4), 941–953. doi:10.1007/s40123-020-00290-6

Seibold, L. K., Ammar, D. A., and Kahook, M. Y. (2013). Acute effects of glaucoma medications and benzalkonium chloride on pre-adipocyte proliferation and adipocyte cytotoxicity *in vitro. Curr. Eye Res.* 38 (1), 70–74. doi:10.3109/02713683.2012.733055

Serle, J. B., Katz, L. J., McLaurin, E., Heah, T., Ramirez-Davis, N., Usner, D. W., et al. (2018). Two phase 3 clinical trials comparing the safety and efficacy of netarsudil to timolol in patients with elevated intraocular pressure: Rho kinase elevated IOP treatment trial 1 and 2 (ROCKET-1 and ROCKET-2). *Am. J. Ophthalmol.* 186, 116–127. doi:10.1016/j.ajo.2017.11.019

Servat, J. J., and Bernardino, C. R. (2011). Effects of common topical antiglaucoma medications on the ocular surface, eyelids and periorbital tissue. *Drugs Aging* 28 (4), 267–282. doi:10.2165/11588830-00000000-00000

Shahidullah, M., To, C. H., Pelis, R. M., and Delamere, N. A. (2009). Studies on bicarbonate transporters and carbonic anhydrase in porcine nonpigmented ciliary epithelium. *Invest. Ophthalmol. Vis. Sci.* 50 (4), 1791–1800. doi:10.1167/iovs.08-2487

Shin, H. Y., Lee, H. S., Lee, Y. C., and Kim, S. Y. (2015). Effect of brimonidine on the B cells, T cells, and cytokines of the ocular surface and aqueous humor in rat eyes. *J. Ocul. Pharmacol. Ther.* 31 (10), 623–626. doi:10.1089/jop.2015.0067

Shirley, M. (2020). Bimatoprost implant: First approval. Drugs Aging 37 (6), 457–462. doi:10.1007/s40266-020-00769-8

Singh, I. P., Fechtner, R. D., Myers, J. S., Kim, T., Usner, D. W., McKee, H., et al. (2020). Pooled efficacy and safety profile of netarsudil ophthalmic solution 0.02% in patients with open-angle glaucoma or ocular hypertension. *J. Glaucoma* 29 (10), 878–884. doi:10.1097/IJG.00000000001634

Singh, S., Donthineni, P. R., Shanbhag, S. S., Senthil, S., Ong, H. S., Dart, J. K., et al. (2022). Drug induced cicatrizing conjunctivitis: A case series with review of etiopathogenesis, diagnosis and management. *Ocul. Surf.* 24, 83–92. doi:10.1016/j. jtos.2022.02.004

Staso, D. I. S., Agnifili, L., Cecannecchia, S., and Ciancaglini, M. (2018). *In vivo* analysis of prostaglandins-induced ocular surface and periocular adnexa modifications in patients with glaucoma. *Vivo* 32 (2), 211–220. doi:10.21873/invivo.11227

Stringham, J., Ashkenazy, N., Galor, A., and Wellik, S. R. (2018). Barriers to glaucoma medication compliance among veterans: Dry eye symptoms and anxiety disorders. *Eye Contact Lens* 44 (1), 50–54. doi:10.1097/ICL.000000000000301

Sugrue, M. F., Mallorga, P., Schwam, H., Baldwin, J. J., and Ponticello, G. S. (1990). A comparison of L-671,152 and MK-927, two topically effective ocular hypotensive carbonic anhydrase inhibitors, in experimental animals. *Curr. Eye Res.* 9 (6), 607–615. doi:10.3109/02713689008999600

Sun, Y., Chen, A., Zou, M., Zhang, Y., Jin, L., Li, Y., et al. (2022). Time trends, associations and prevalence of blindness and vision loss due to glaucoma: An analysis of observational data from the global burden of disease study 2017. *BMJ Open* 12 (1), e053805. doi:10.1136/bmjopen-2021-053805

Taketani, Y., Yamagishi, R., Fujishiro, T., Igarashi, M., Sakata, R., and Aihara, M. (2014). Activation of the prostanoid FP receptor inhibits adipogenesis leading to deepening of the upper eyelid sulcus in prostaglandin-associated periorbitopathy. *Invest. Ophthalmol. Vis. Sci.* 55 (3), 1269–1276. doi:10.1167/iovs.13-12589

Tang, W., Zhang, F., Liu, K., and Duan, X. (2019). Efficacy and safety of prostaglandin analogues in primary open-angle glaucoma or ocular hypertension patients: A metaanalysis. *Med. Baltim.* 98 (30), e16597. doi:10.1097/MD.000000000016597

Terai, N., Schlotzer-Schrehardt, U., Lampel, J., Bohm, A. G., Rummelt, C., Schmidt, E., et al. (2009). Effect of latanoprost and timolol on the histopathology of the human conjunctiva. *Br. J. Ophthalmol.* 93 (2), 219–224. doi:10.1136/bjo.2008.140186

Thorne, J. E., Anhalt, G. J., and Jabs, D. A. (2004). Mucous membrane pemphigoid and pseudopemphigoid. *Ophthalmology* 111 (1), 45–52. doi:10.1016/j.ophtha.2003.03.001

Tiedemann, D., Mouhammad, Z. A., Utheim, T. P., Dartt, D. A., Heegaard, S., Petrovski, G., et al. (2019). Conjunctival goblet cells, the overlooked cells in glaucoma treatment. *J. Glaucoma* 28 (4), 325–333. doi:10.1097/IJG.000000000001168

Tirpack, A. R., Vanner, E., Parrish, J. M., Galor, A., Hua, H. U., and Wellik, S. R. (2019). Dry eye symptoms and ocular pain in veterans with glaucoma. *J. Clin. Med.* 8 (7), 1076. doi:10.3390/jcm8071076

Vazirani, J., Donthineni, P. R., Goel, S., Sane, S. S., Mahuvakar, S., Narang, P., et al. (2020). Chronic cicatrizing conjunctivitis: A review of the differential diagnosis and an algorithmic approach to management. *Indian J. Ophthalmol.* 68 (11), 2349–2355. doi:10.4103/ij0.JJO\_604\_20

Wang, H., Wang, X., Liu, X., Zhou, J., Yang, Q., Chai, B., et al. (2022). miR-199a-5p plays a pivotal role on wound healing via suppressing VEGFA and ROCK1 in diabetic ulcer foot. *Oxid. Med. Cell. Longev.* 2022, 4791059. doi:10.1155/2022/4791059

Watabe, H., Abe, S., and Yoshitomi, T. (2011). Effects of Rho-associated protein kinase inhibitors Y-27632 and Y-39983 on isolated rabbit ciliary arteries. *Jpn. J. Ophthalmol.* 55 (4), 411–417. doi:10.1007/s10384-011-0048-9

Whitson, J. T., Ochsner, K. I., Moster, M. R., Sullivan, E. K., Andrew, R. M., Silver, L. H., et al. (2006). The safety and intraocular pressure-lowering efficacy of brimonidine tartrate 0.15% preserved with polyquaternium-1. *Ophthalmology* 113 (8), 1333–1339. doi:10.1016/j.ophtha.2006.03.025

Whitson, J. T., and Petroll, W. M. (2012). Corneal epithelial cell viability following exposure to ophthalmic solutions containing preservatives and/or antihypertensive agents. *Adv. Ther.* 29 (10), 874–888. doi:10.1007/s12325-012-0057-1

Wisely, C. E., Liu, K. C., Gupta, D., Carlson, A. N., Asrani, S. G., and Kim, T. (2020). Reticular bullous epithelial edema in corneas treated with netarsudil: A case series. *Am. J. Ophthalmol.* 217, 20–26. doi:10.1016/j.ajo.2020.04.002

Wu, J., Li, X., Zhou, P., and Li, X. (2020). M(3) but not M(4) muscarinic receptors in the rostromedial tegmental nucleus are involved in the acquisition of morphine-induced conditioned place preference. *Eur. J. Pharmacol.* 882, 173274. doi:10.1016/j.ejphar.2020. 173274

Wu, R. Y., and Ma, N. (2012). Expression of nitric oxide synthase and guanylate cyclase in the human ciliary body and trabecular meshwork. *Chin. Med. J. Engl.* 125 (1), 129–133. doi:10.3760/cma.j.issn.0366-6999.2012.01.024

Yamagishi-Kimura, R., Honjo, M., and Aihara, M. (2022). The roles played by FP/EP3 receptors during pressure-lowering in mouse eyes mediated by a dual FP/EP3 receptor agonist. *Invest. Ophthalmol. Vis. Sci.* 63 (2), 24. doi:10.1167/iovs.63. 2.24

Ye, Y., Xu, Y., Yang, Y., Fan, Y., Liu, P., Yu, K., et al. (2022). Wide corneal epithelial thickness mapping in eyes with topical antiglaucoma therapy using optical coherence tomography. *Transl. Vis. Sci. Technol.* 11 (1), 4. doi:10.1167/tvst.11.1.4

Yeh, P. H., Cheng, Y. C., Shie, S. S., Lee, Y. S., Shen, S. C., Chen, H. S., et al. (2021). Brimonidine related acute follicular conjunctivitis: Onset time and clinical presentations, a long-term follow-up. *Med. Baltim.* 100 (29), e26724. doi:10.1097/ MD.00000000026724

Young, T. L., Higginbotham, E. J., Zou, X. L., and Farber, M. D. (1990). Effects of topical glaucoma drugs on fistulized rabbit conjunctiva. *Ophthalmology* 97 (11), 1423–1427. doi:10.1016/s0161-6420(90)32392-8

Yuan, X. L., Wen, Q., Zhang, M. Y., and Fan, T. J. (2016). Cytotoxicity of pilocarpine to human corneal stromal cells and its underlying cytotoxic mechanisms. *Int. J. Ophthalmol.* 9 (4), 505–511. doi:10.18240/ijo.2016.04.05

Zhang, X., Vadoothker, S., Munir, W. M., and Saeedi, O. (2019). Ocular surface disease and glaucoma medications: A clinical approach. *Eye Contact Lens* 45 (1), 11–18. doi:10.1097/ICL.00000000000544

Zhang, Y., Kam, W. R., Liu, Y., Chen, X., and Sullivan, D. A. (2017). Influence of pilocarpine and timolol on human meibomian gland epithelial cells. *Cornea* 36 (6), 719–724. doi:10.1097/ICO.00000000001181